

# **RADI OLOGY**

**Dr.khaled Teama**



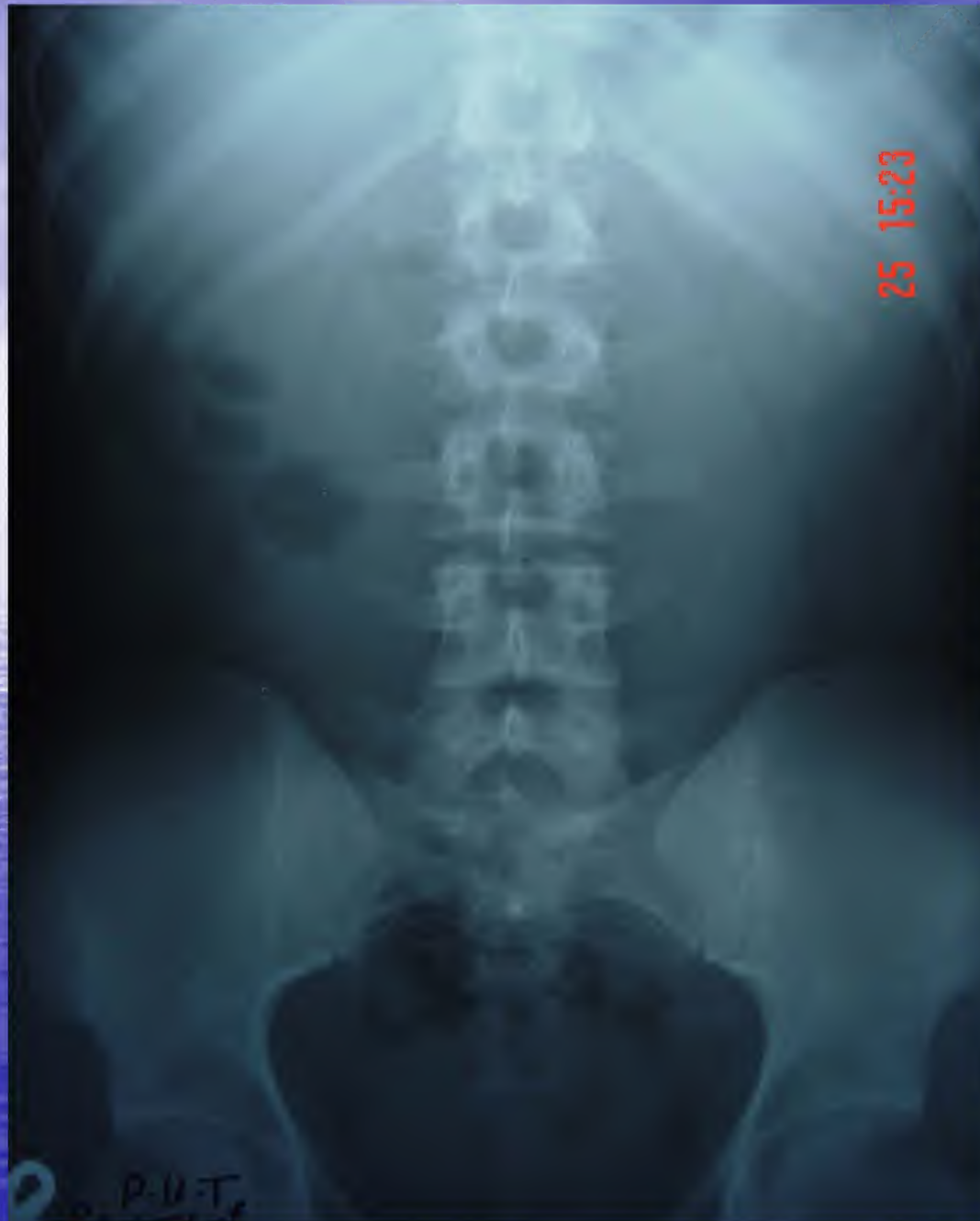

- renal shadow
- Bony course of the ureter
- counting
- ROS
- Abnormal calcification
- Psoas shadow
- Spina bifida.
- Bone metastasis
- Old fractures
- Disc lesions
- Abnormalities of vertebral column

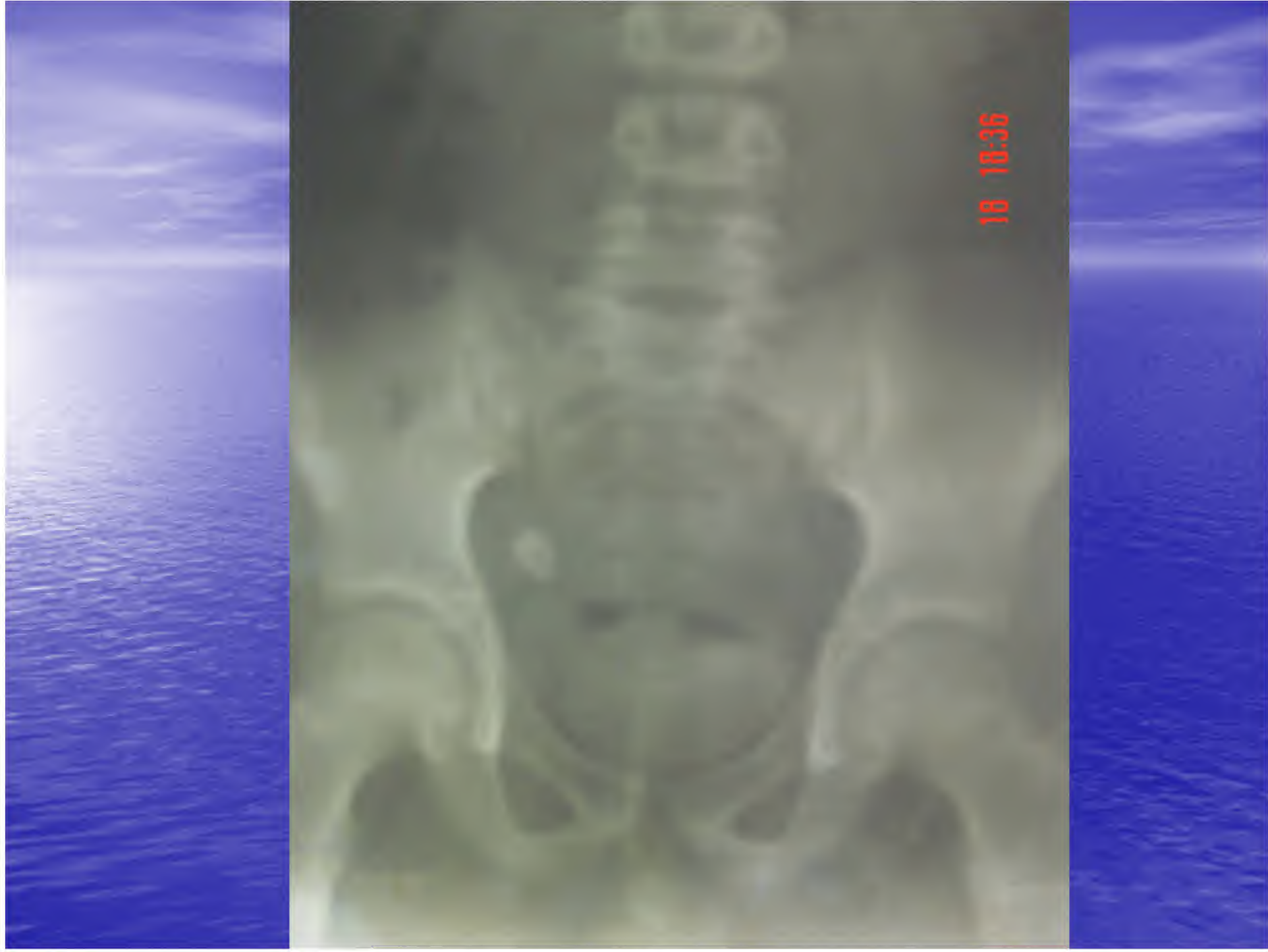

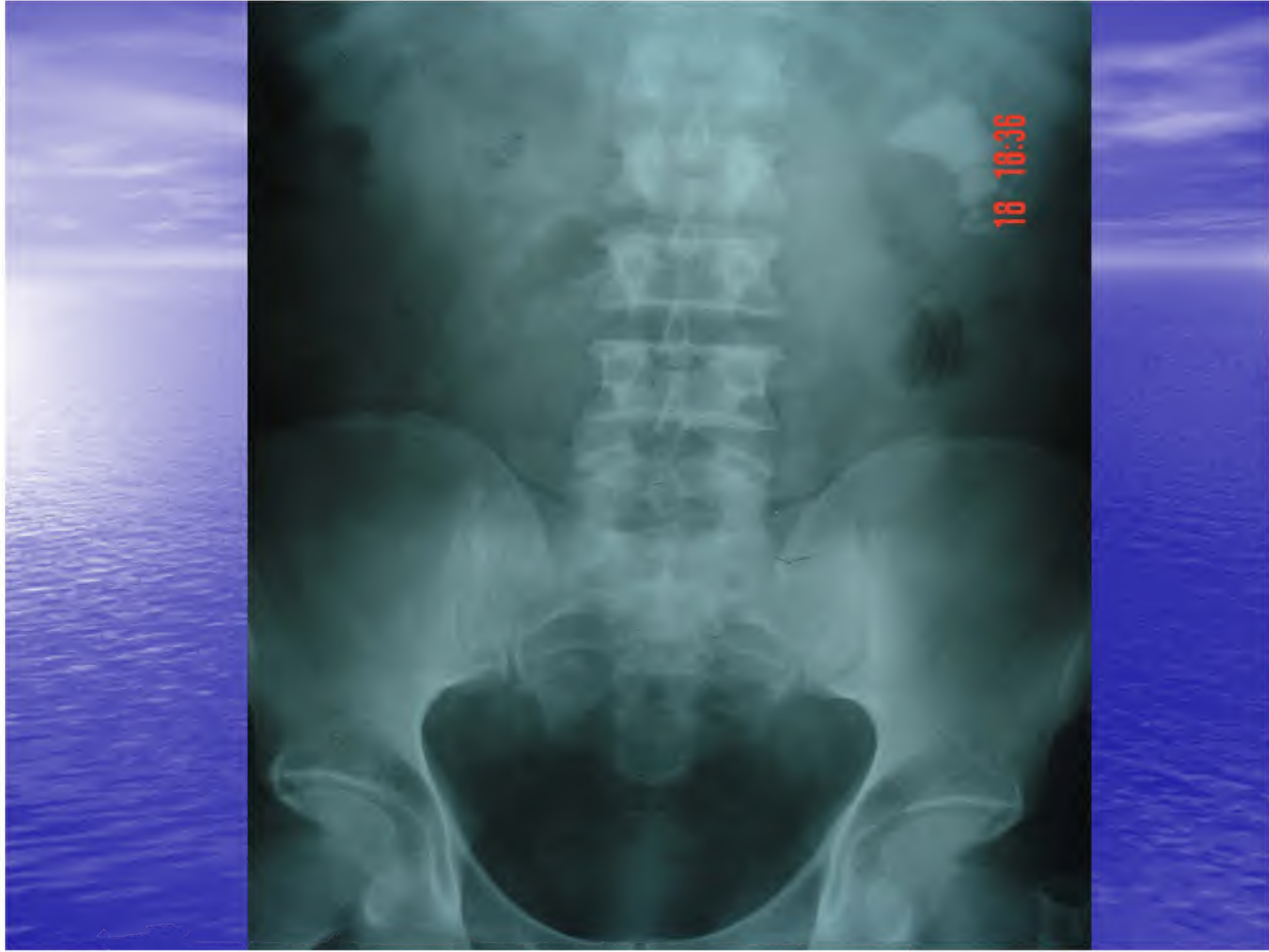

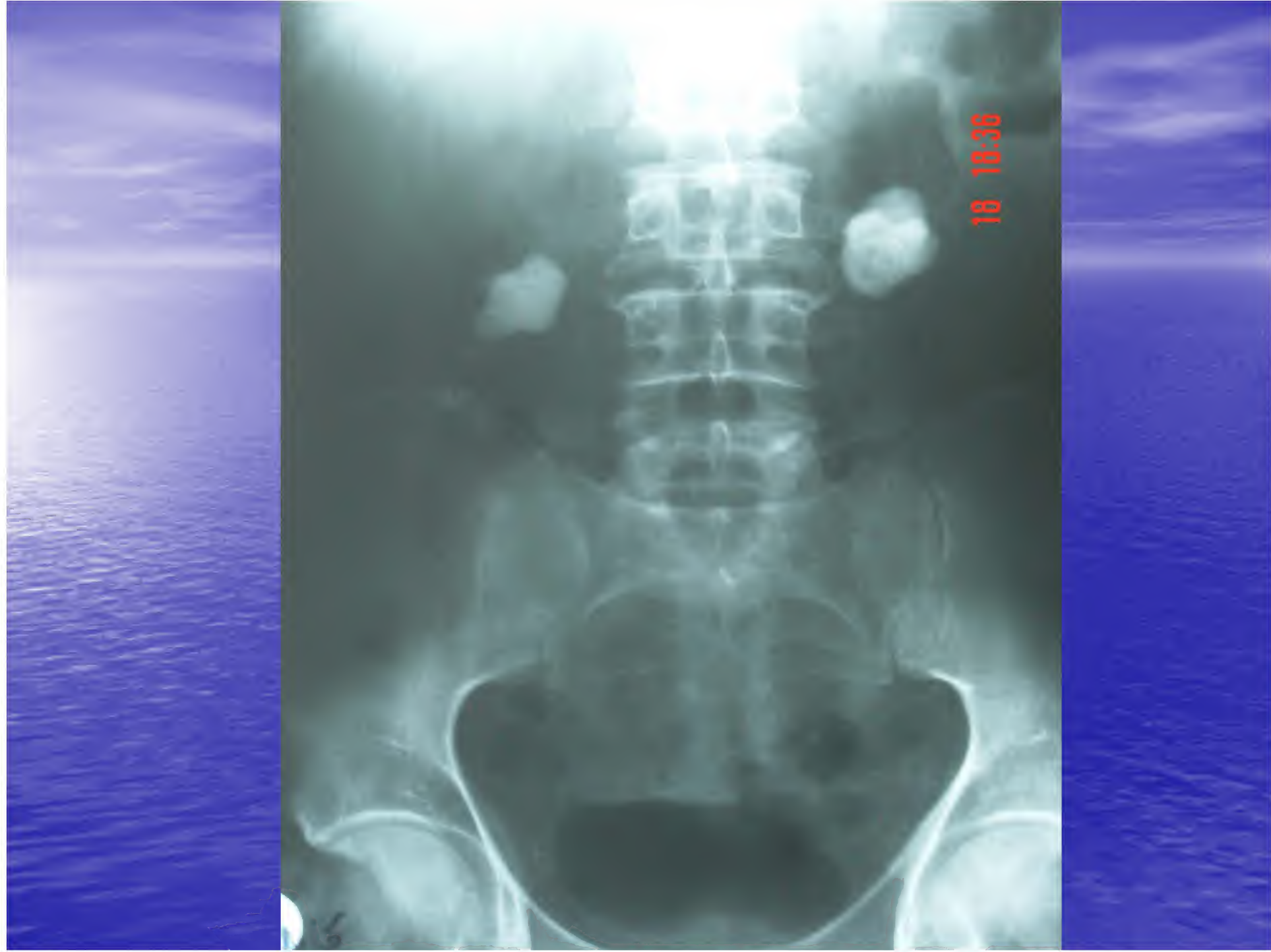

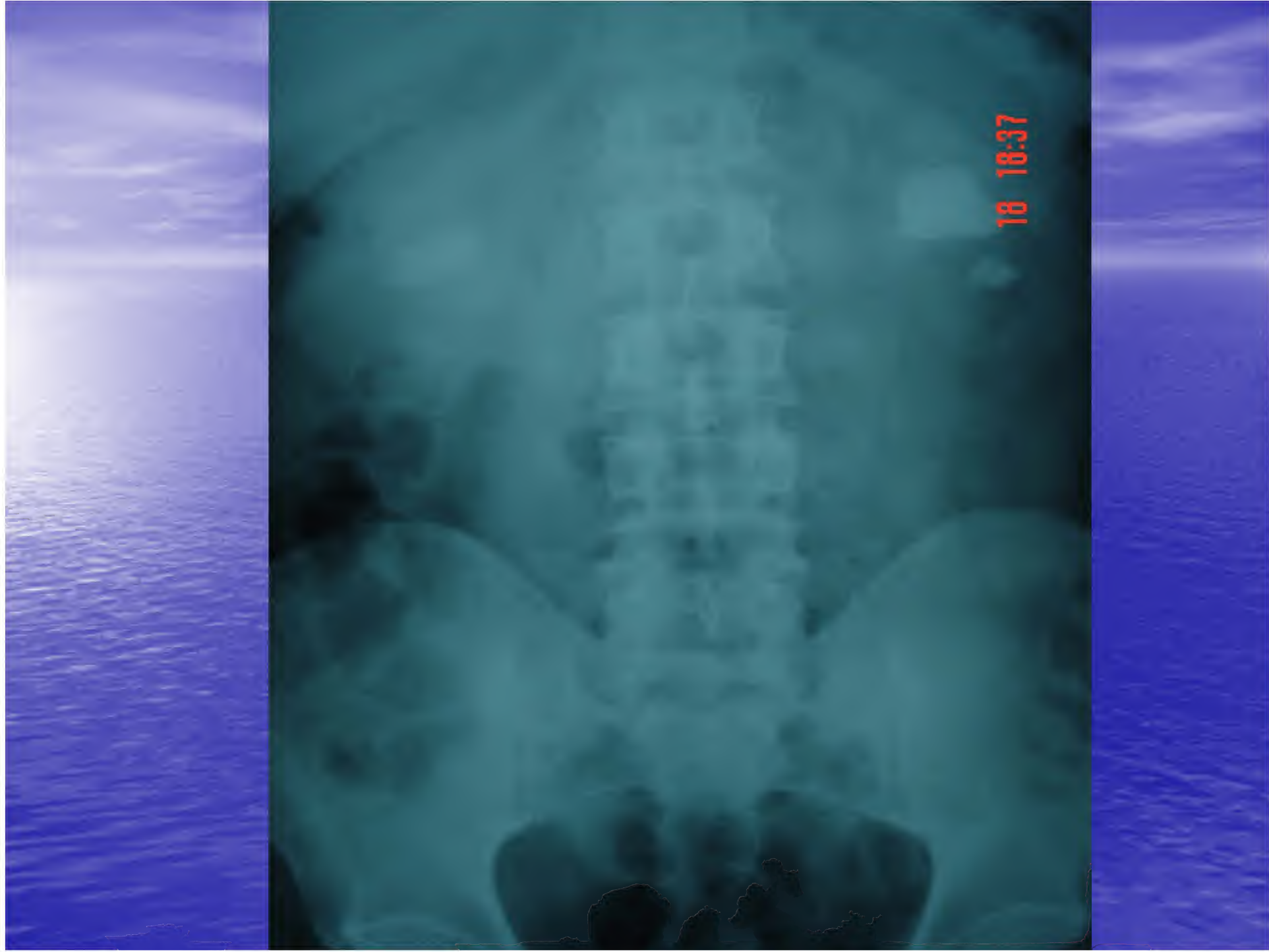

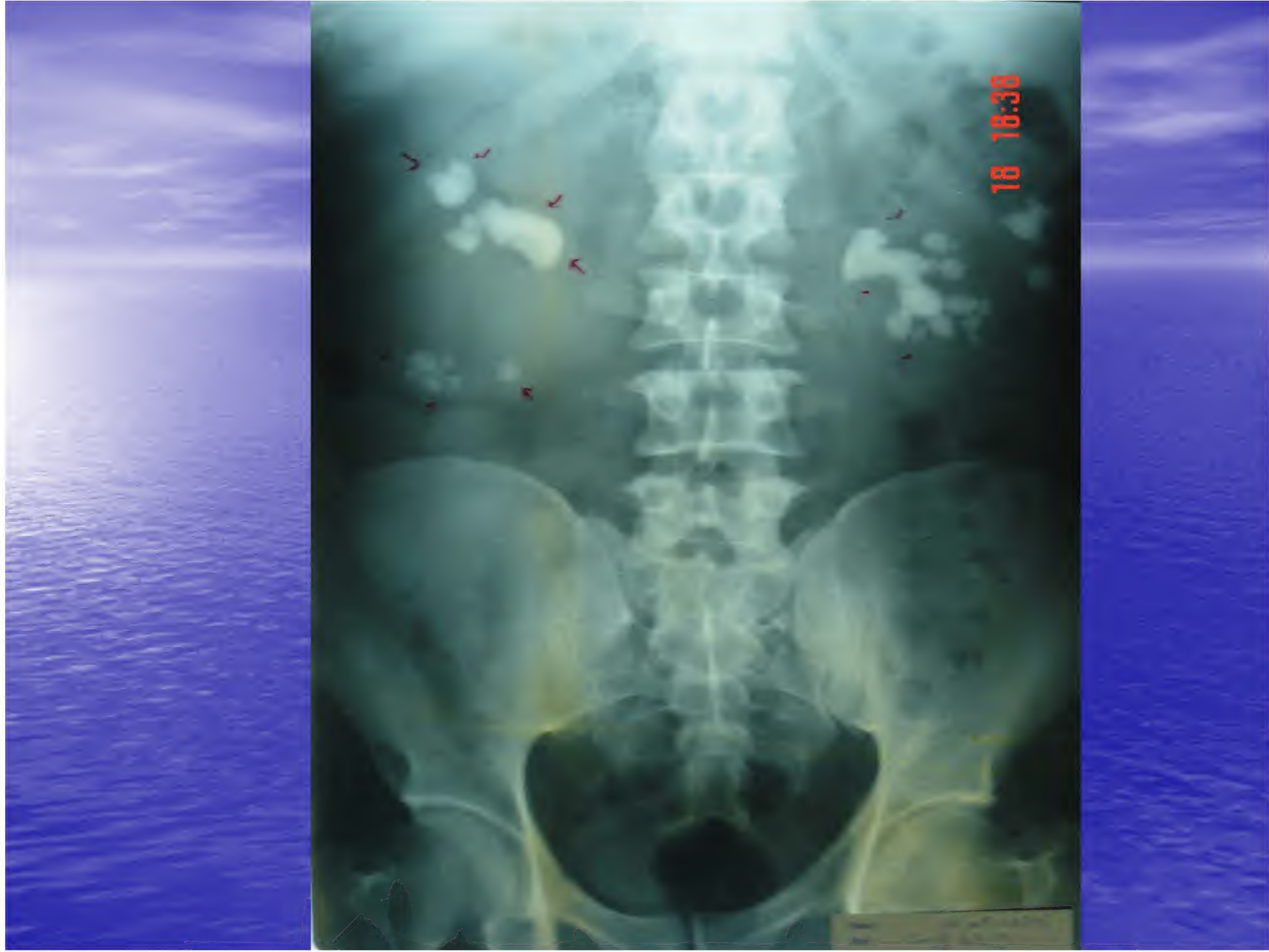

0521  
1-2003  
PUT

18 18:39





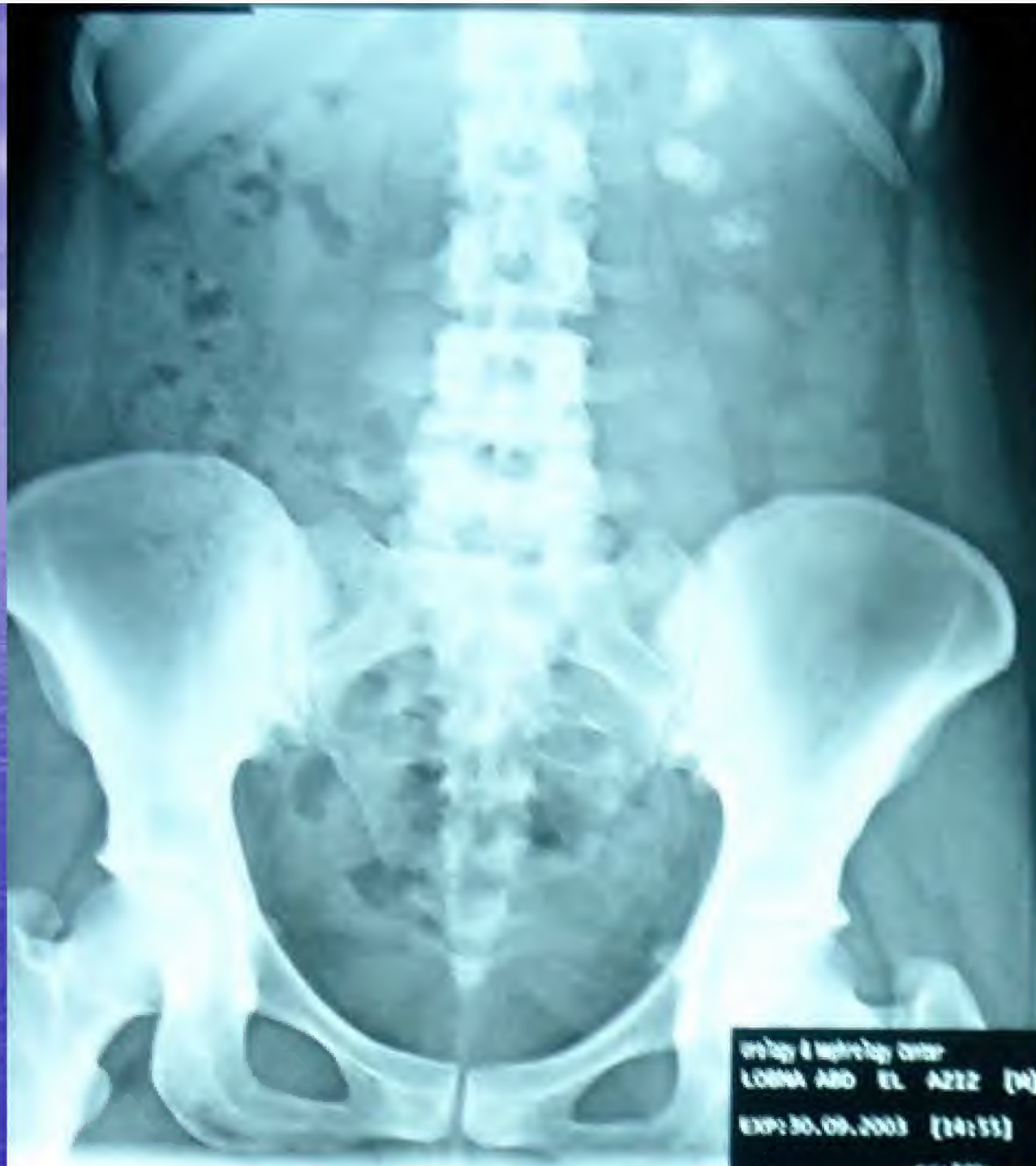

Ortho & Spine Center  
LORNA ABO EL A212 (M)  
EXP: 30.09.2003 (14:55)







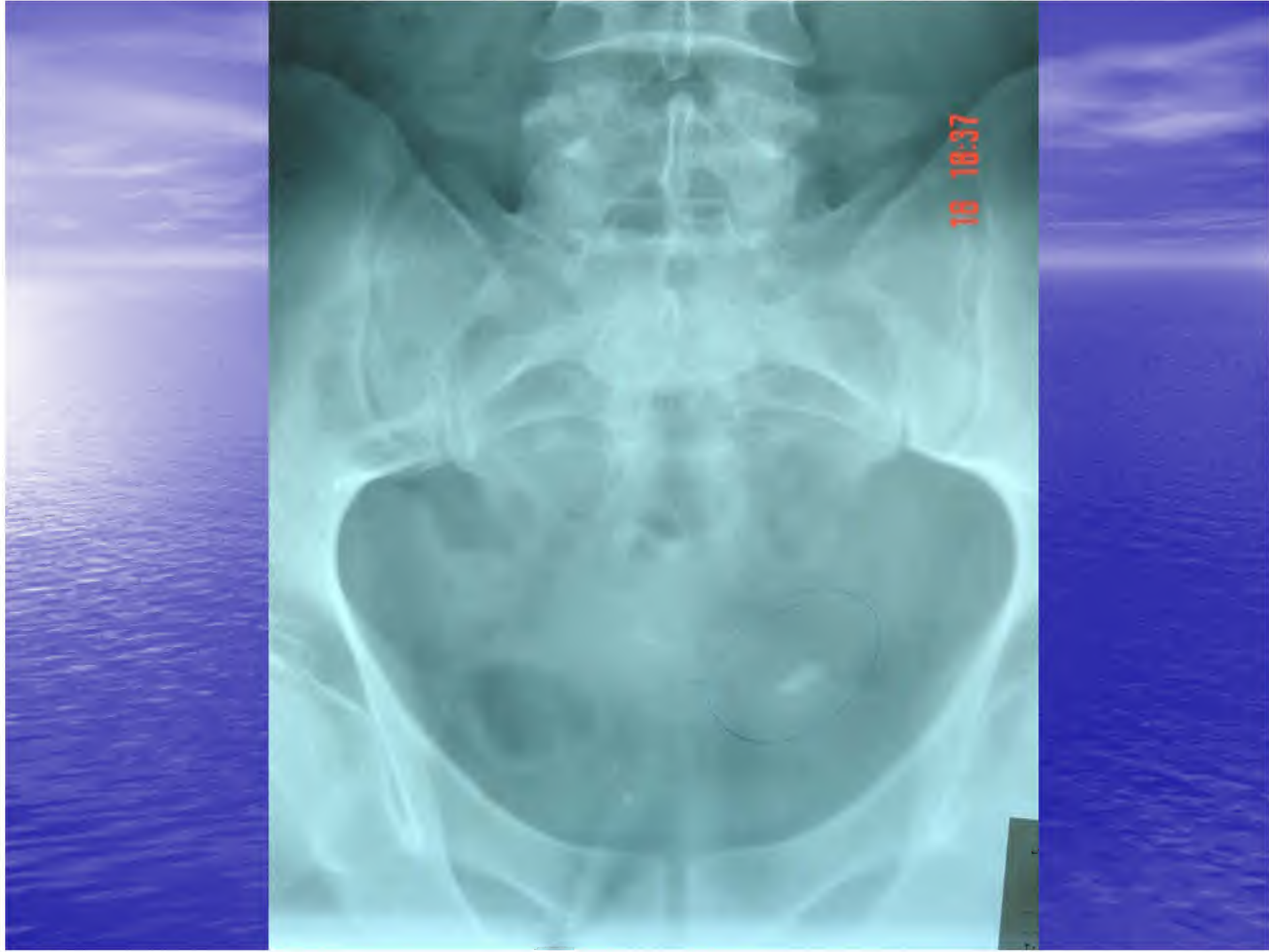

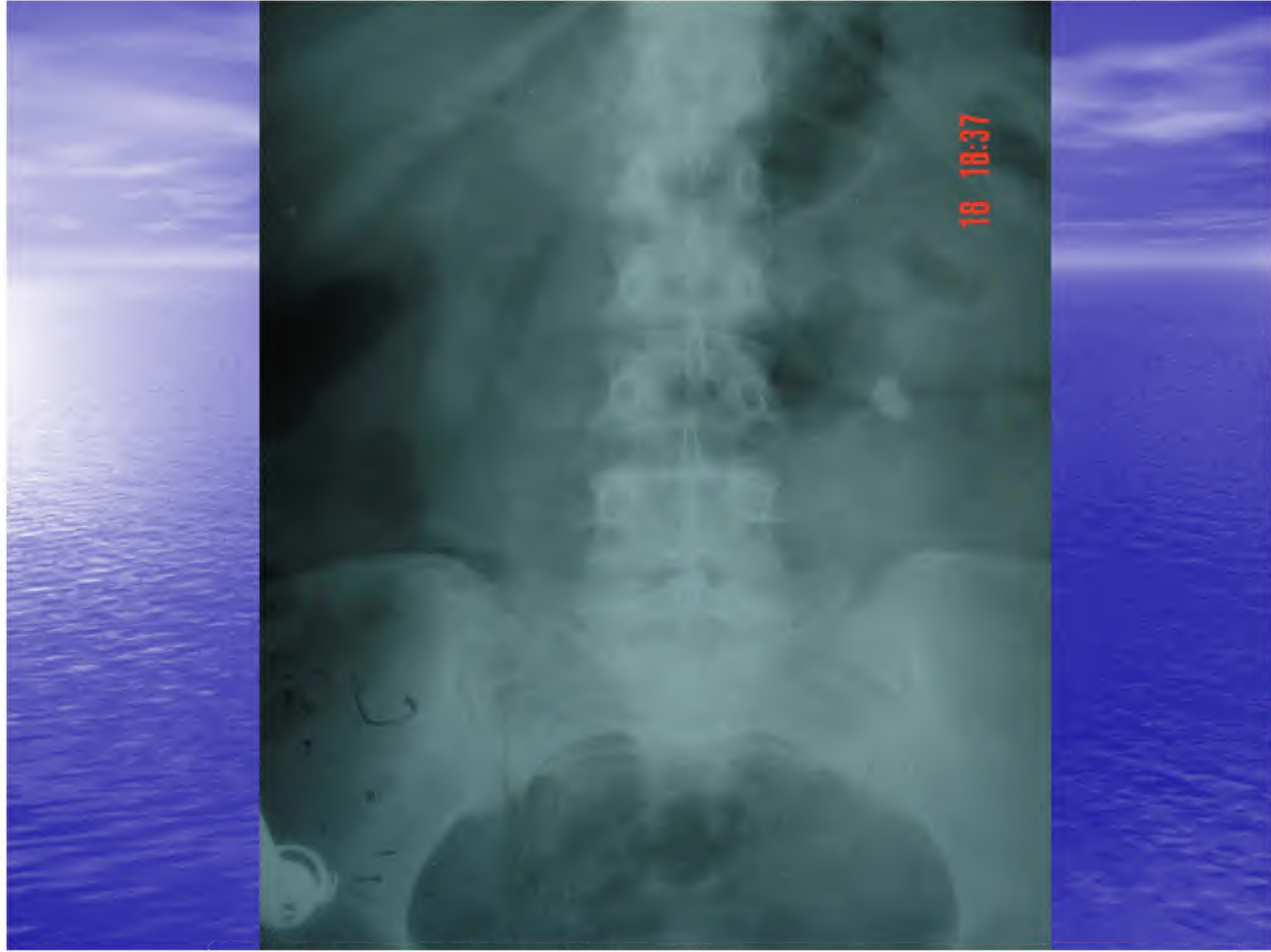

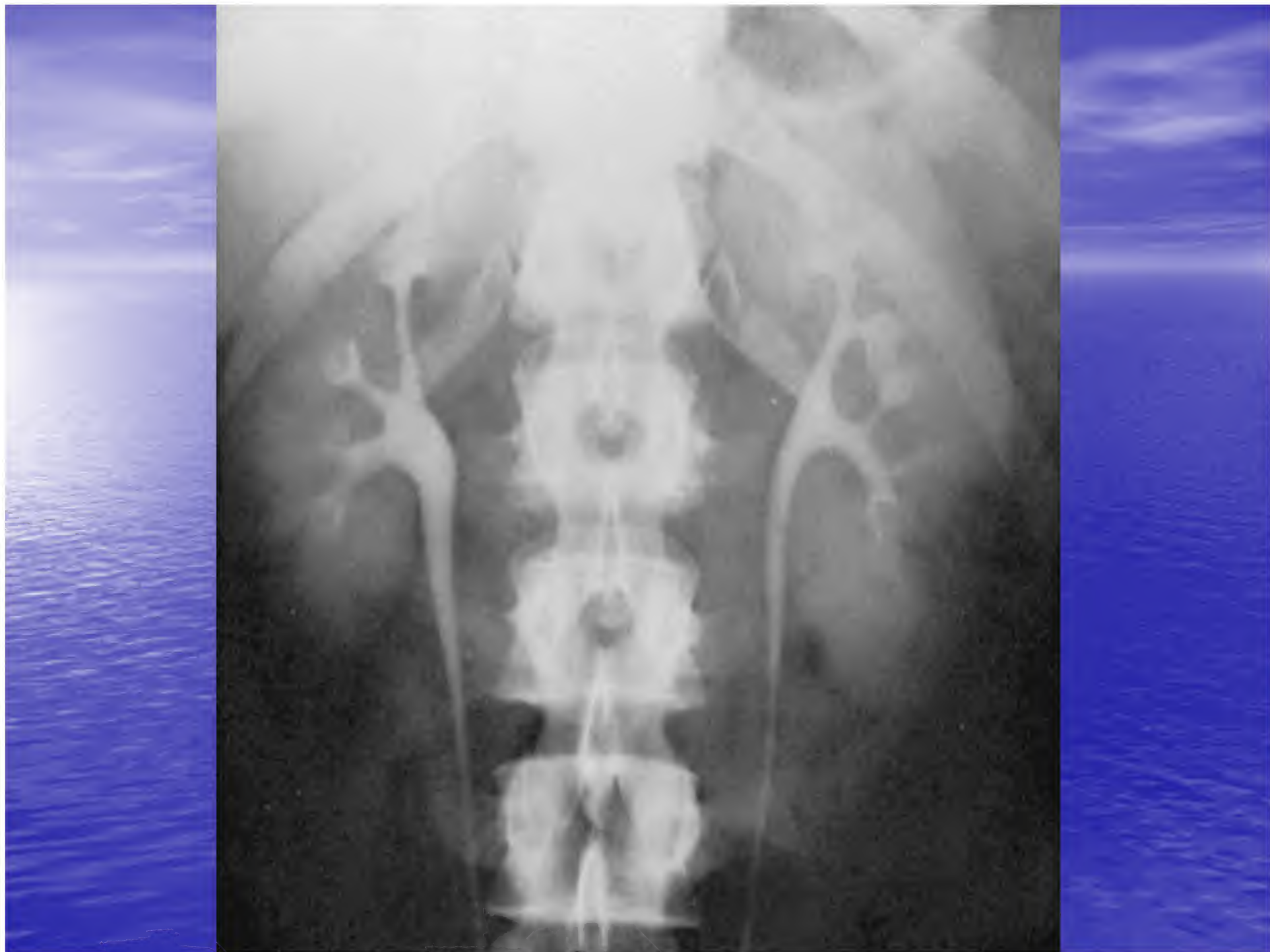

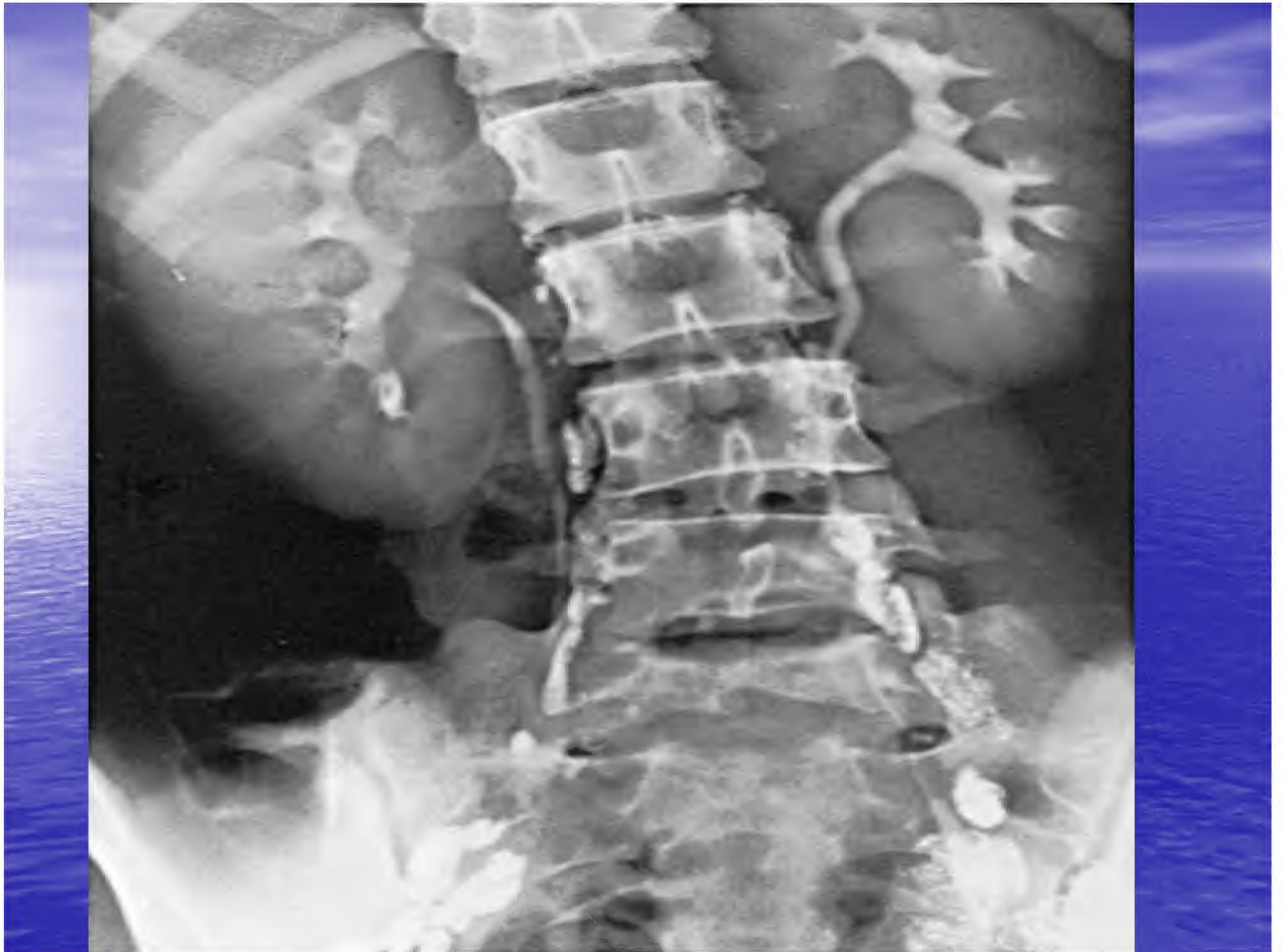

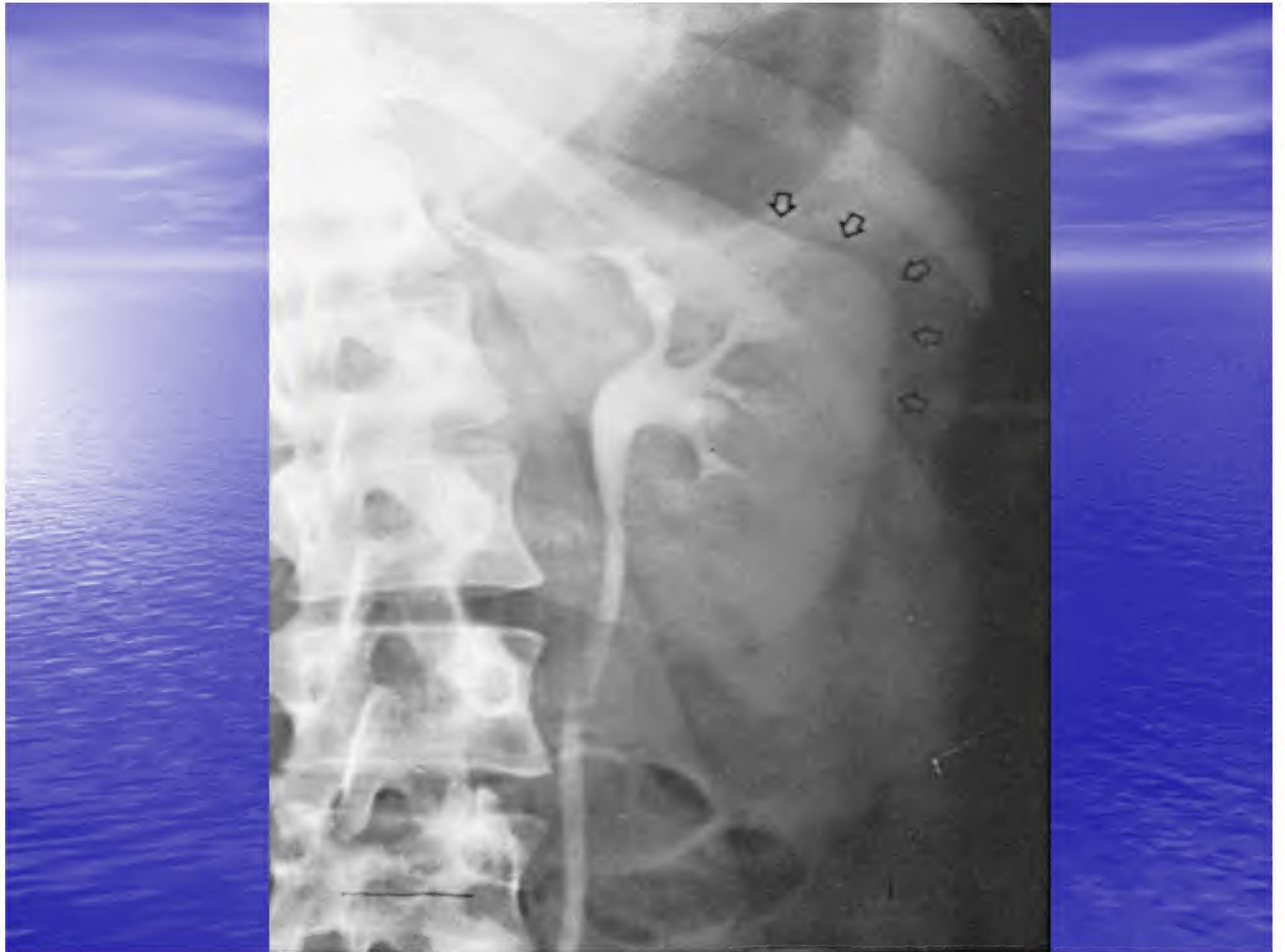

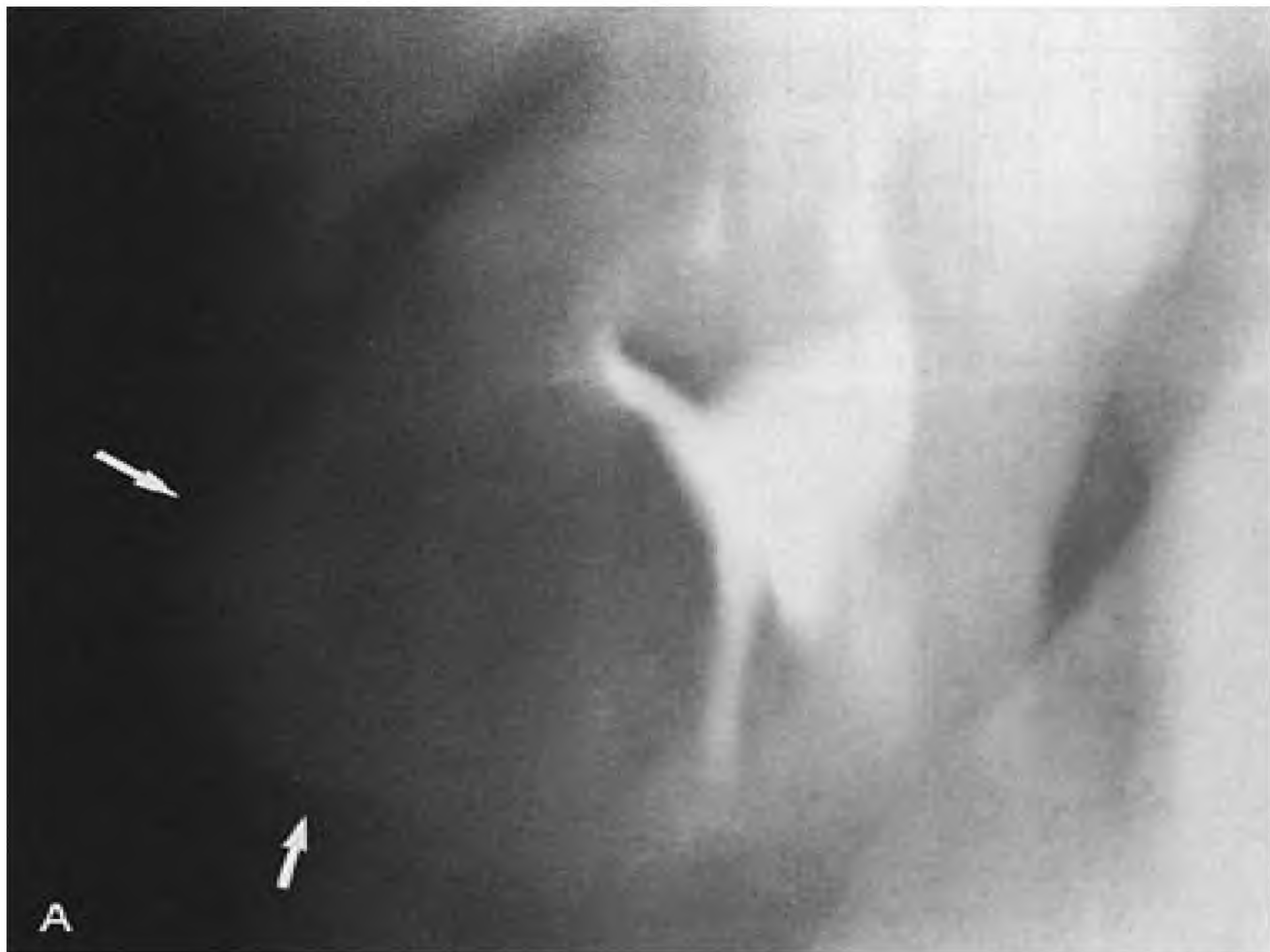

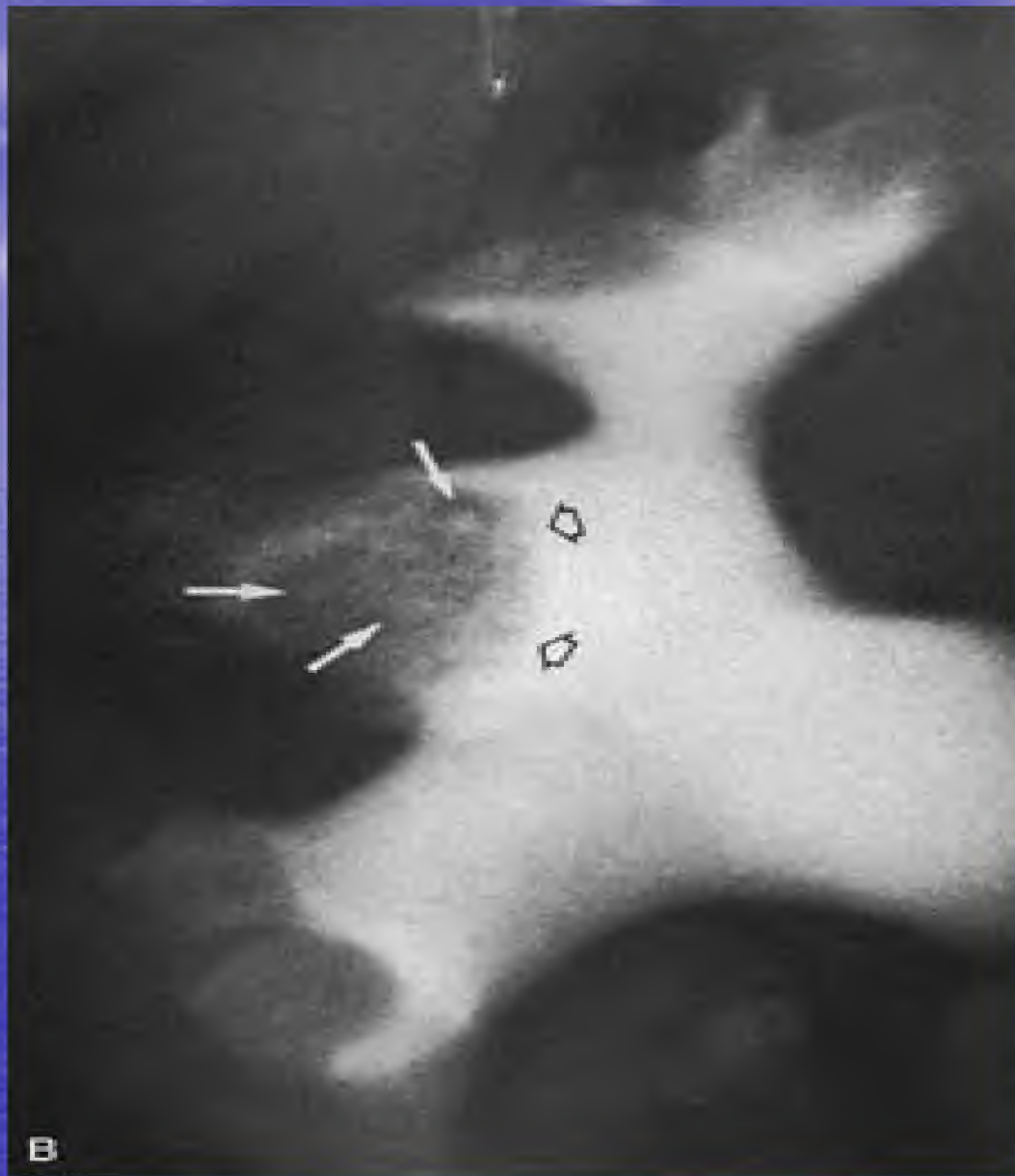

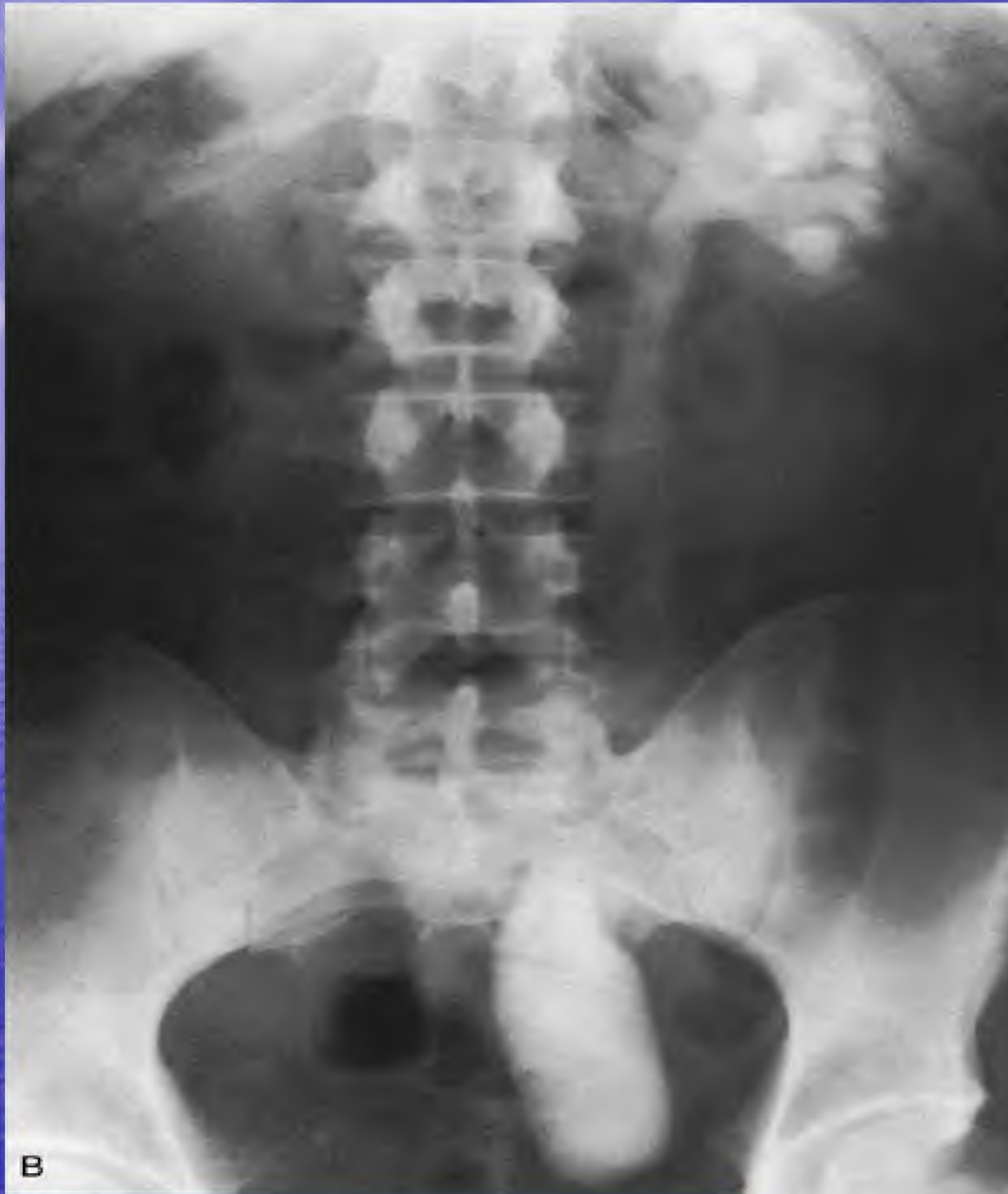

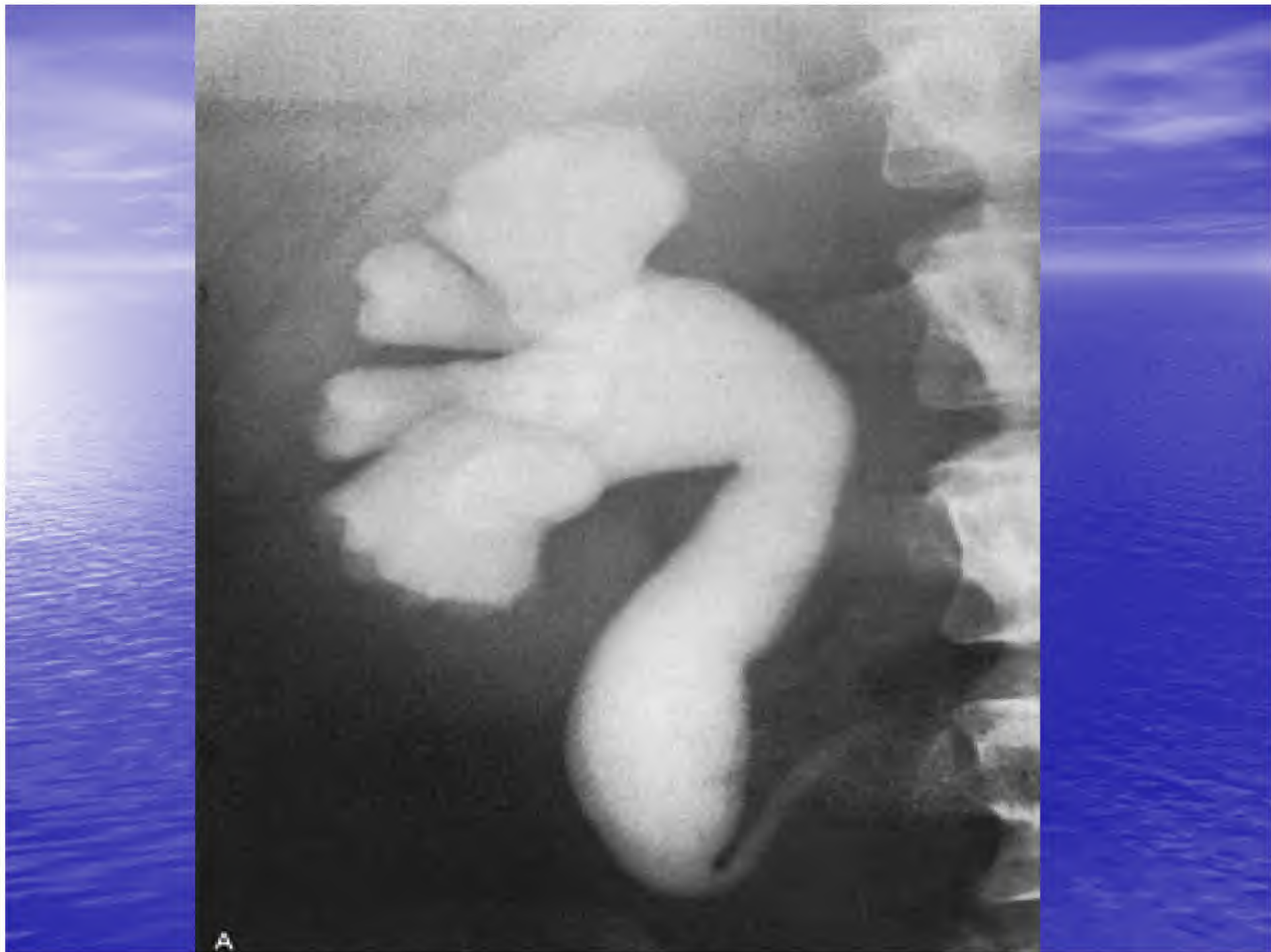

A





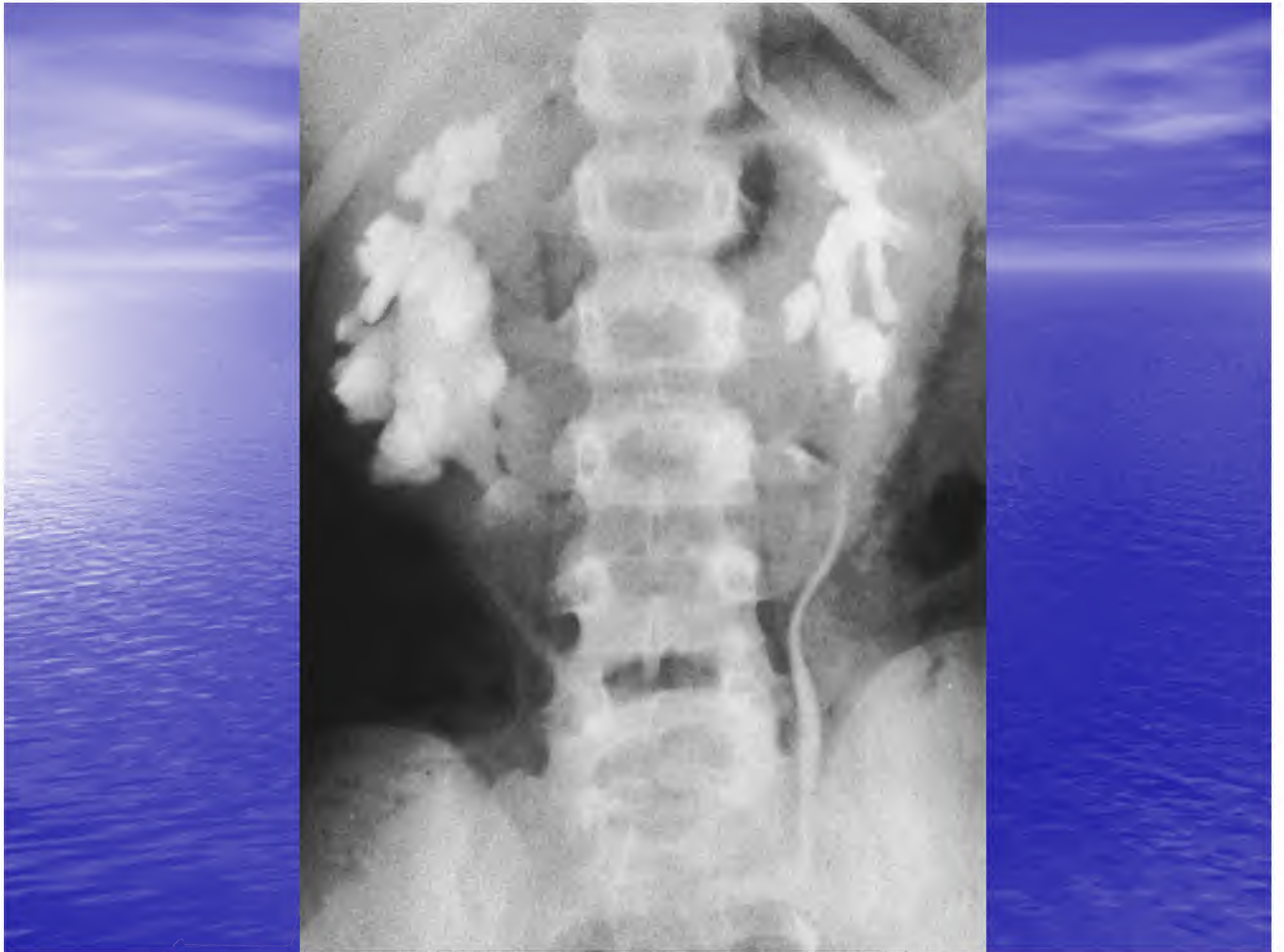

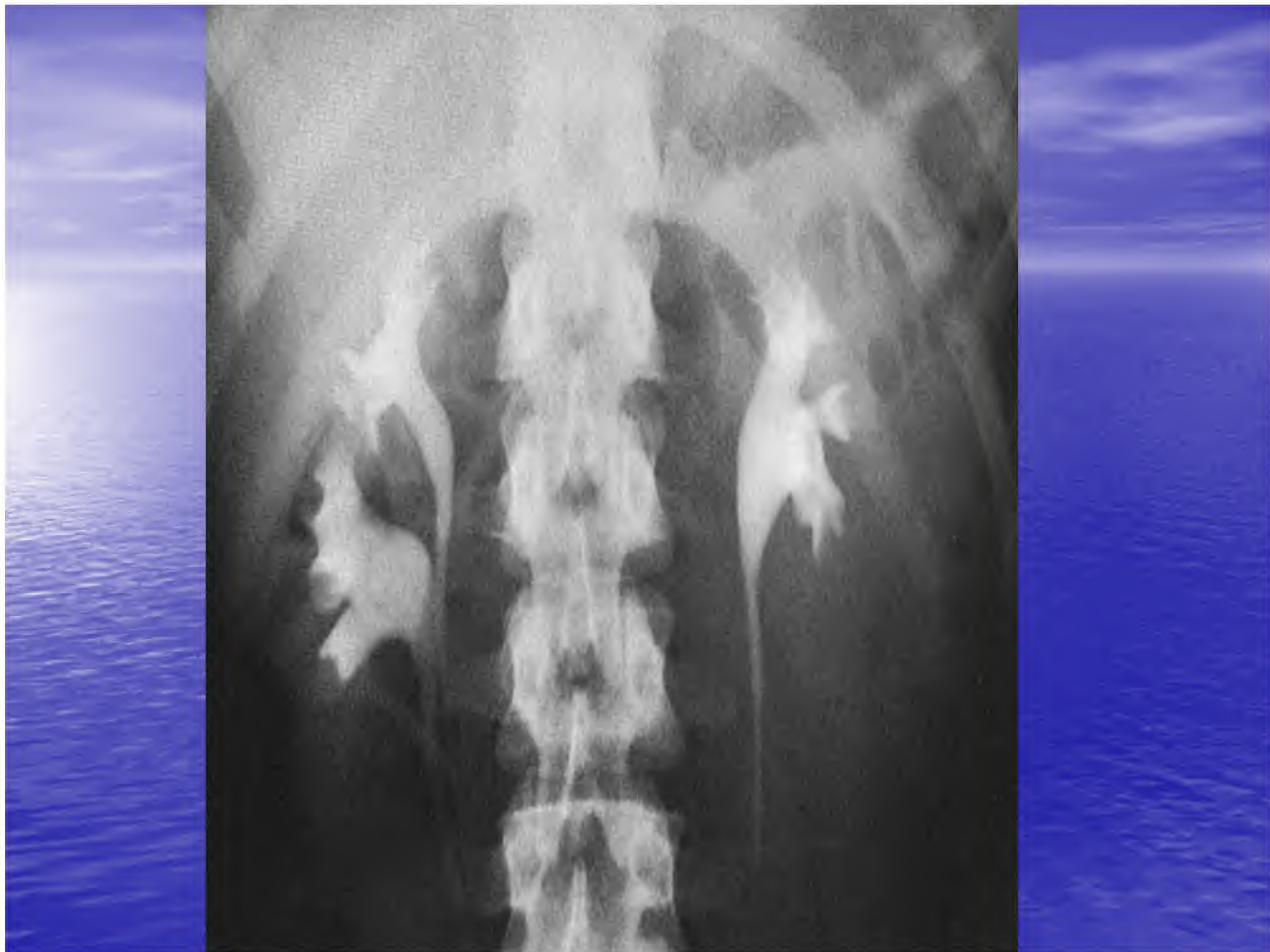

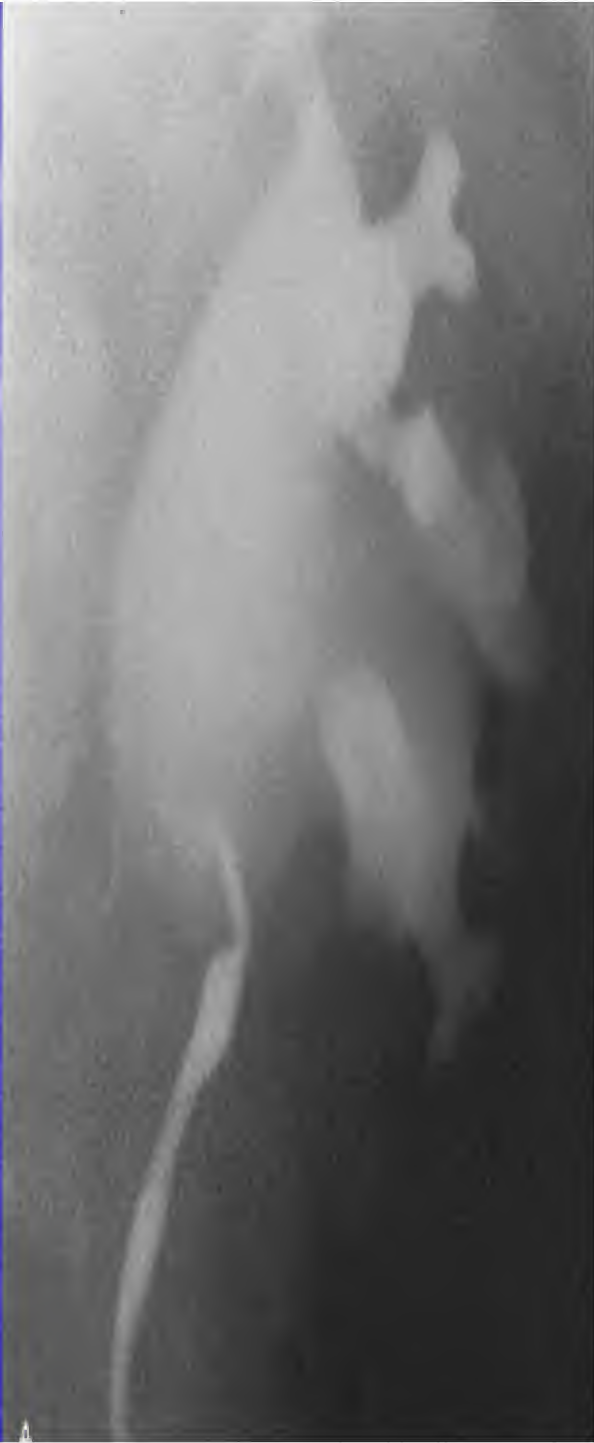

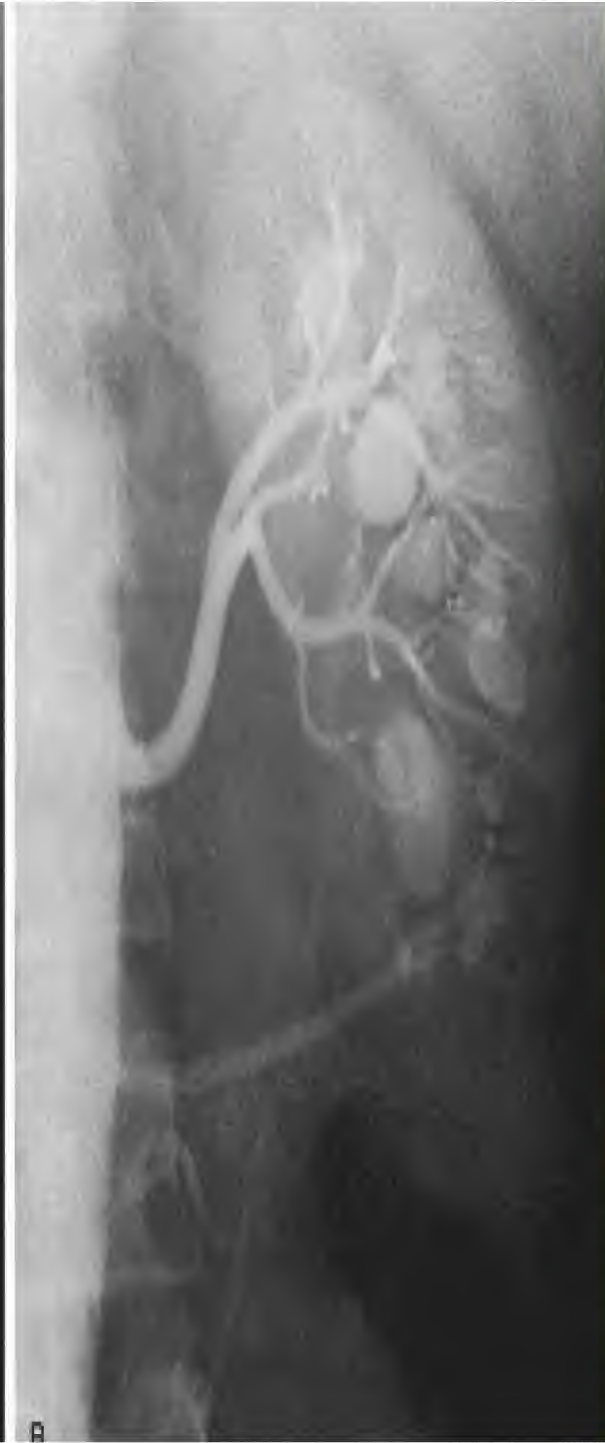

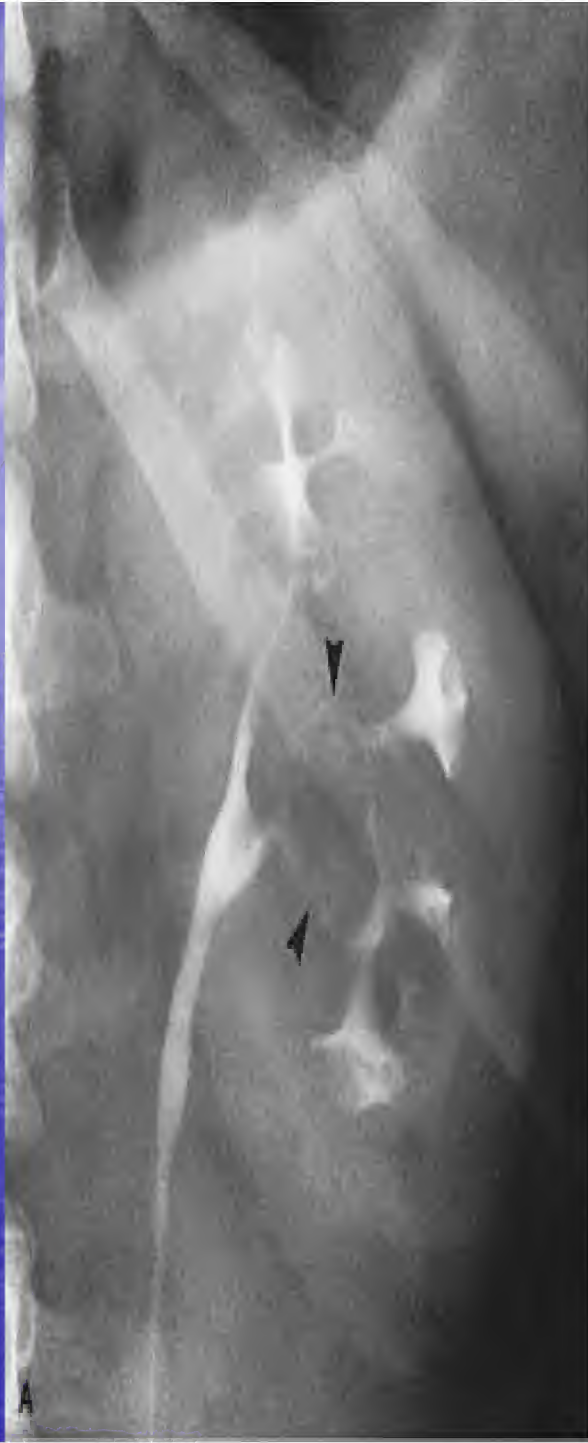

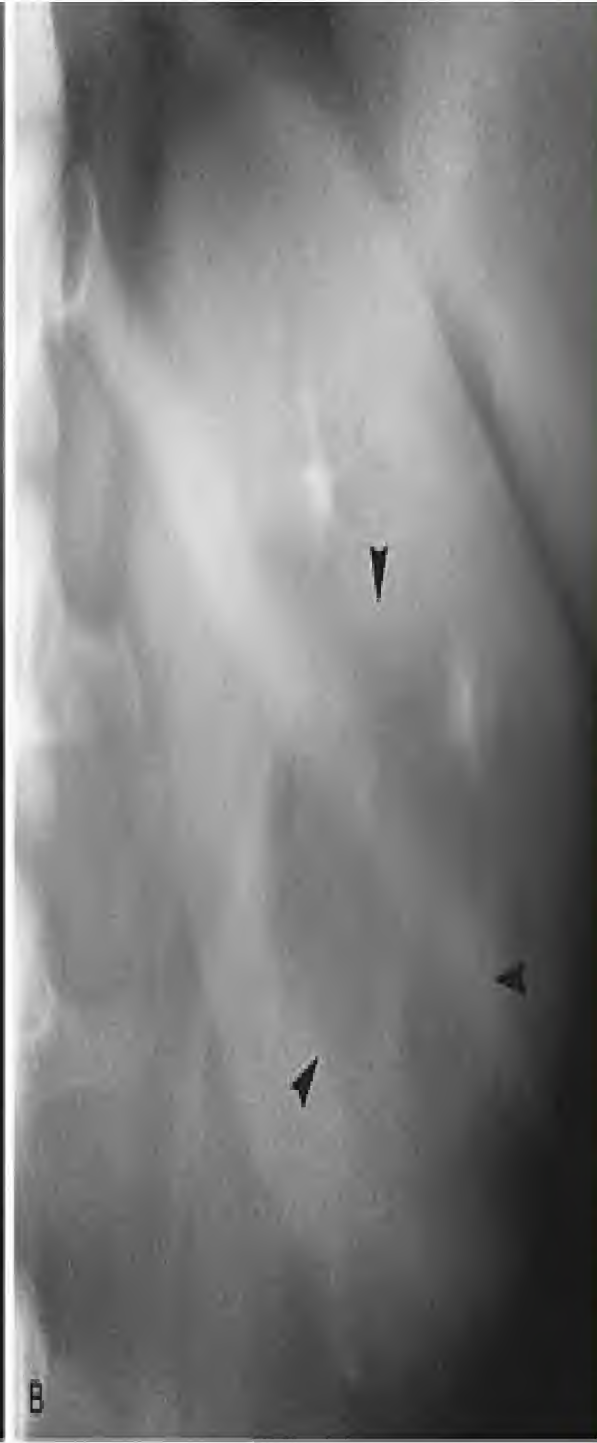

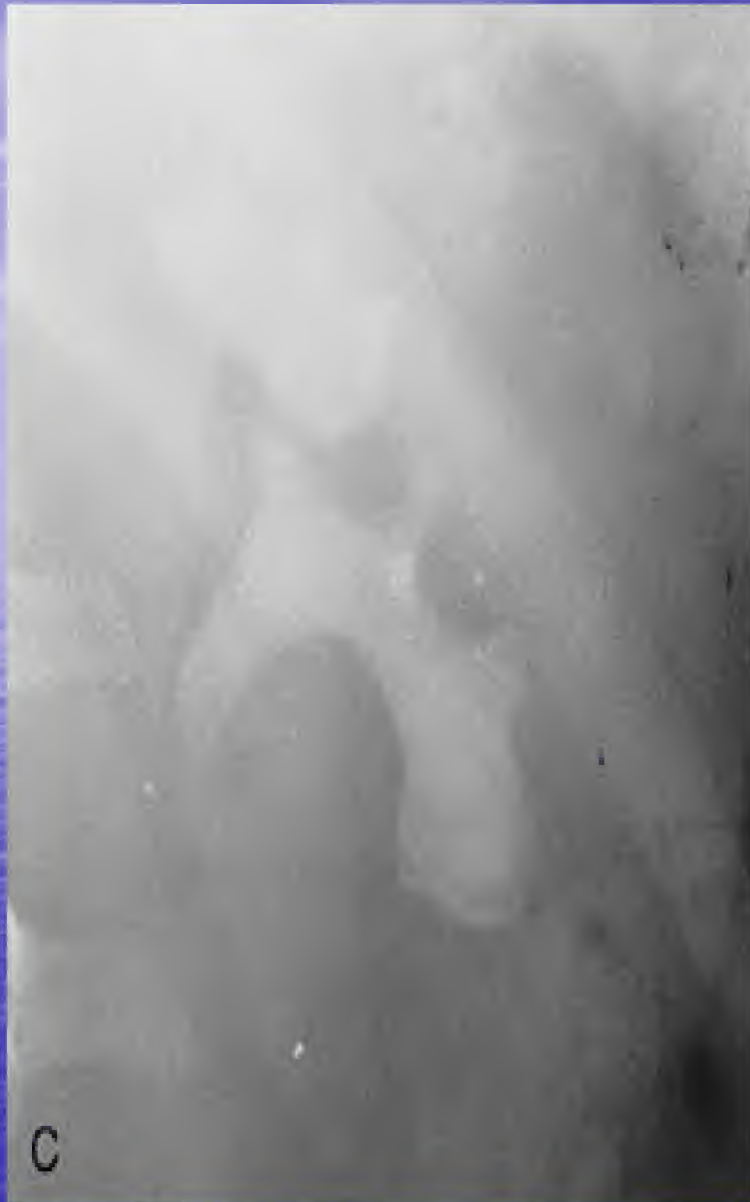

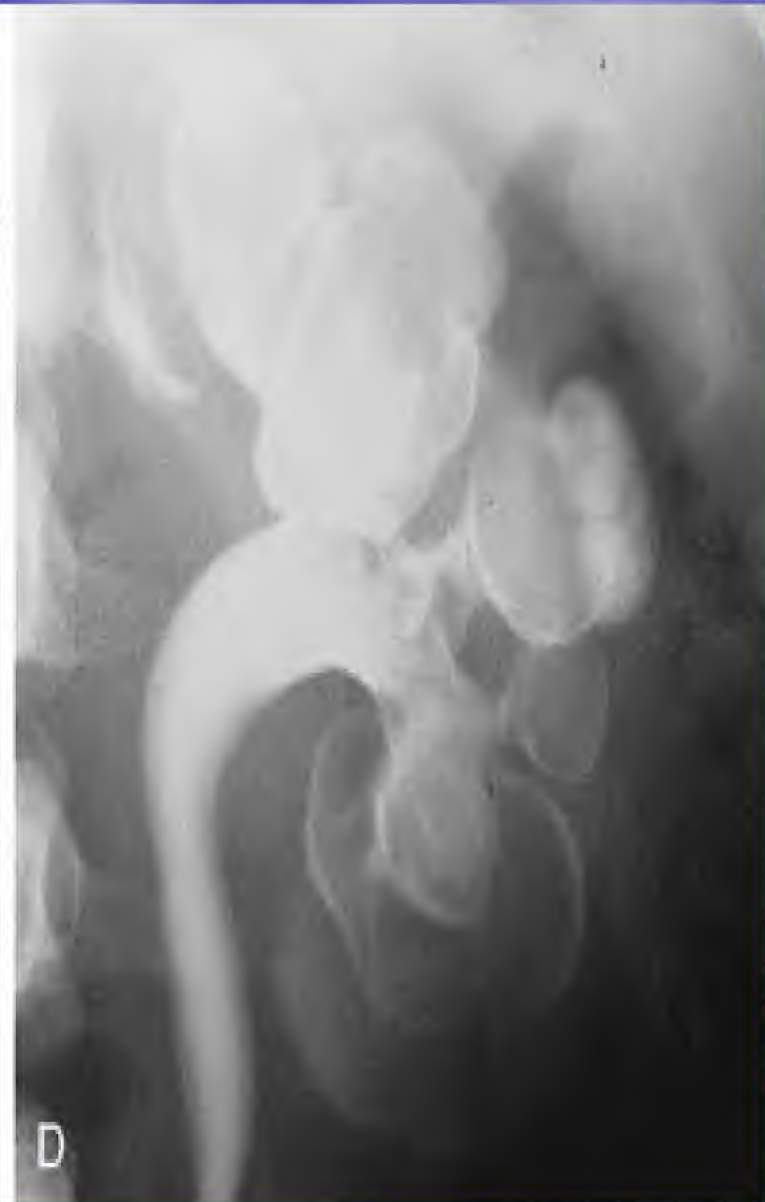

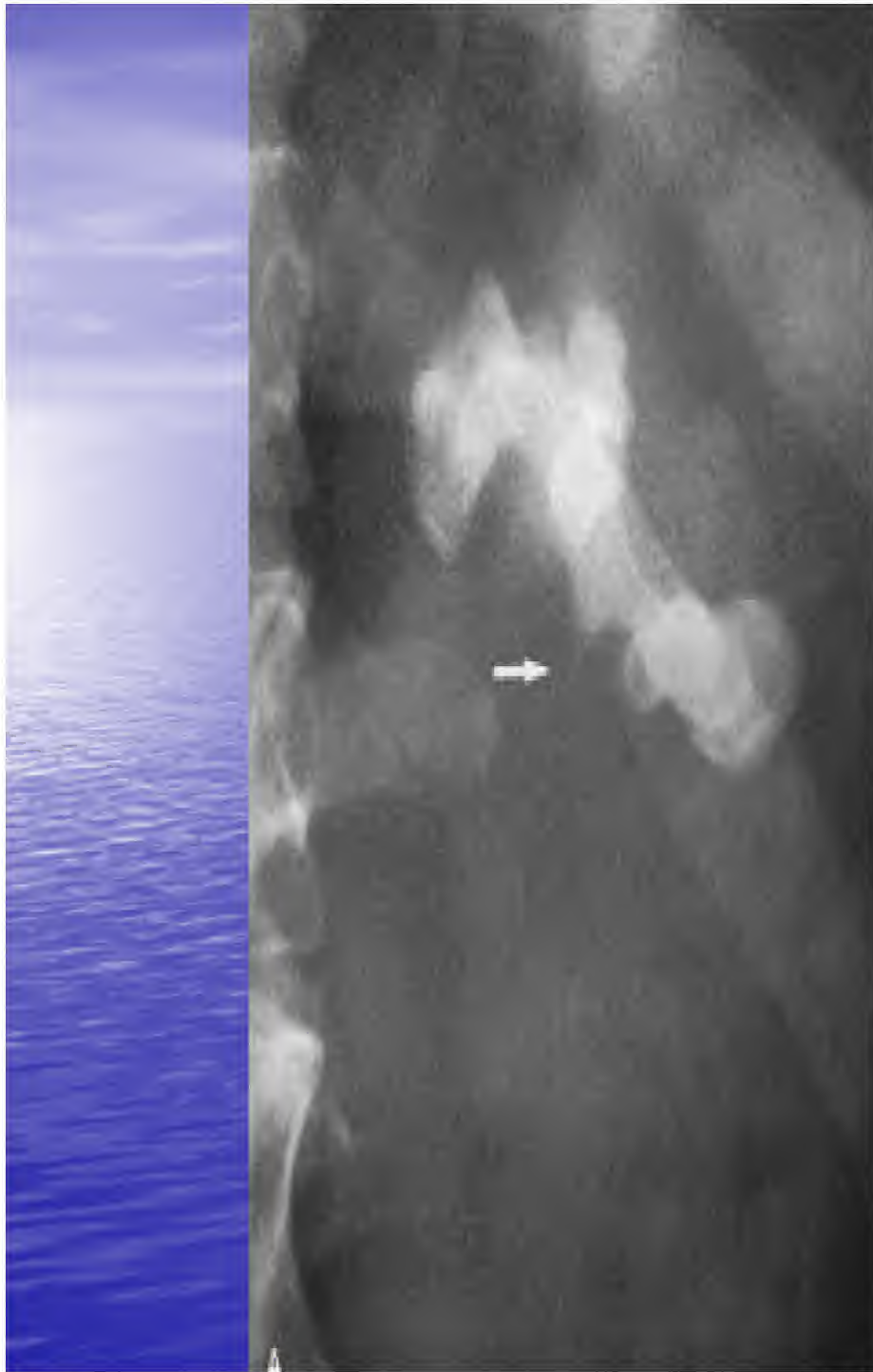

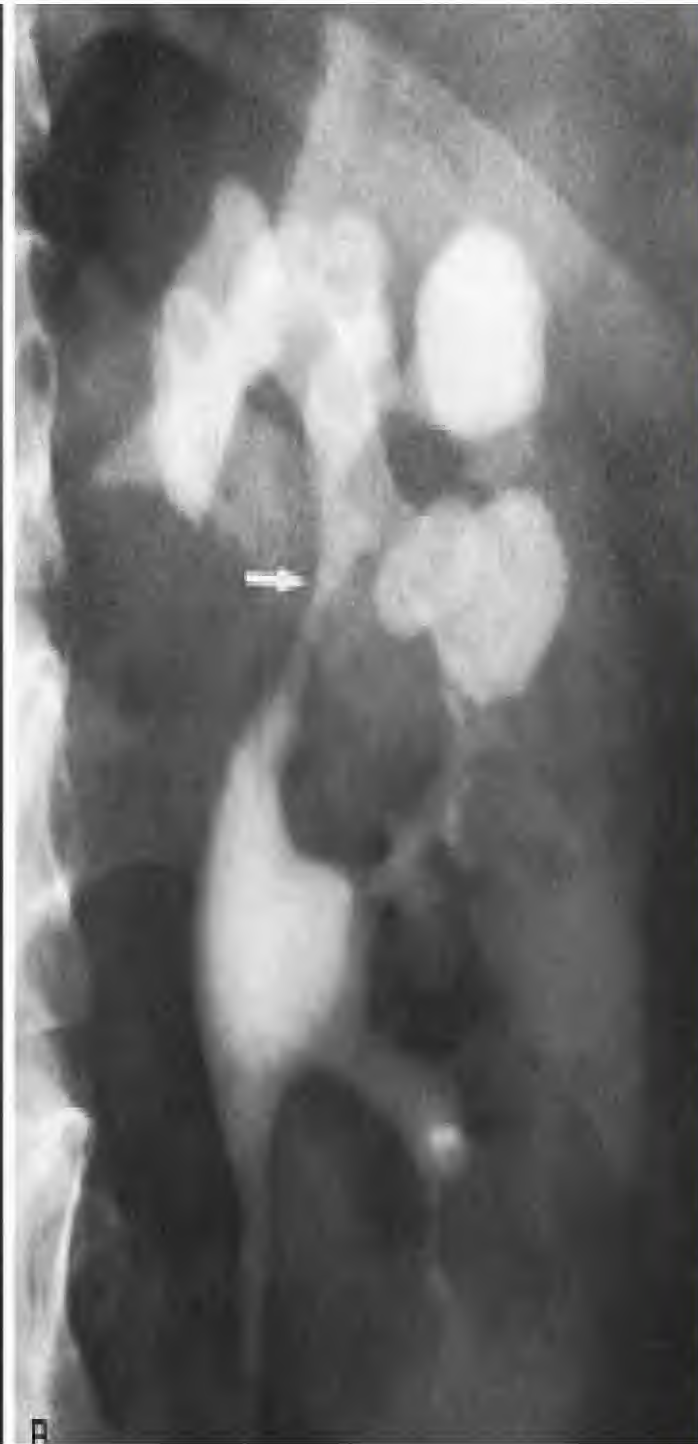

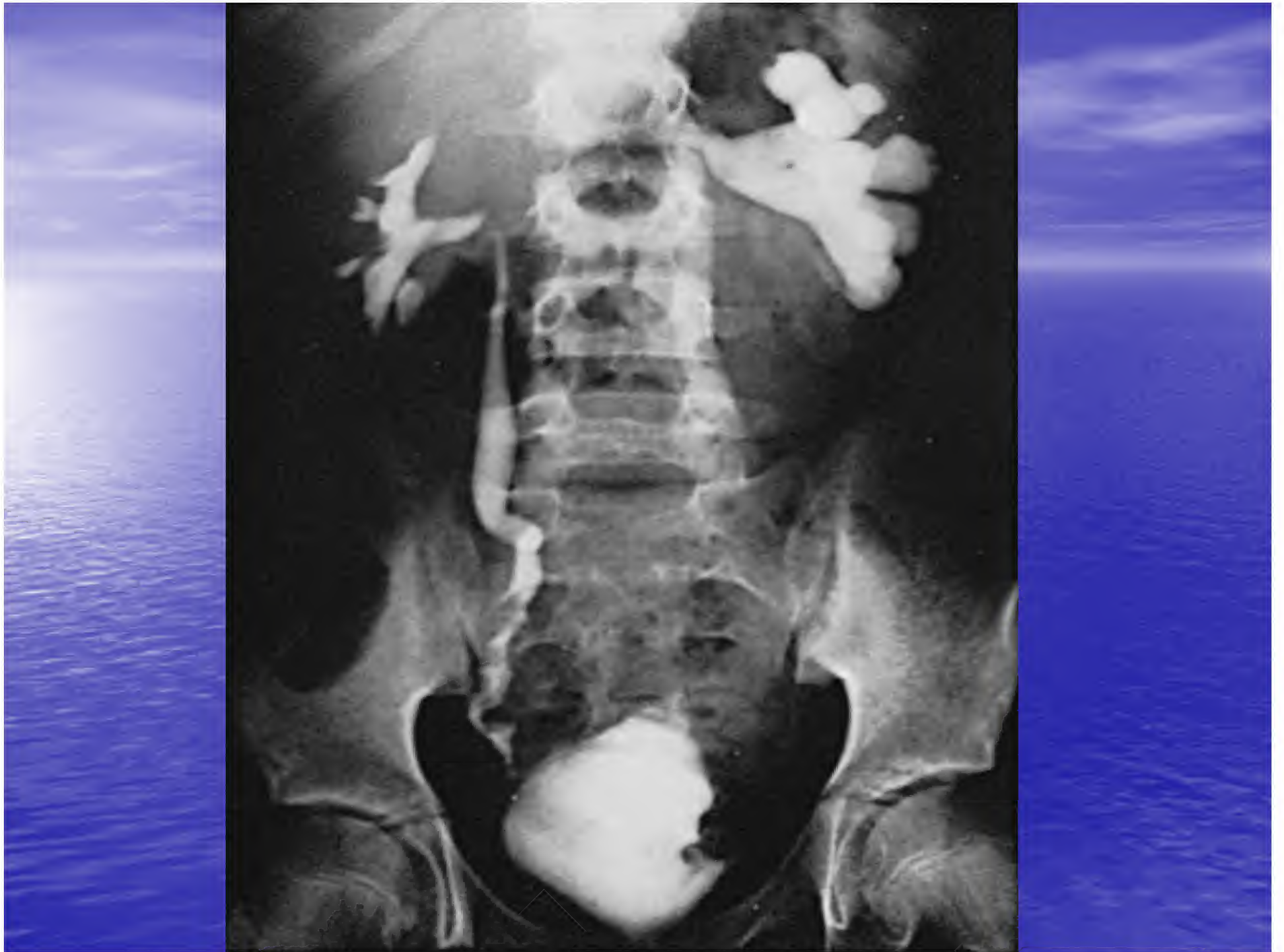

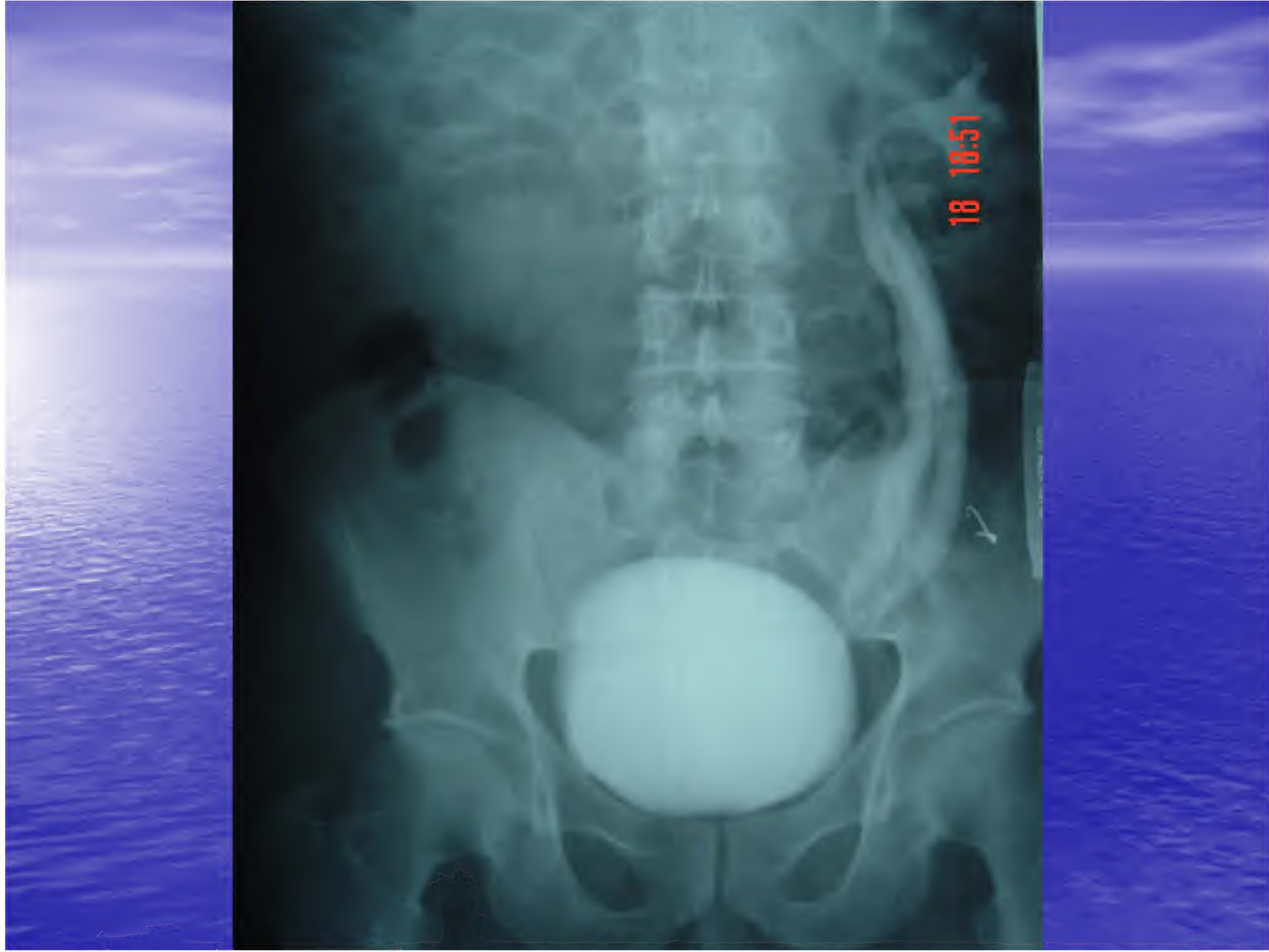

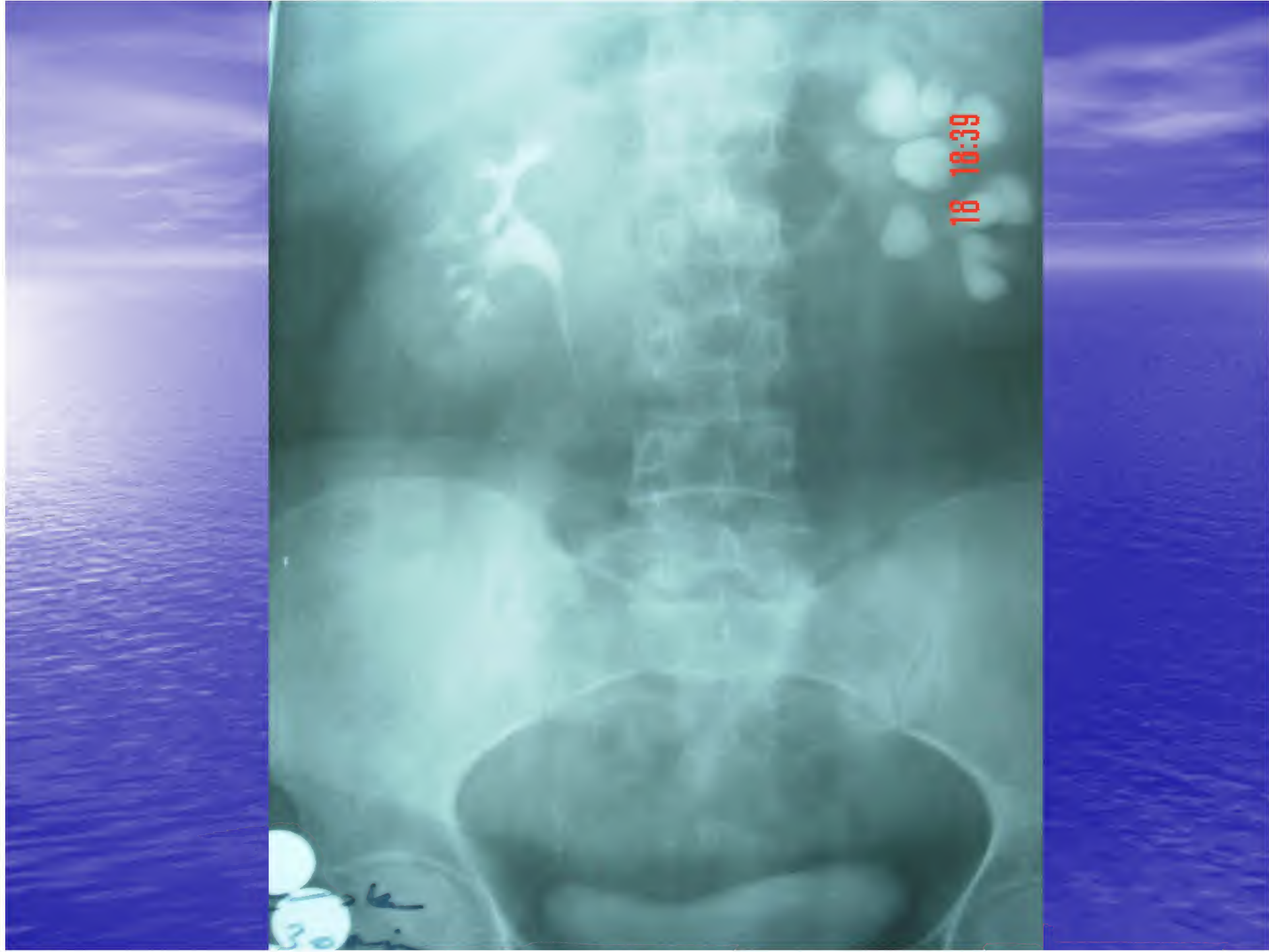

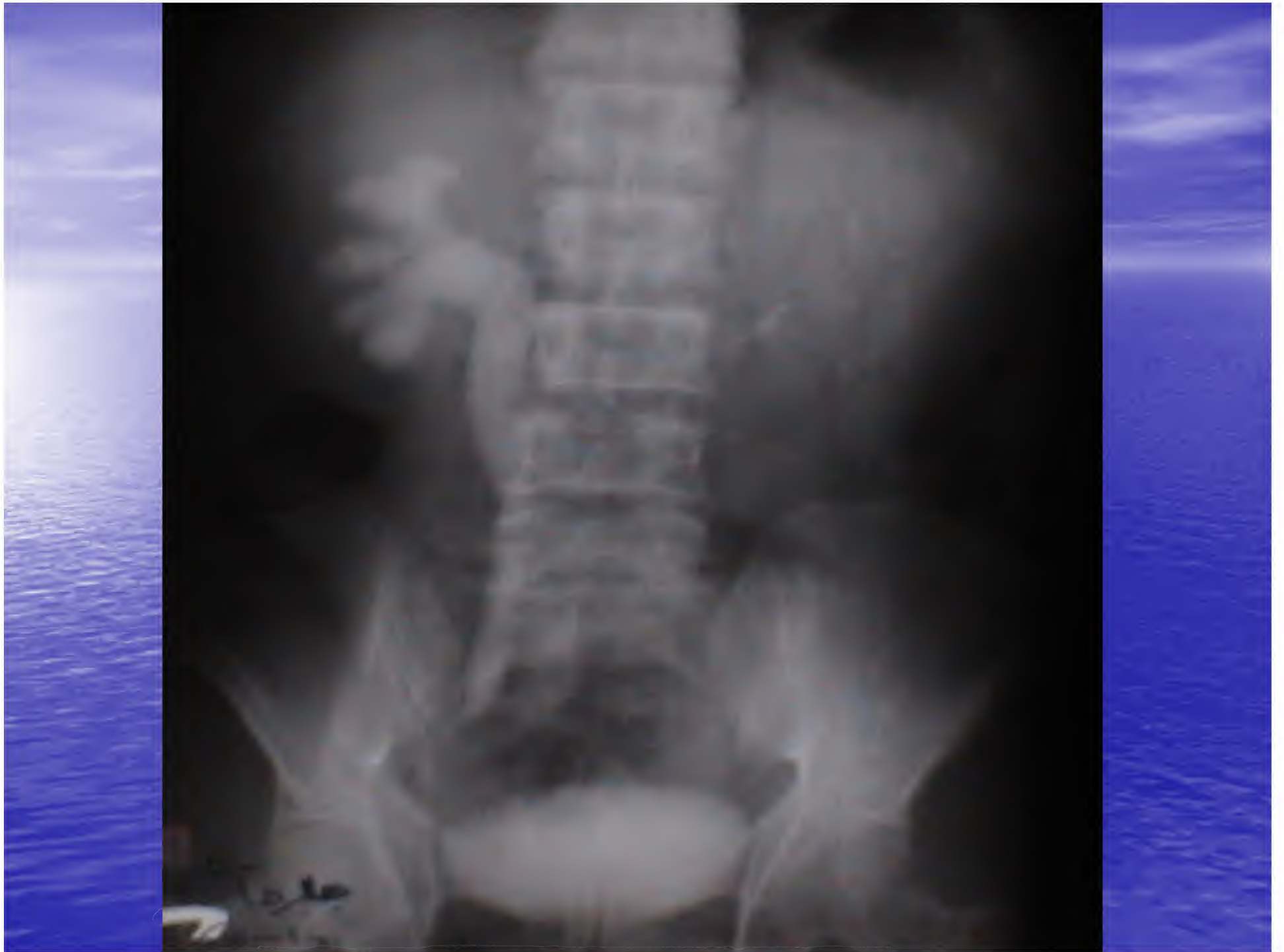

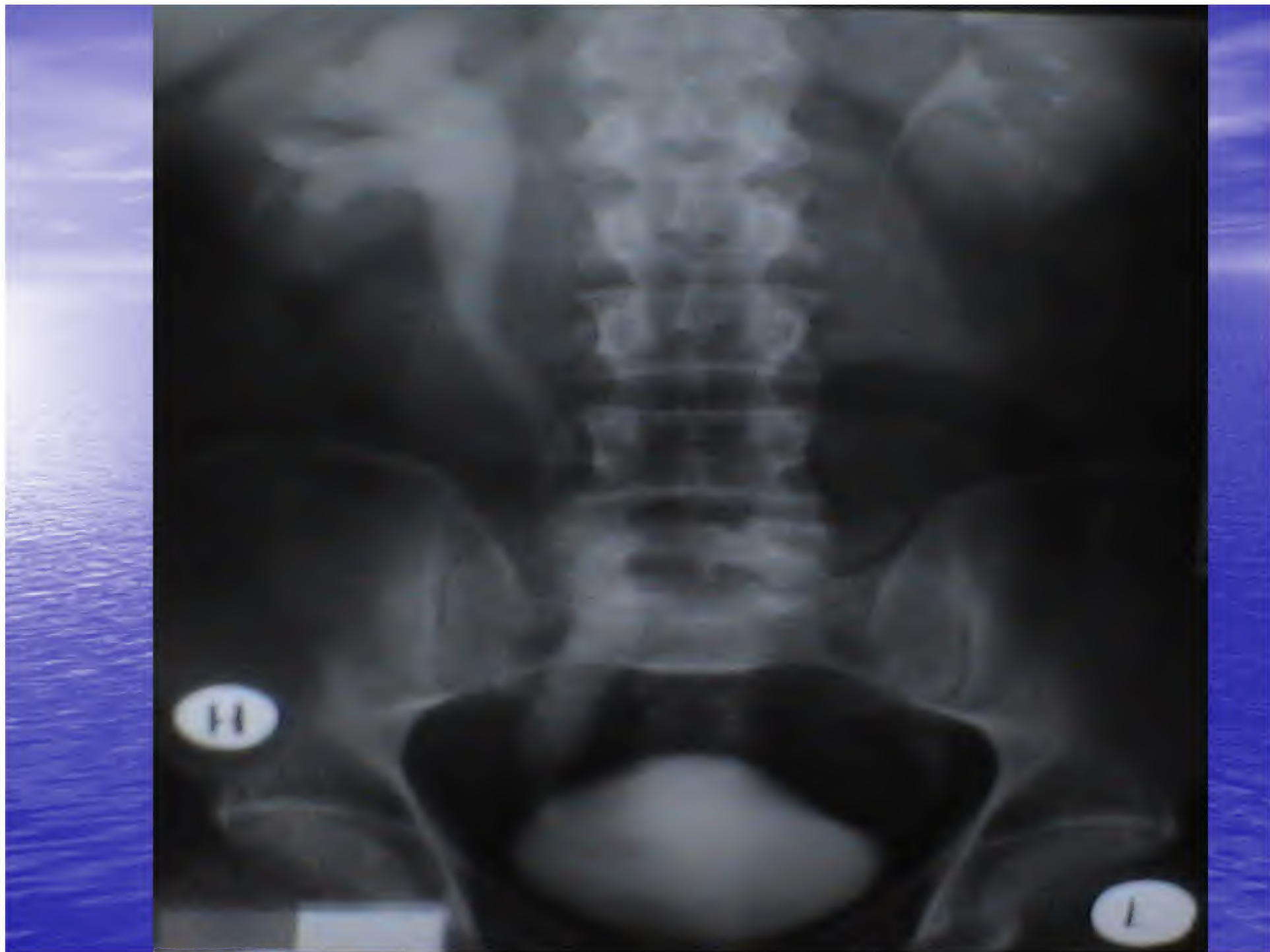

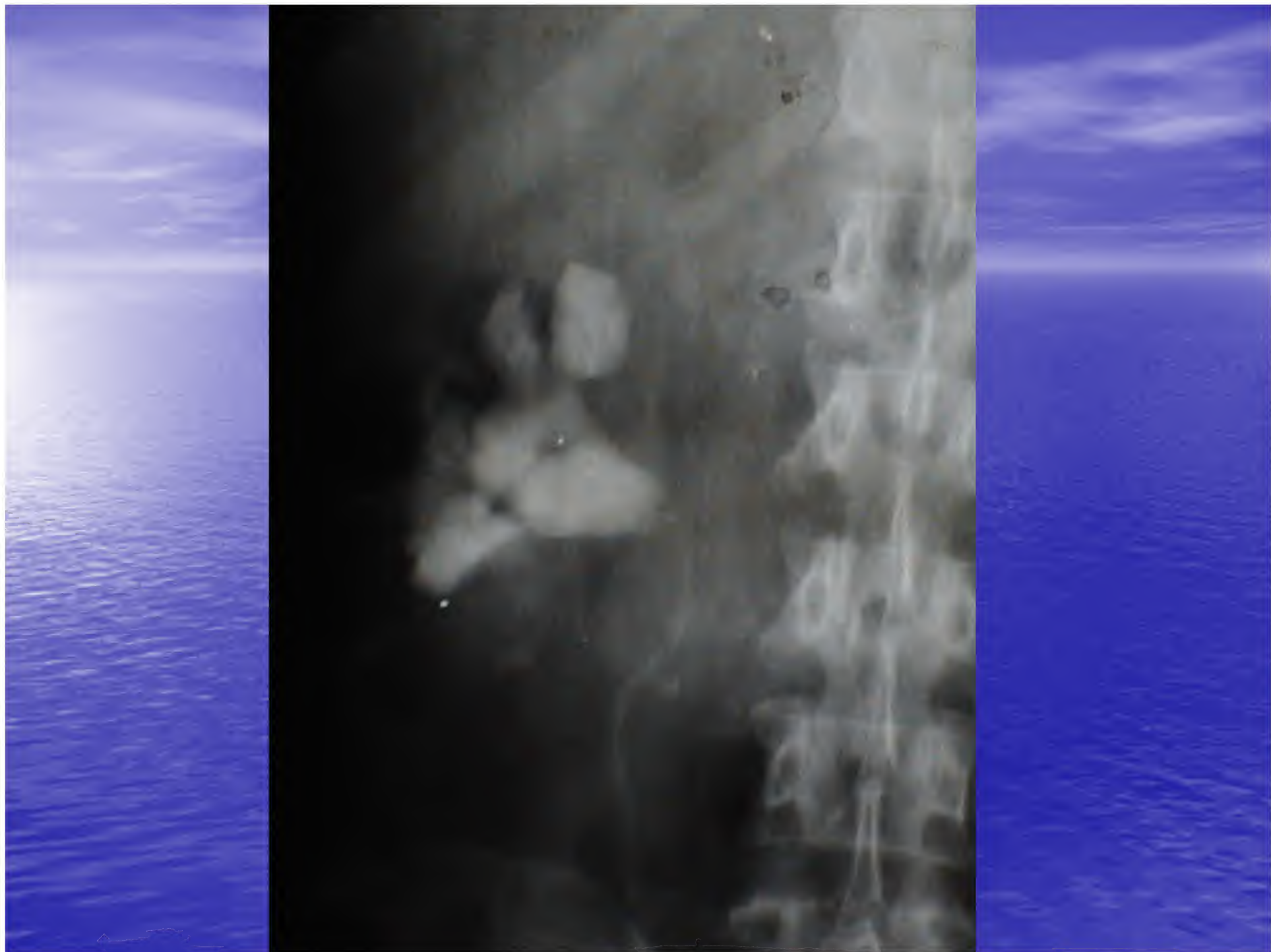

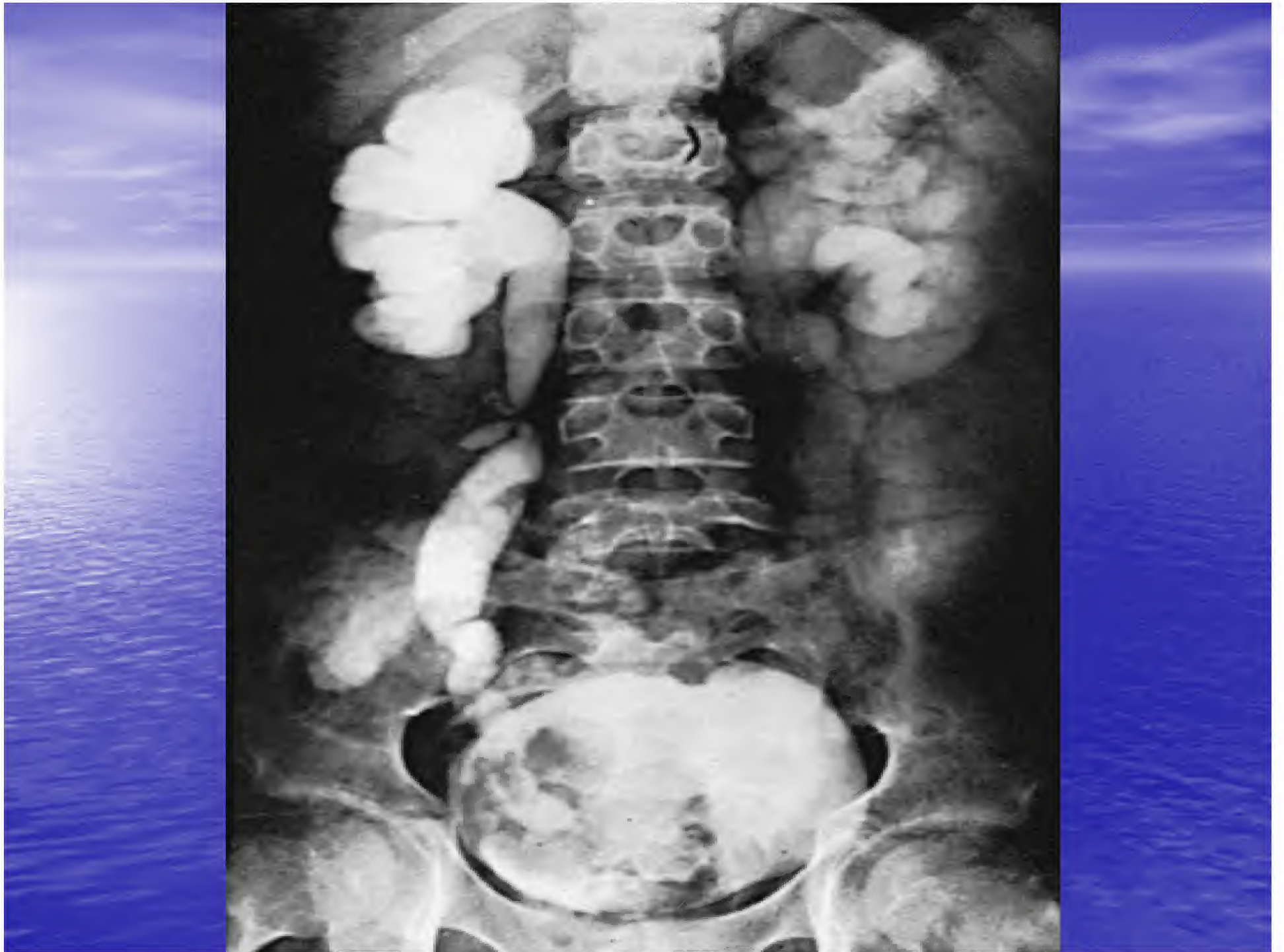

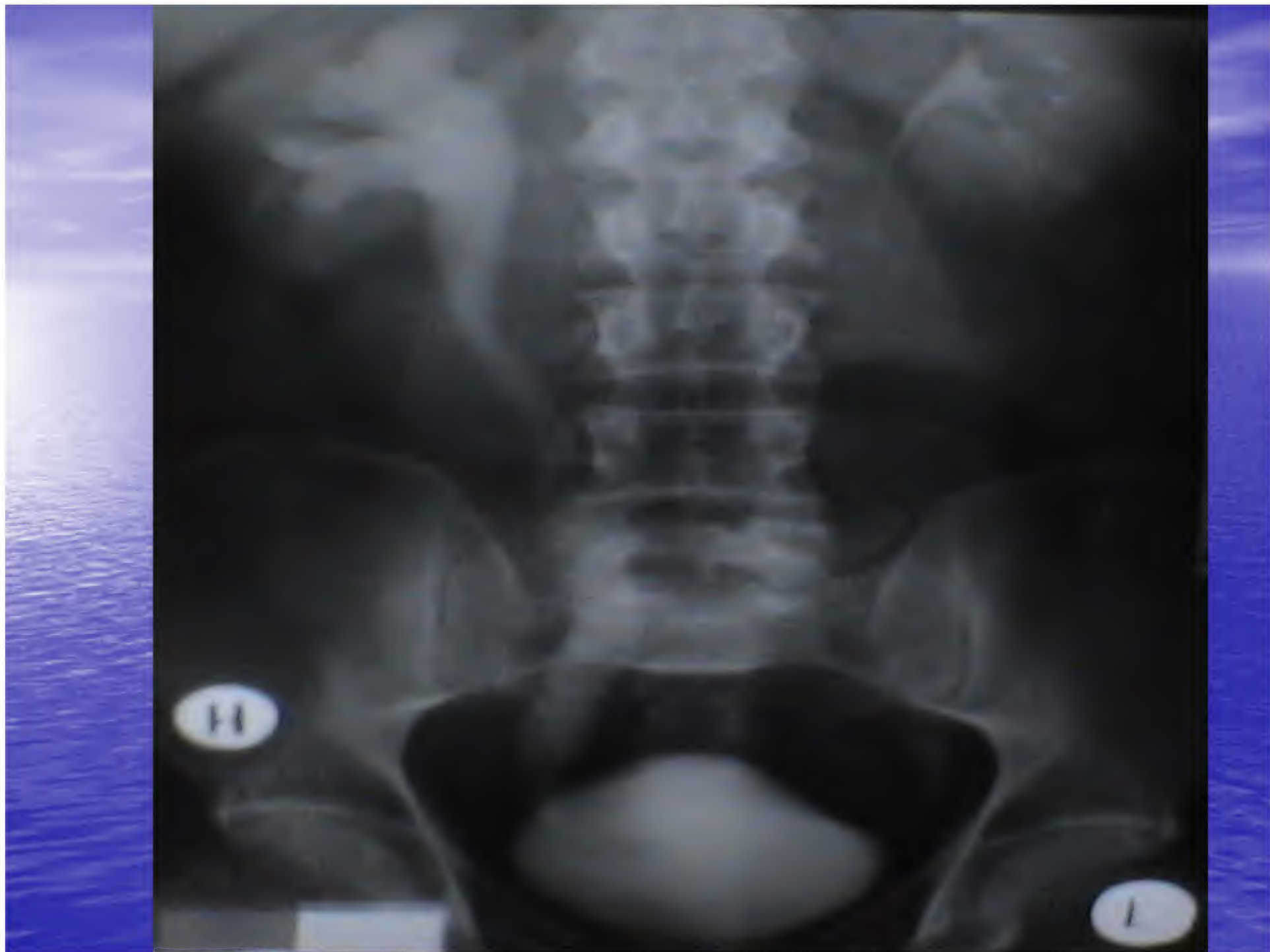



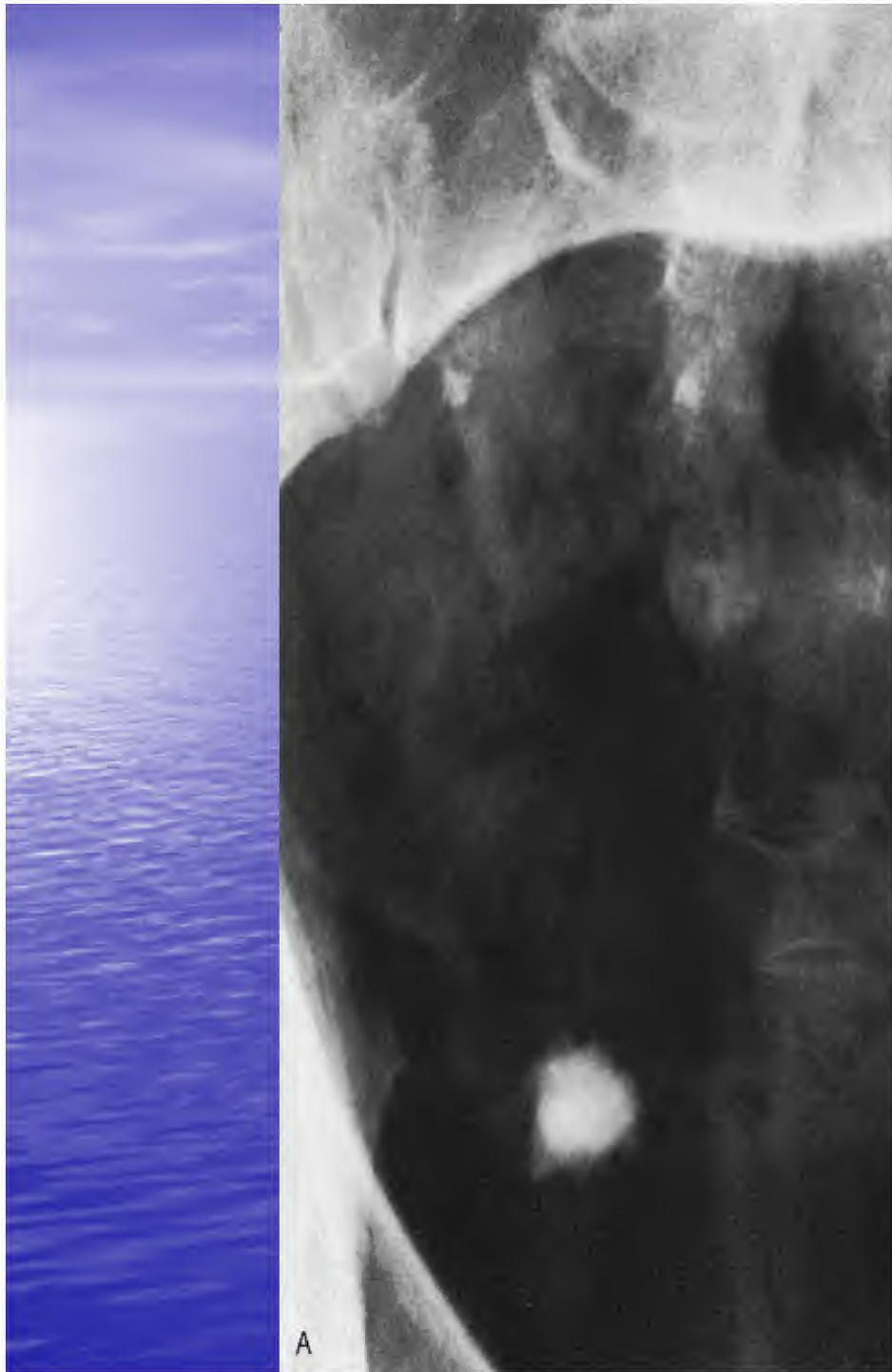

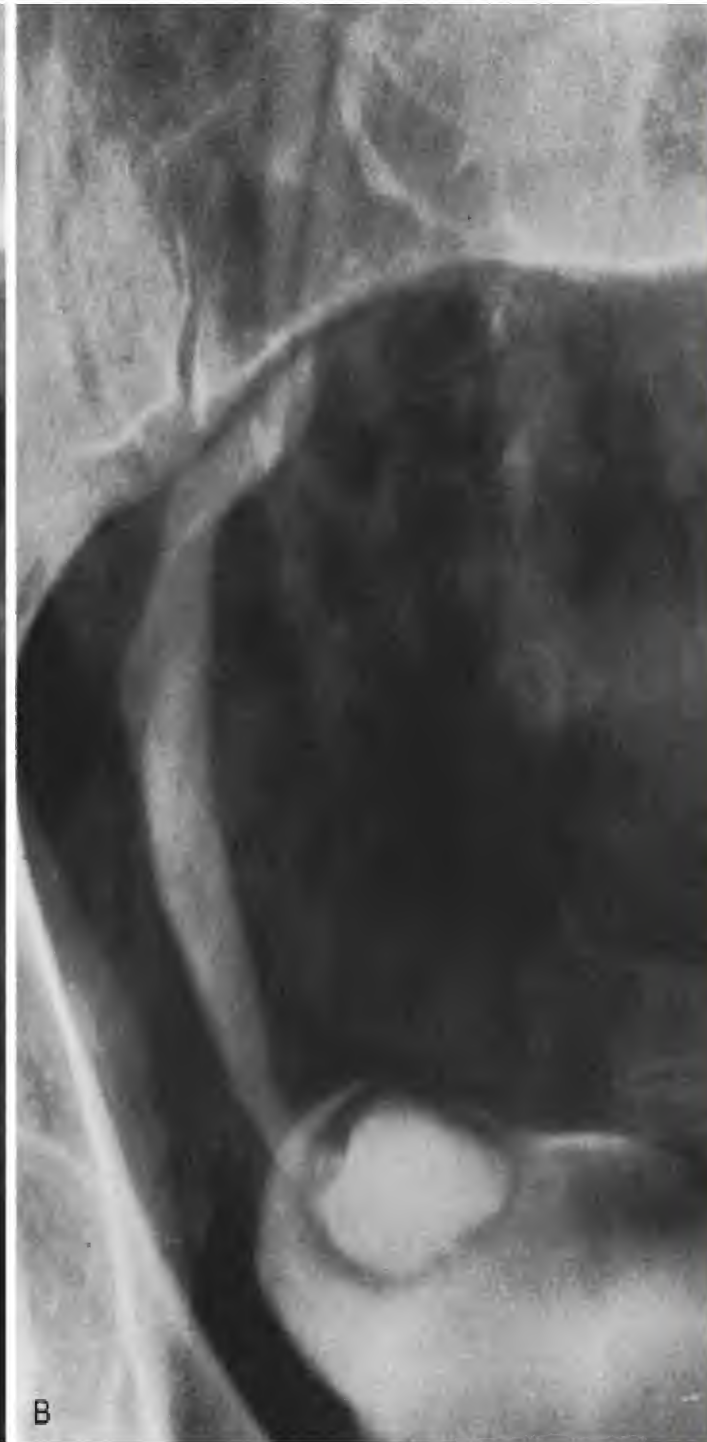

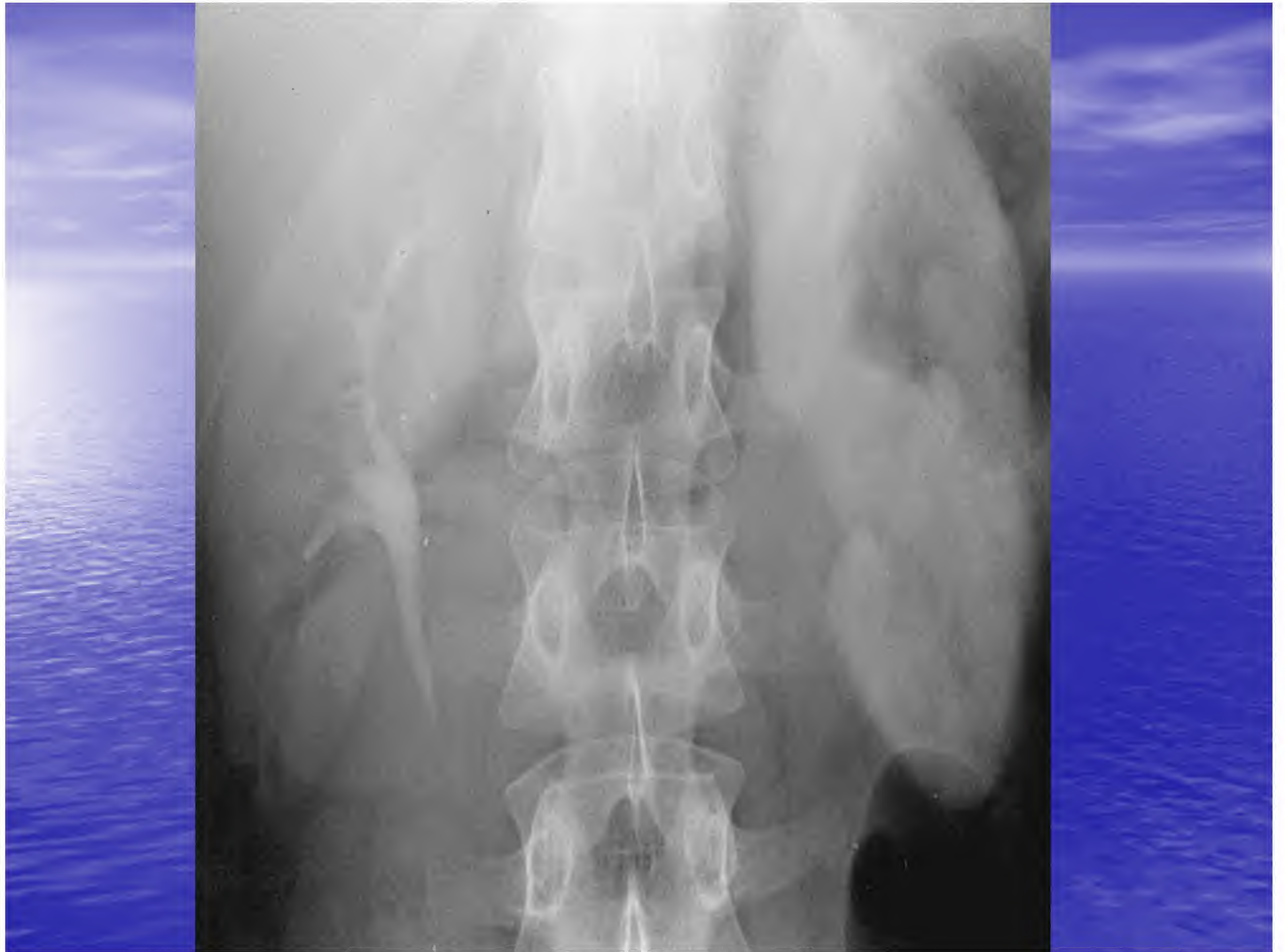

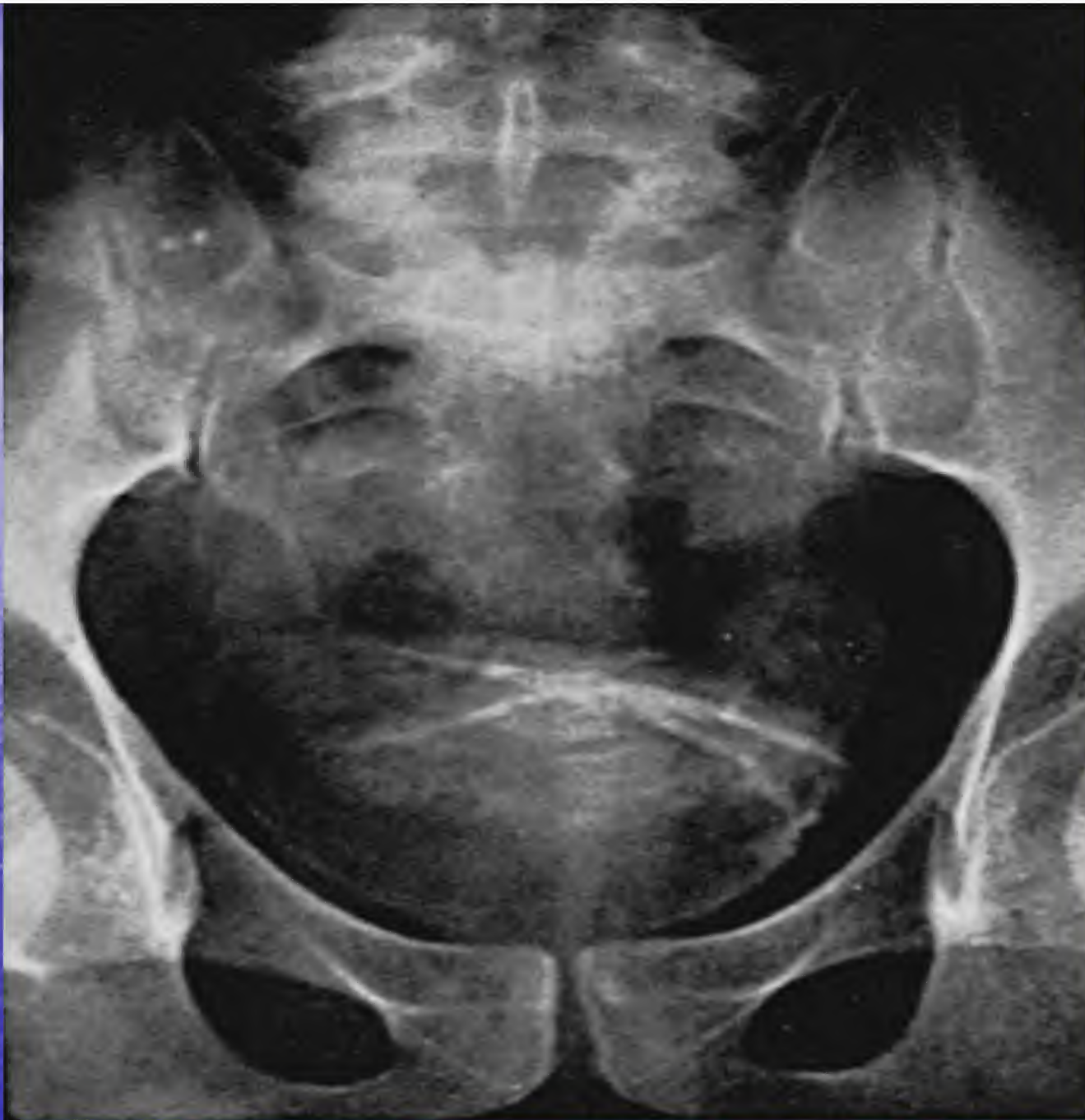

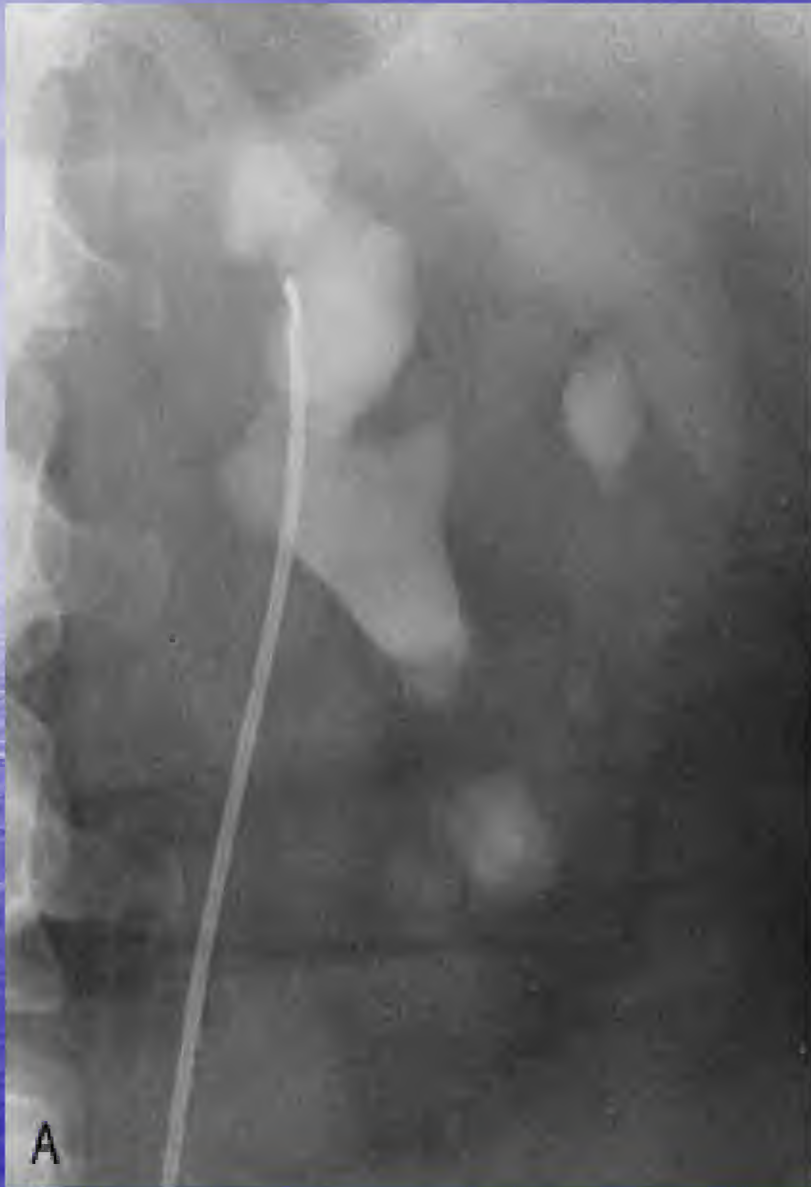

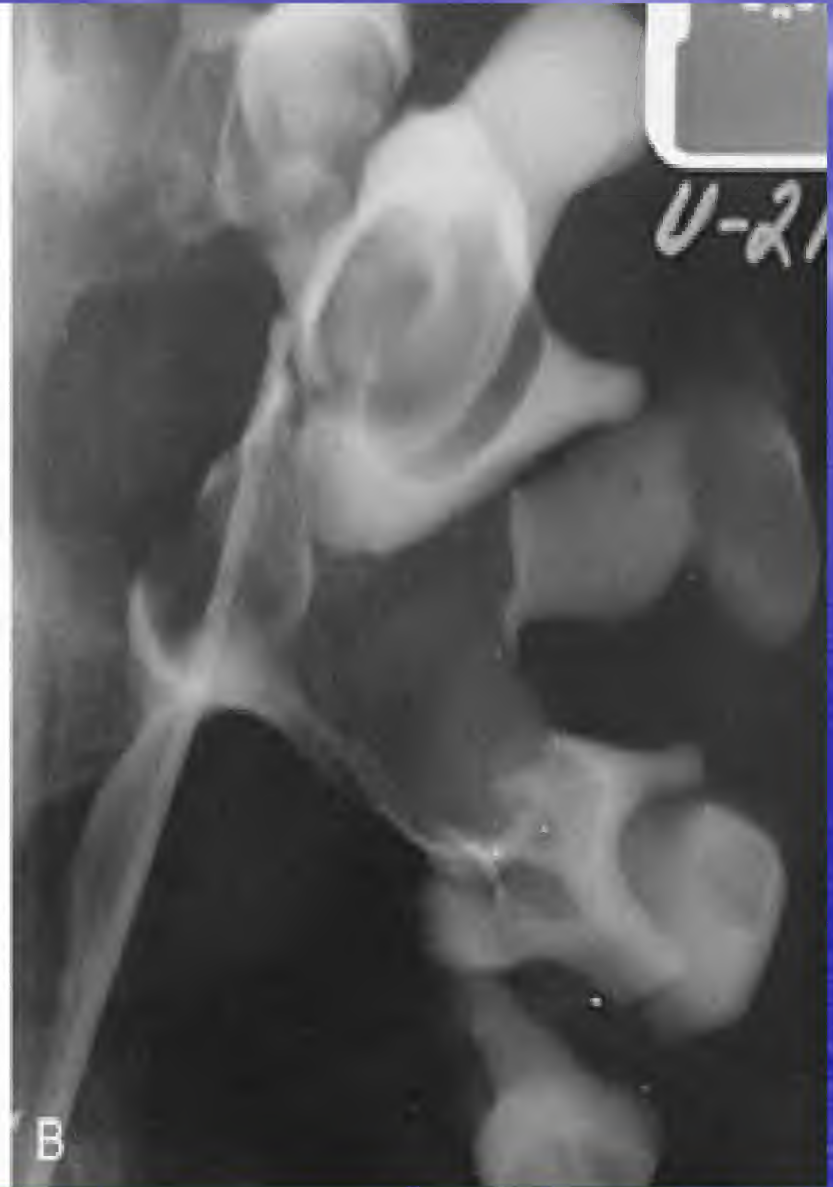

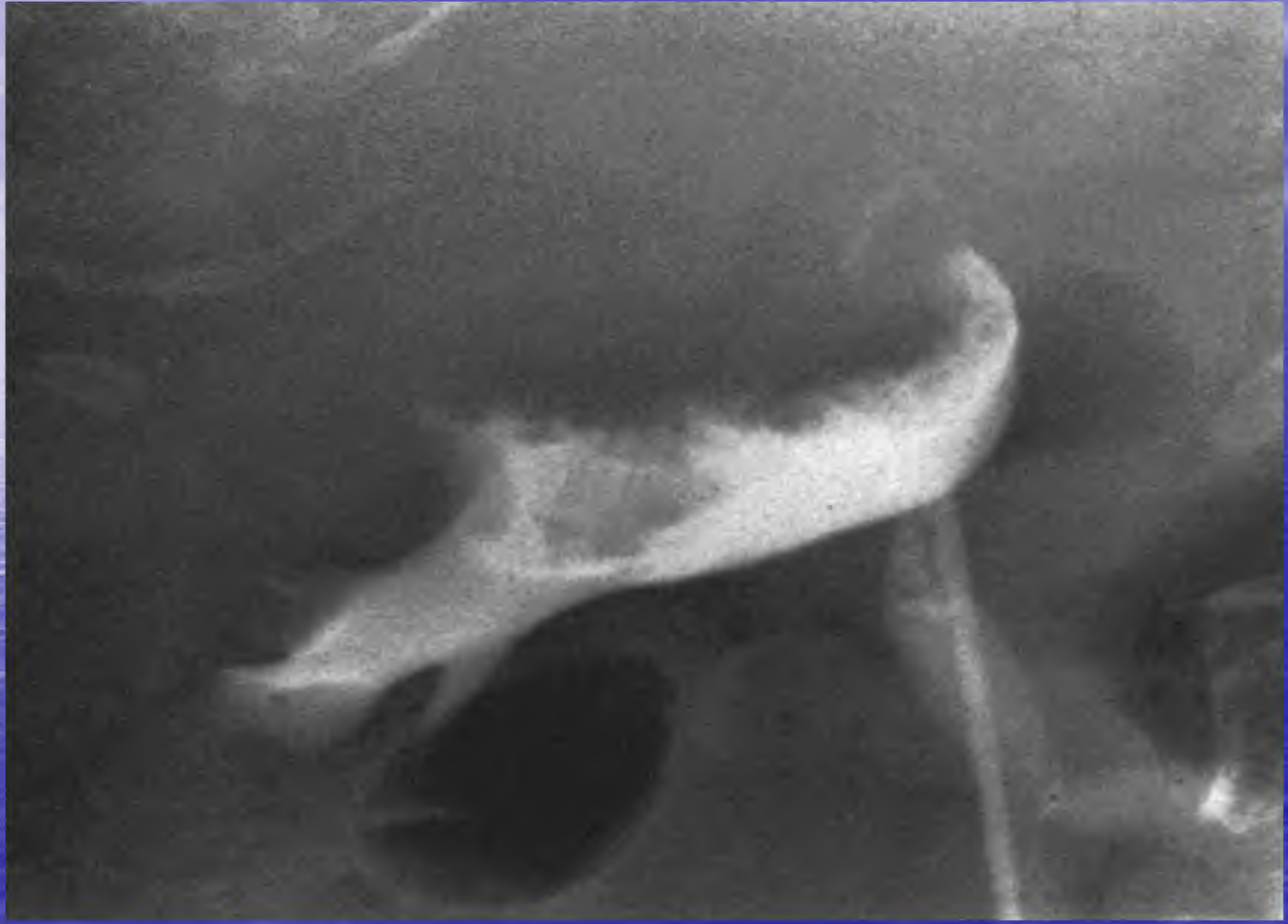

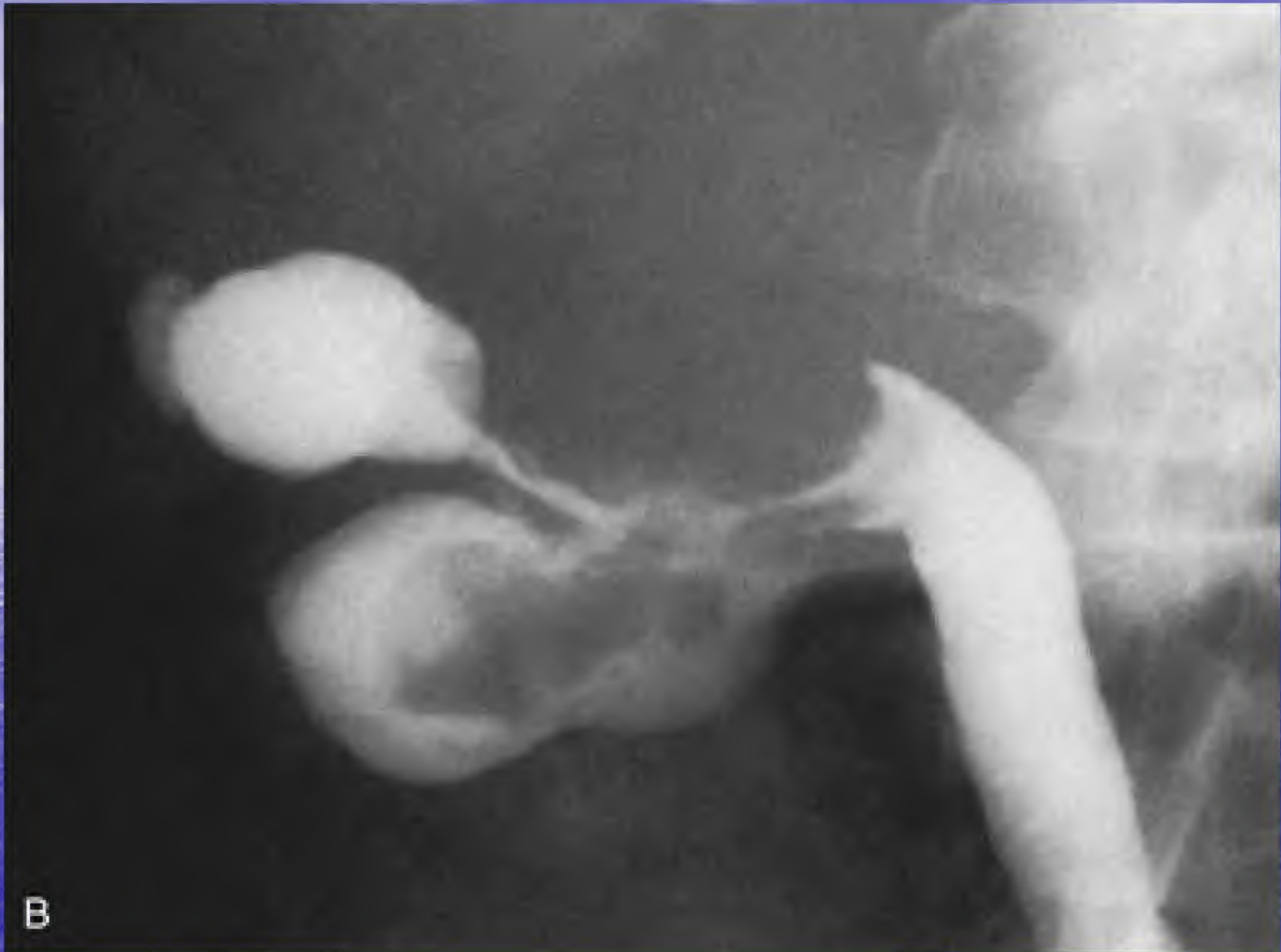

B





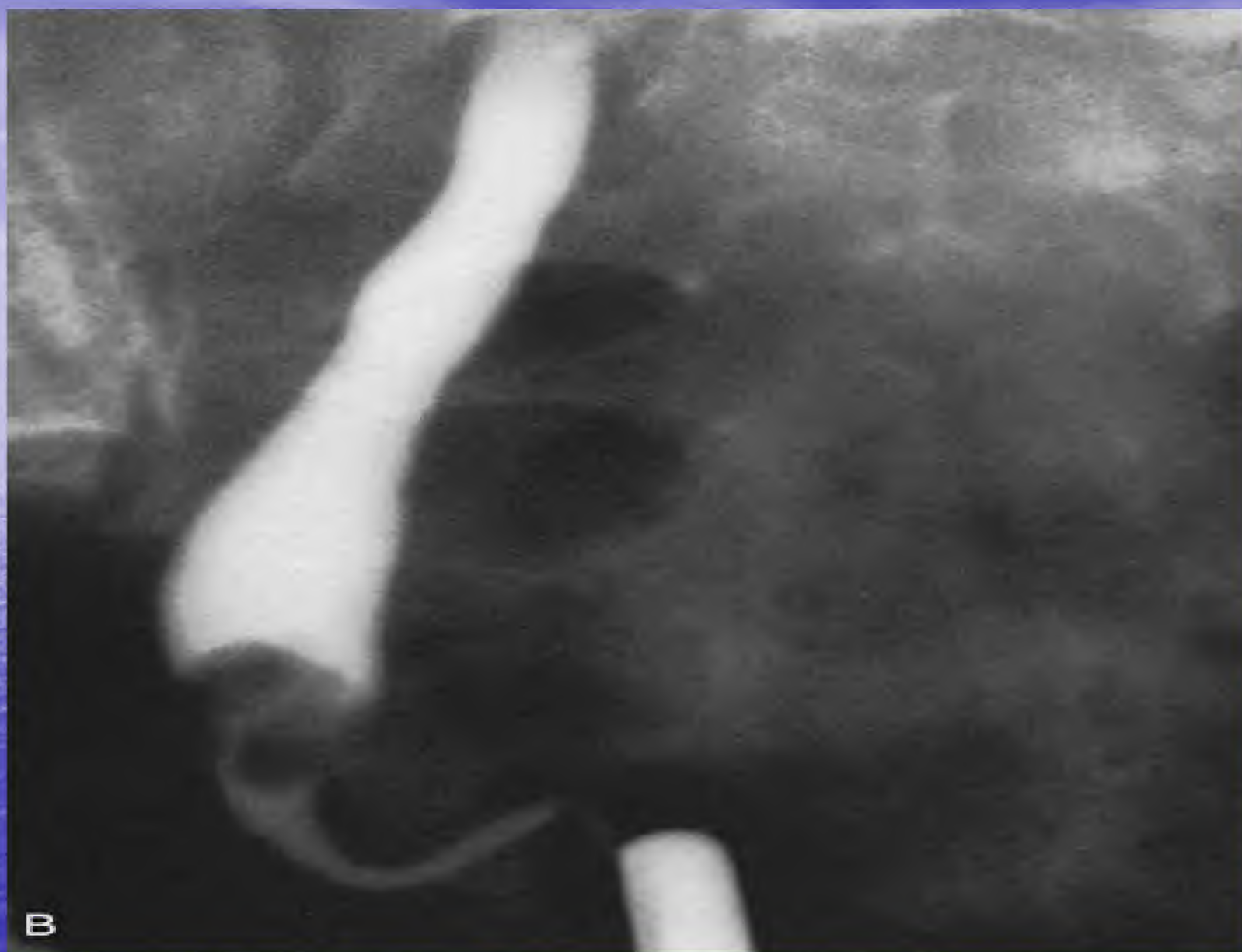

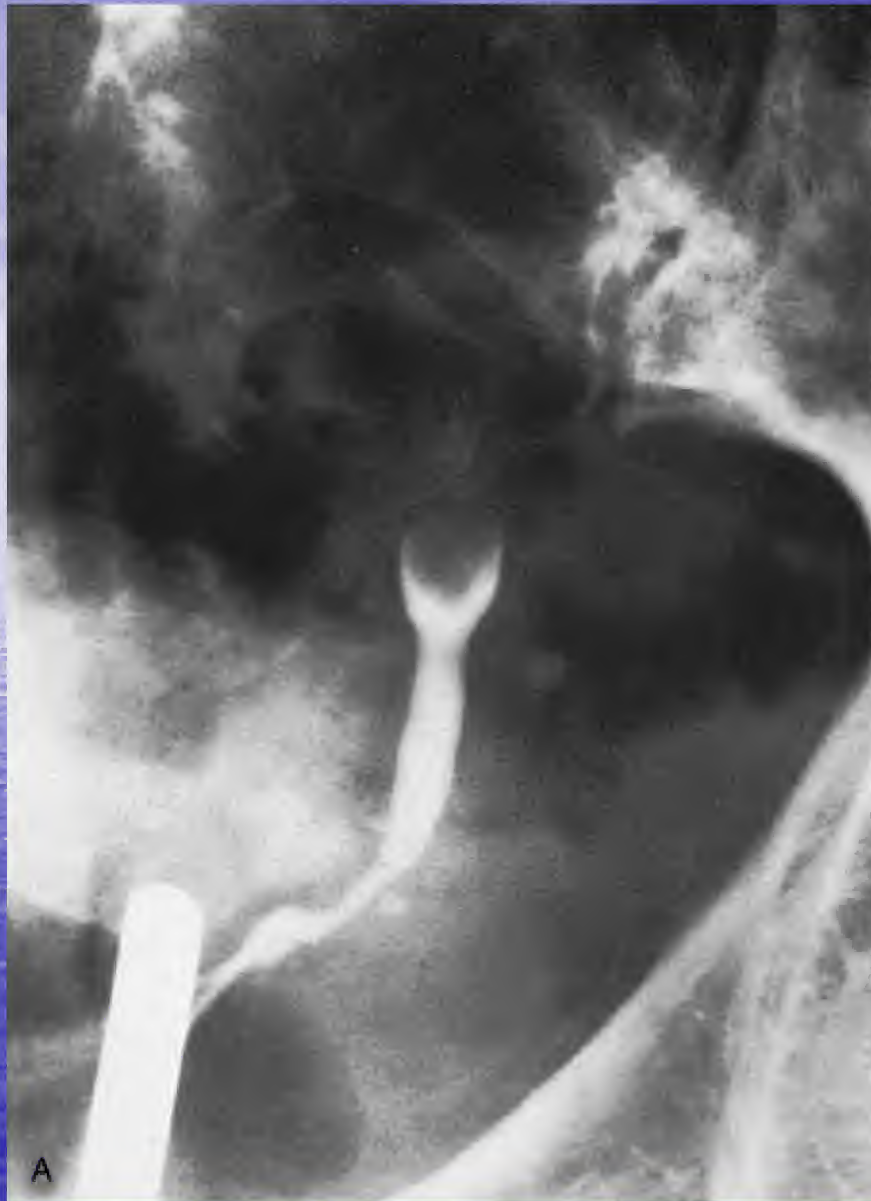

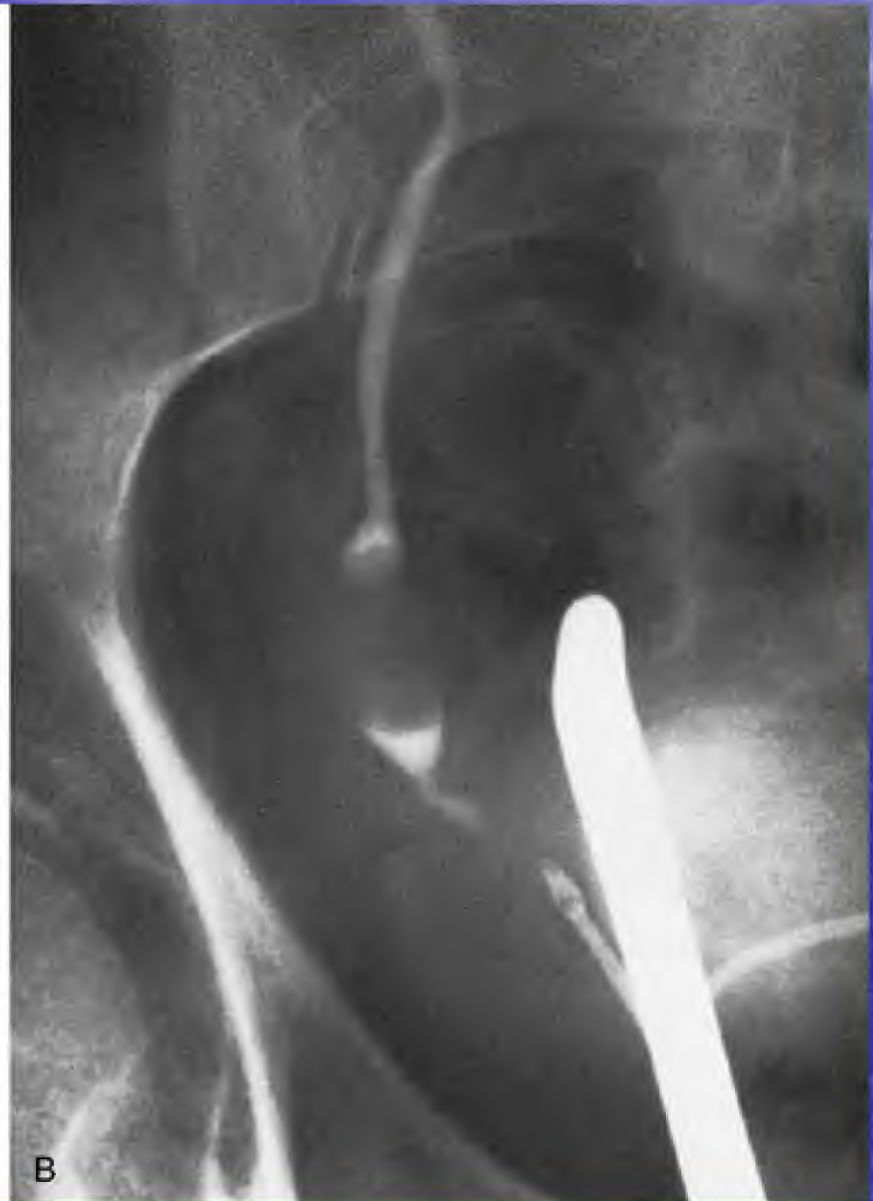

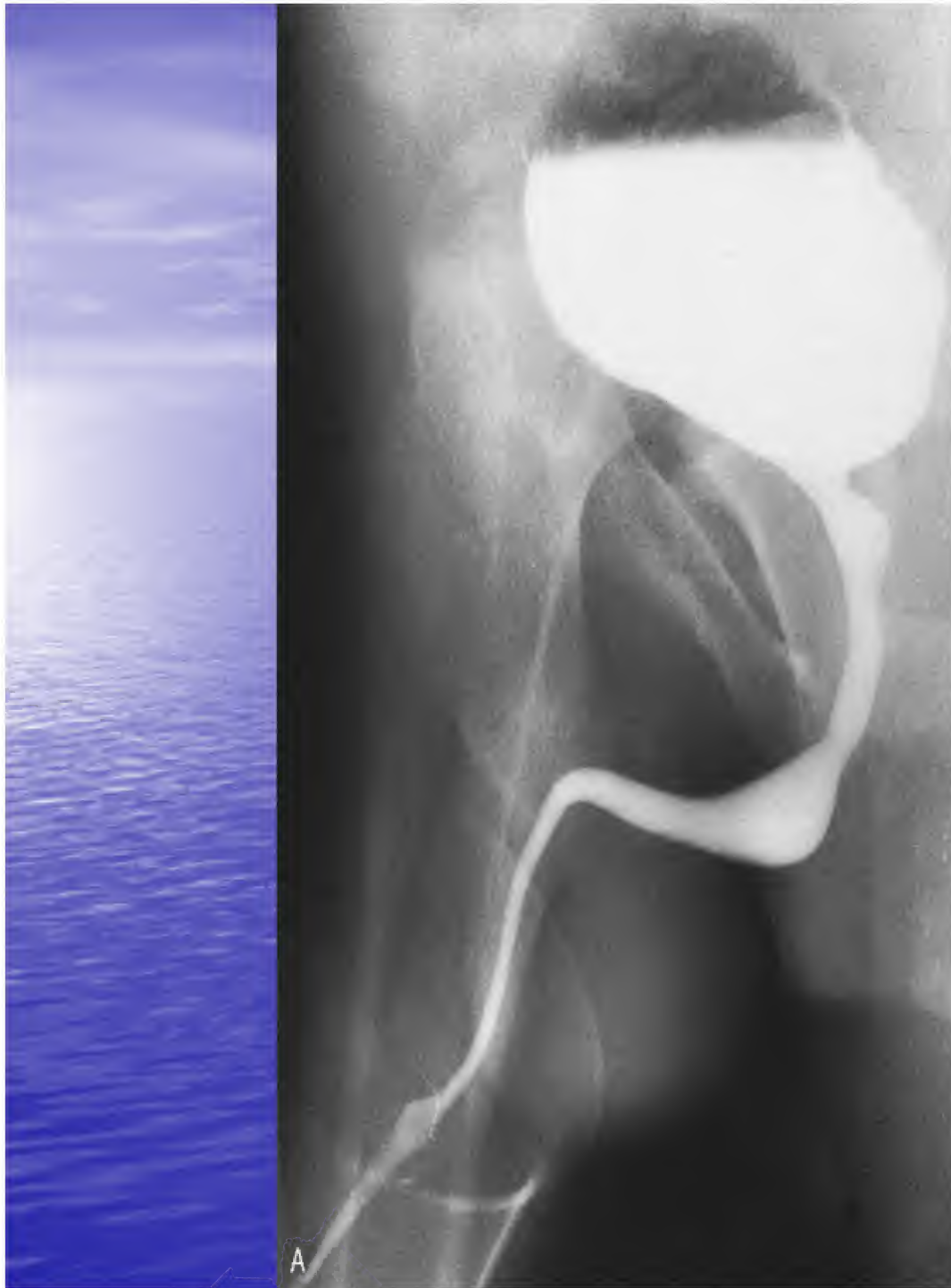

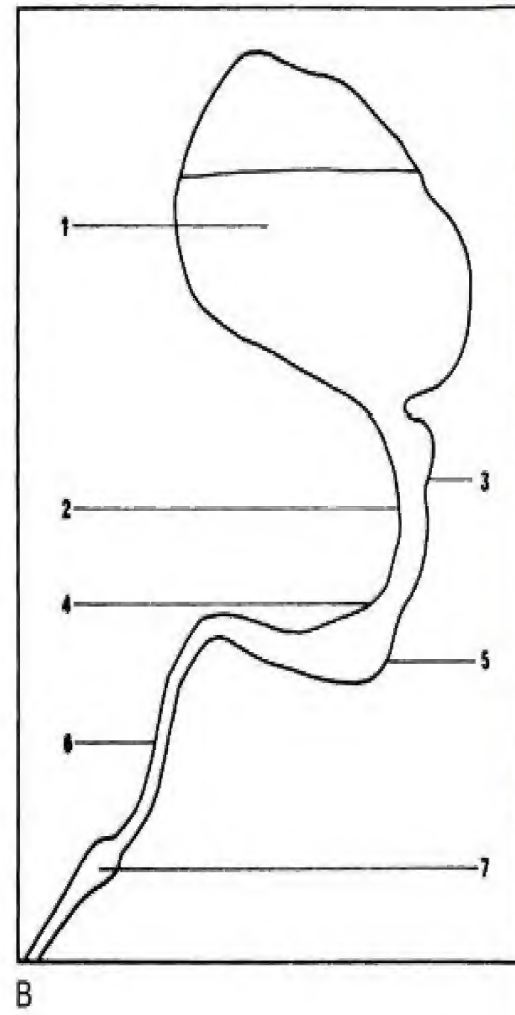

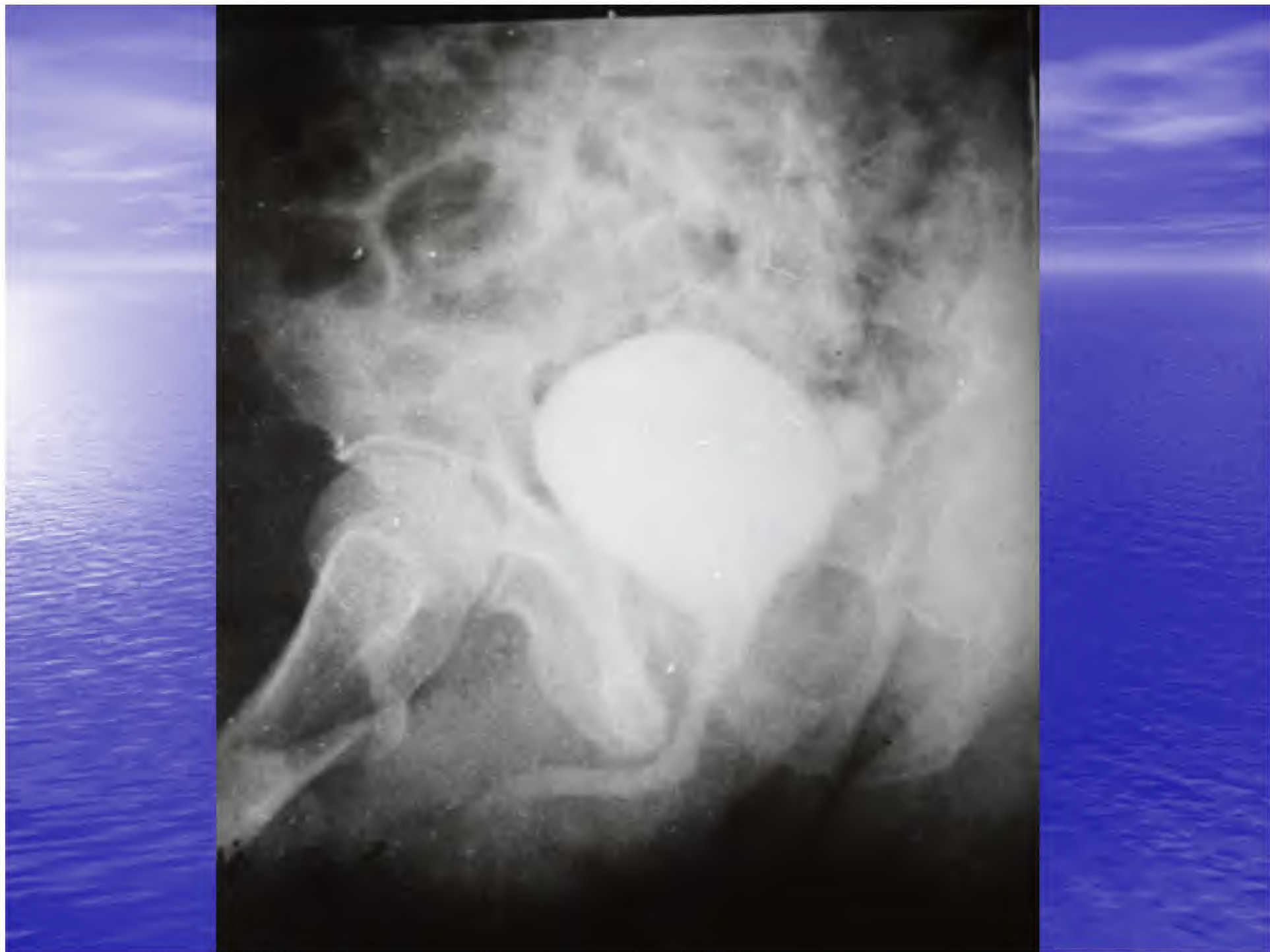

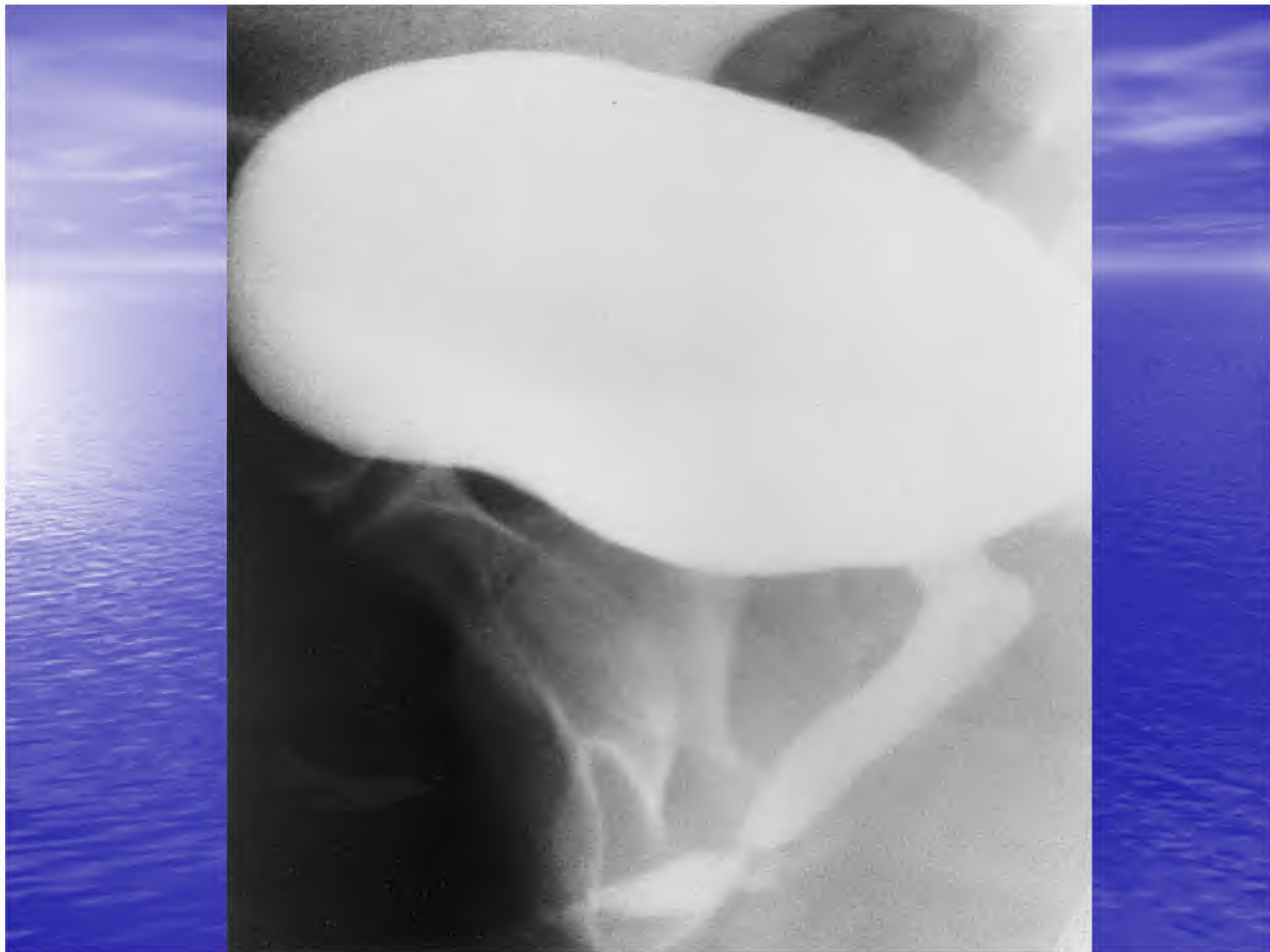

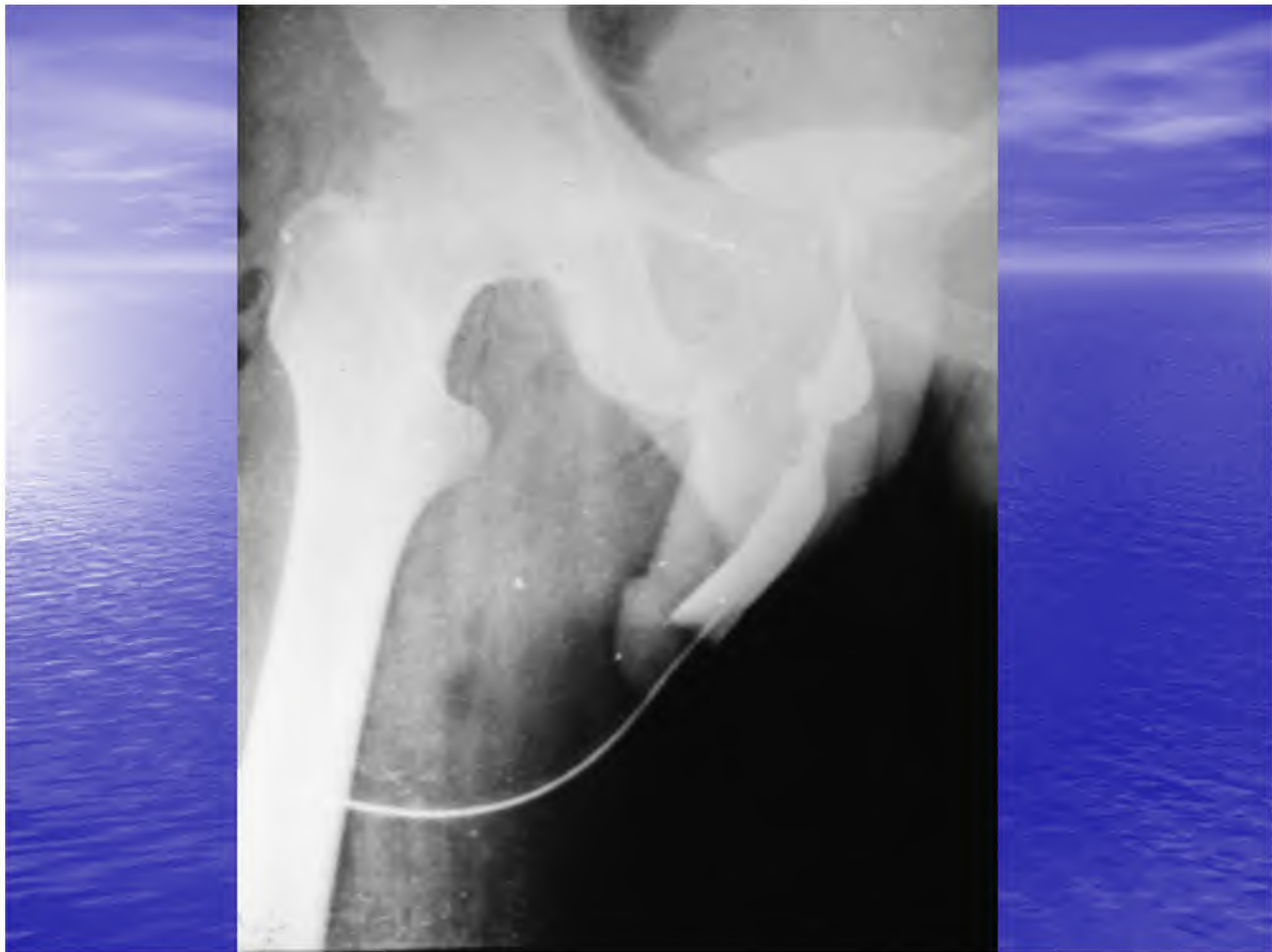

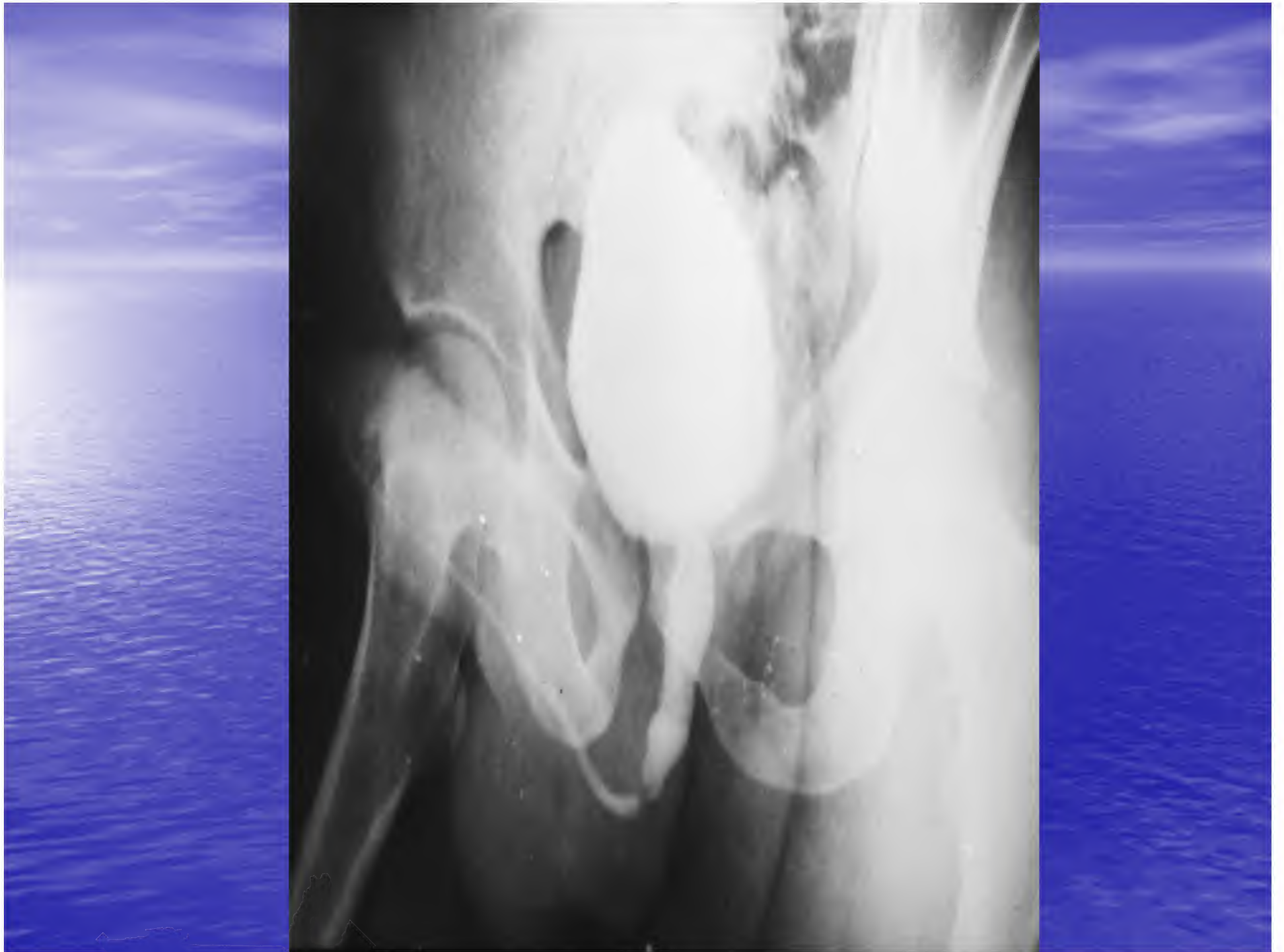

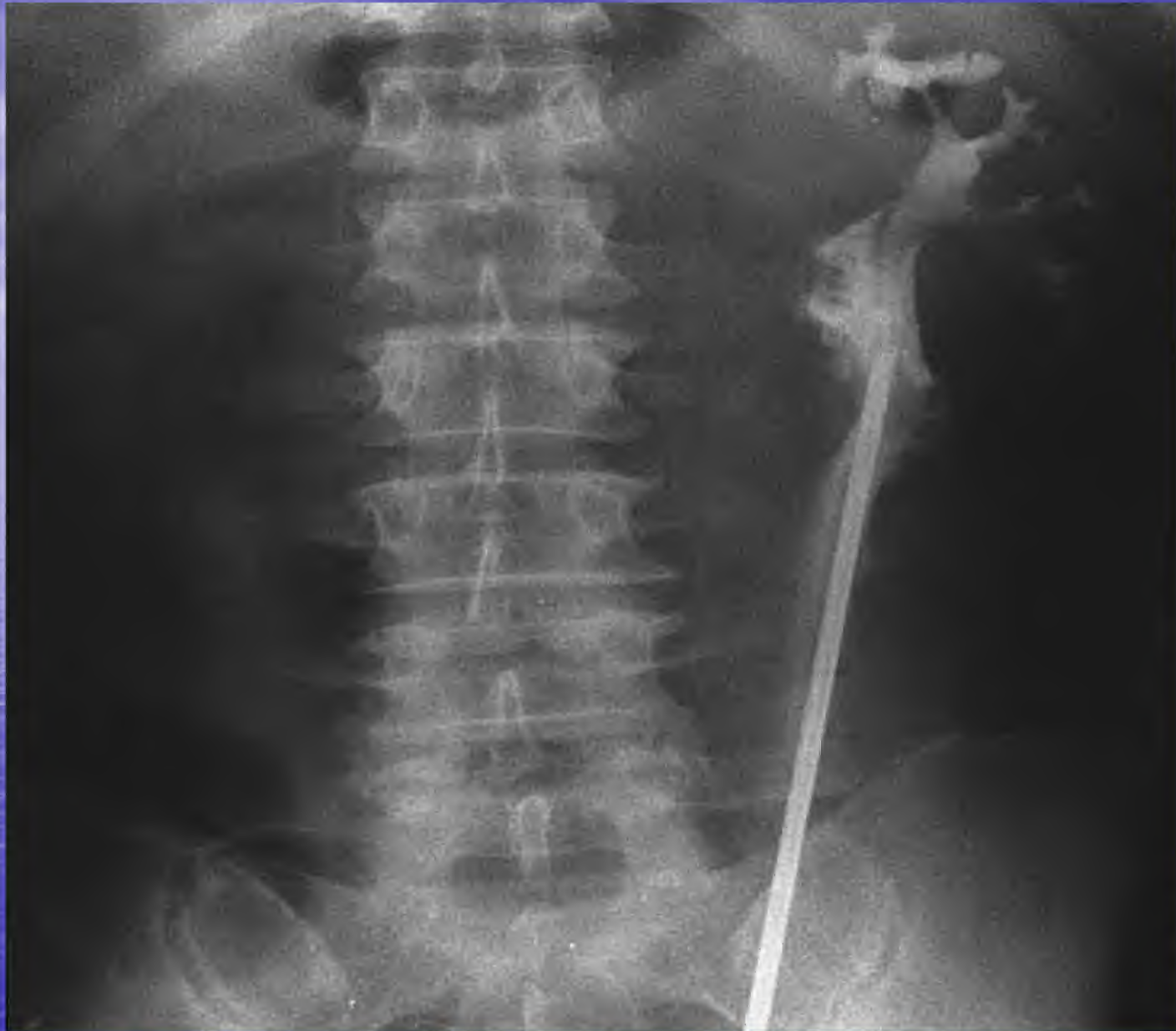

**Perforation With Rigid Uretroscope**



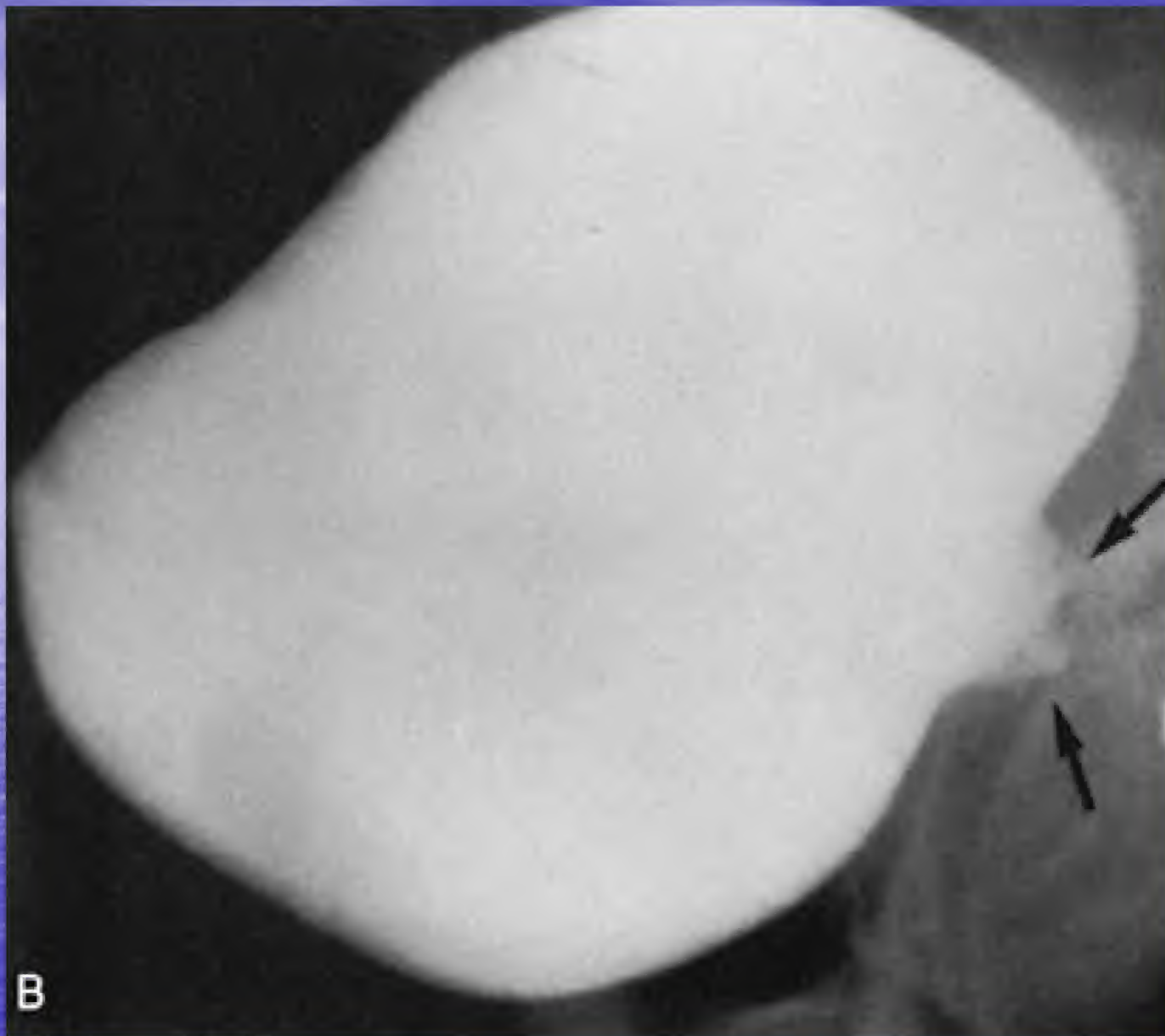

**Extraperitoneal rupture of the bladder**

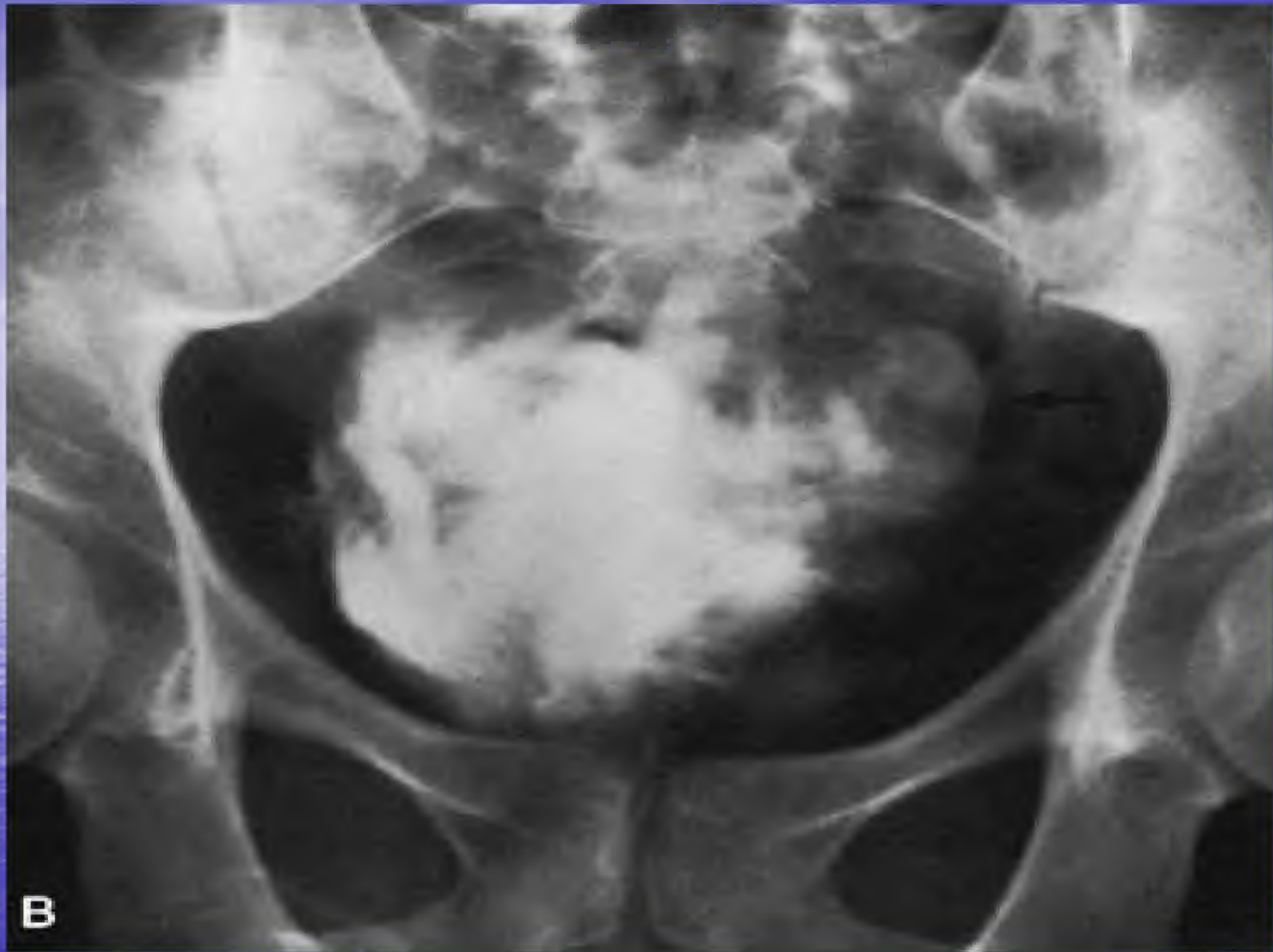

**Extraperitoneal rupture of the bladder**



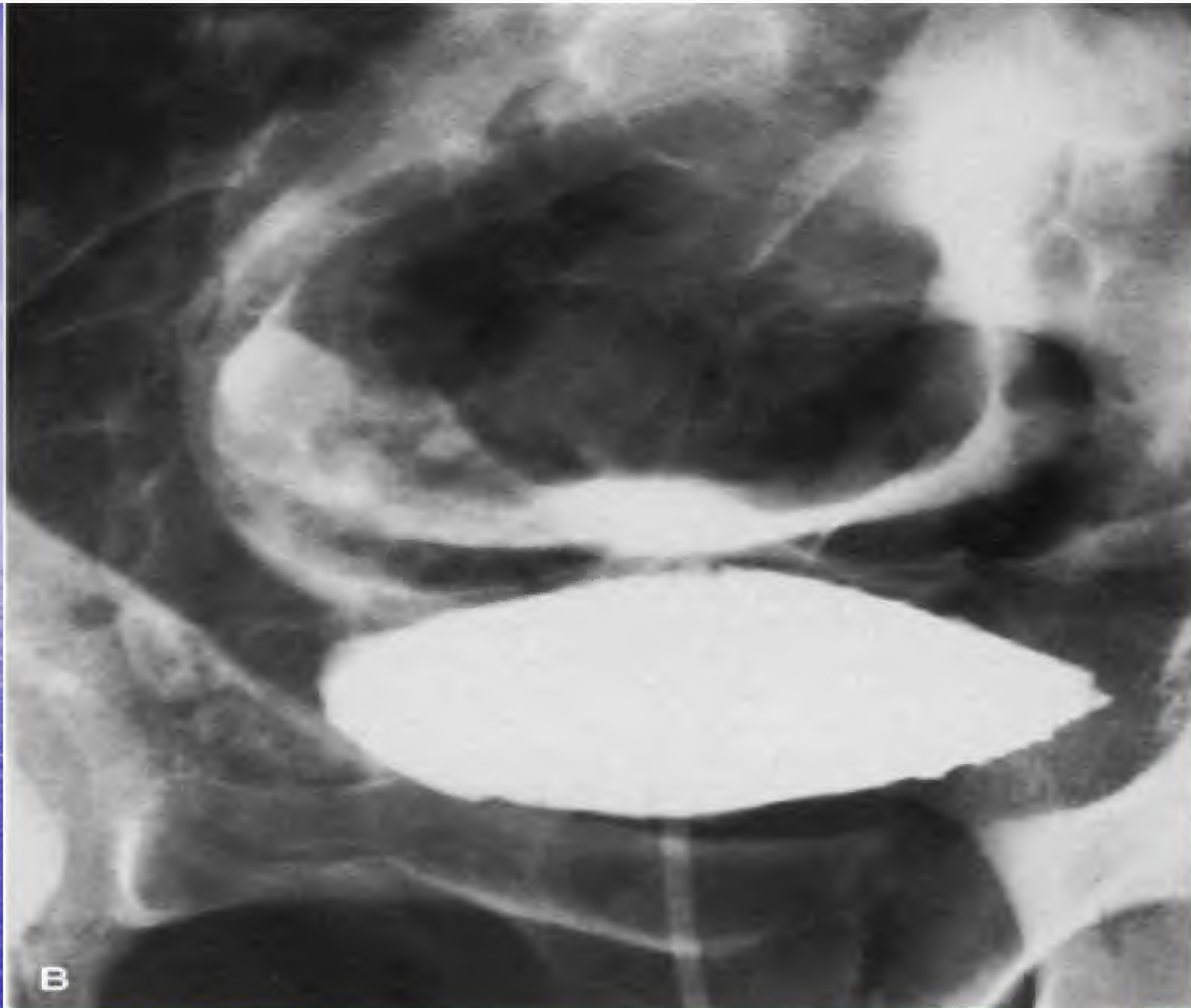

**Intraperitoneal rupture of the bladder**



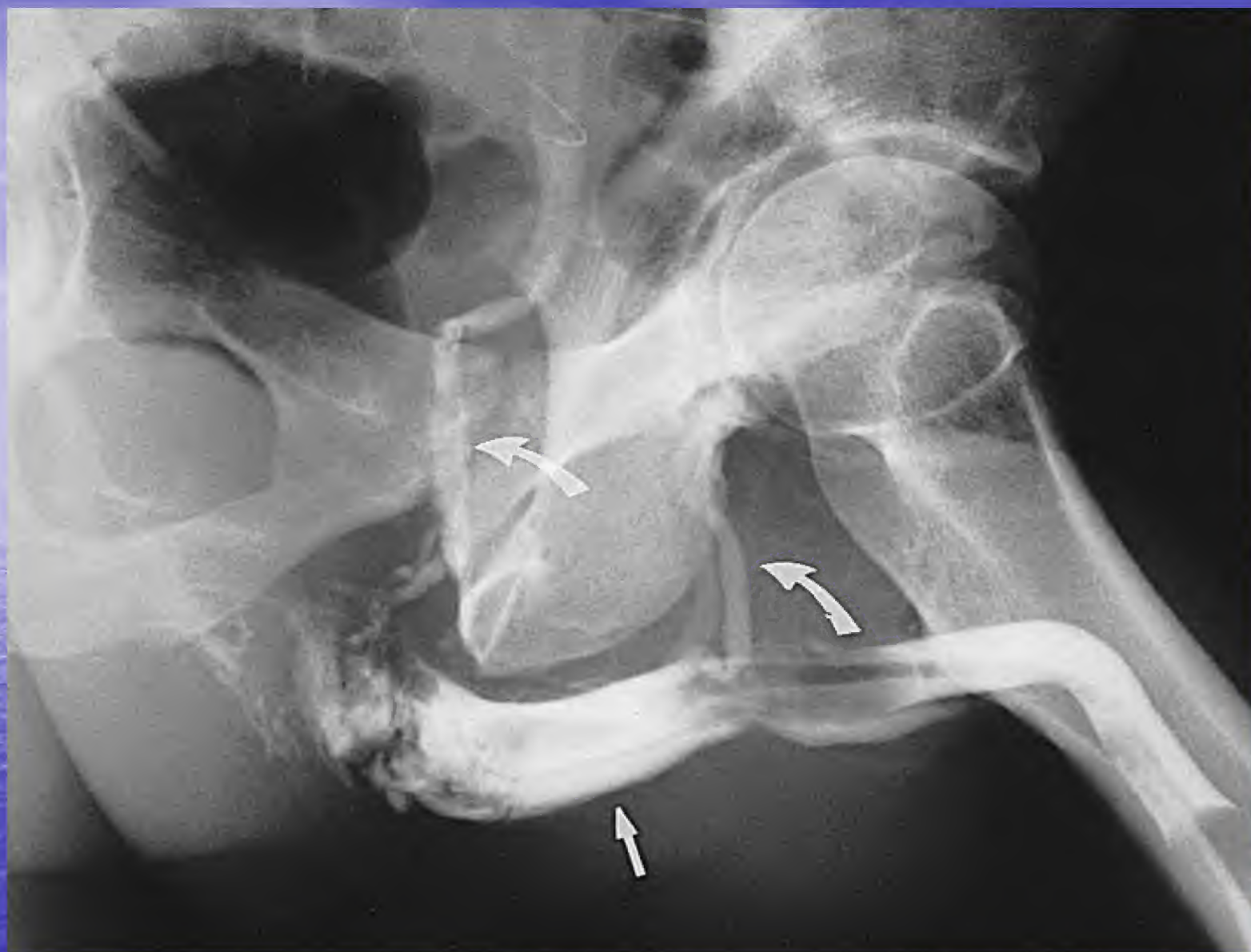

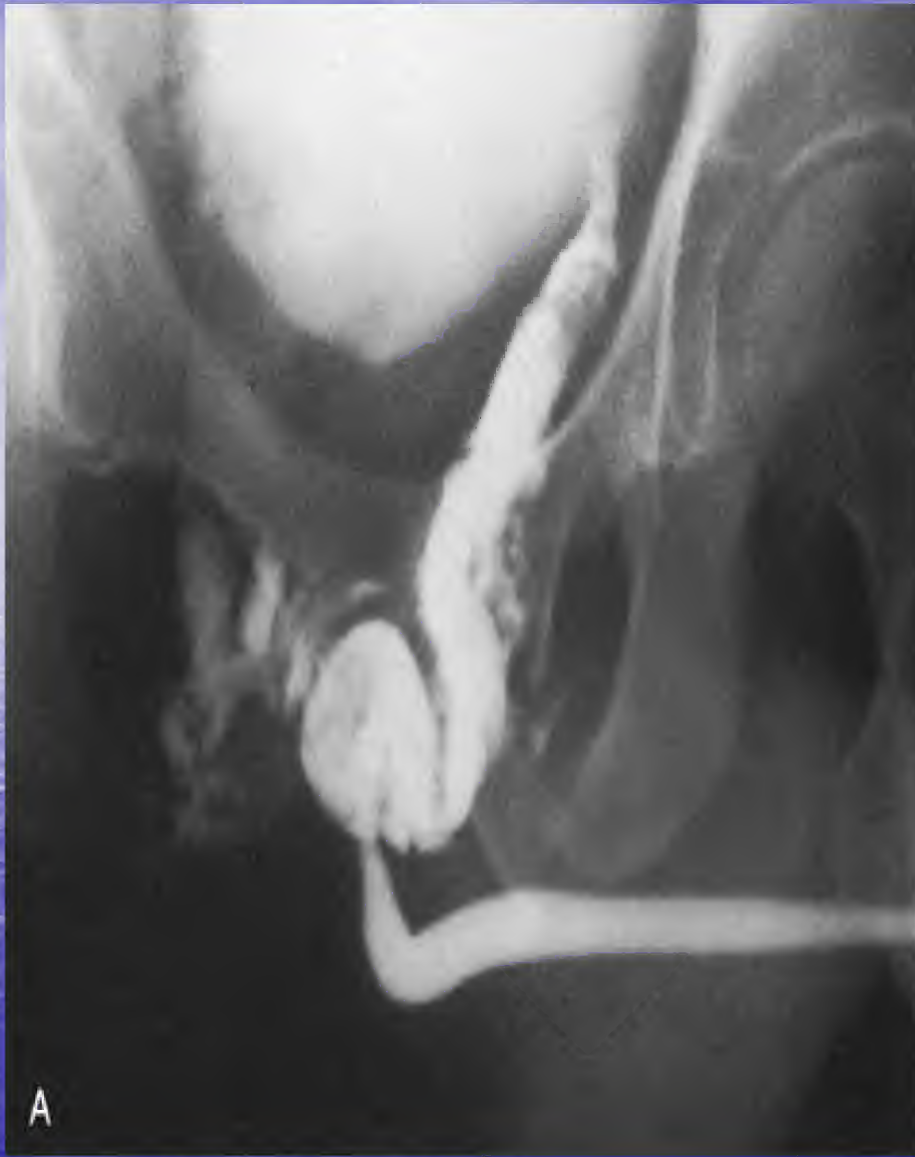

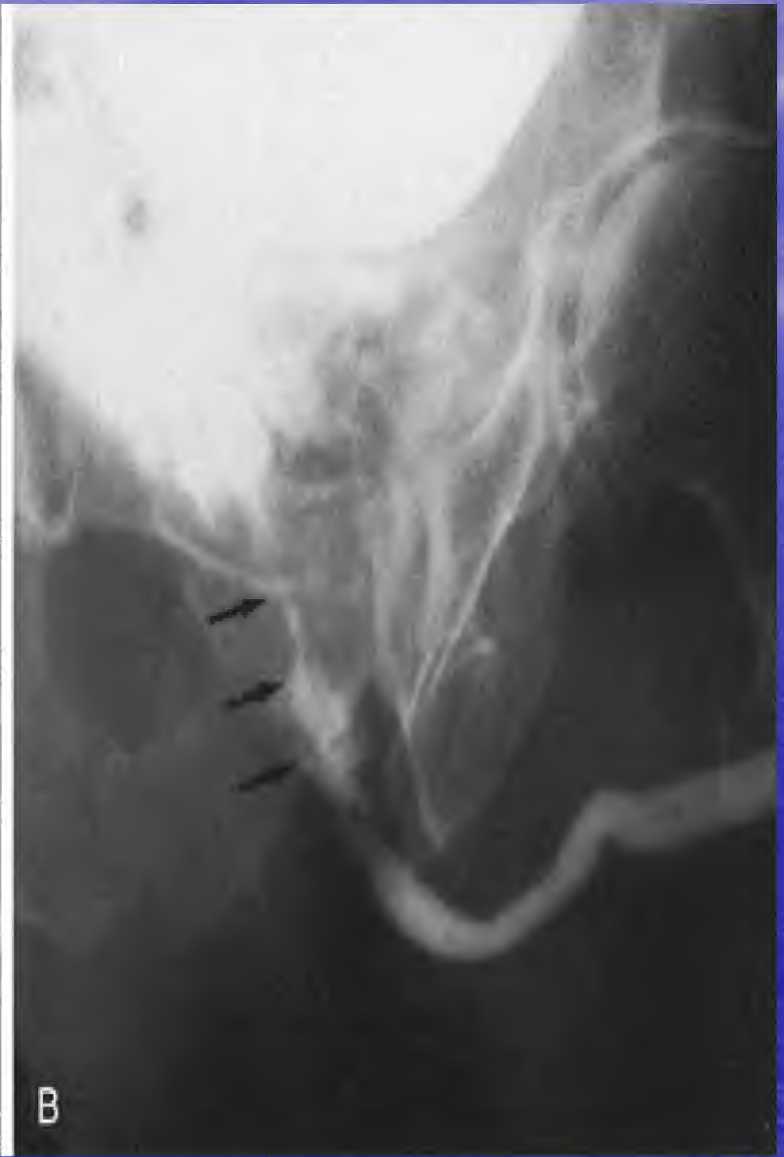

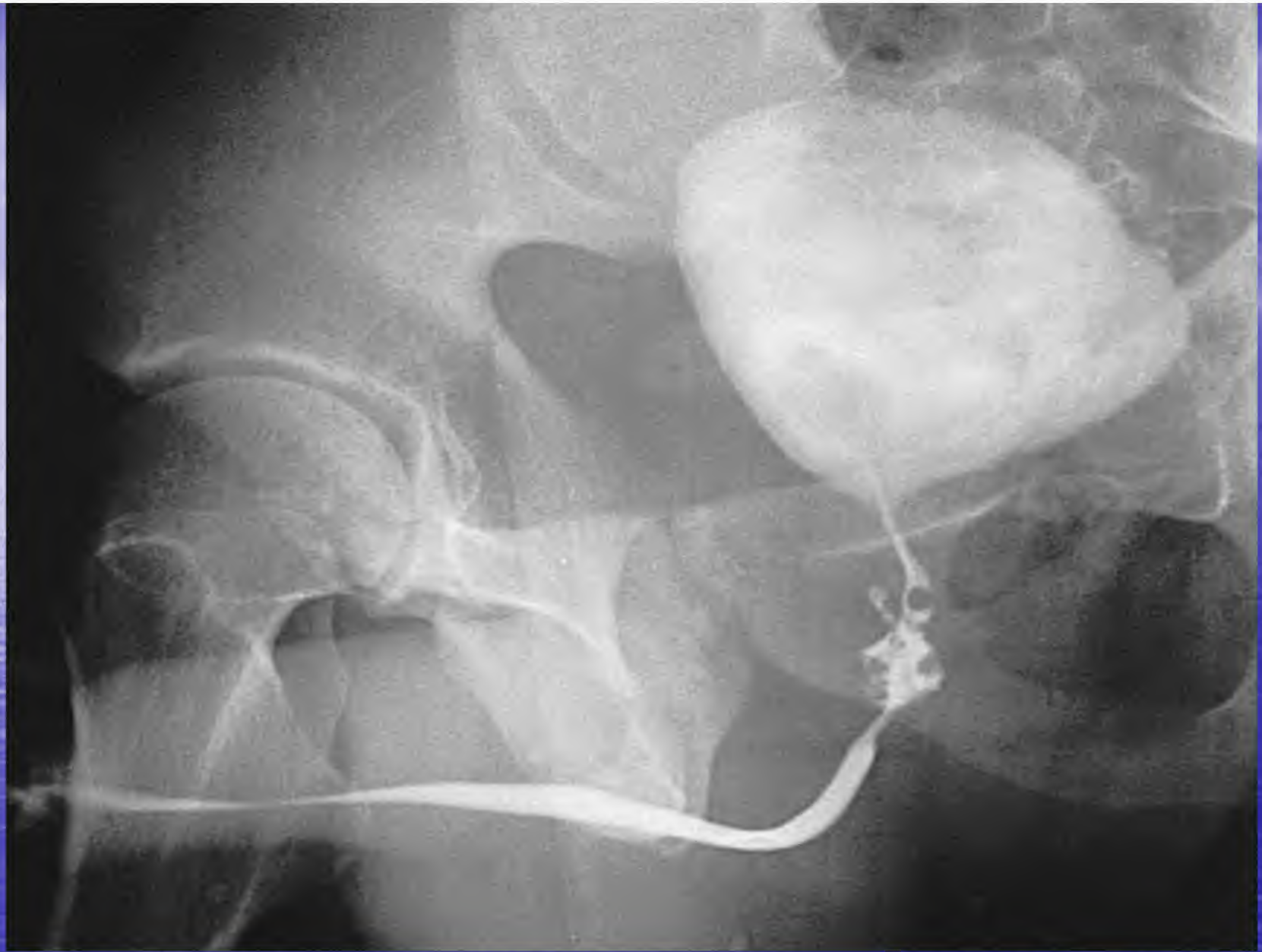

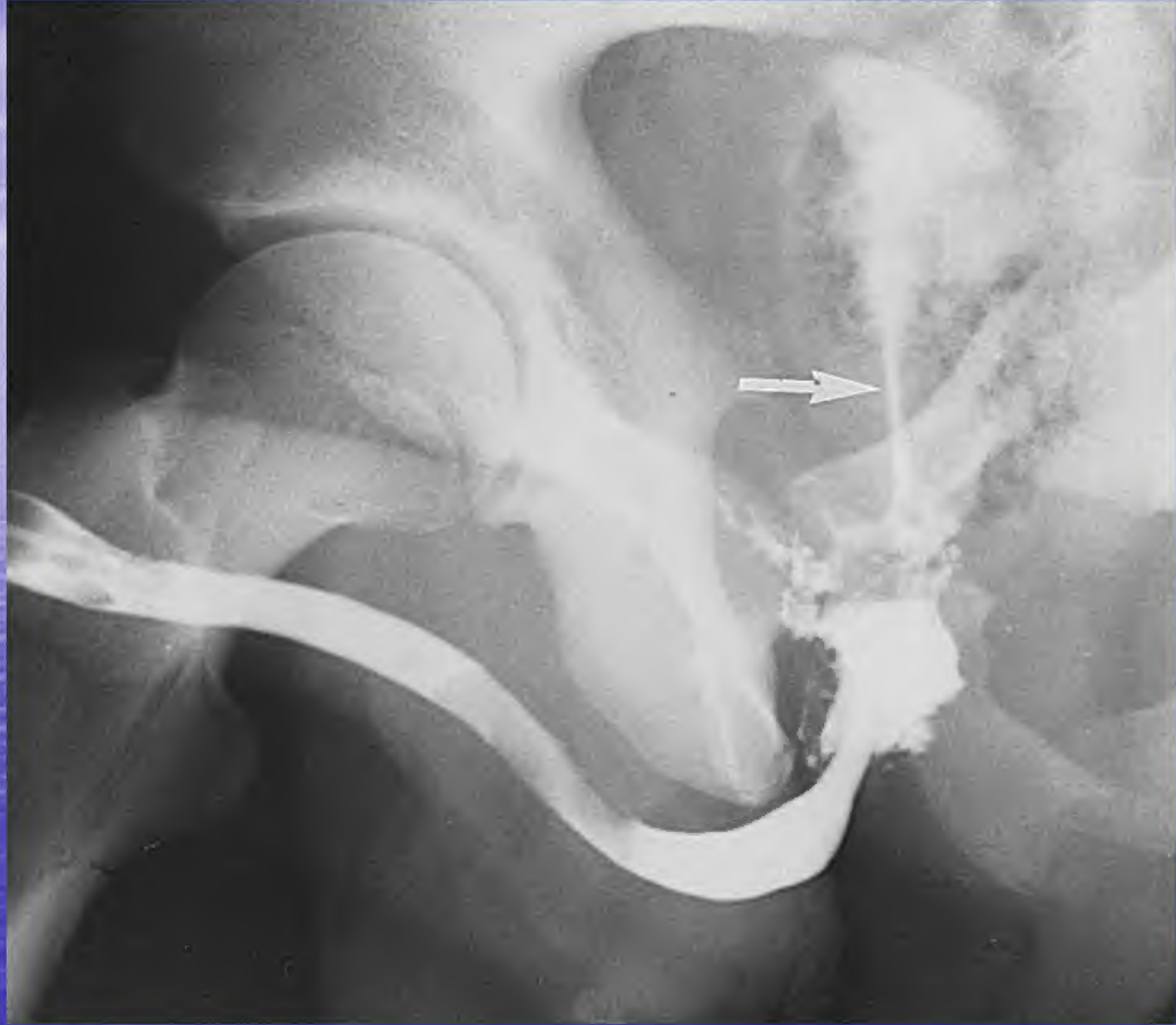

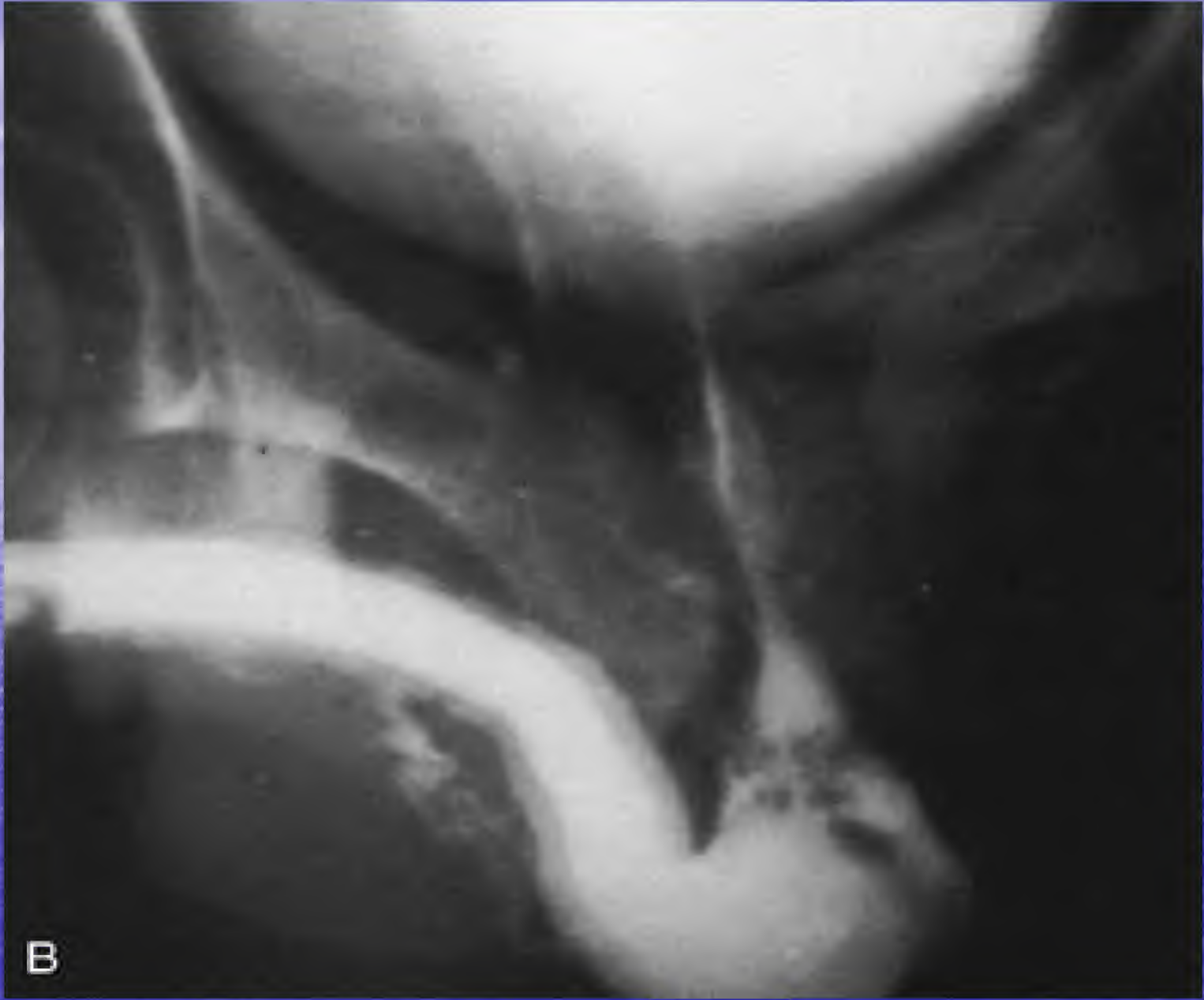

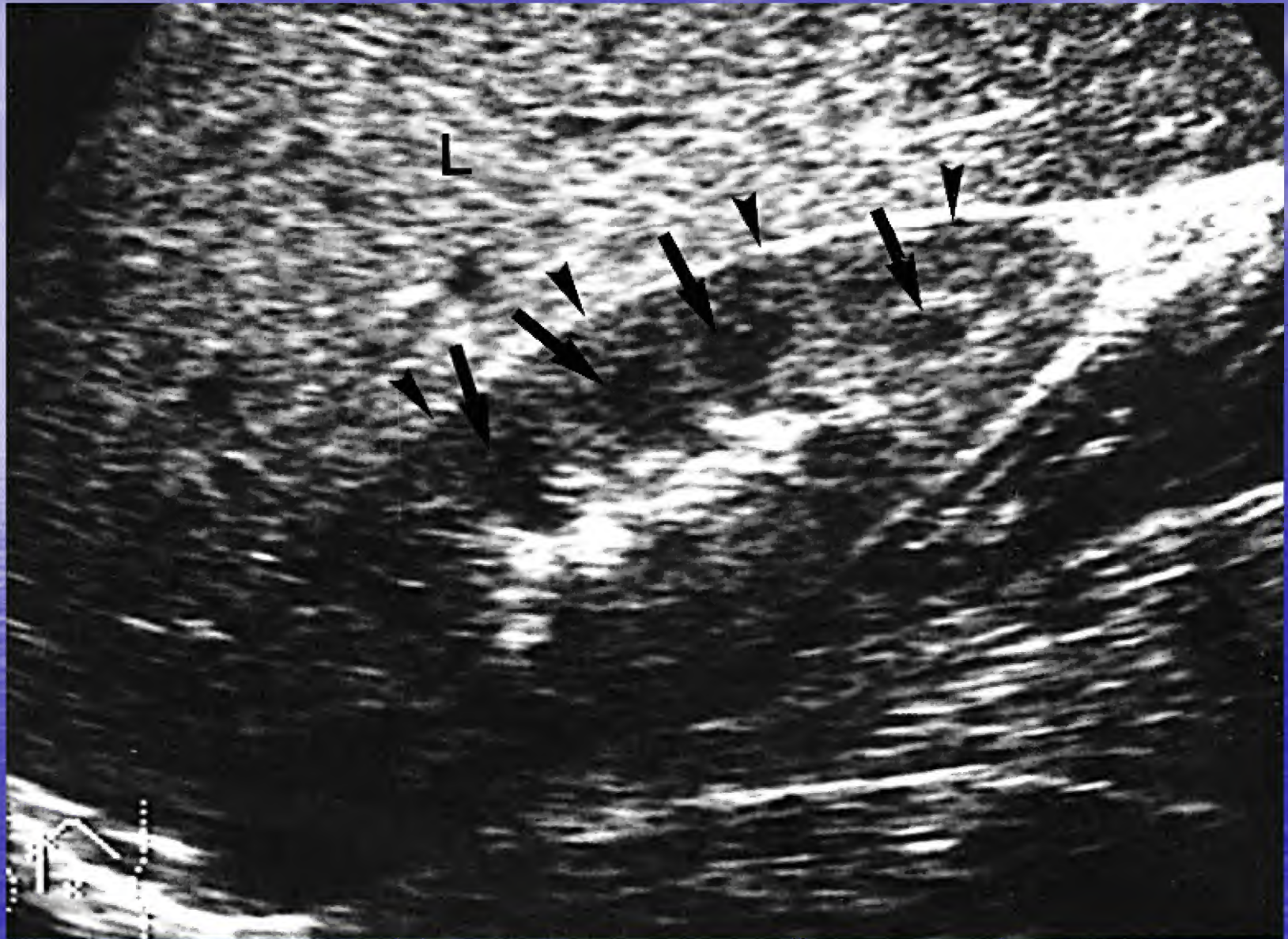

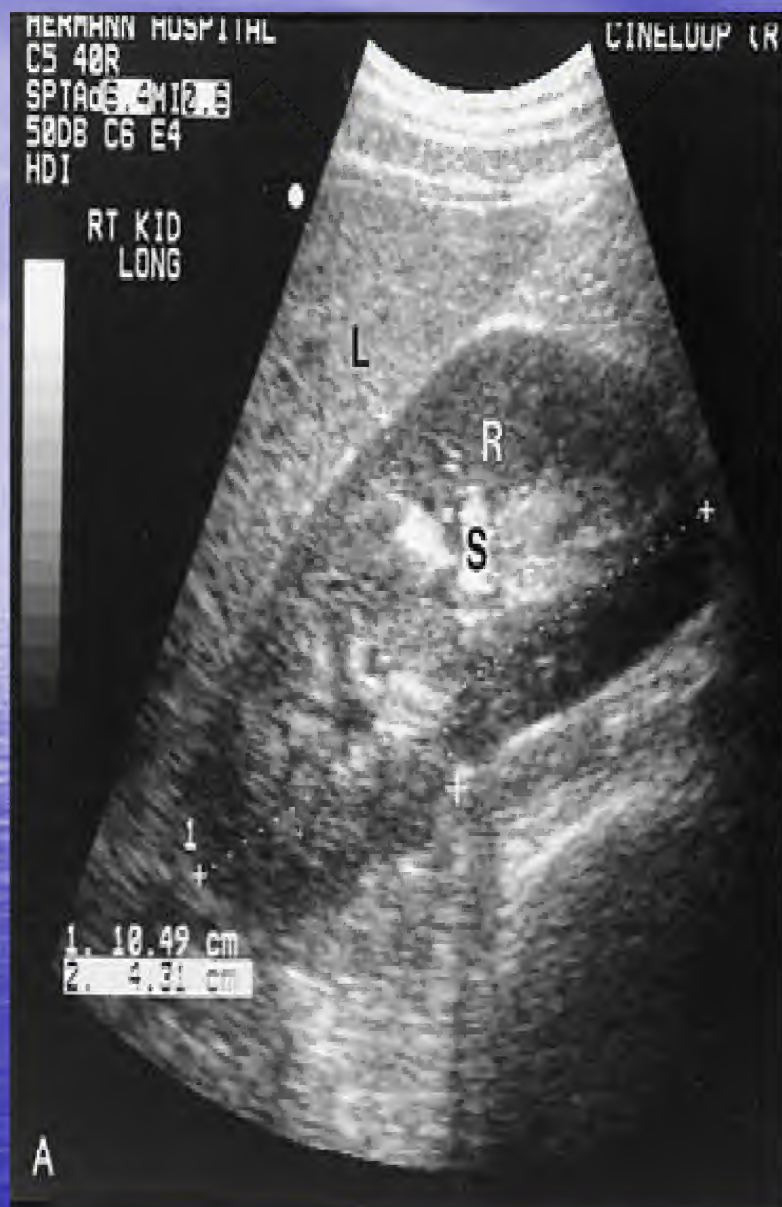

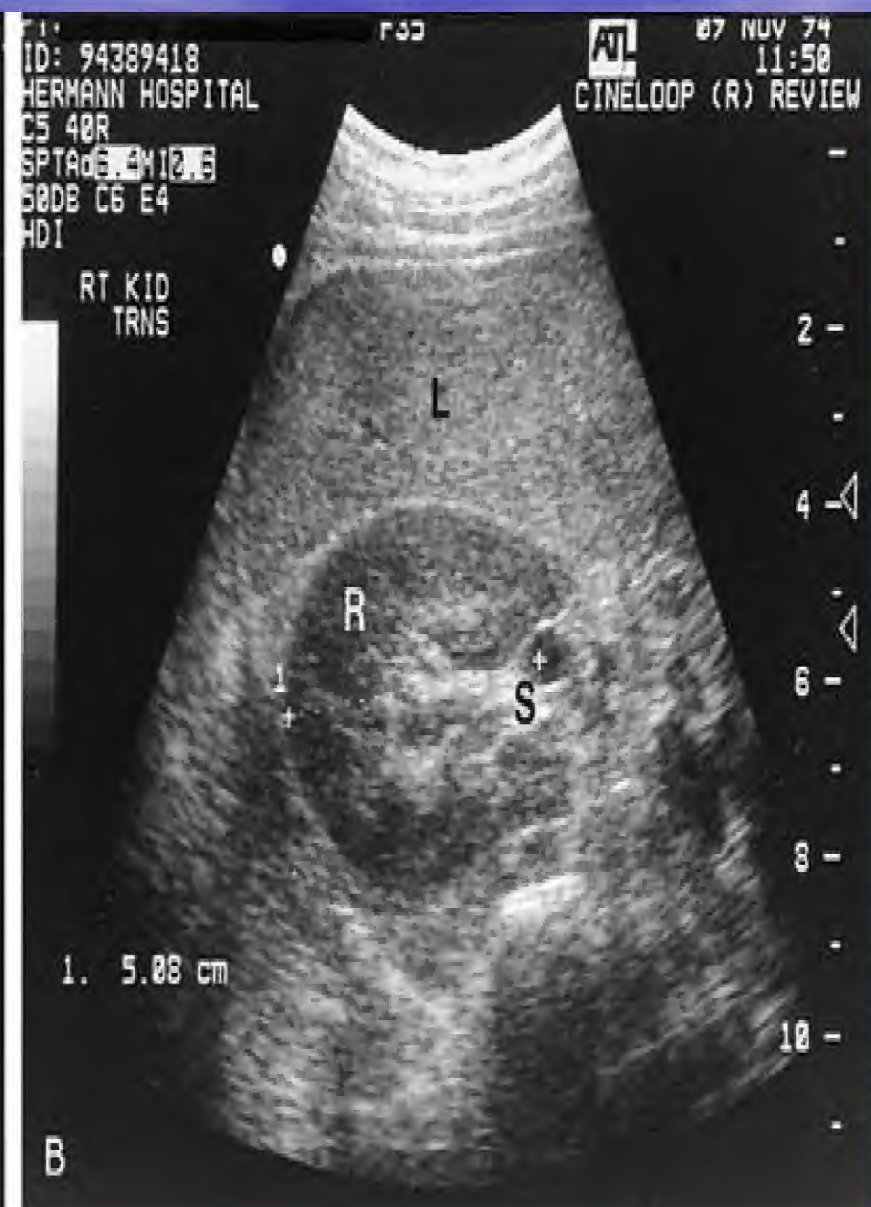

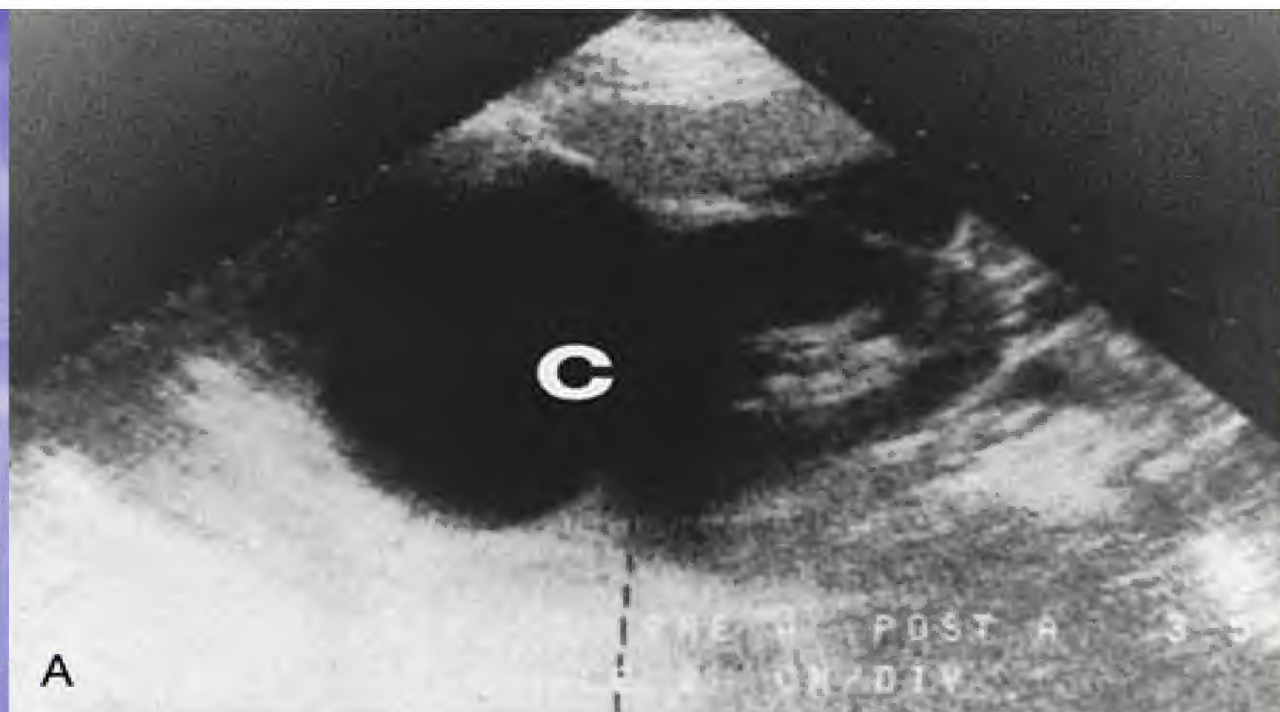

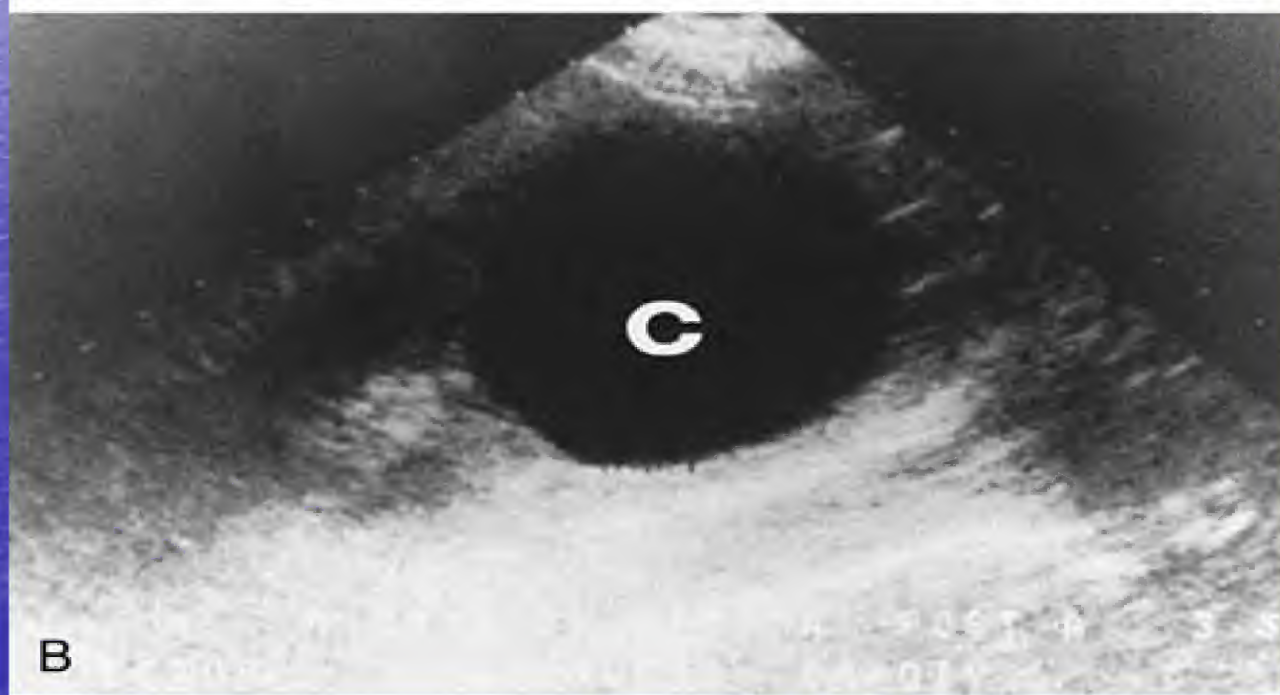

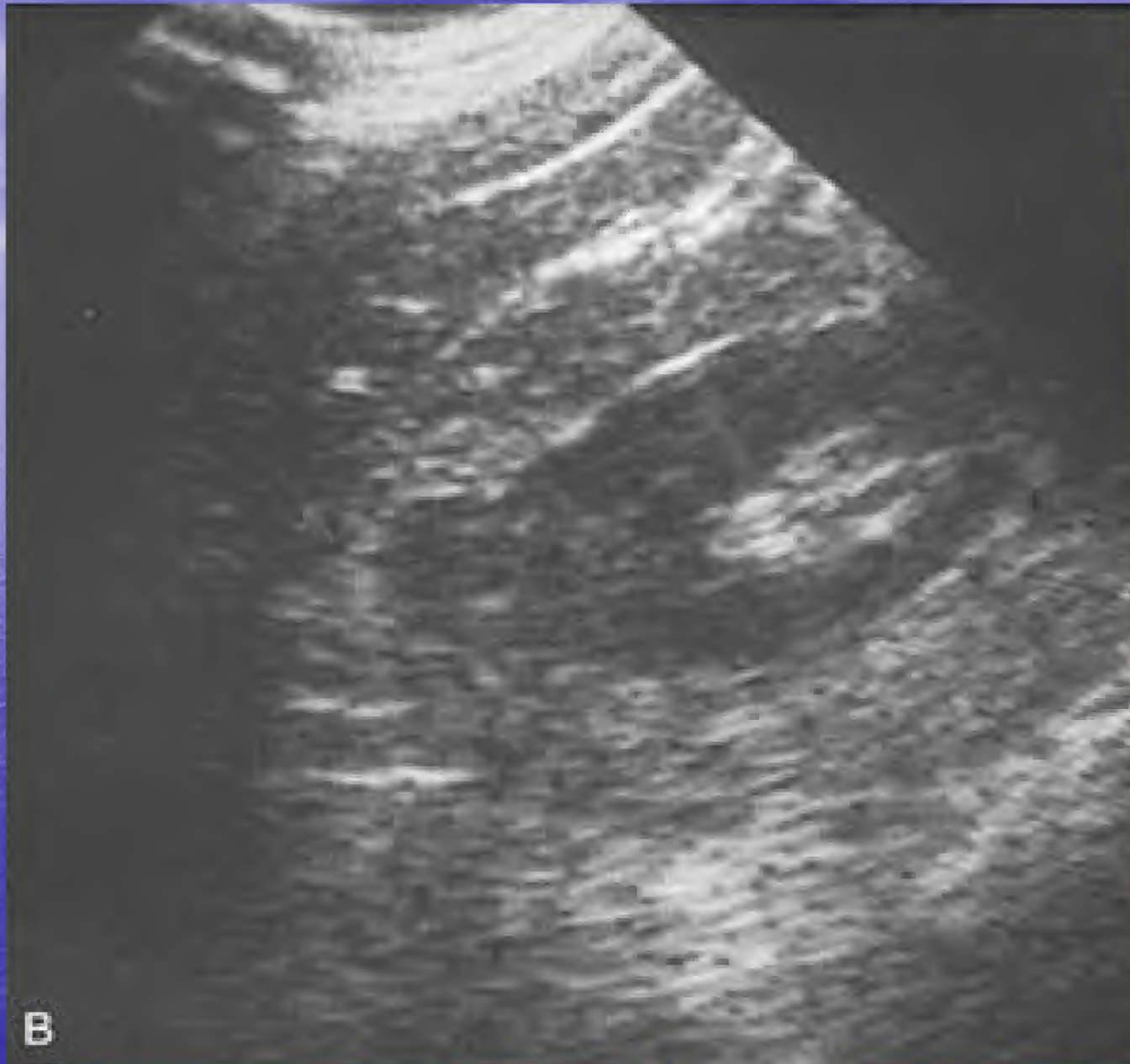

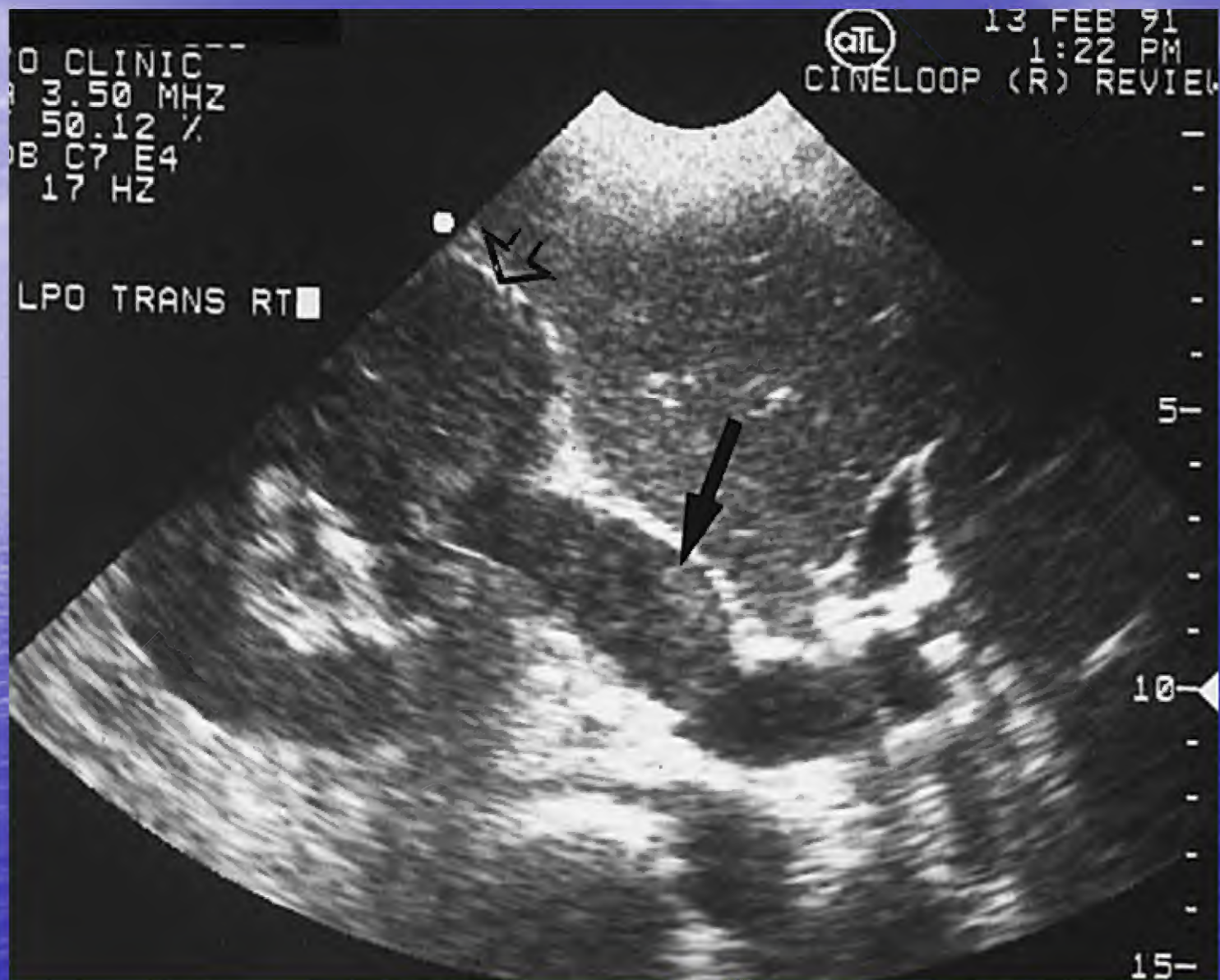

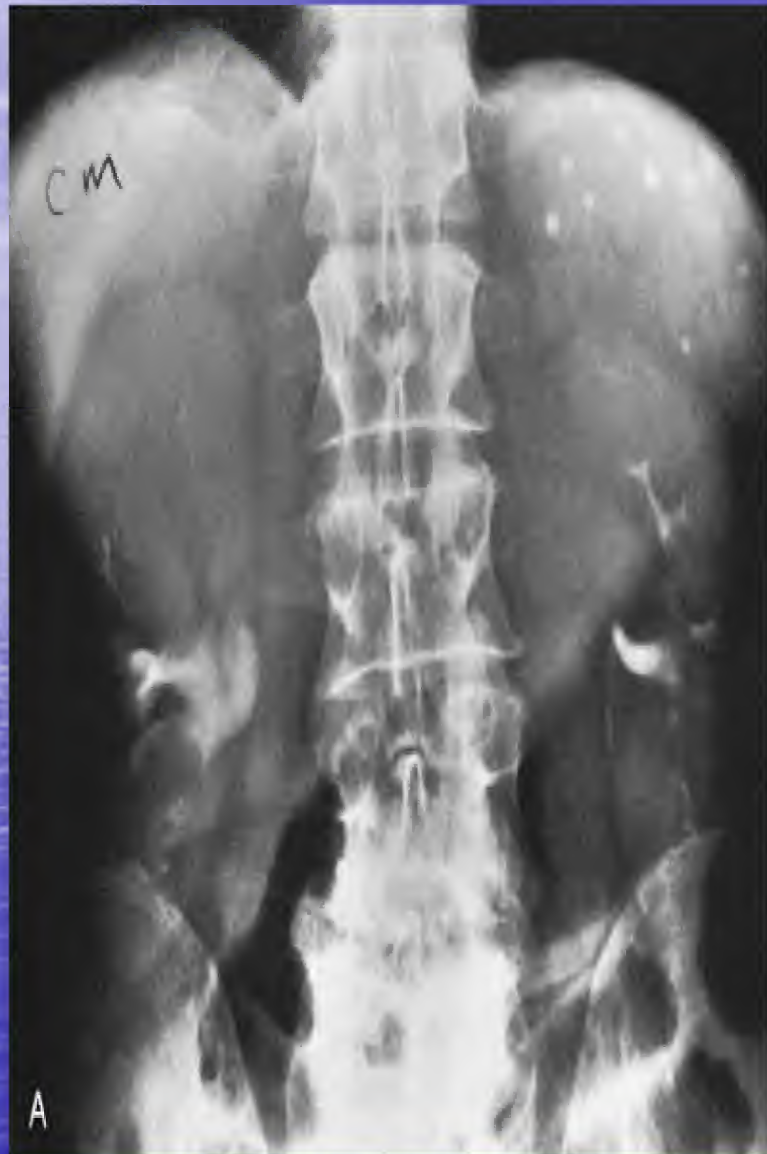

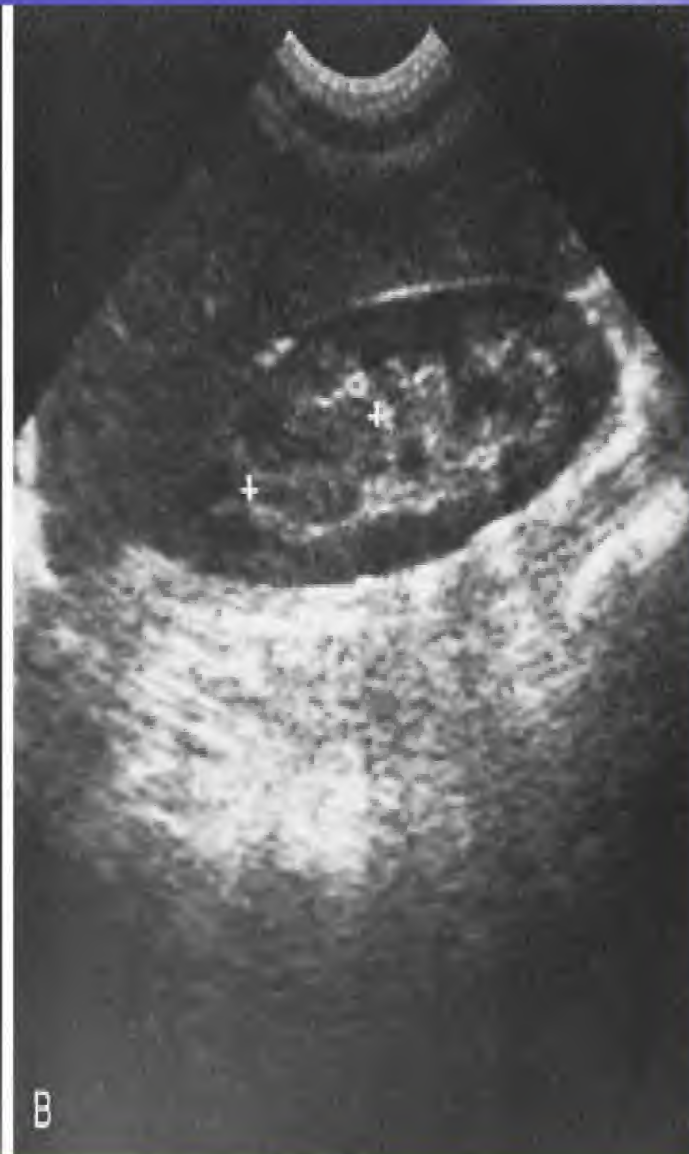

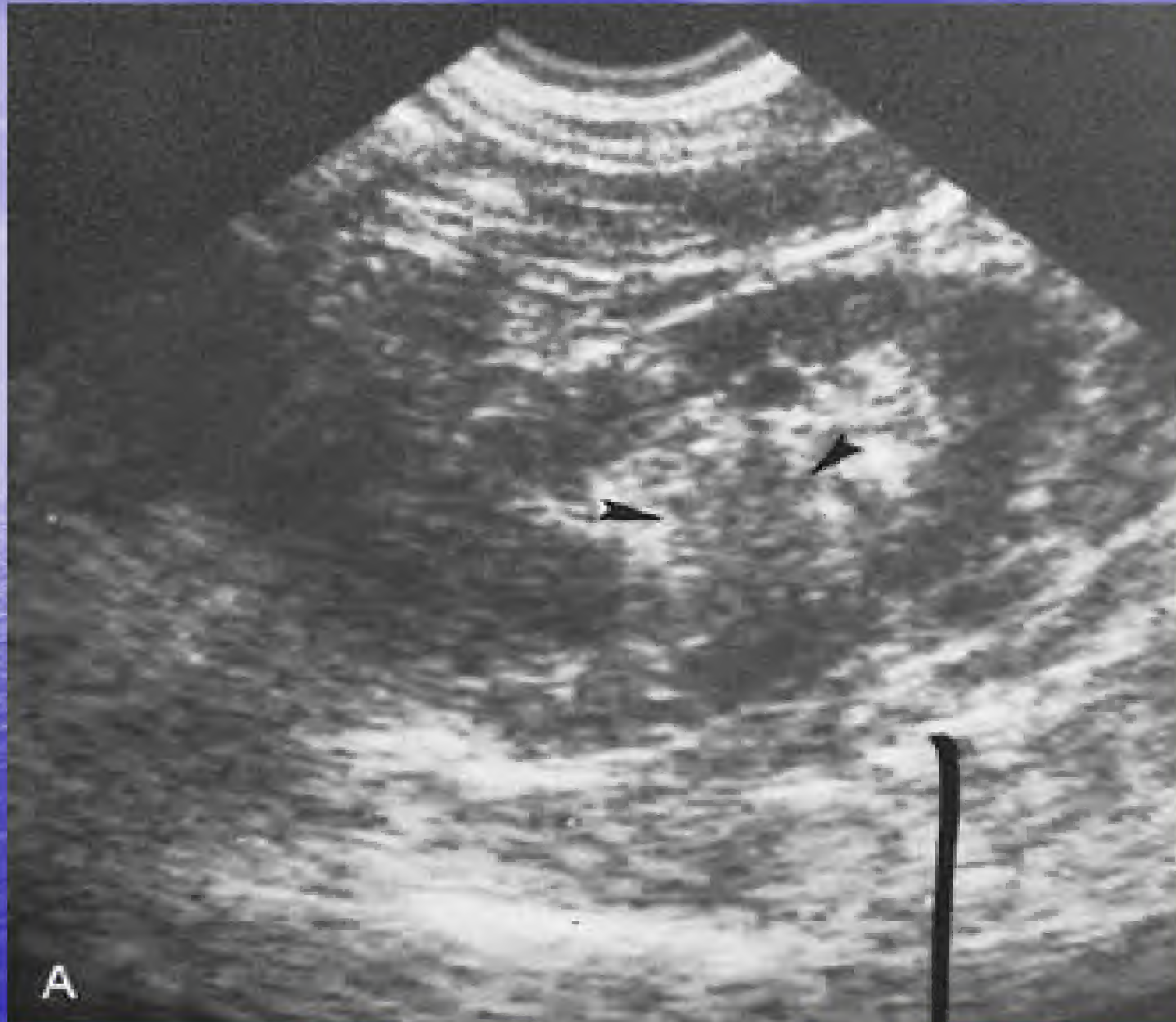

RAYO CLINIC

LIVER T1J

LT Kidney

B











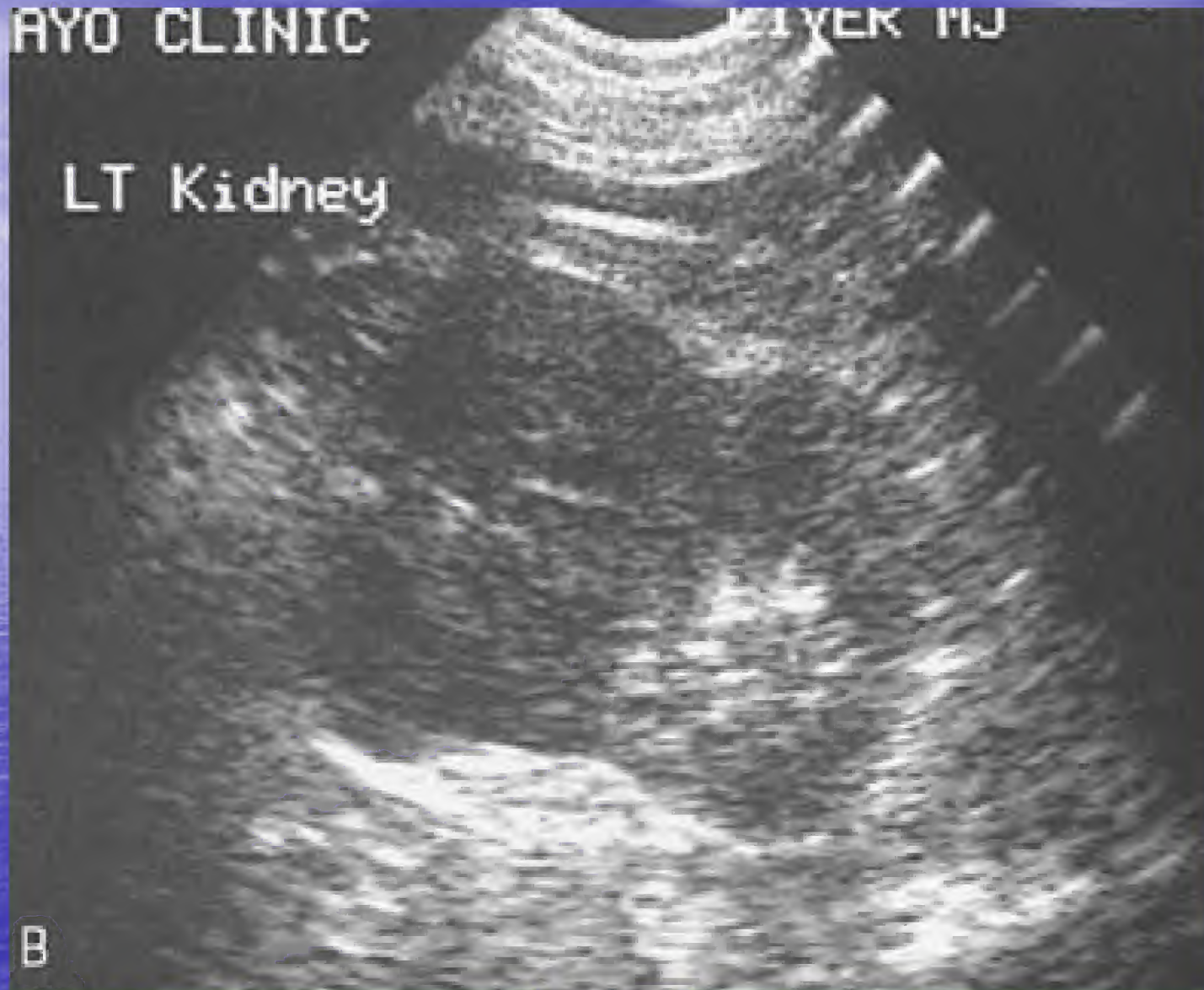

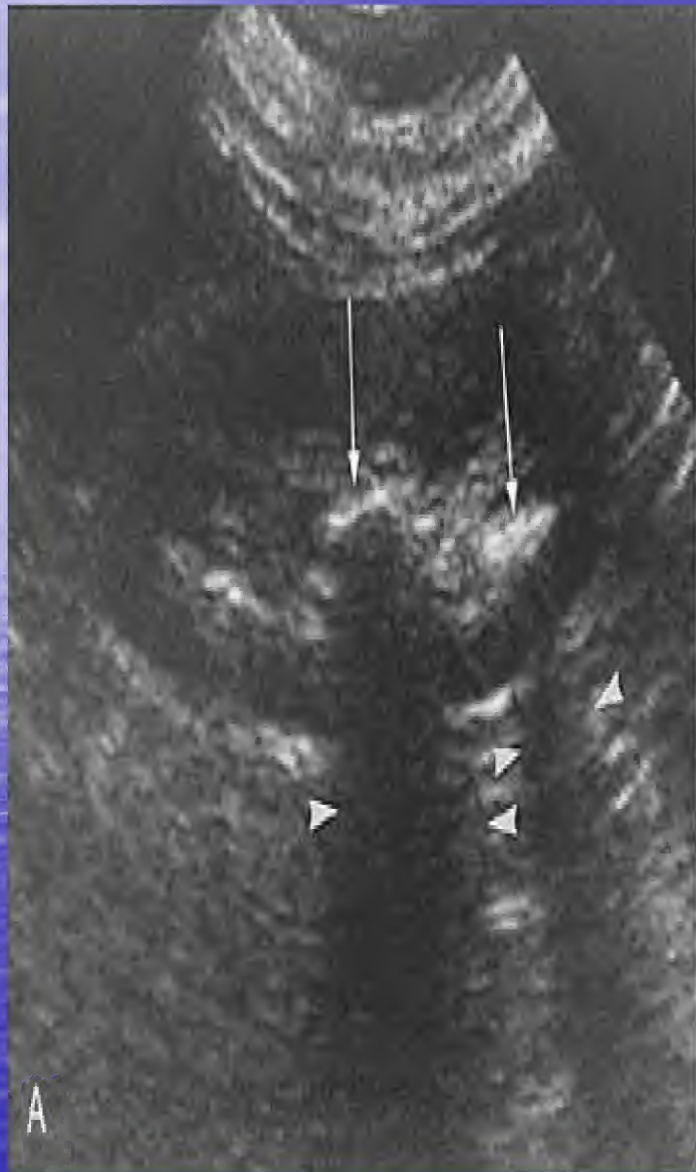

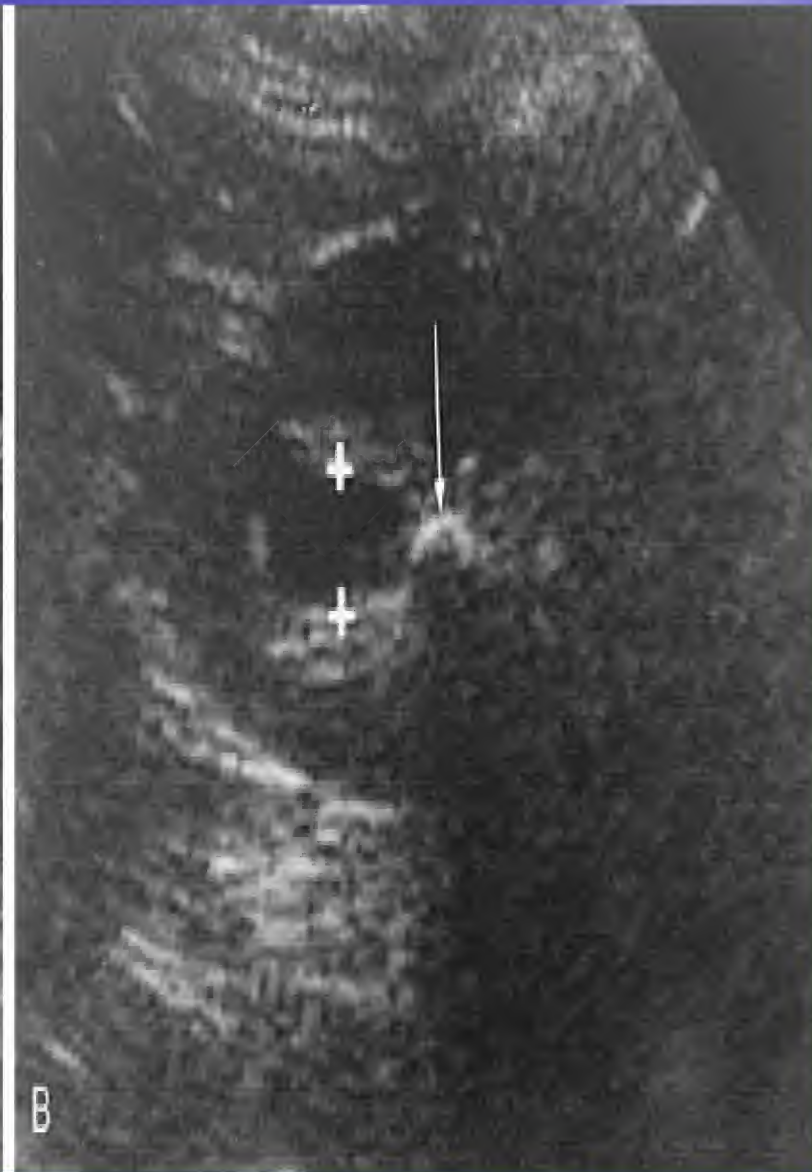

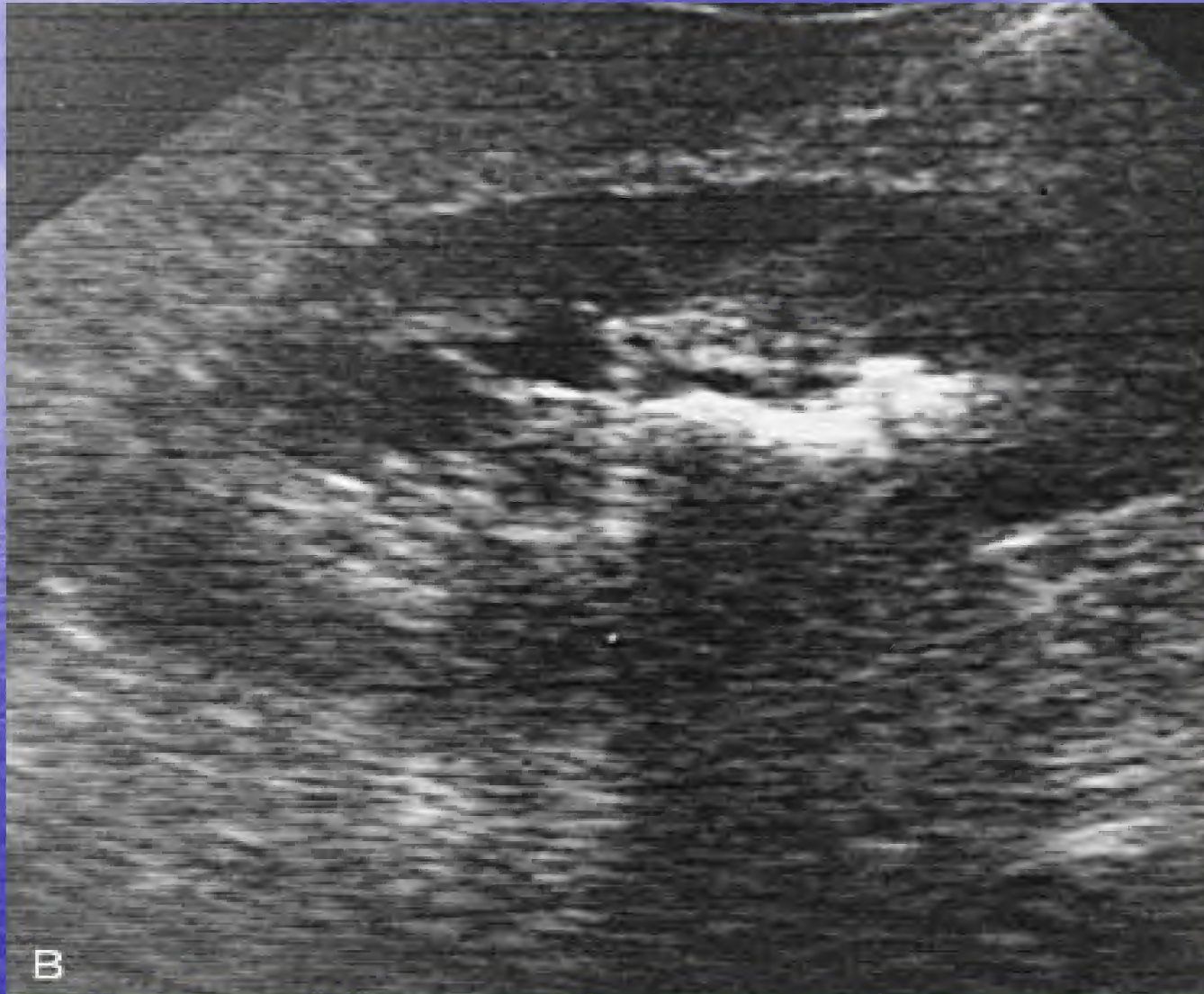

LONG RT KIDNEY  
LAT UPPER



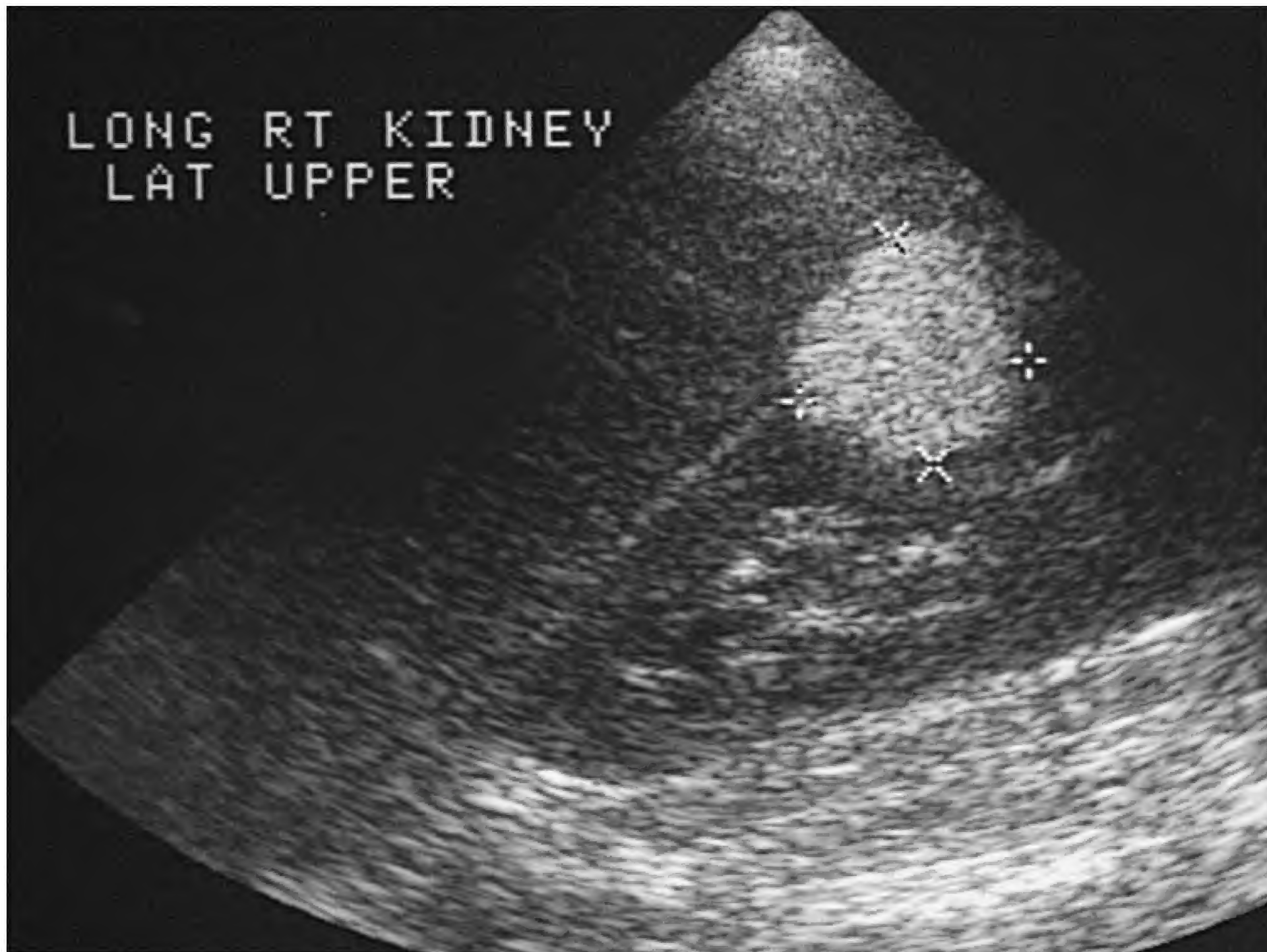

HYO CLINIC

LIVER HJ

LT Kidney

B

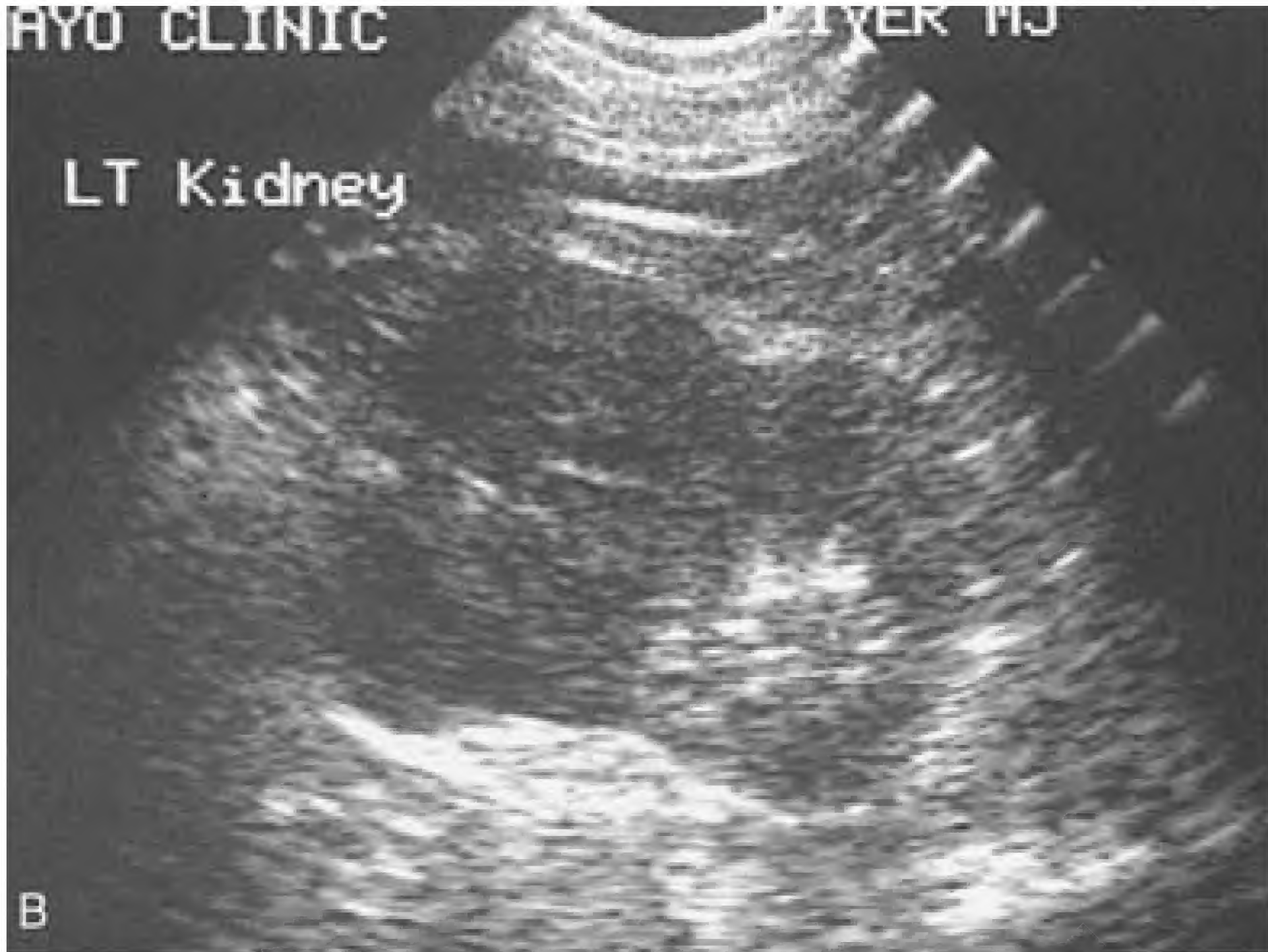

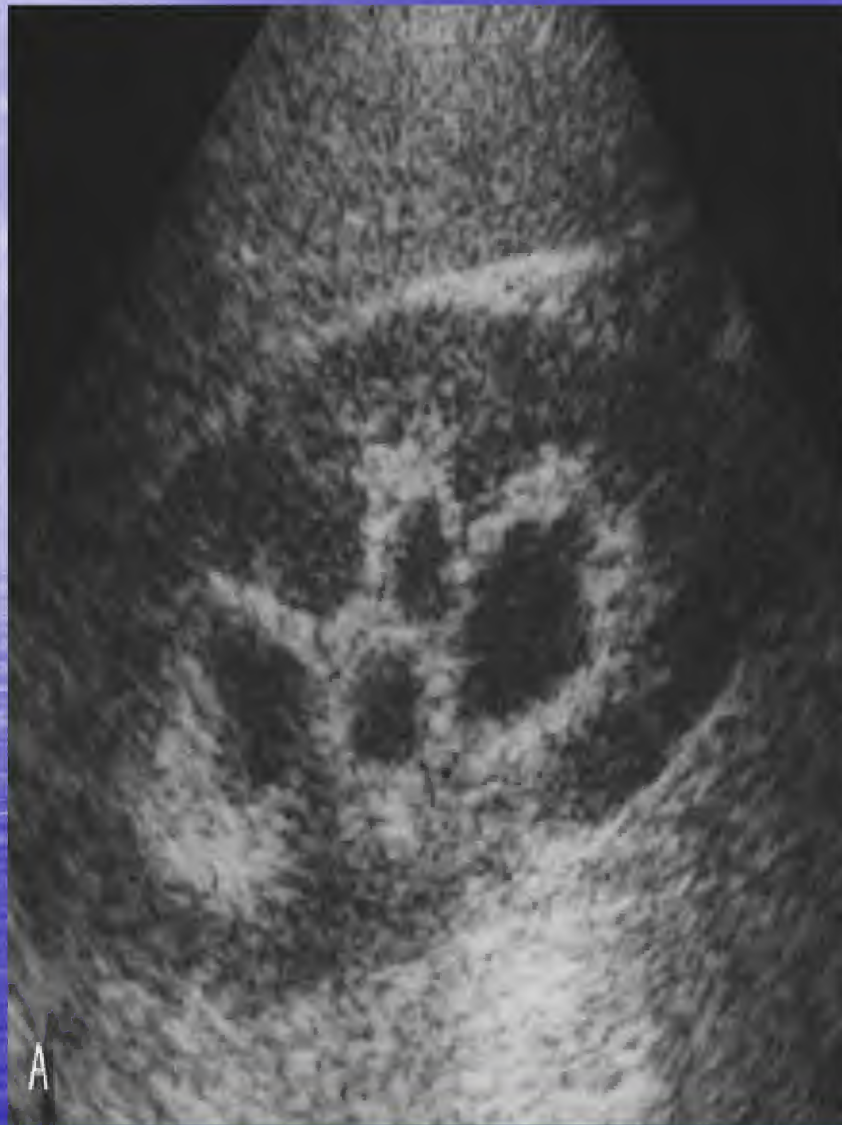

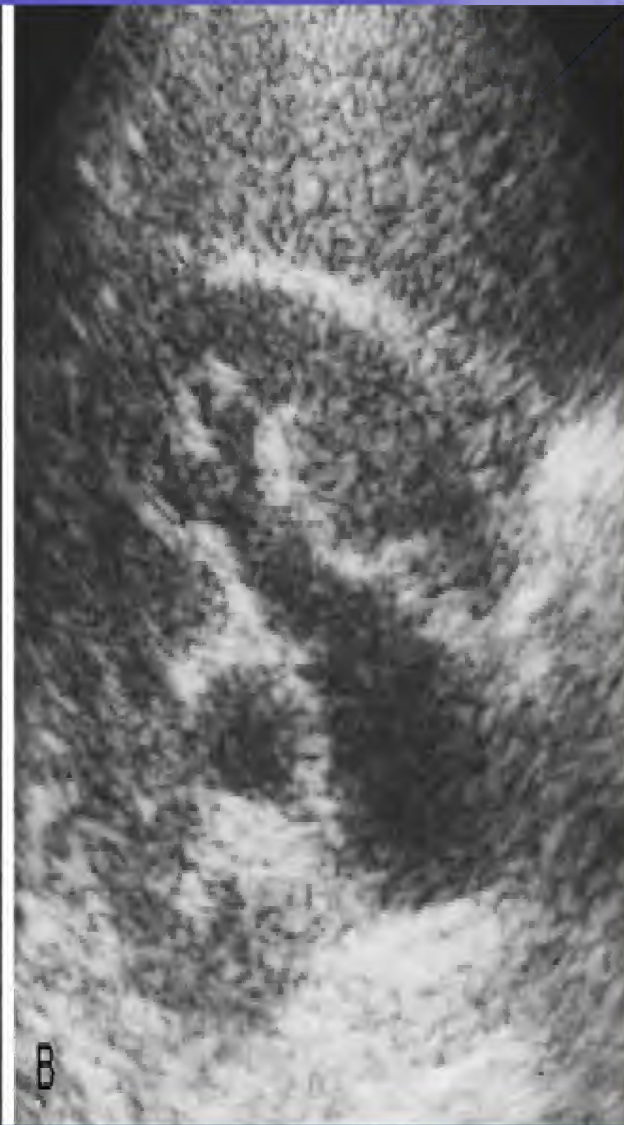

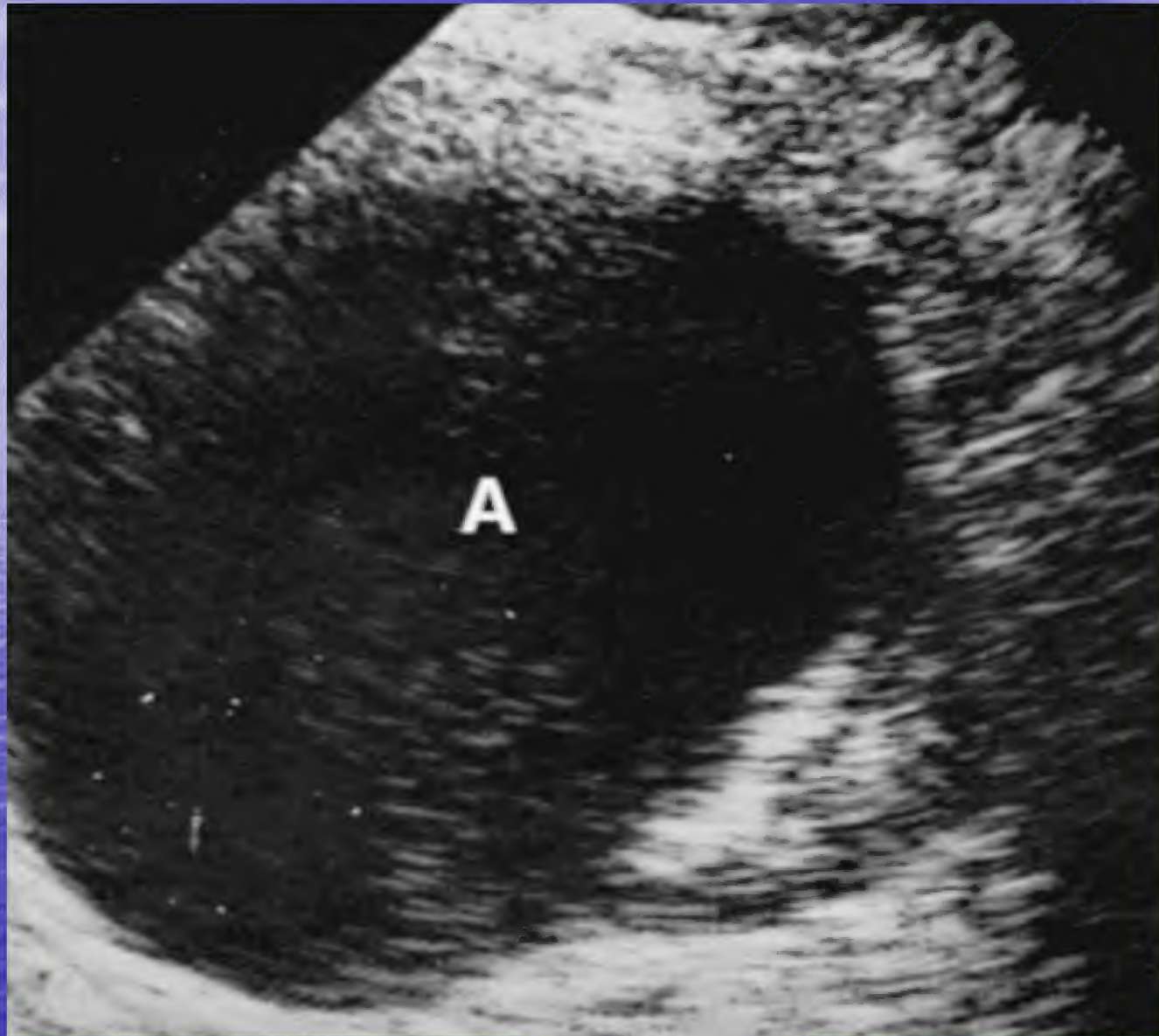

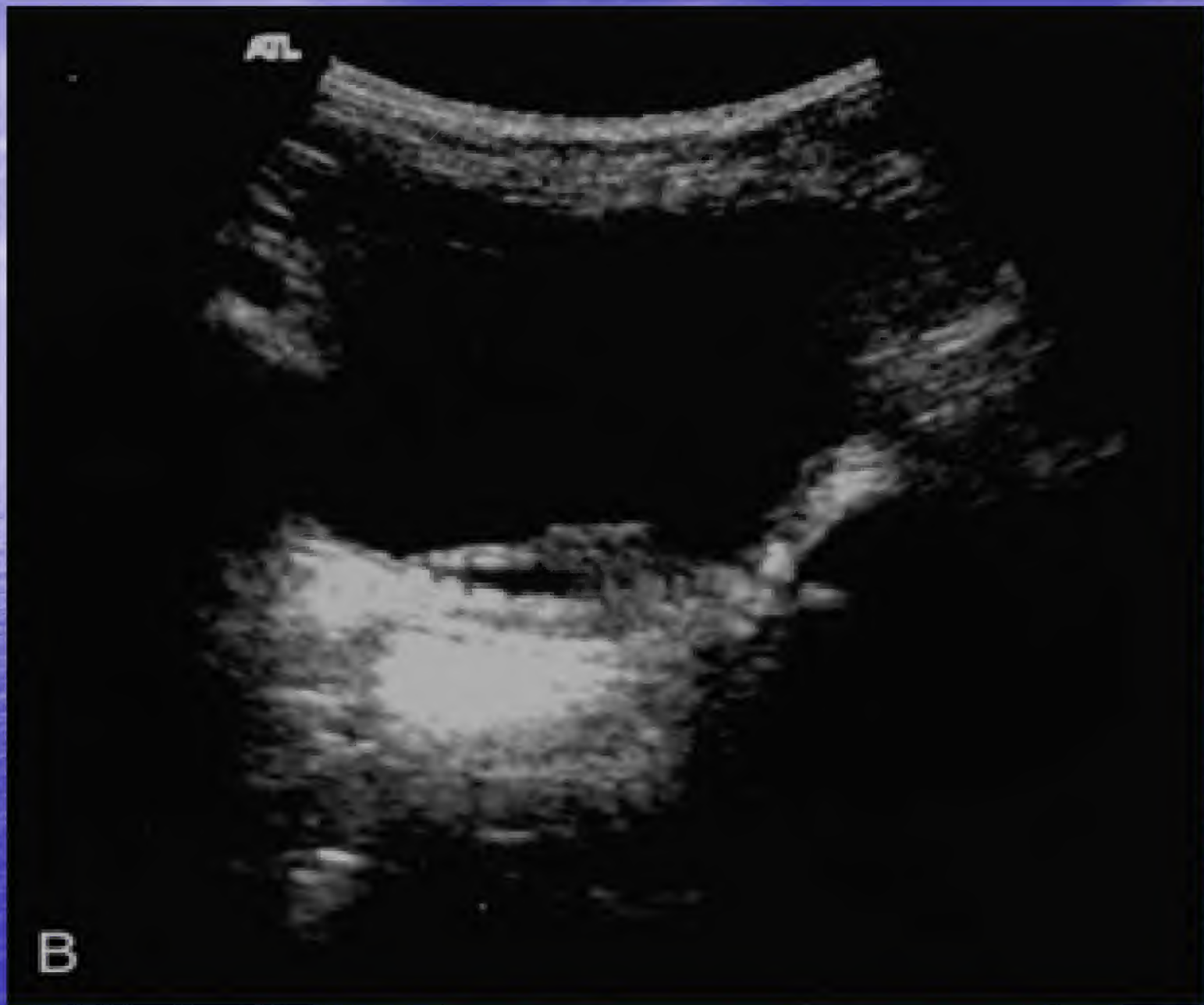

**Normal testis are homogenous and symmetrical**





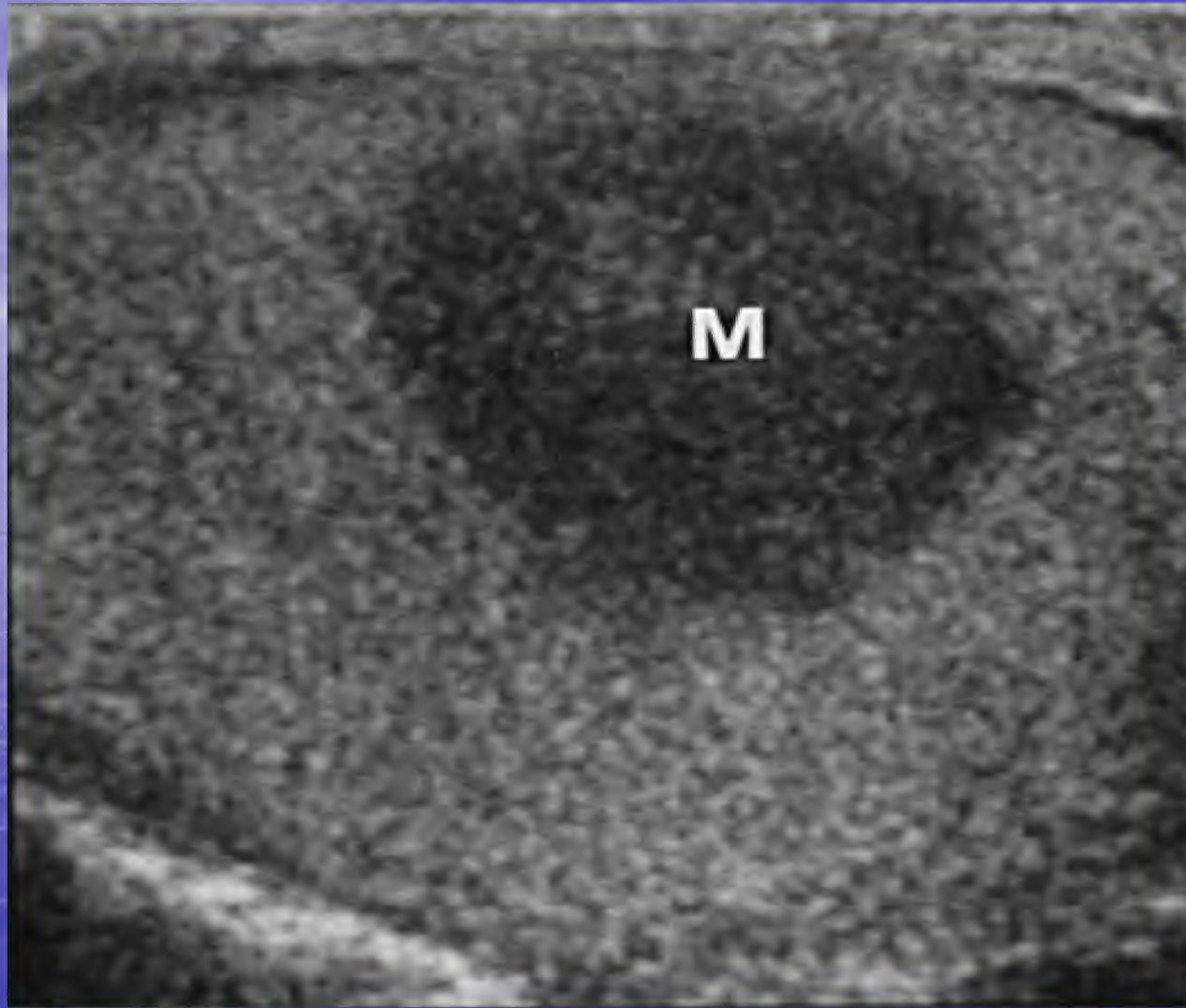

**Testicular tumor**



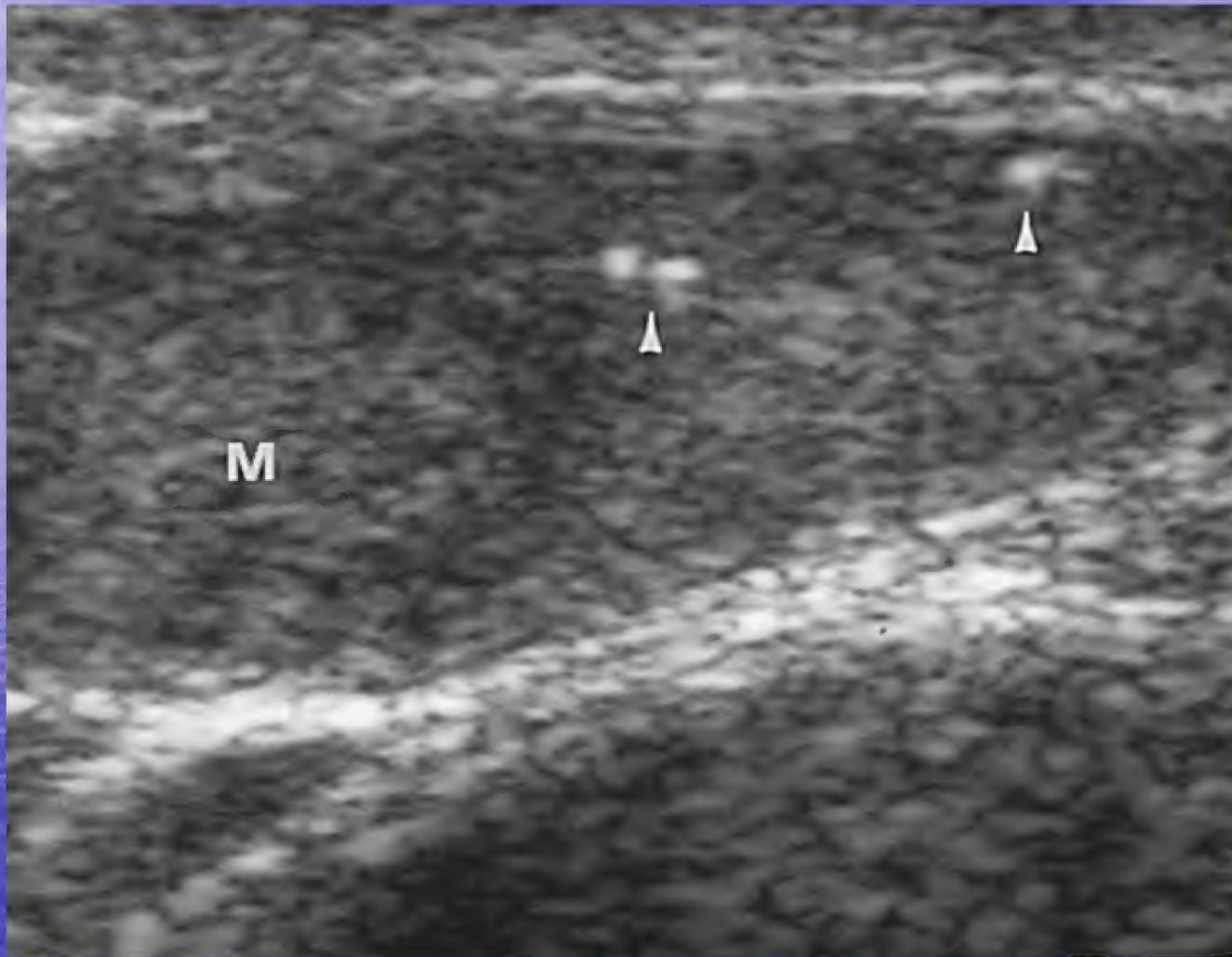

**seminoma**



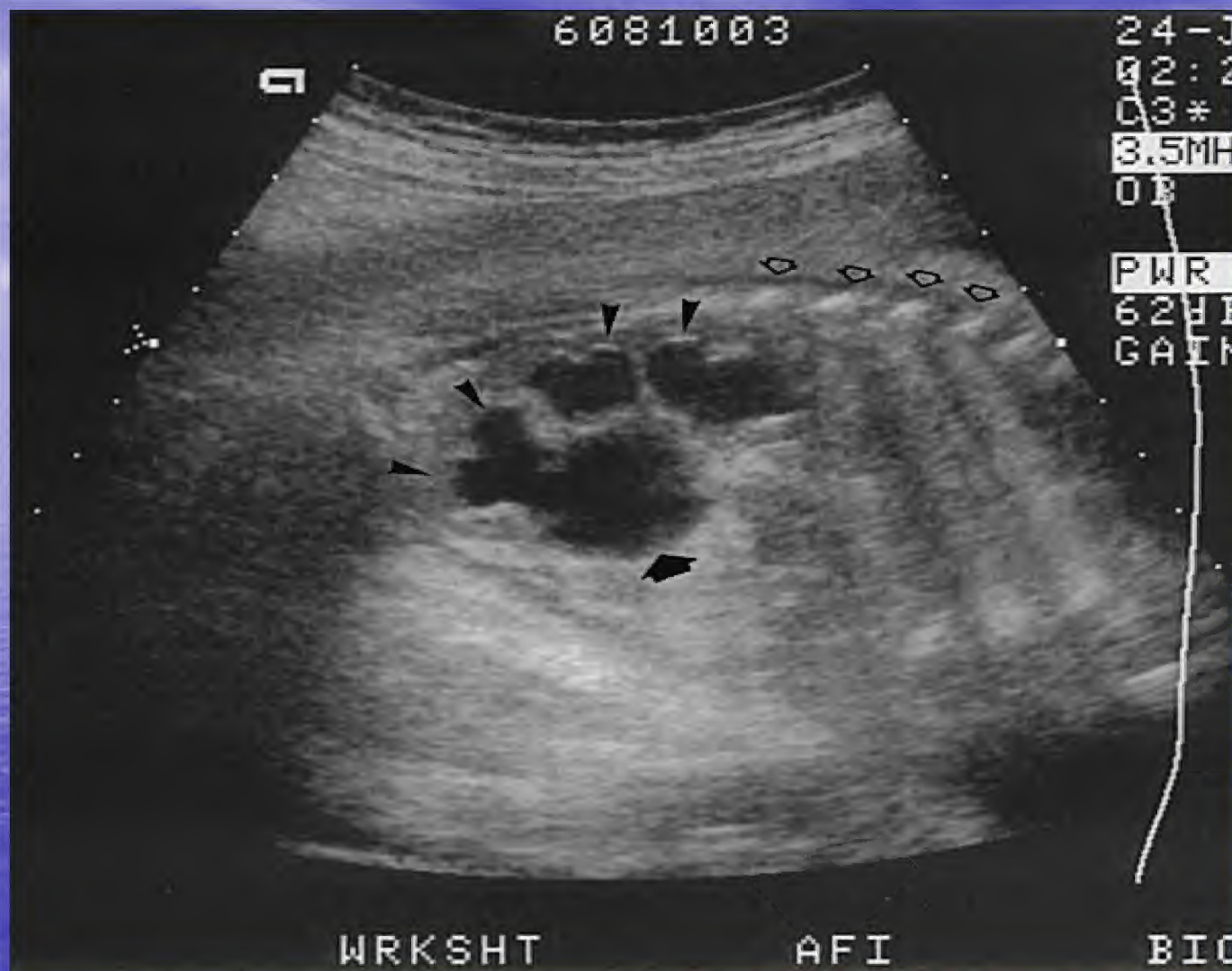

**Pre-natal hydronephrosis**

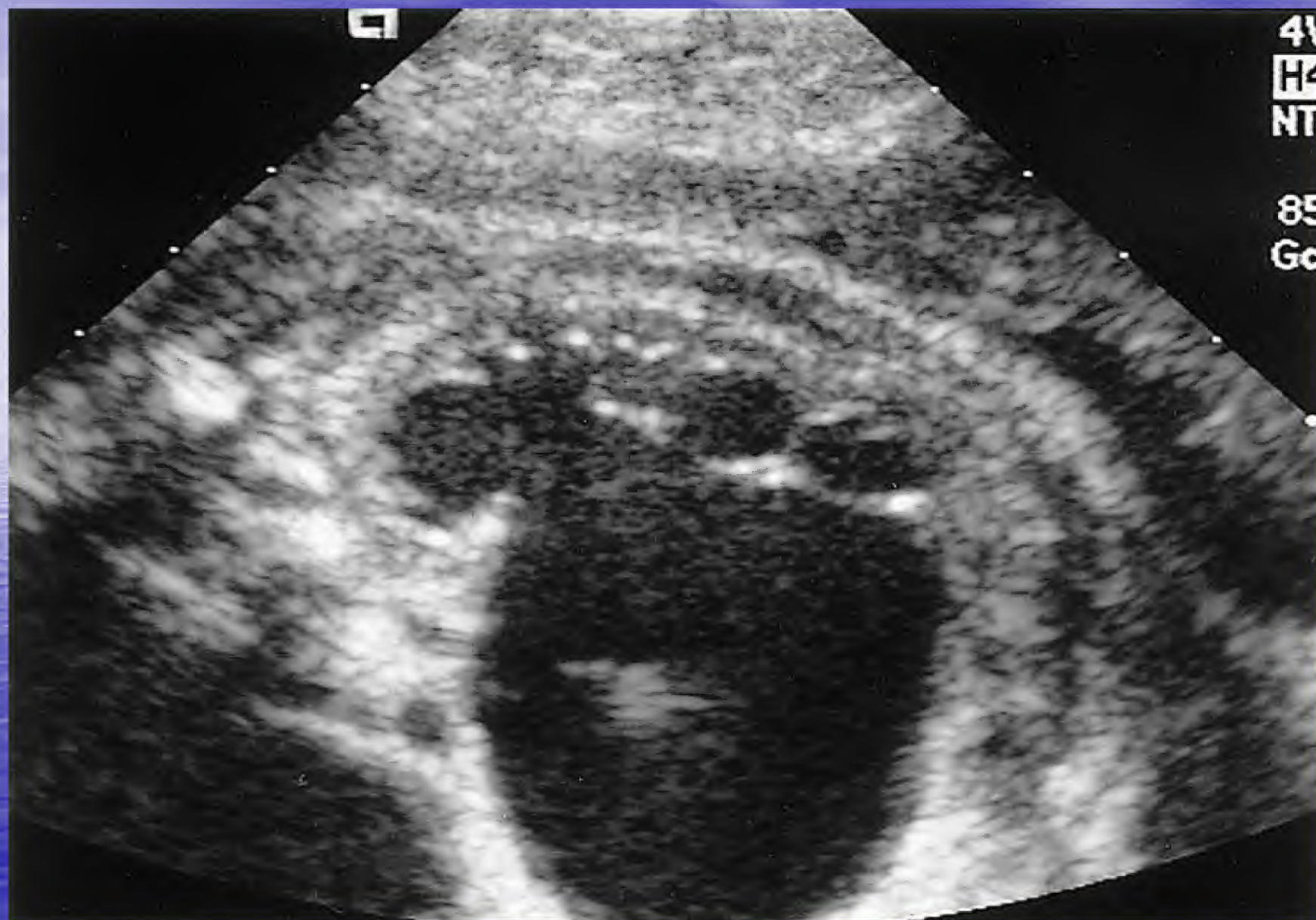

4V  
H2  
NT  
85  
Go

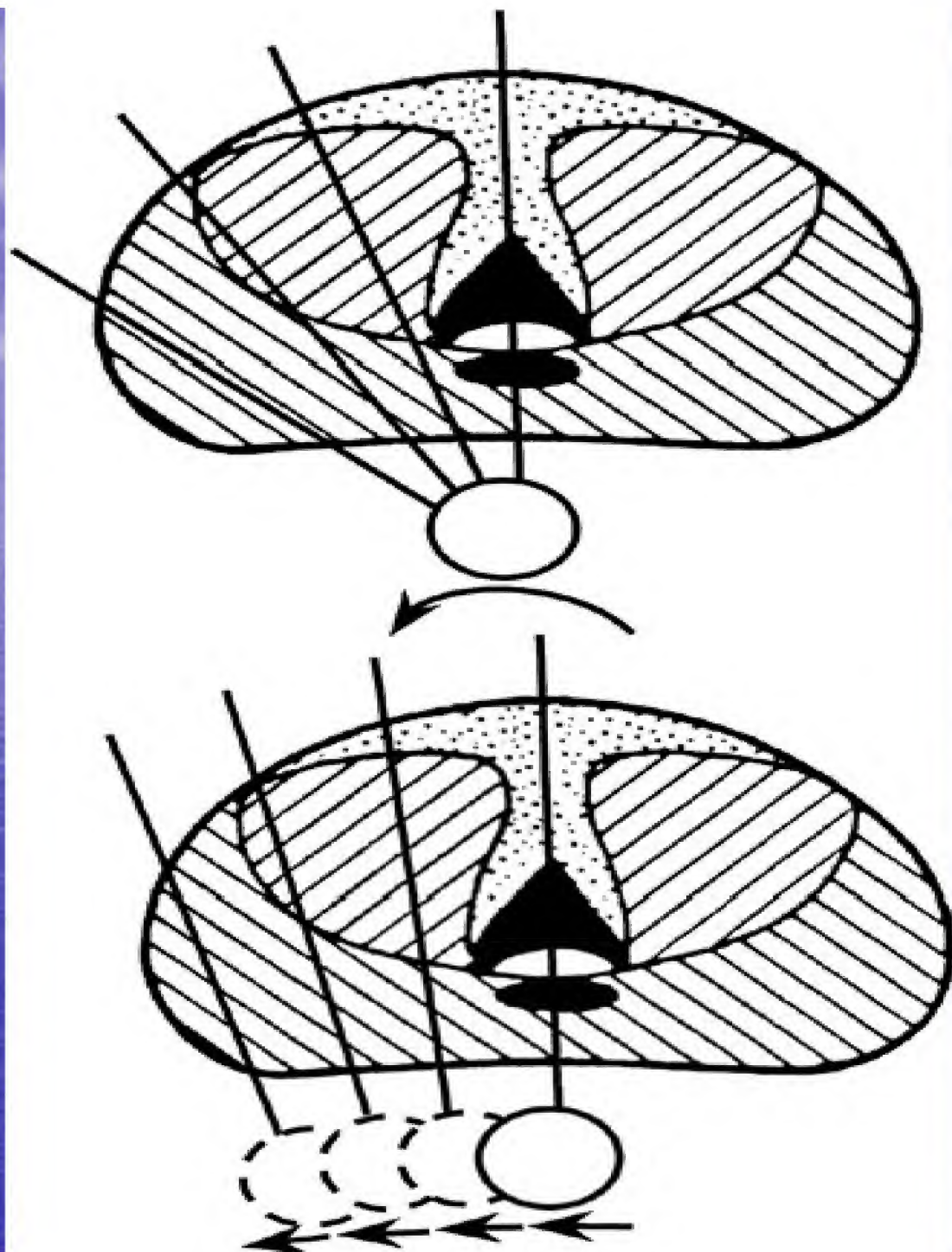

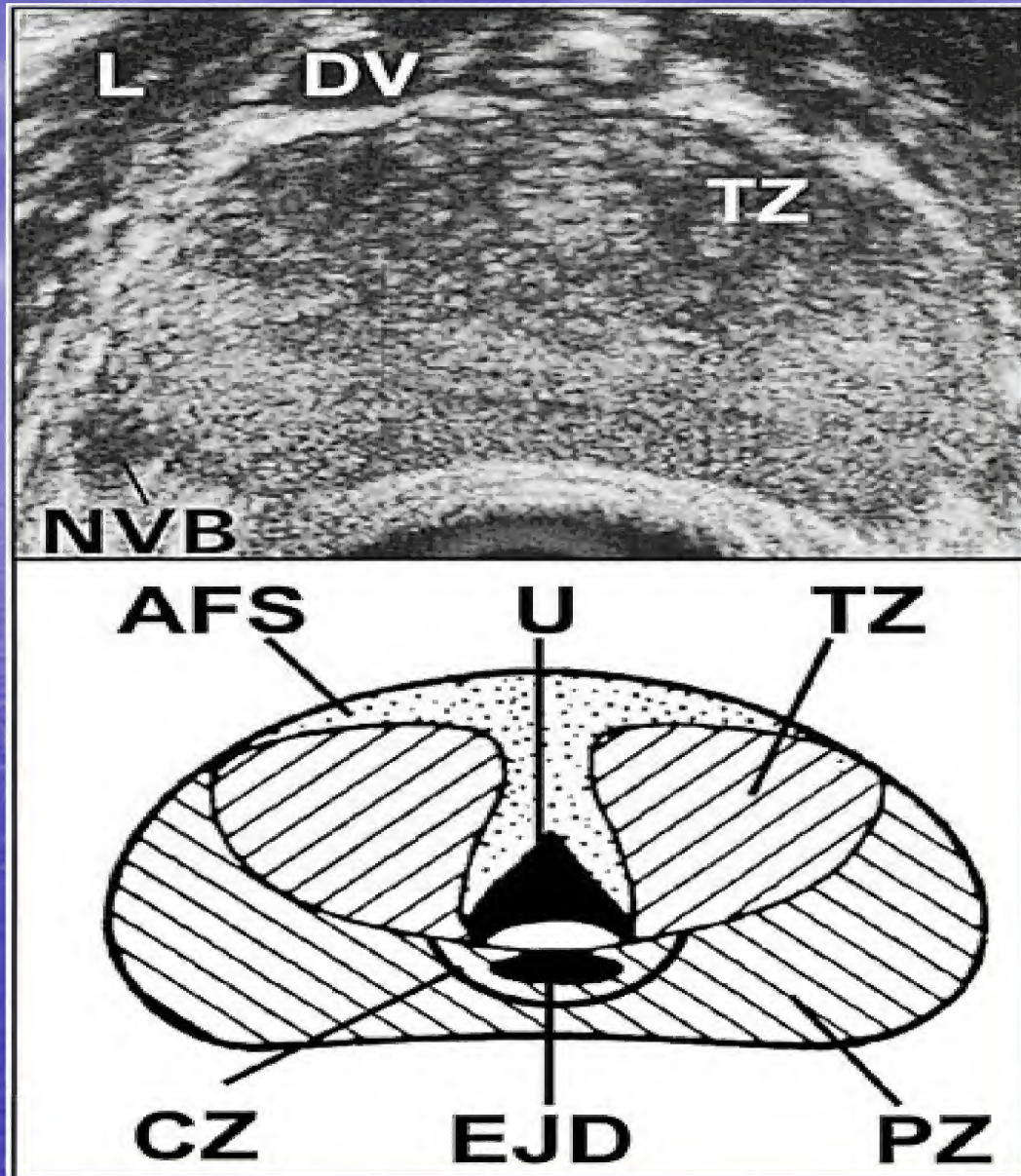

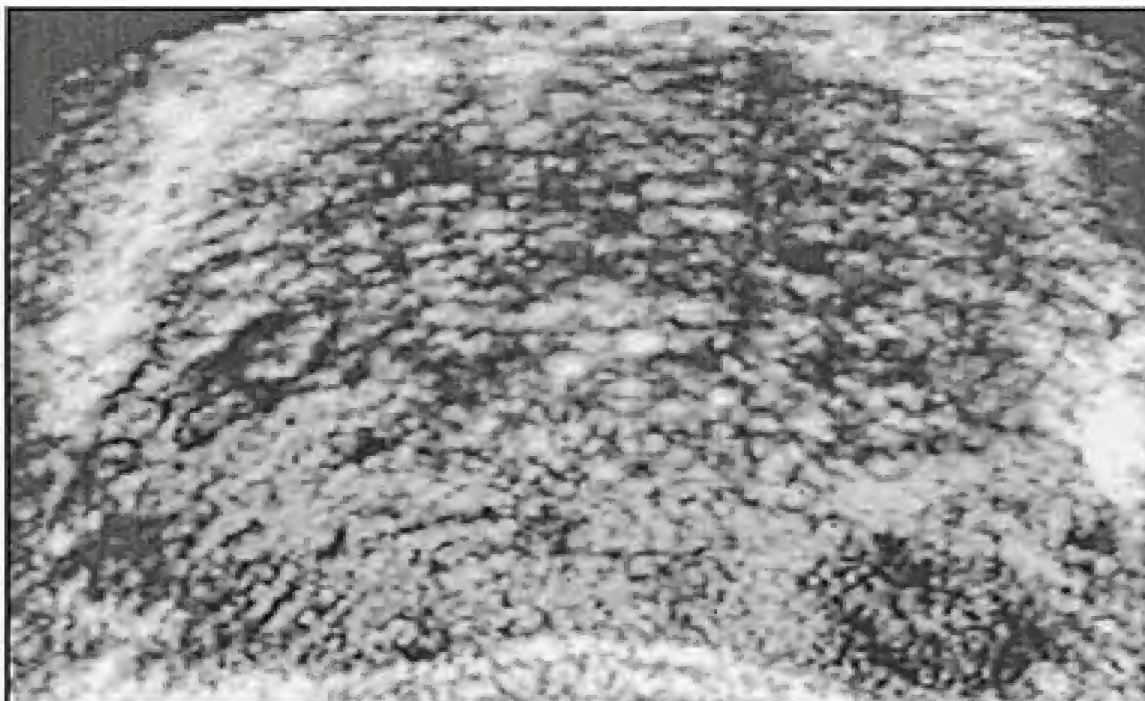

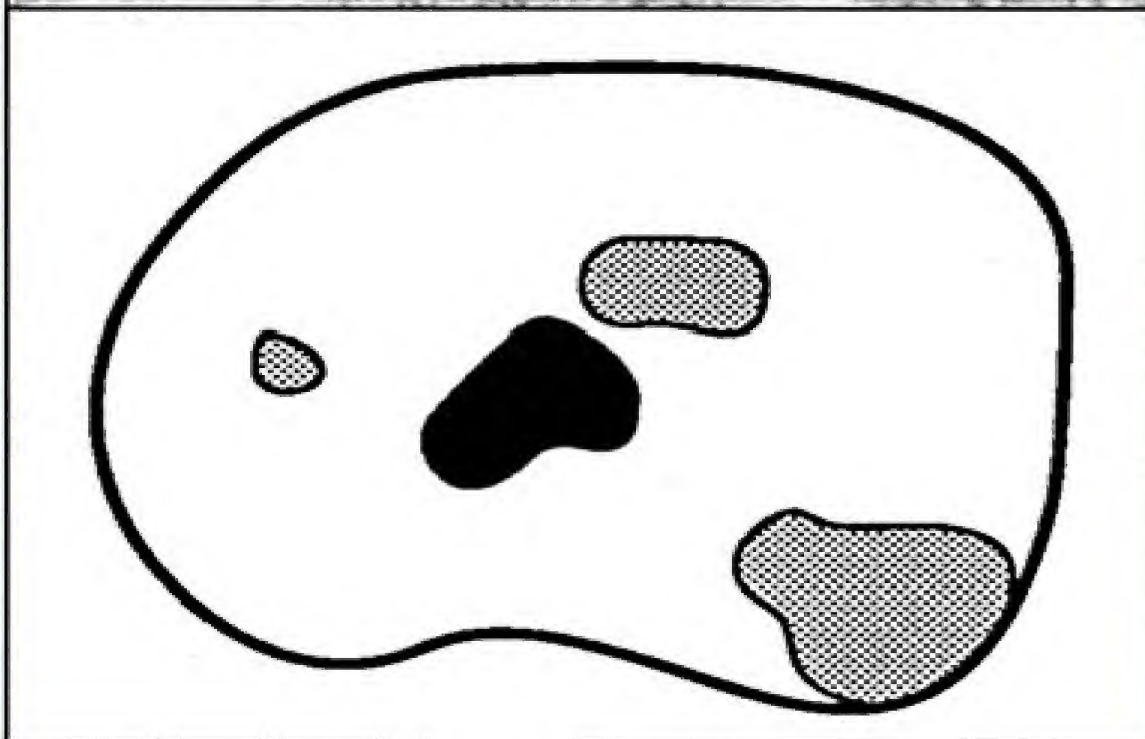

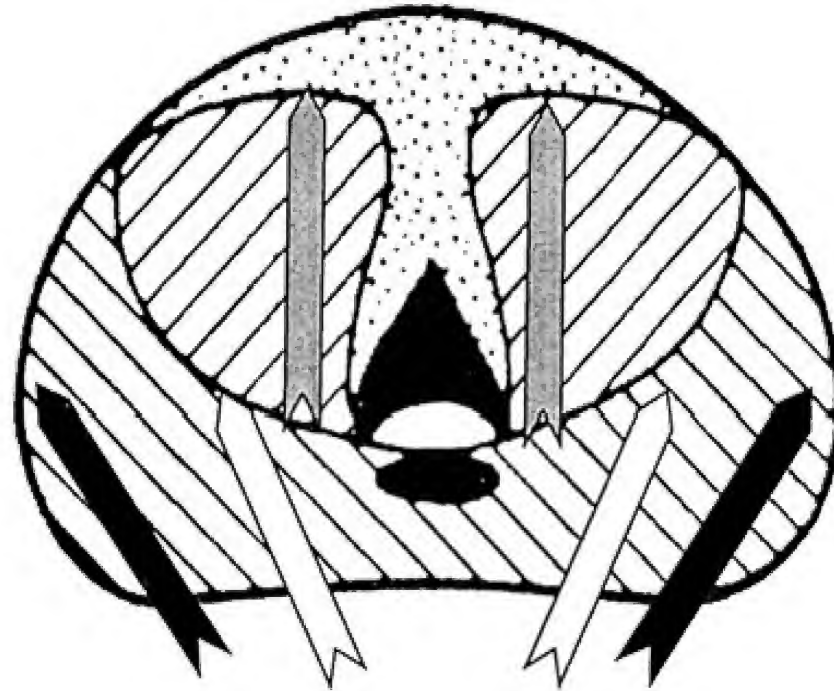

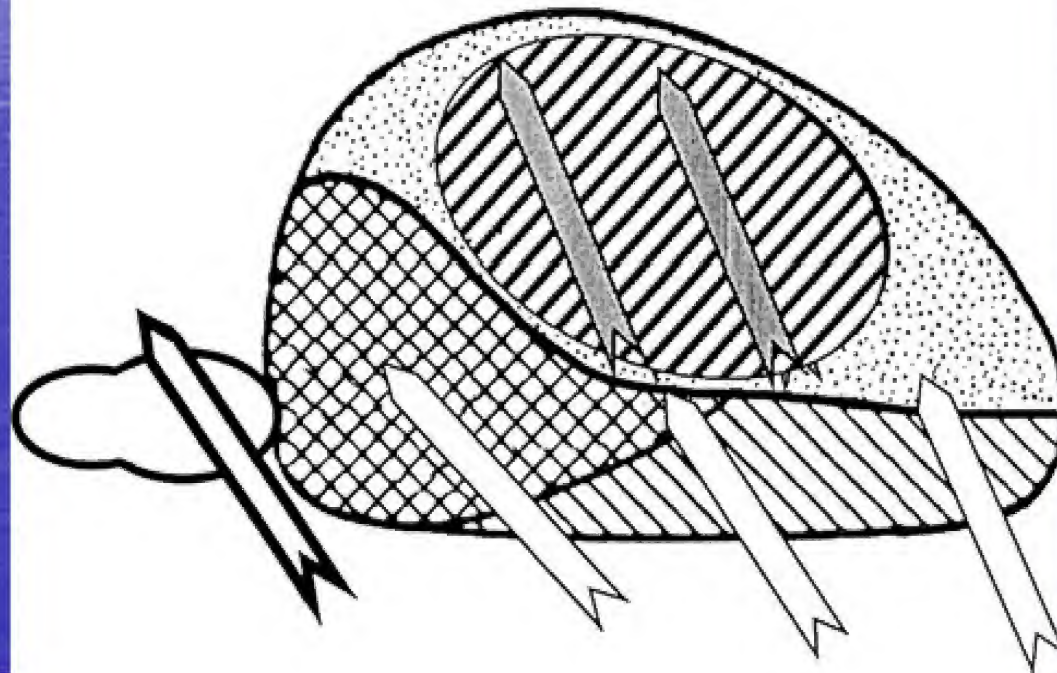

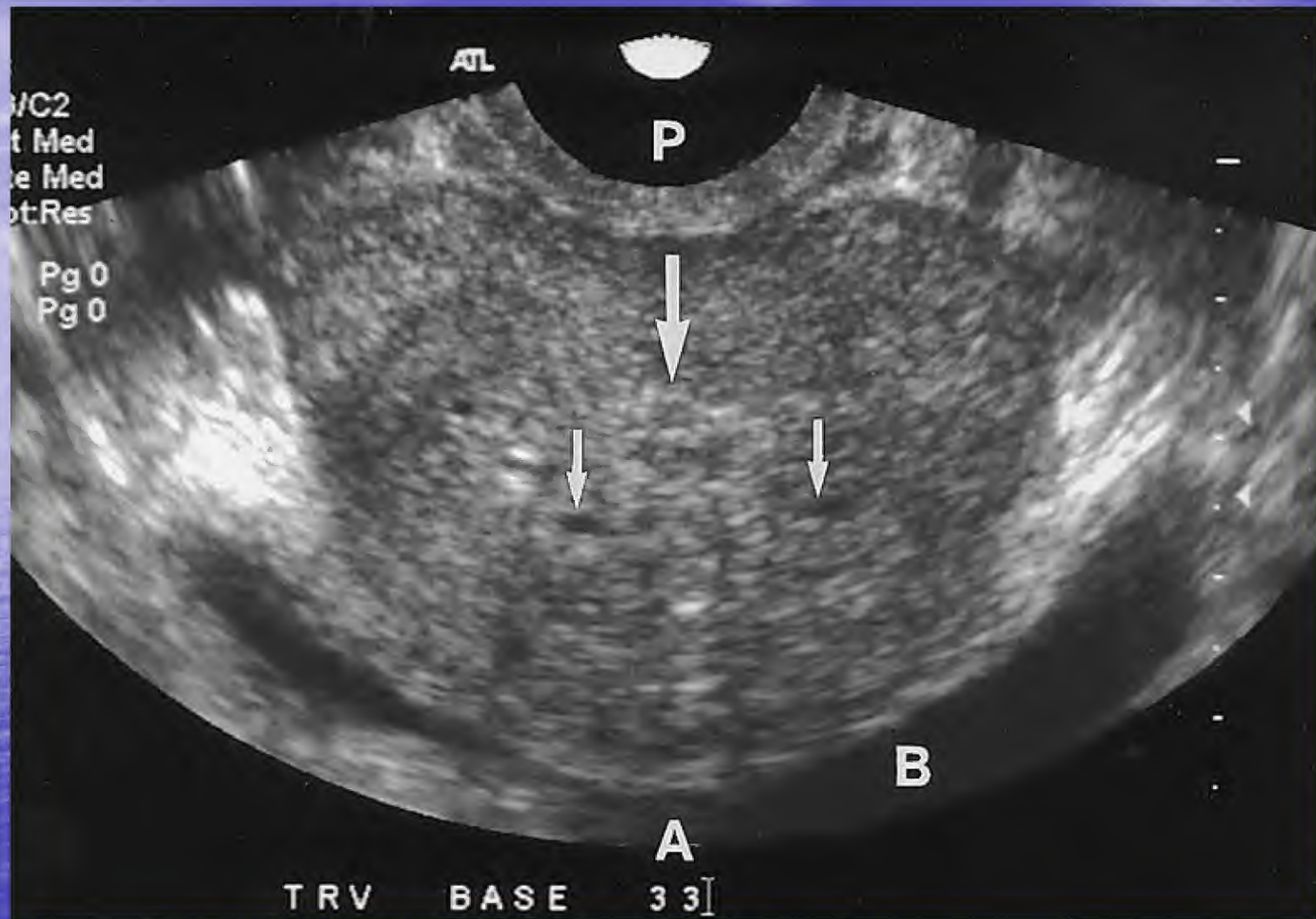

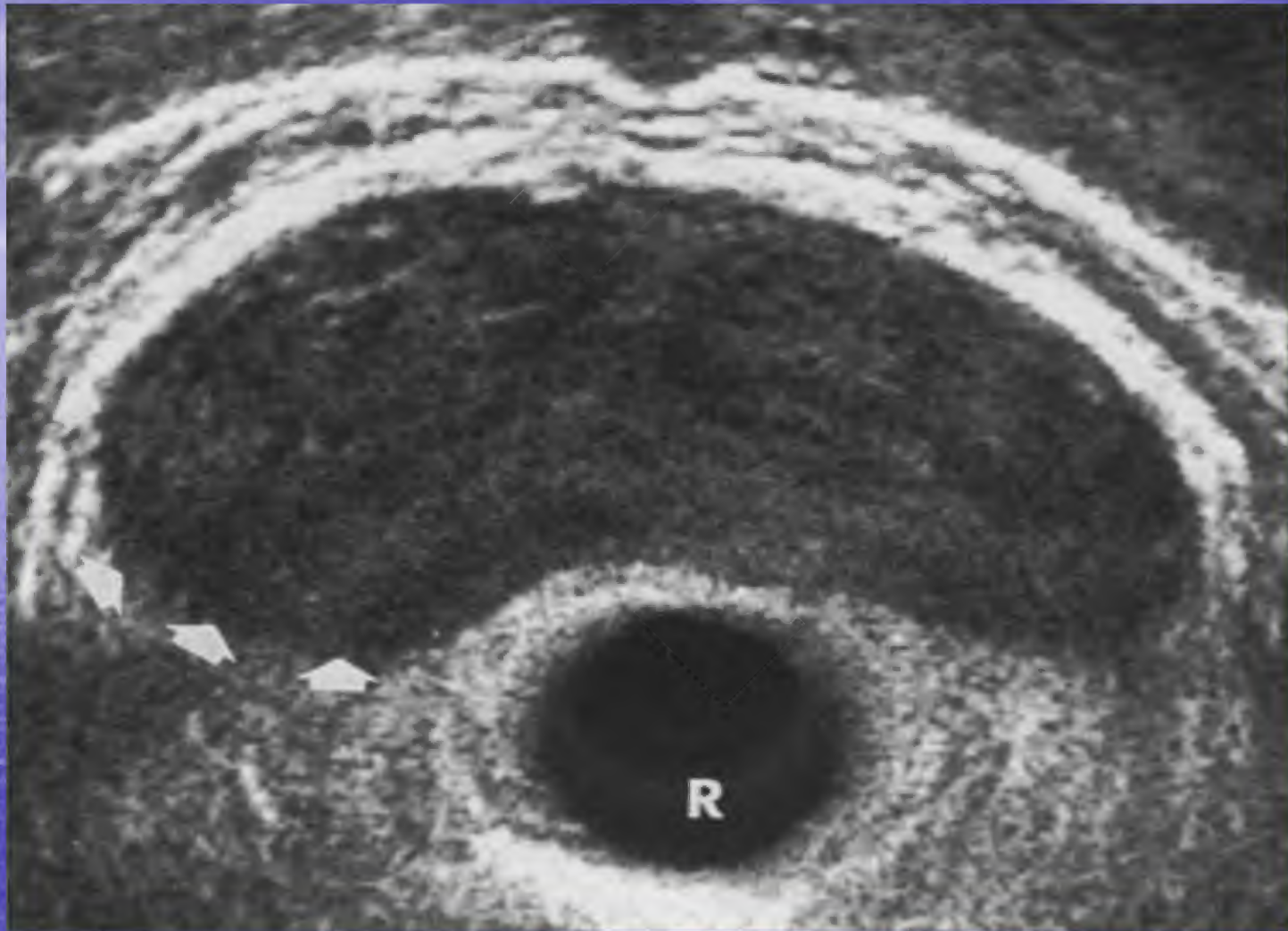

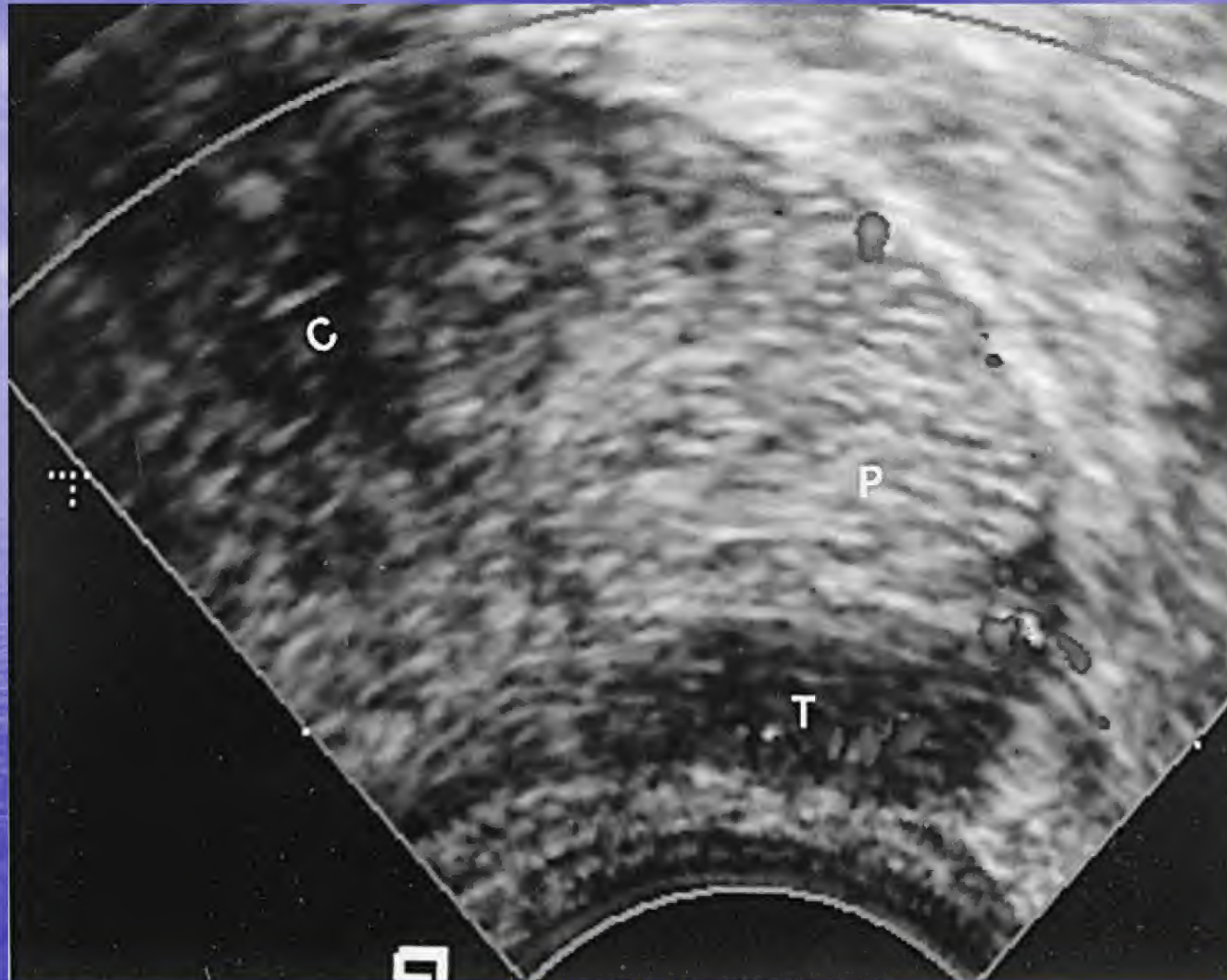

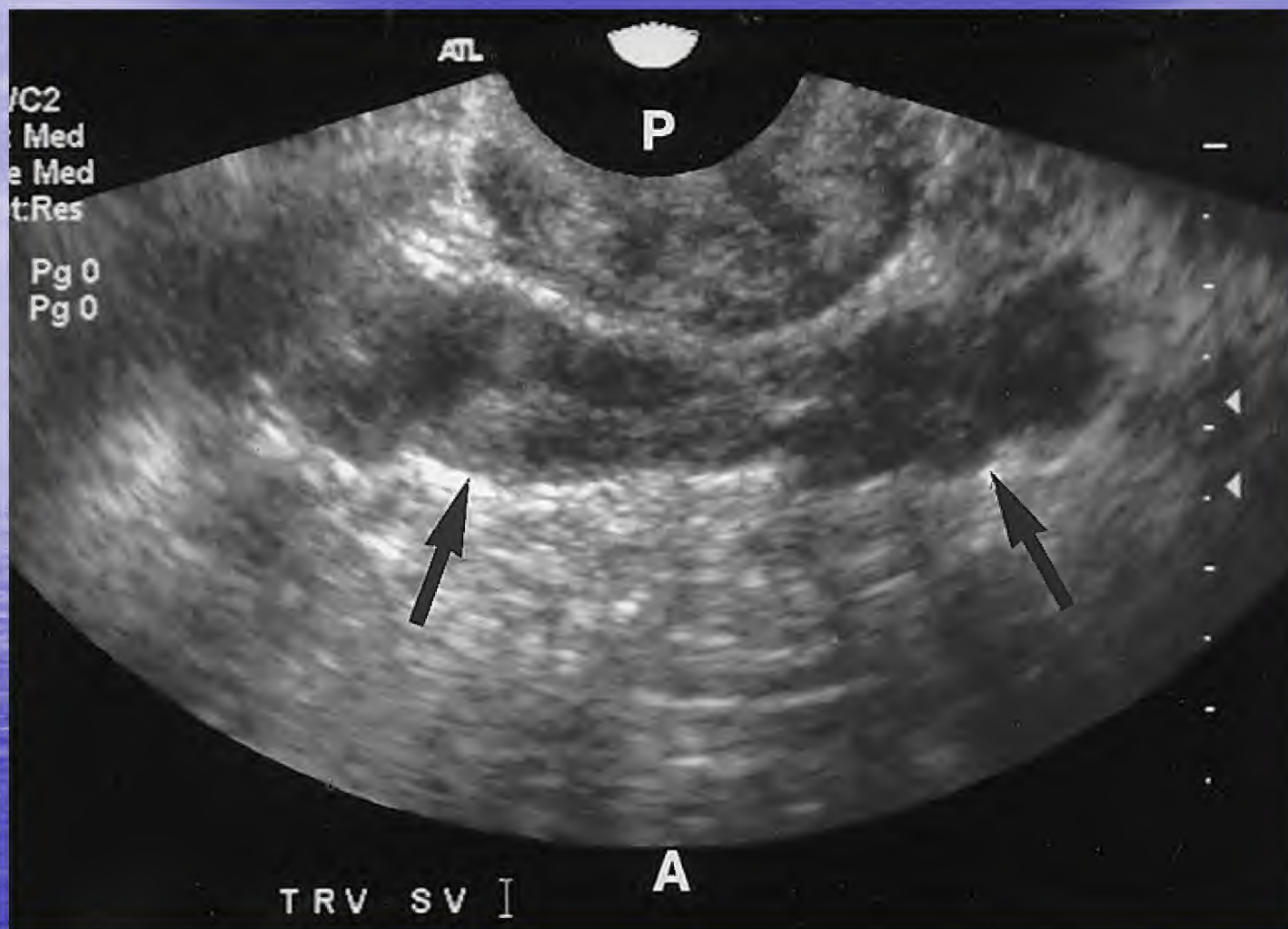

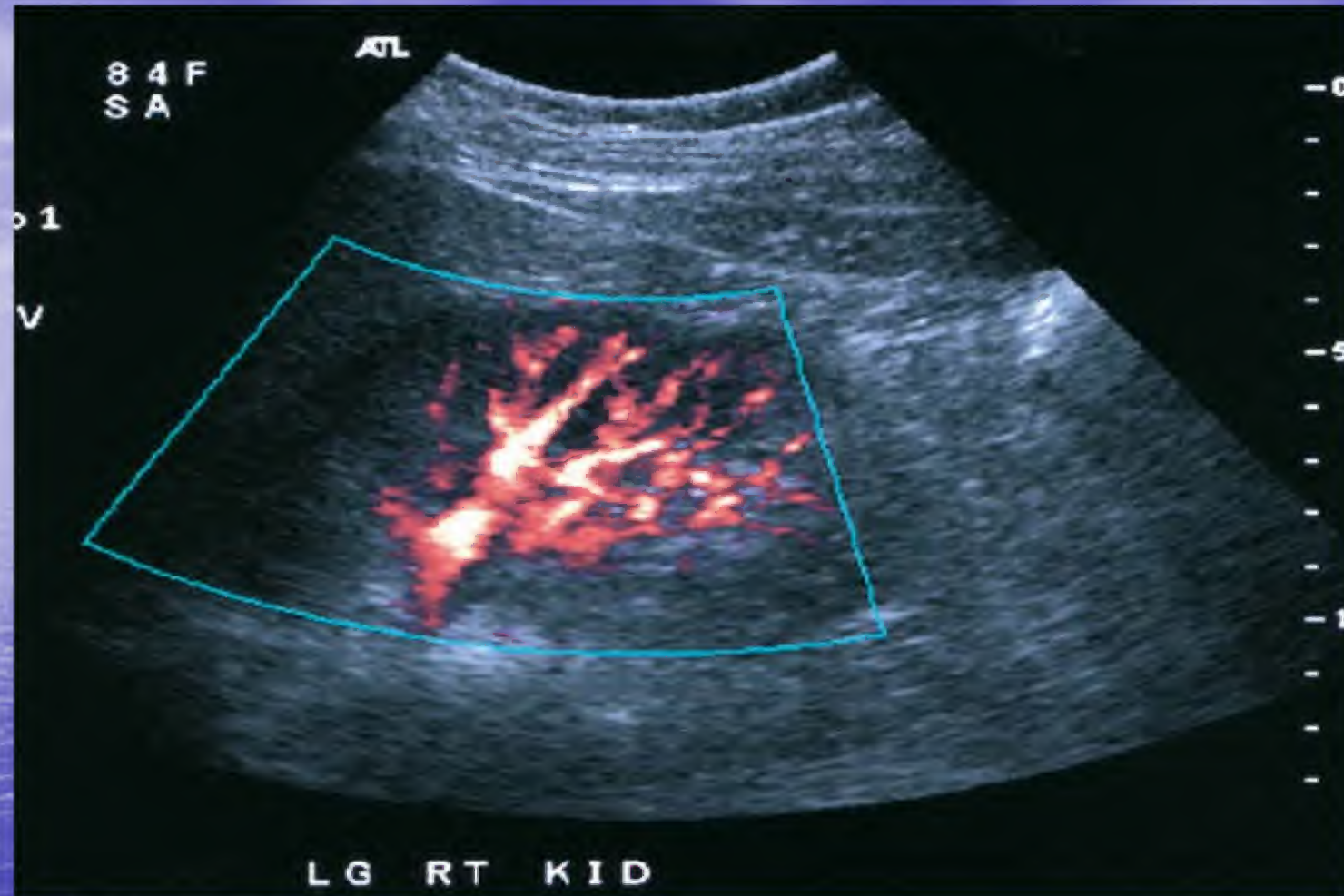

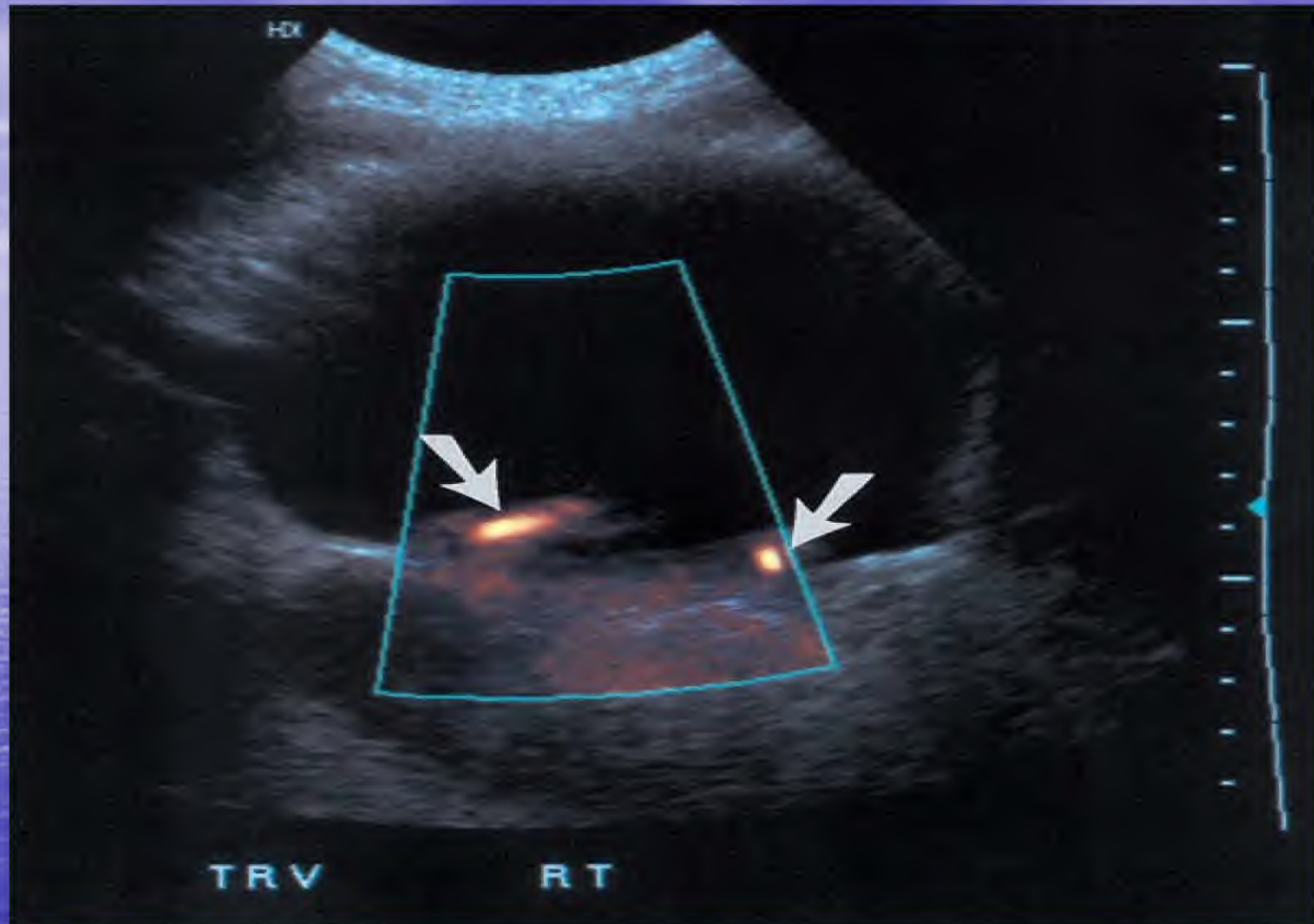

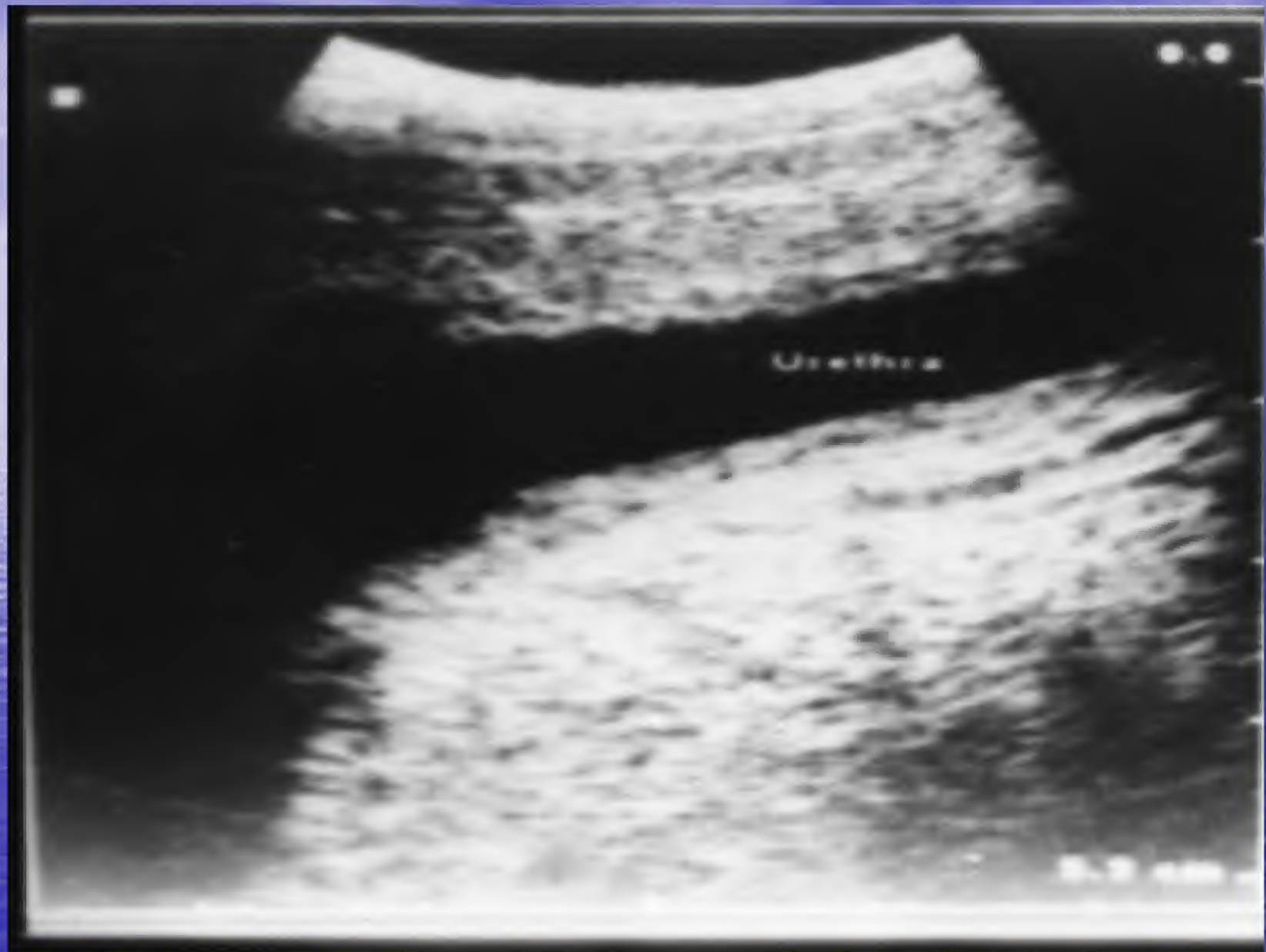

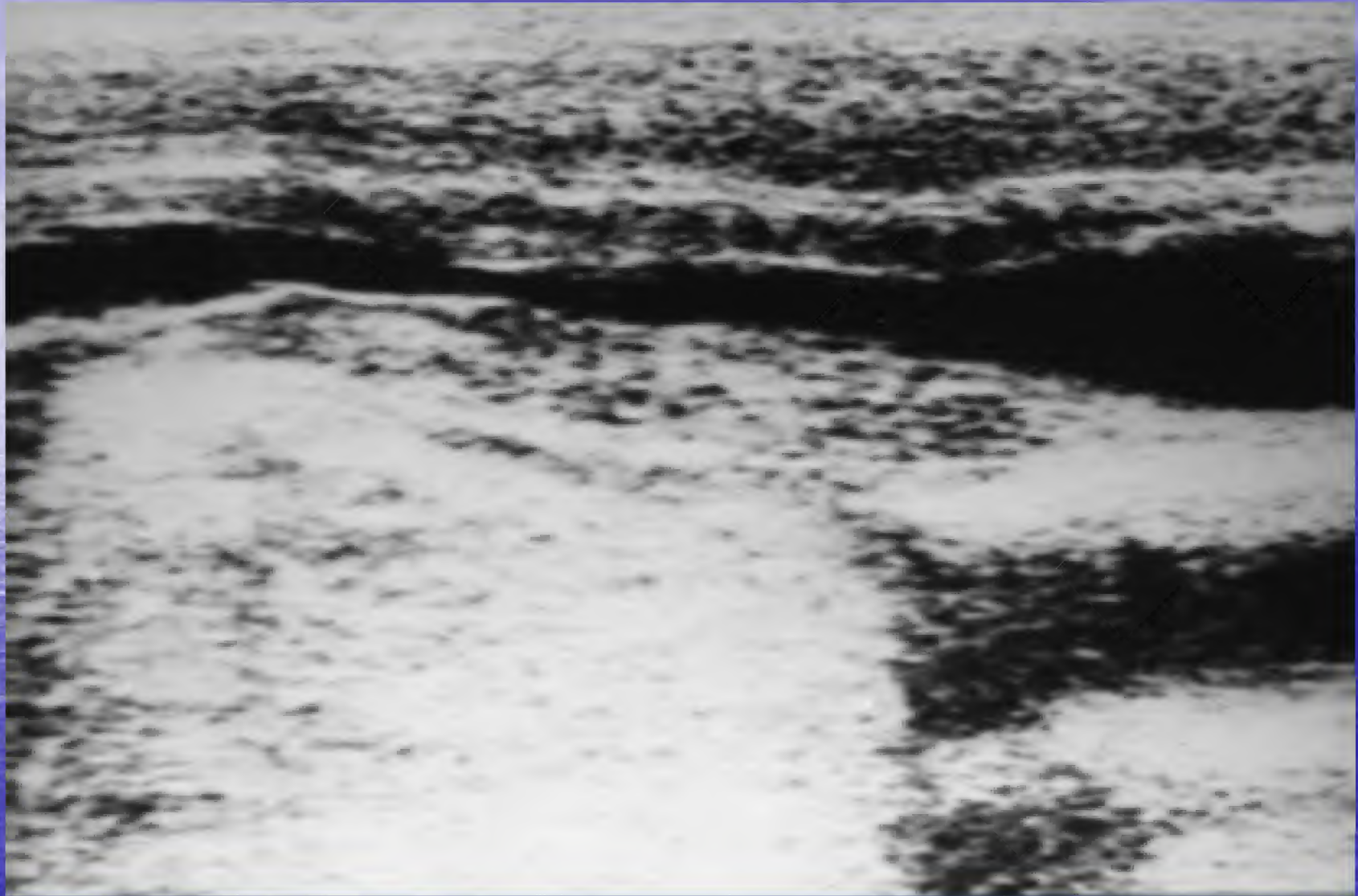

0670  
AHMED HEFNY(RE-  
NAL)44Y,  
GATES RENAL  
2 Feb 2003  
at 10:29



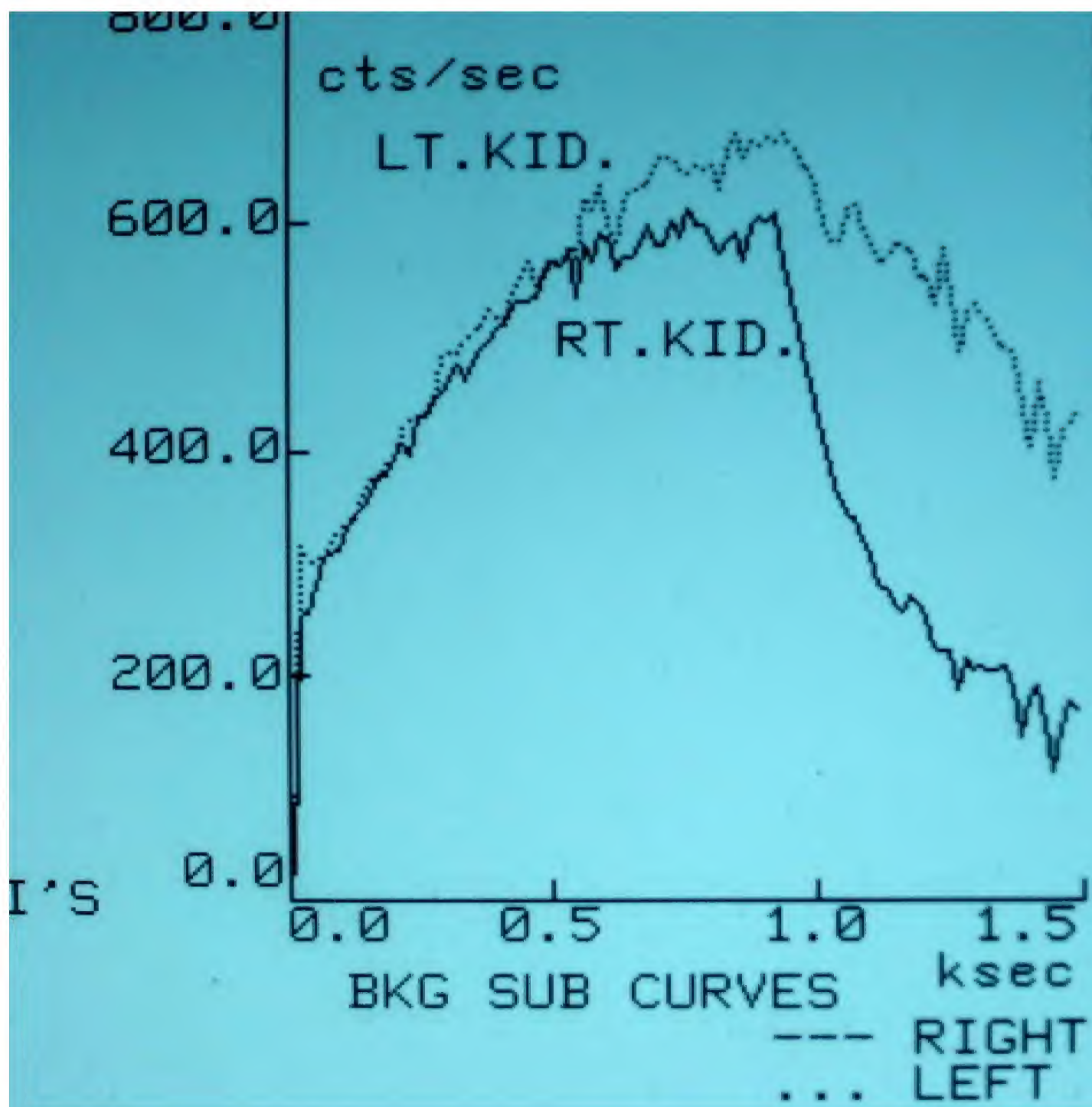

18 18:35



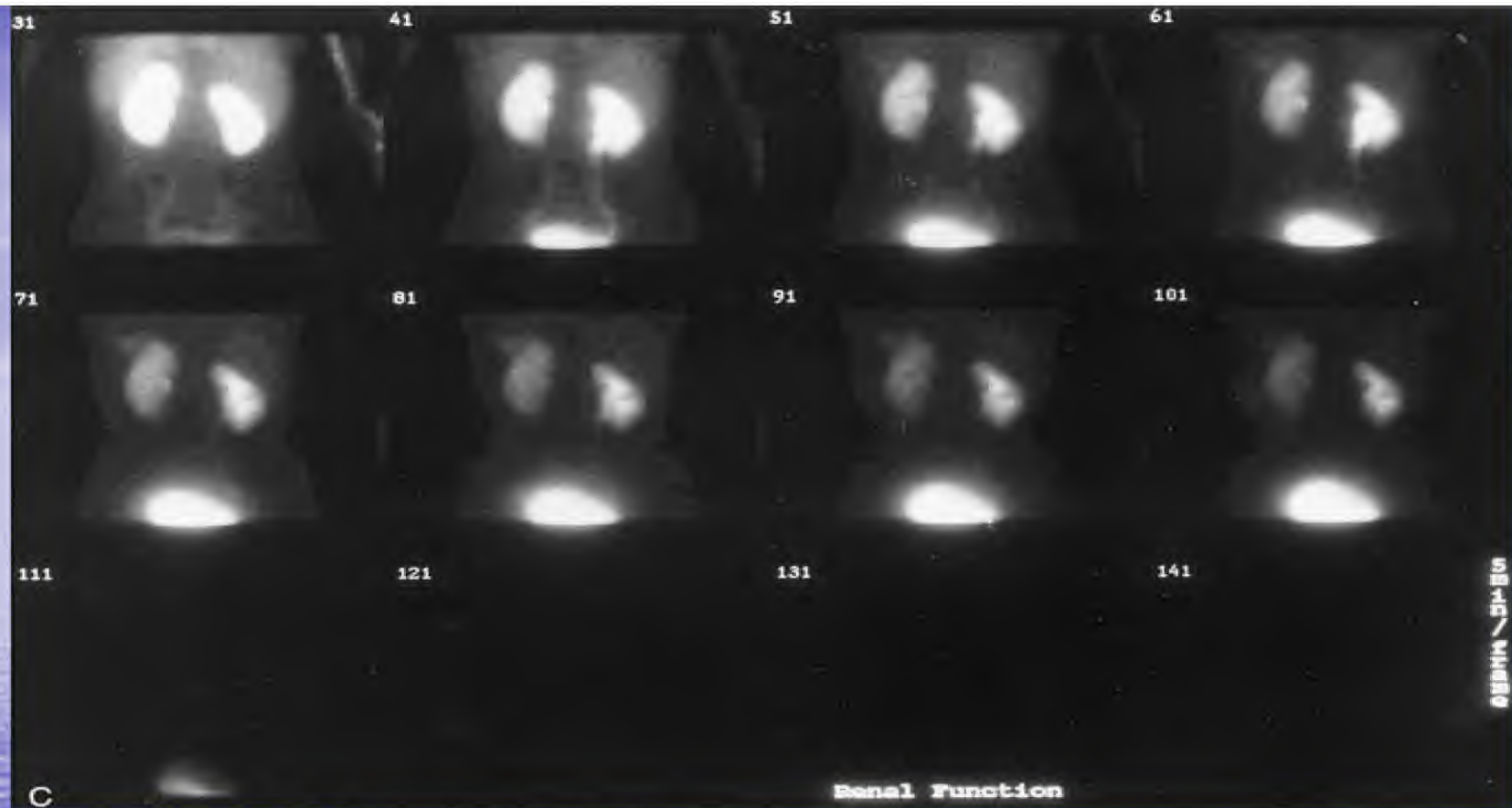

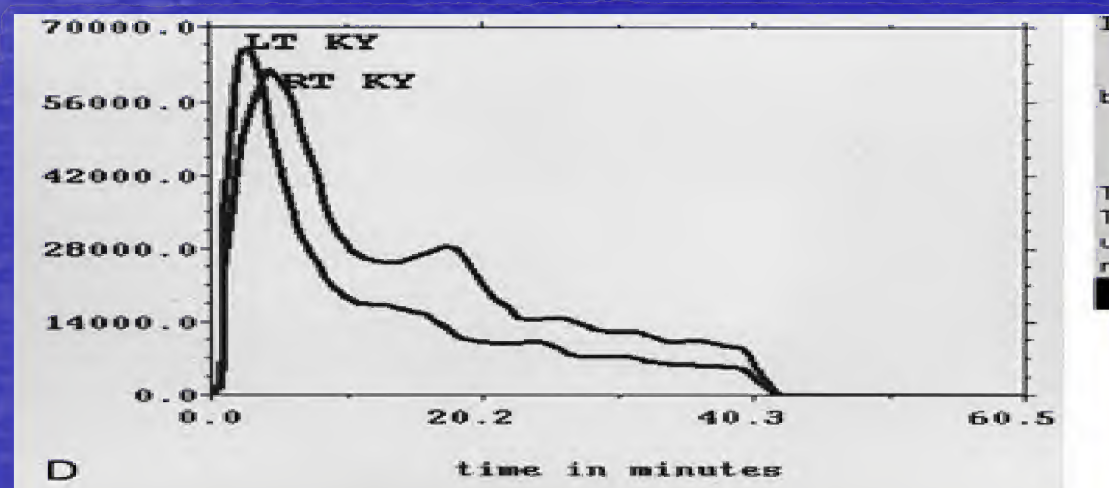

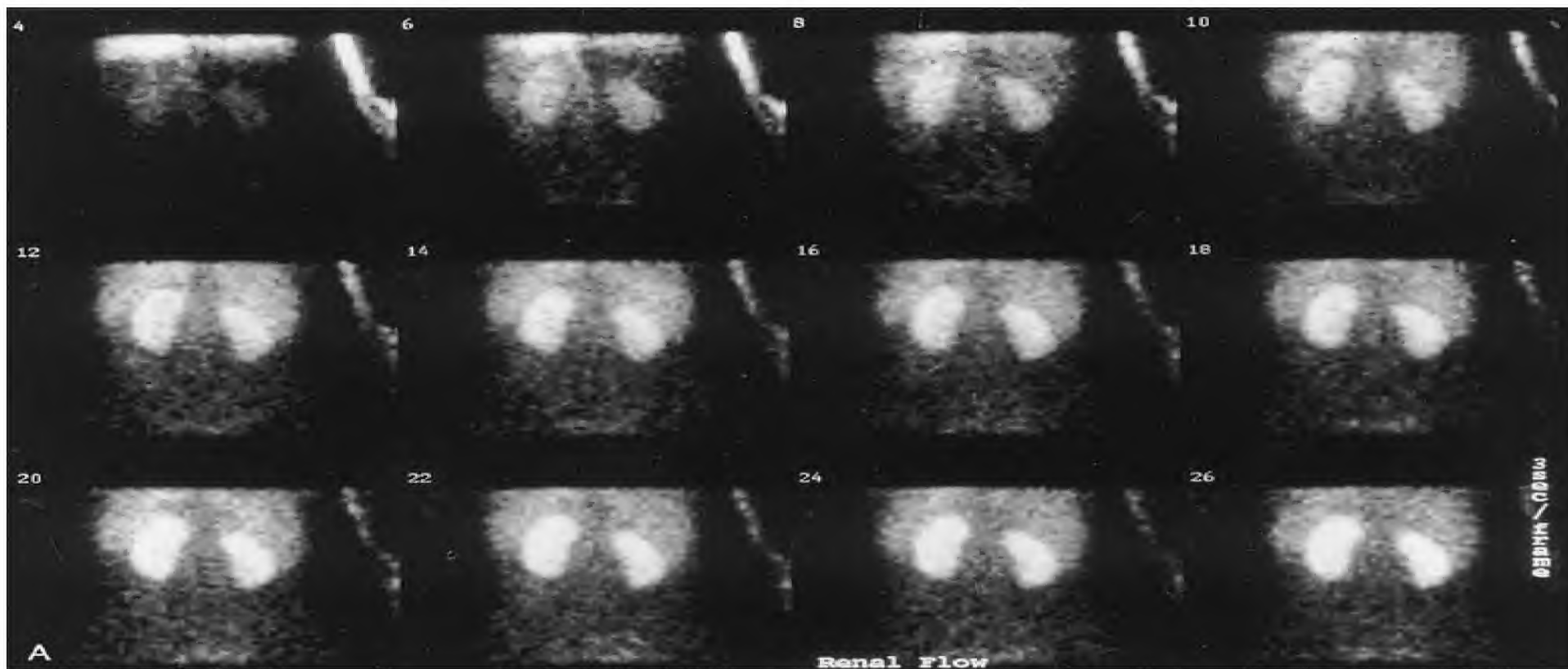

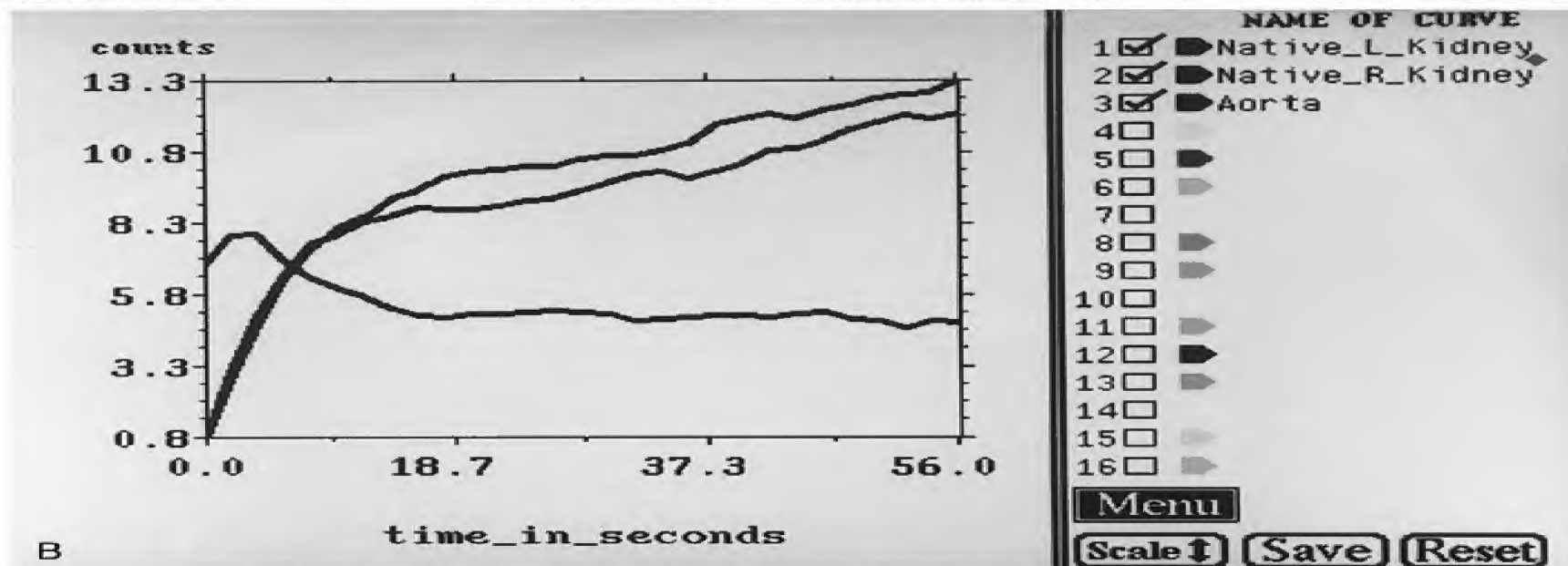

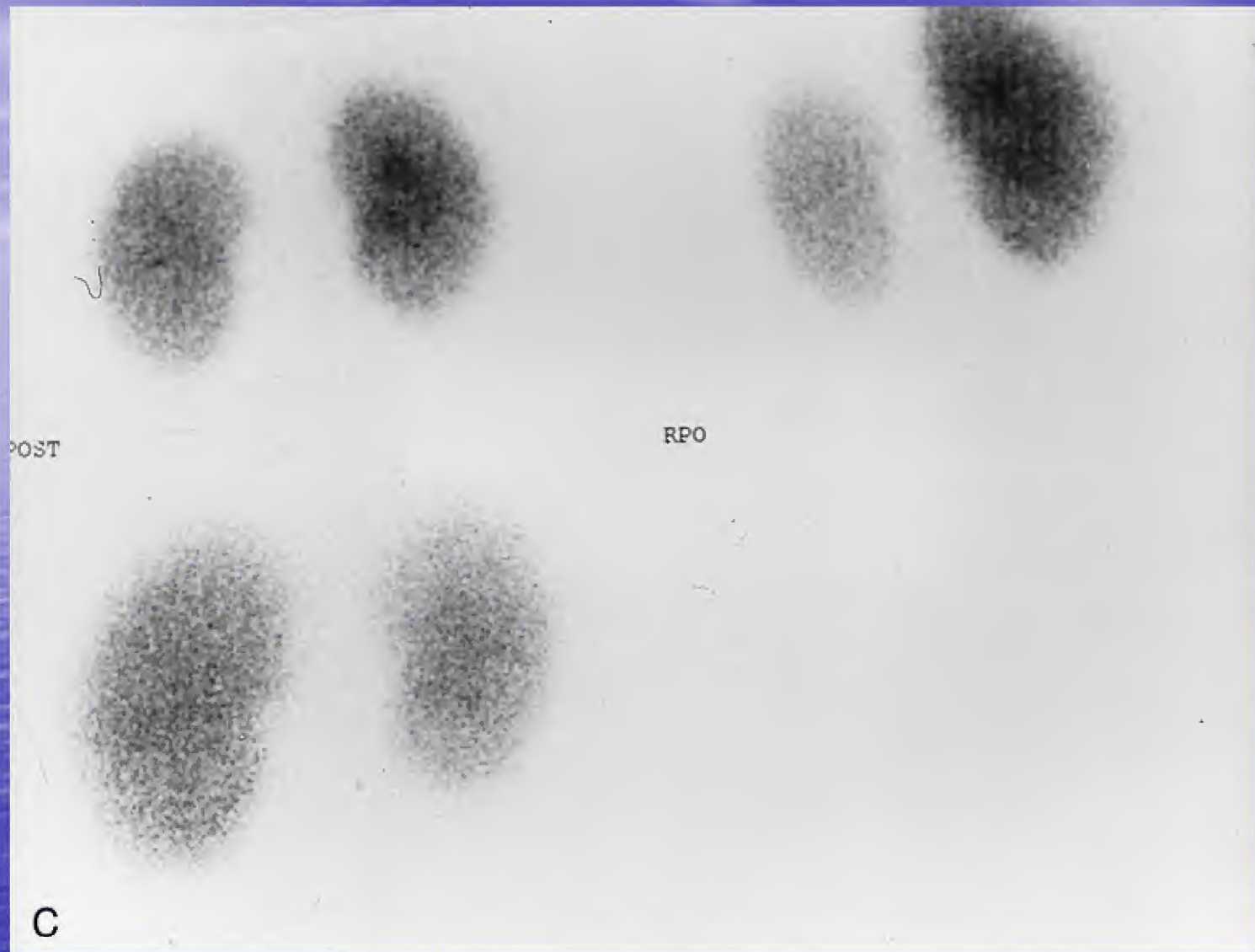

A. SHAMS R  
20032  
SAYID MOH  
RENAL)25Y  
GATES REN  
15 Sep 20  
at 10:28



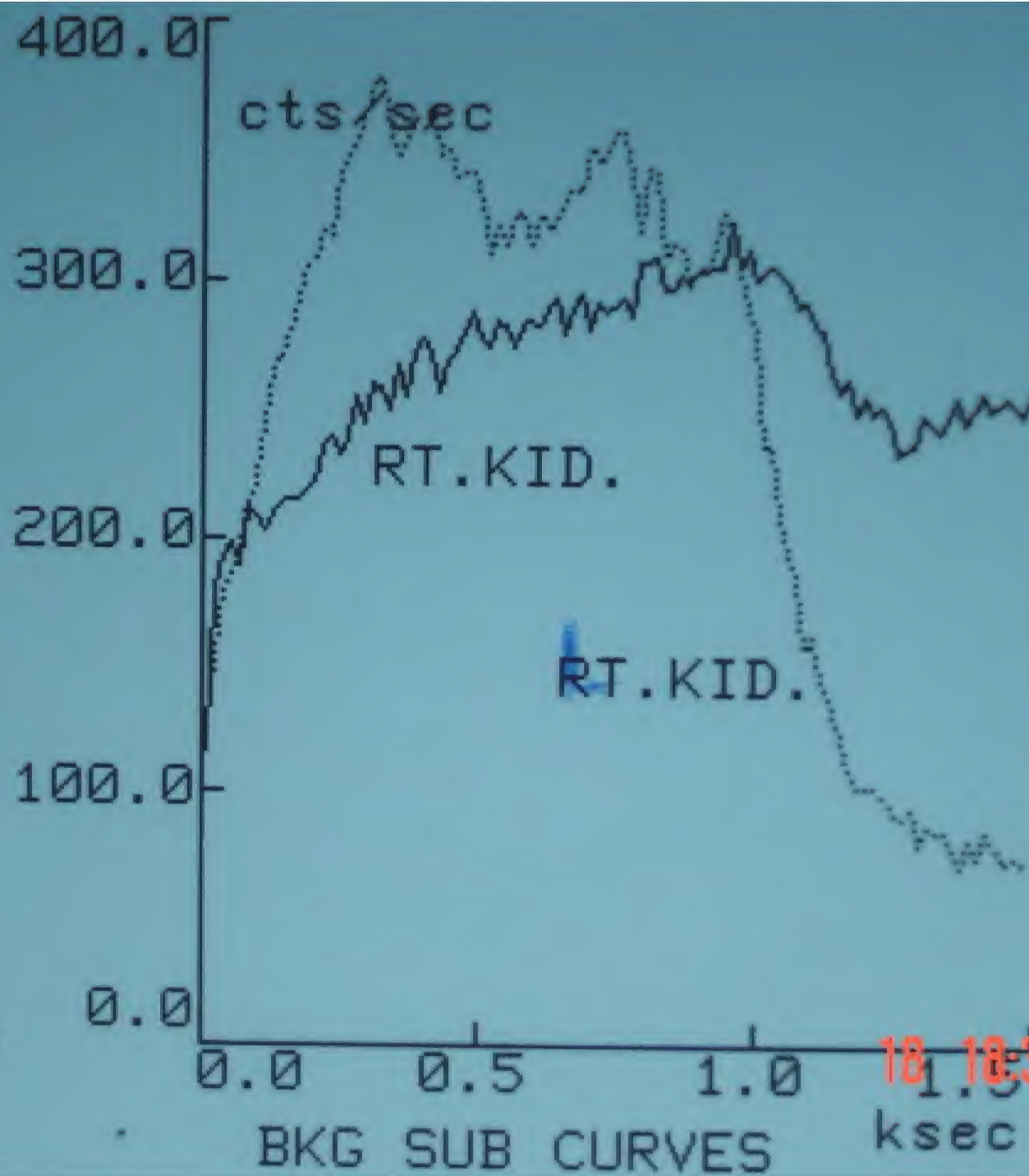

ITH ROI'S

18 18:35

BKG SUB CURVES



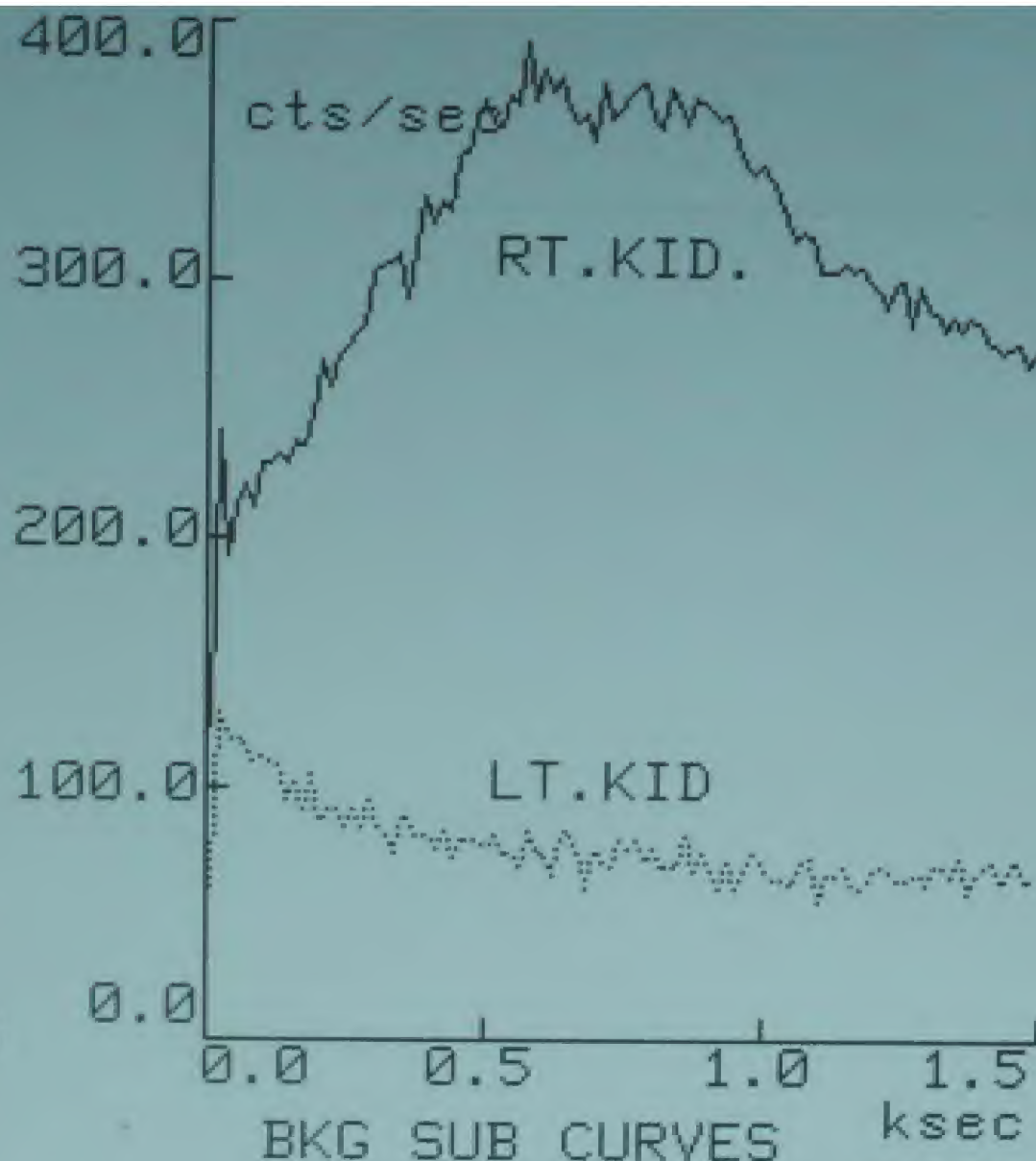

A.SHAMS RADIO.DPT  
24450  
HAMEDA A/ELKER-  
EM(RENAL)80  
GATES RENAL  
17 Nov 2002  
at 10:54

18 18:34

G) = 78.000  
(MCI) = 5.0000

AGE(YRS) = 80.000  
HYDRATED

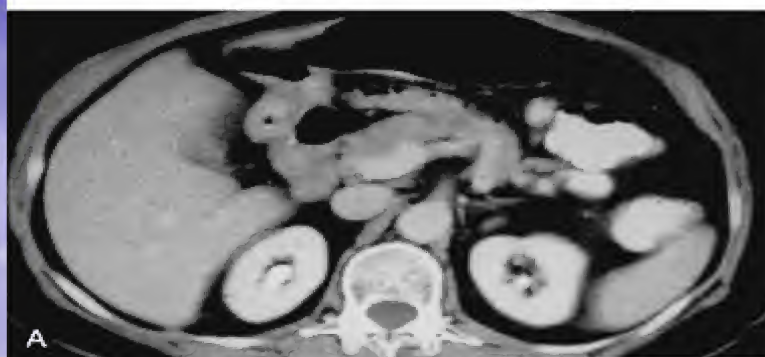

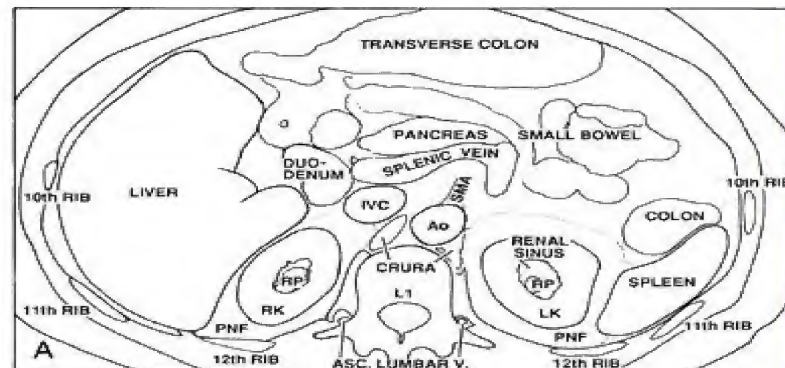

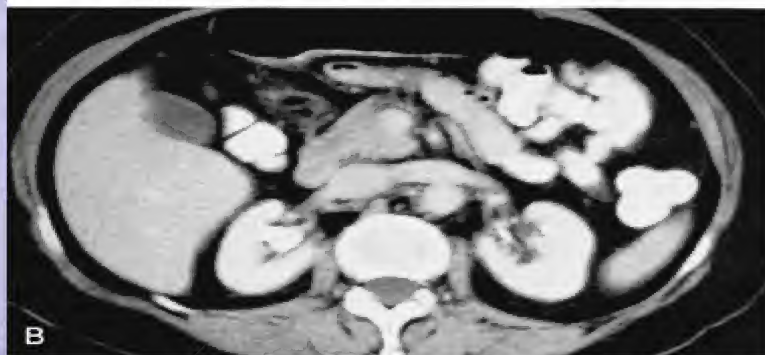

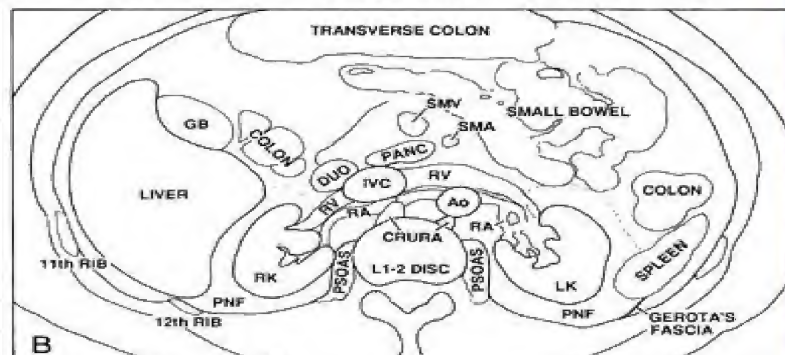

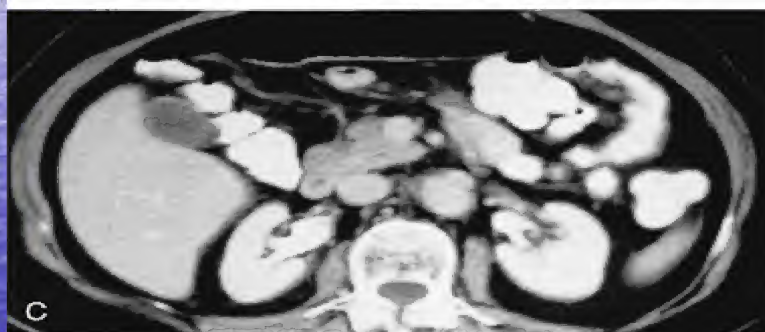

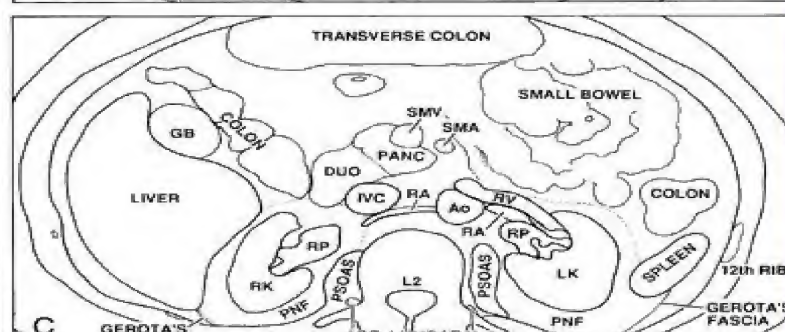

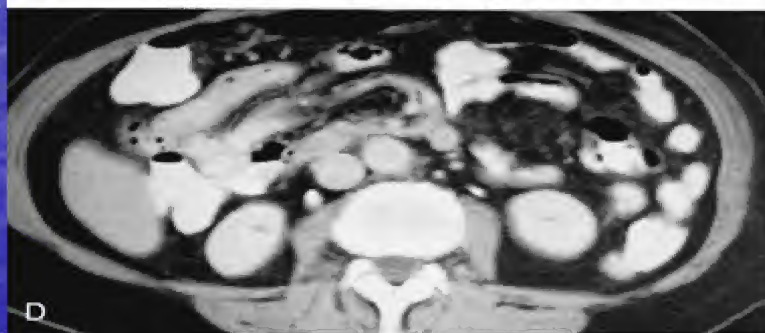

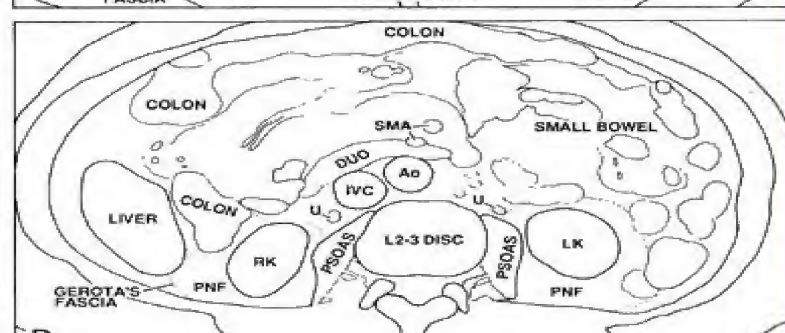

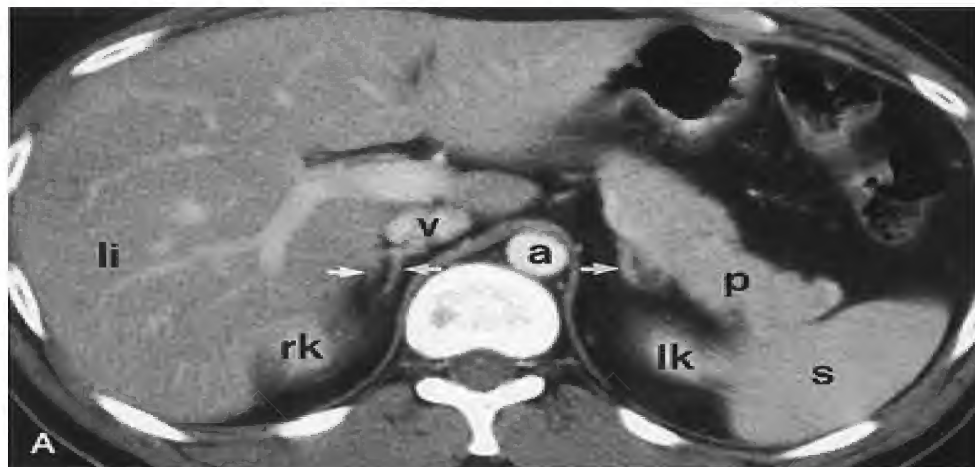

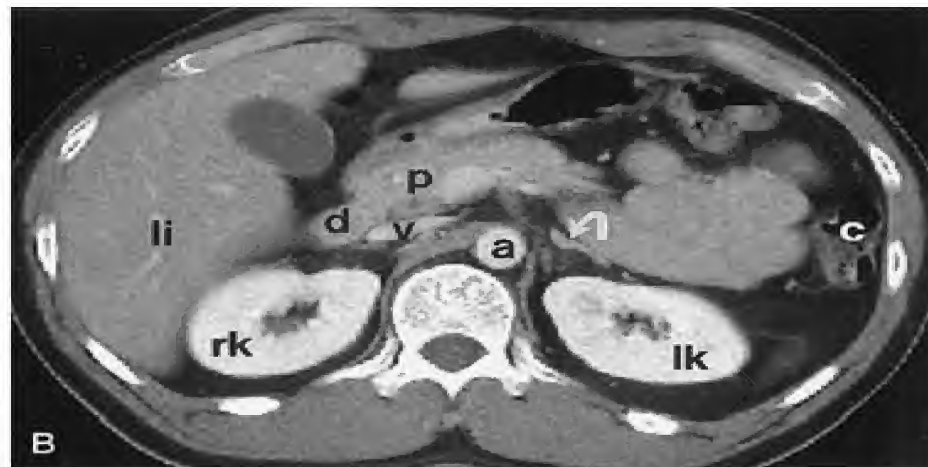

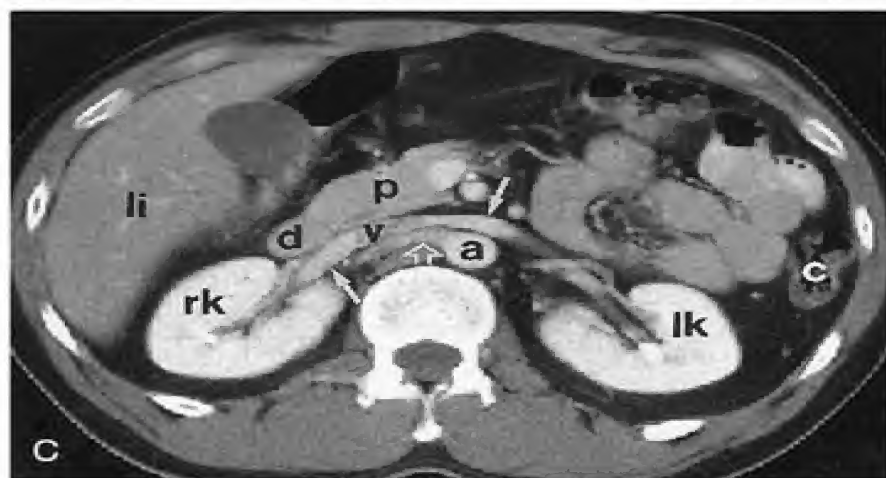

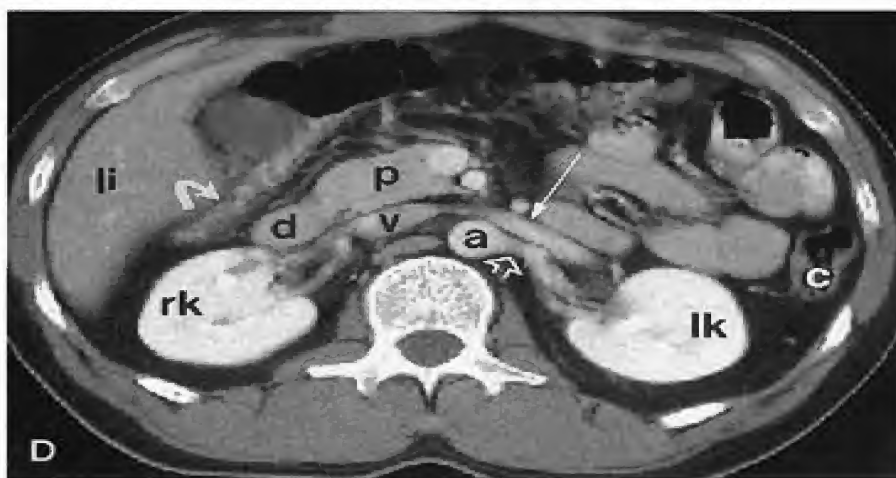

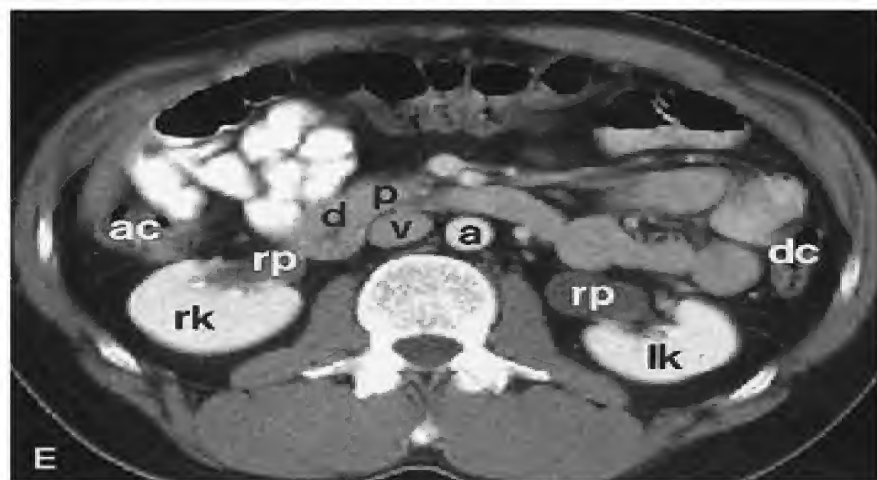

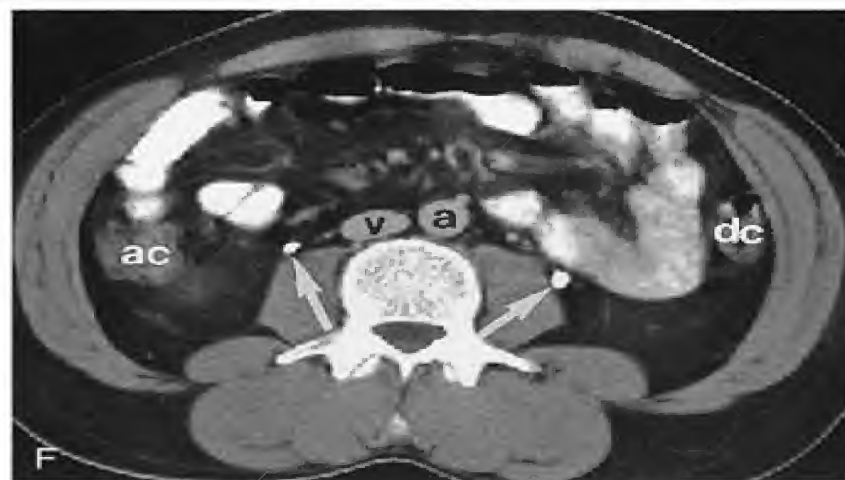

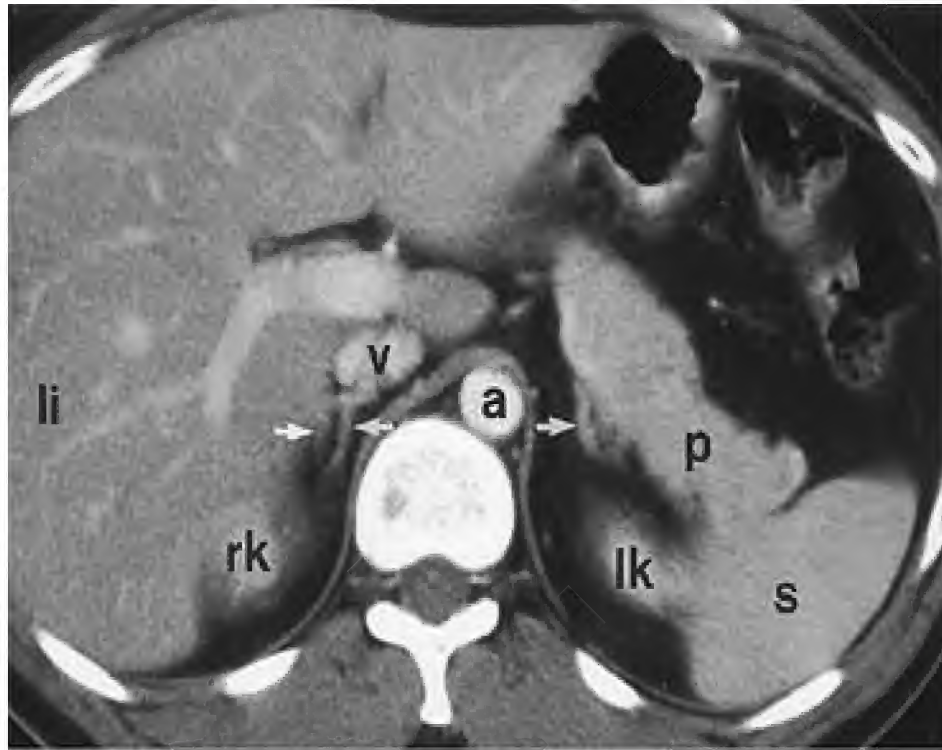

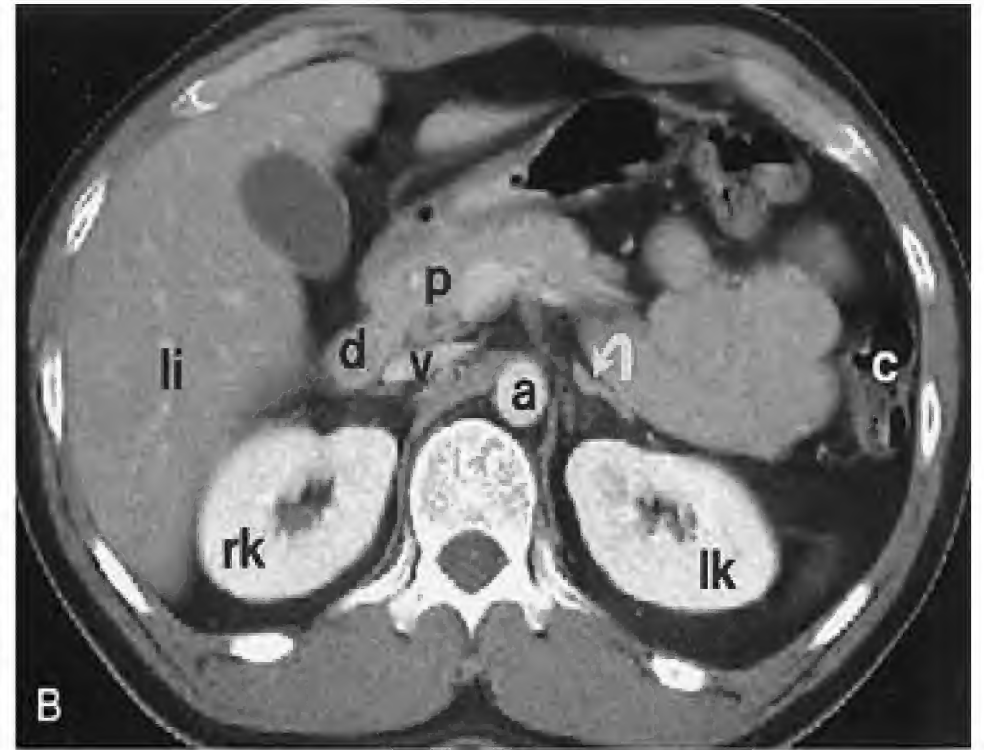

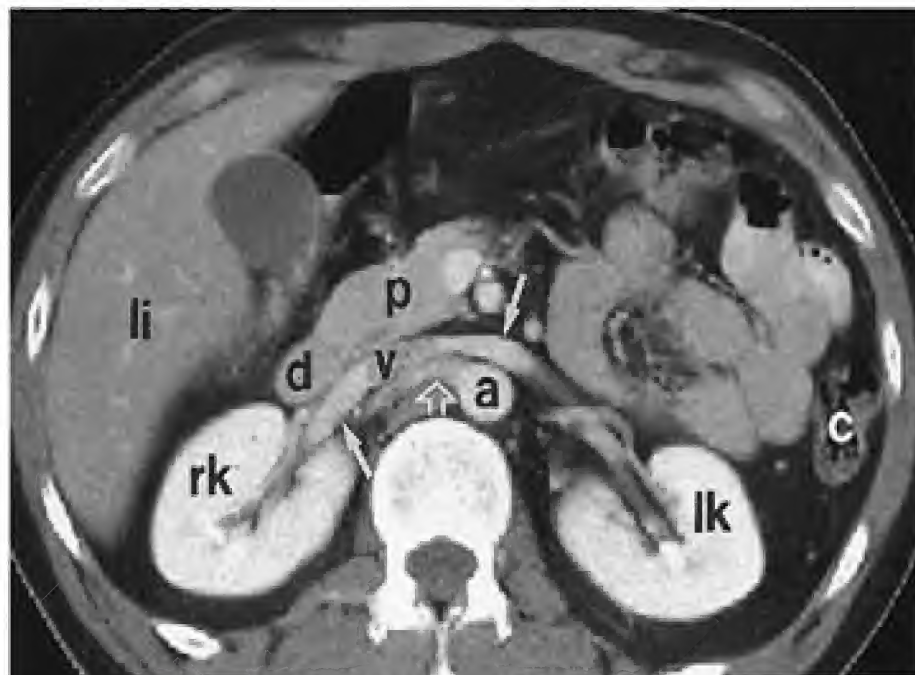

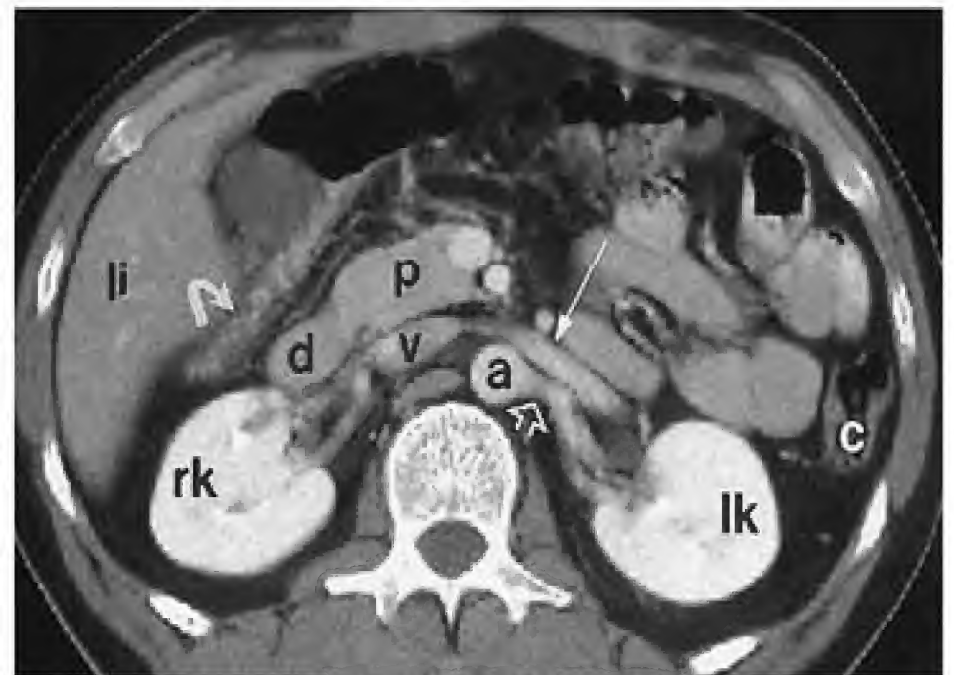

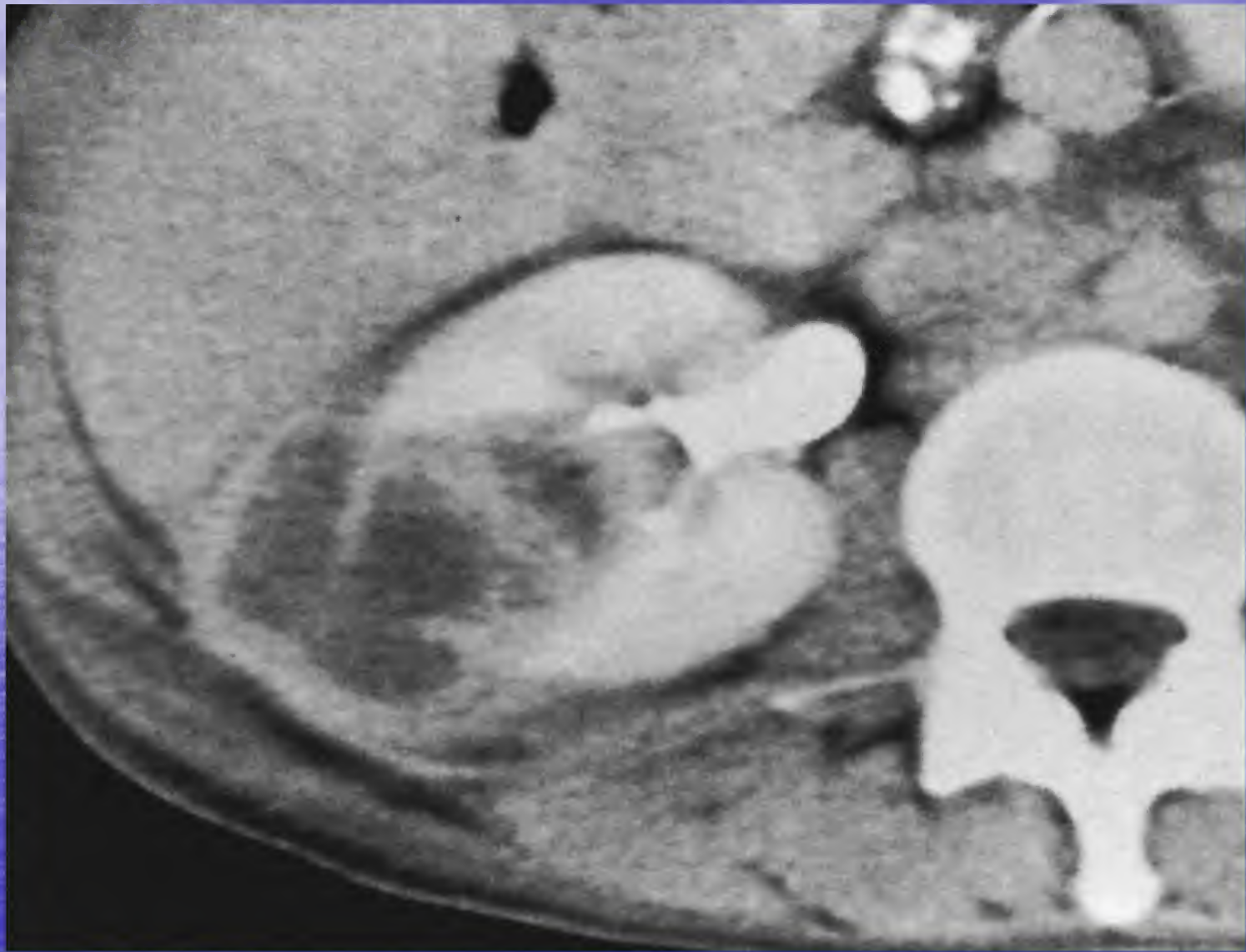

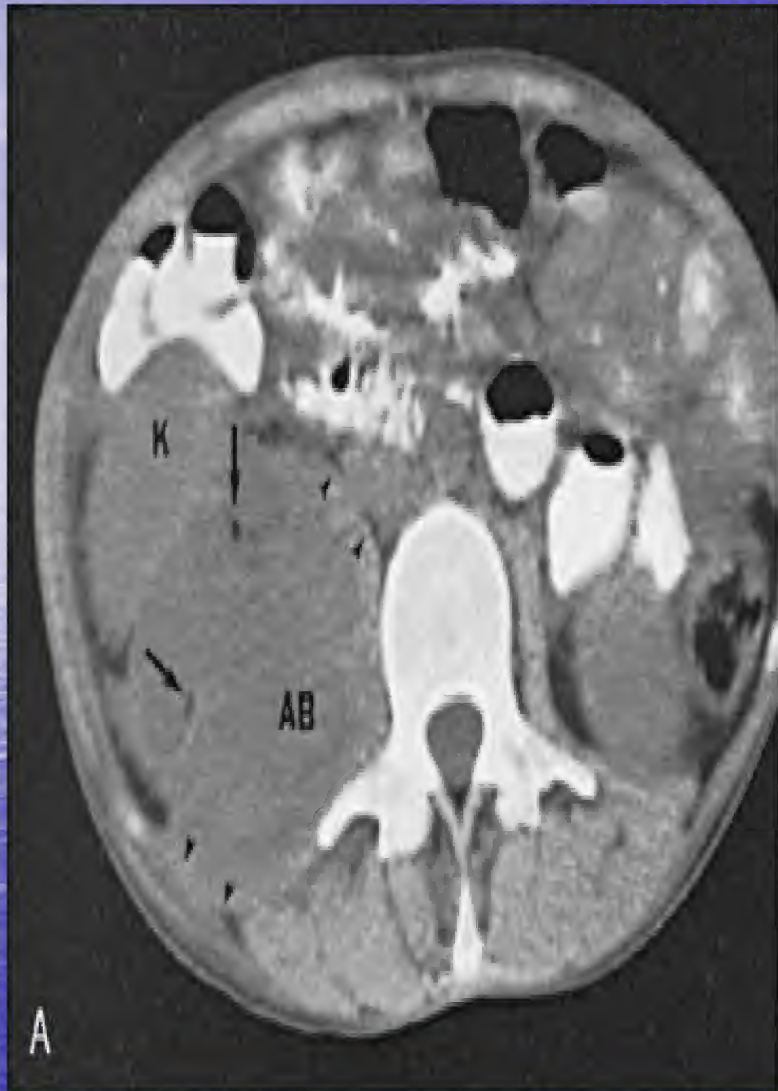

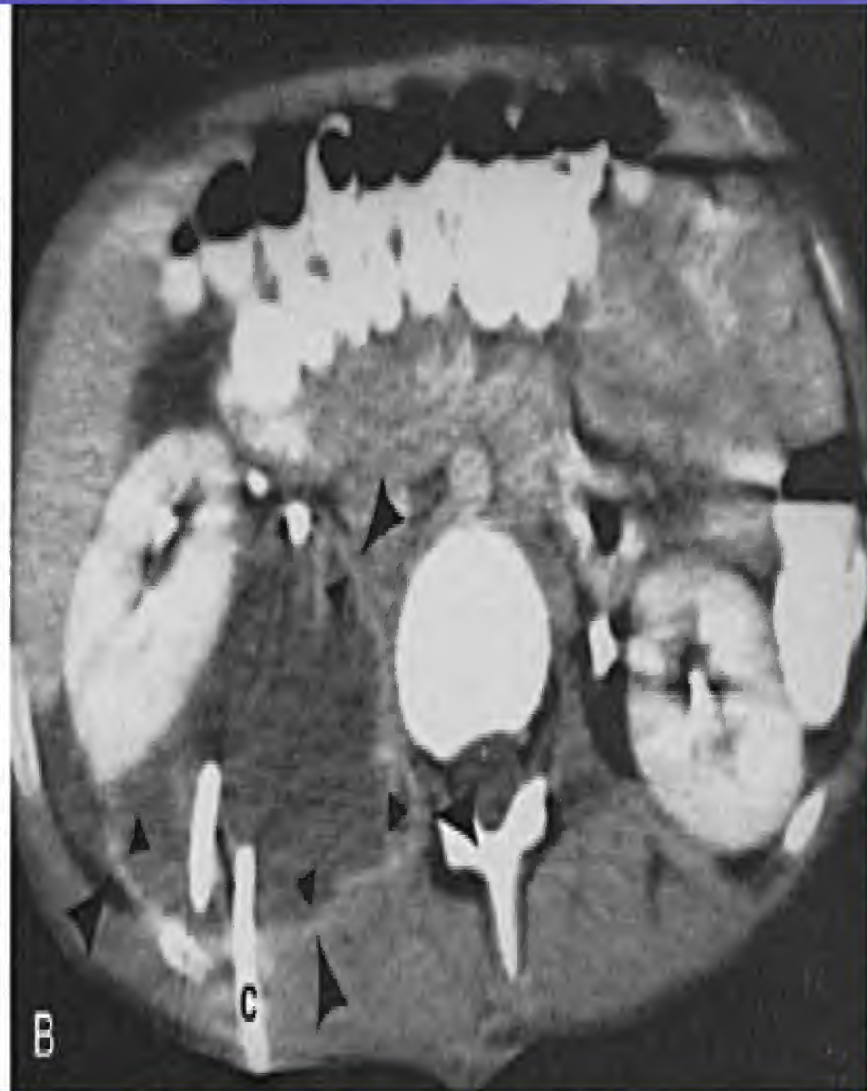

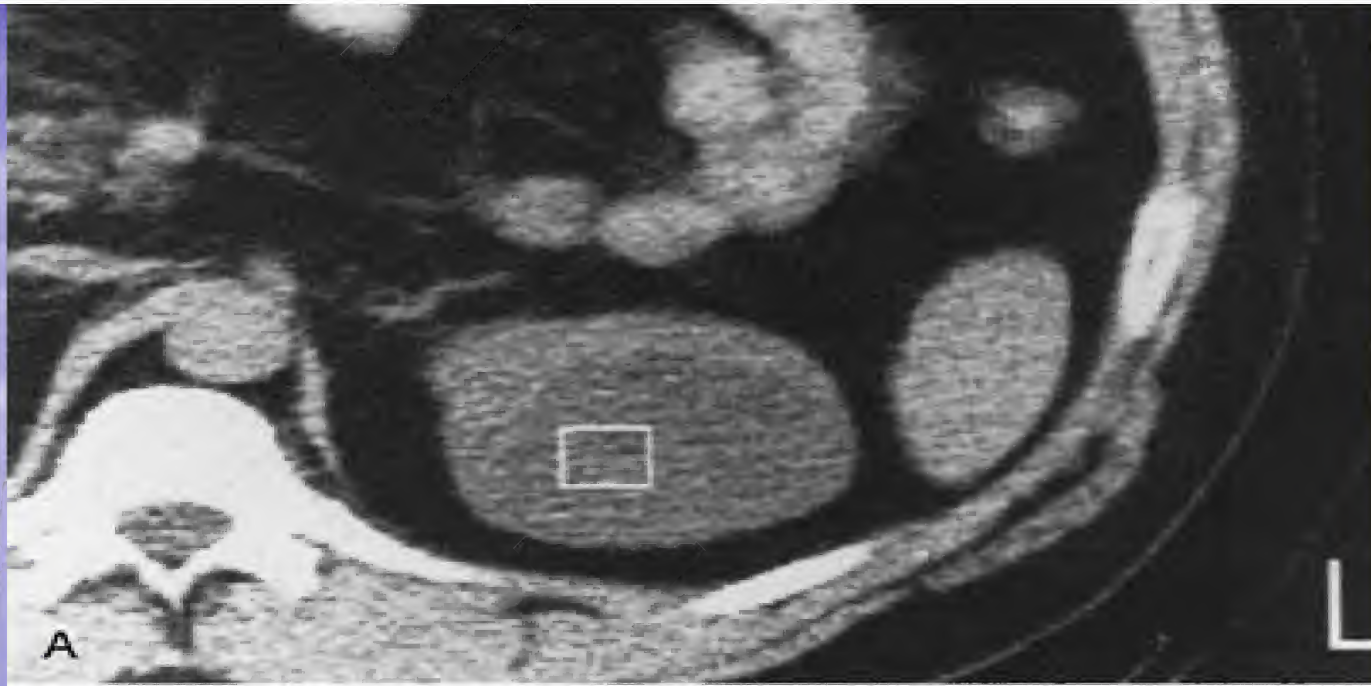

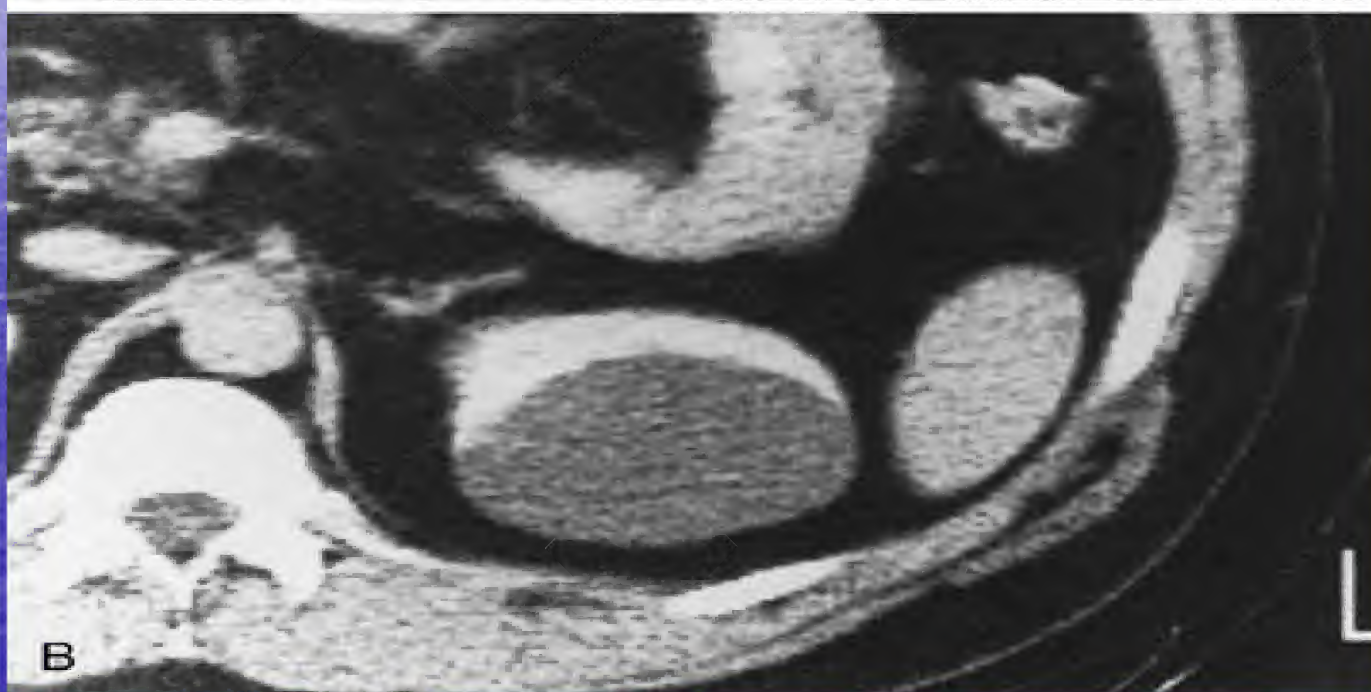

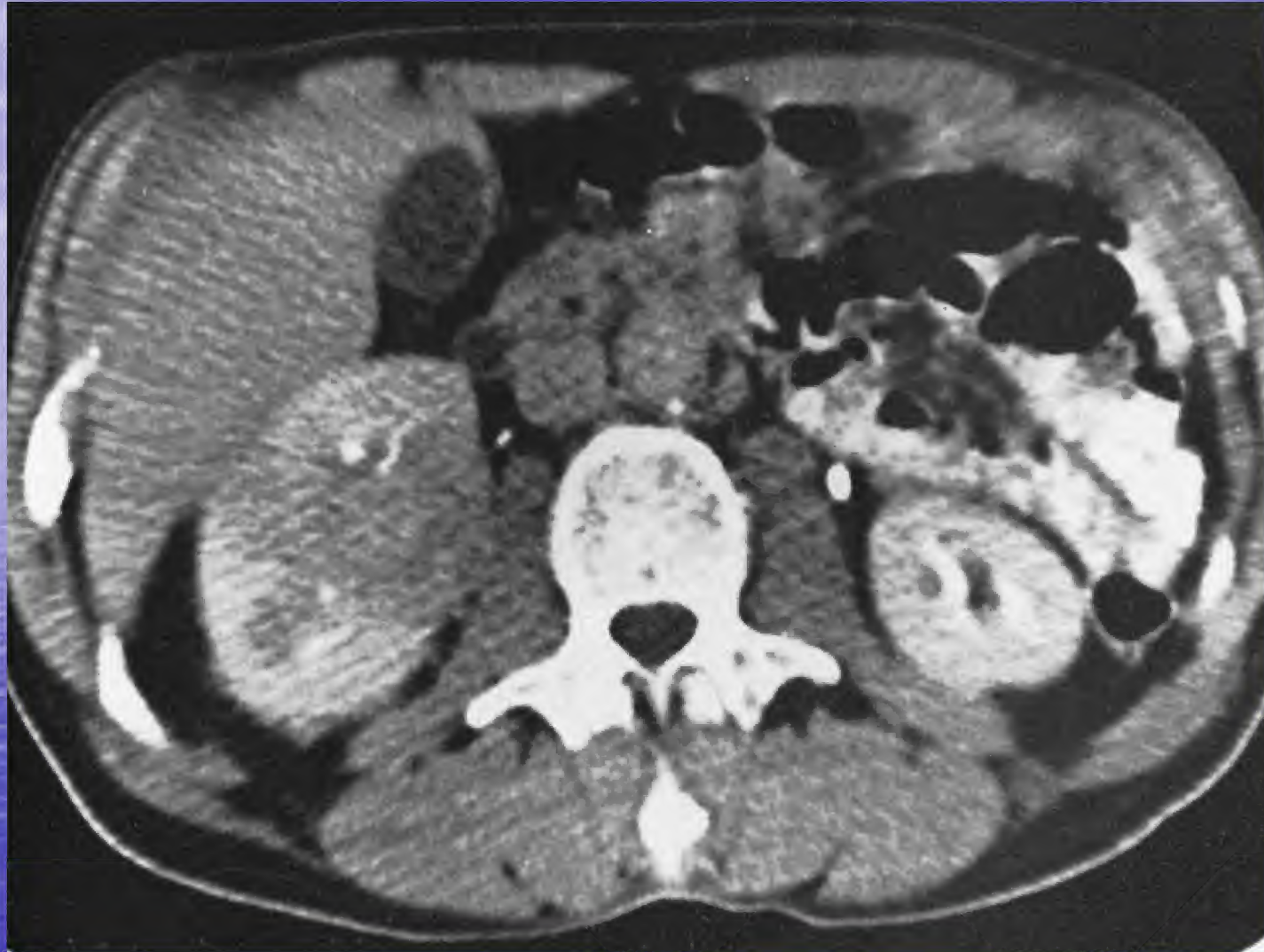

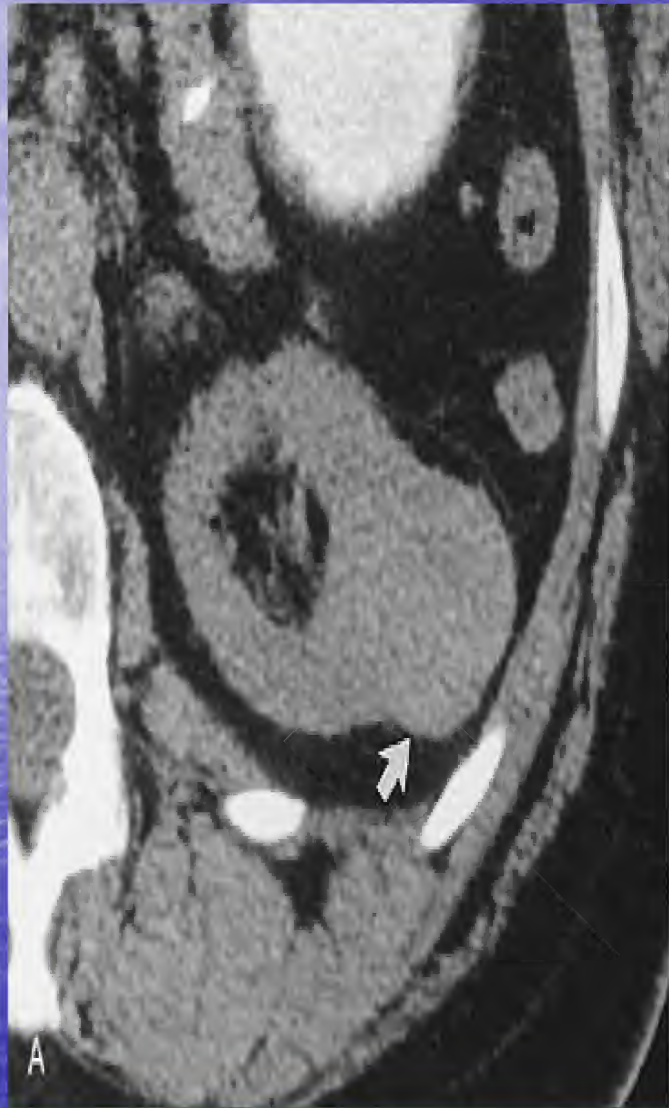

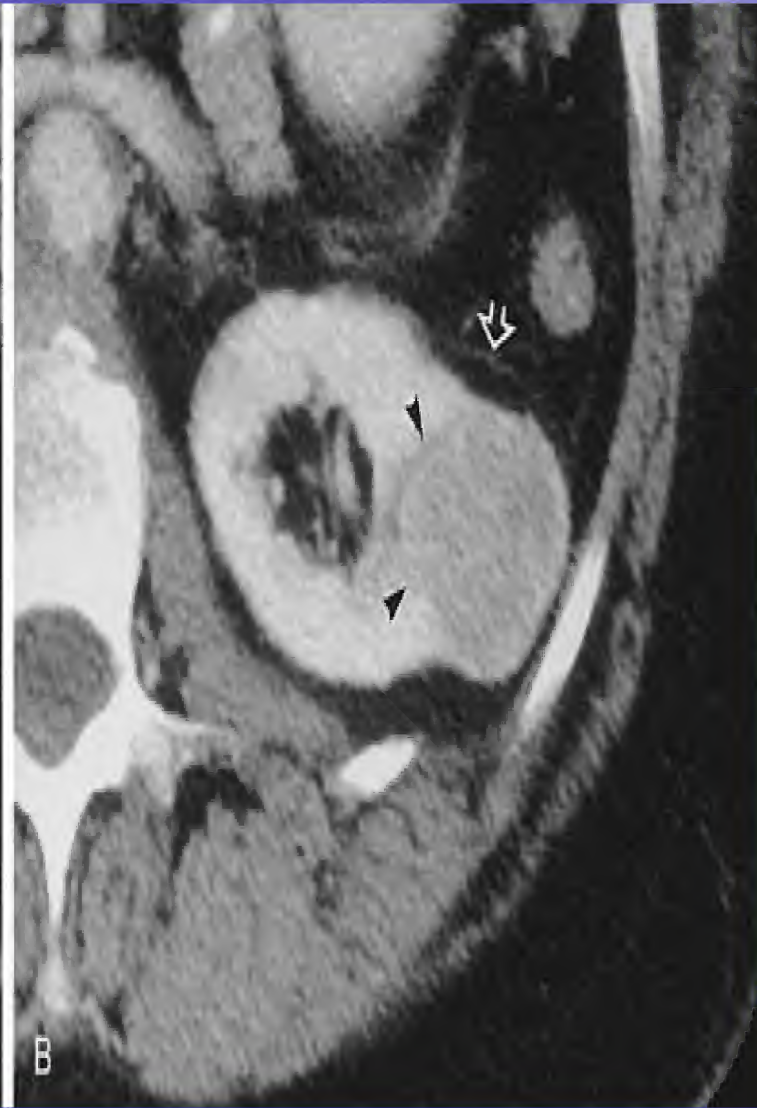

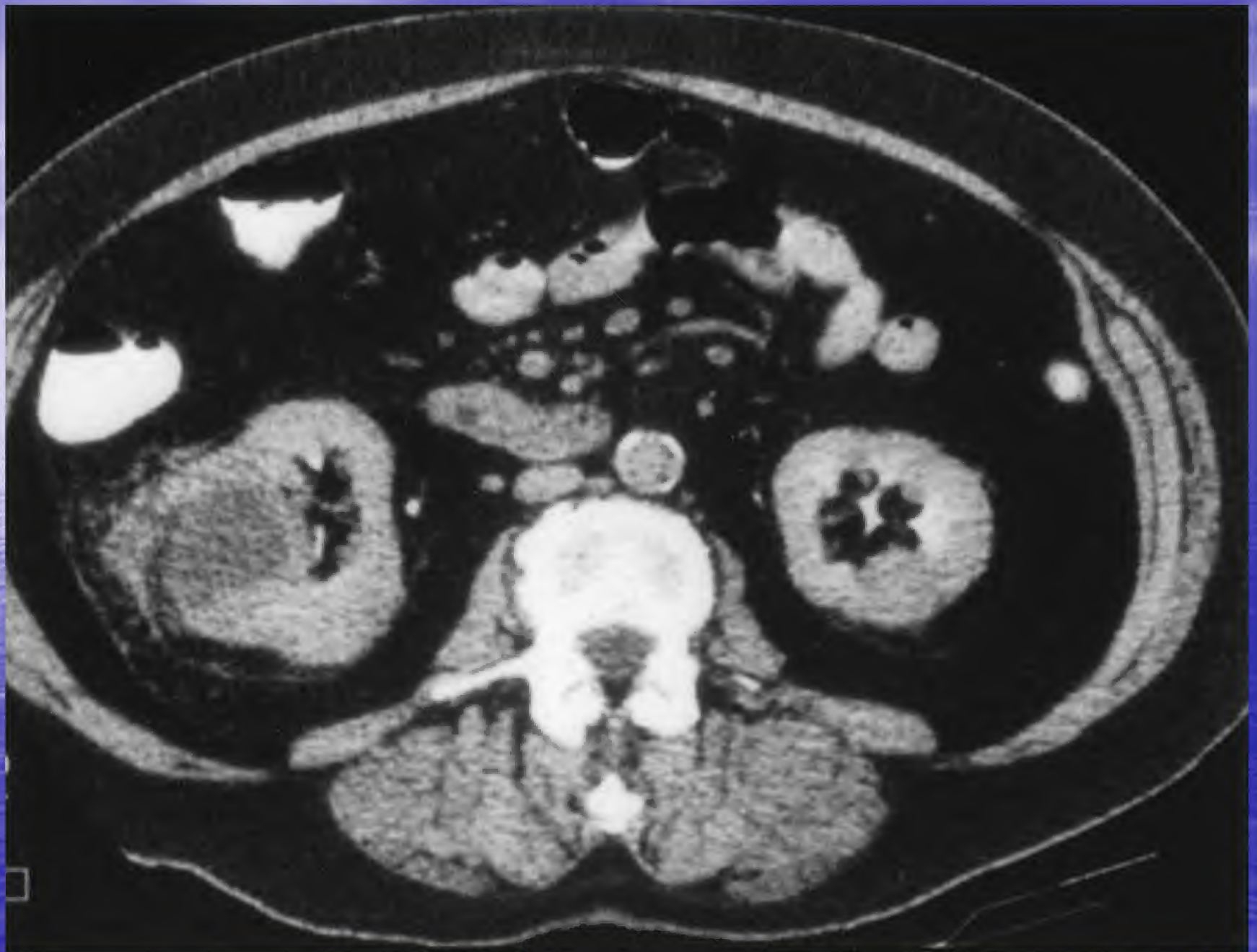

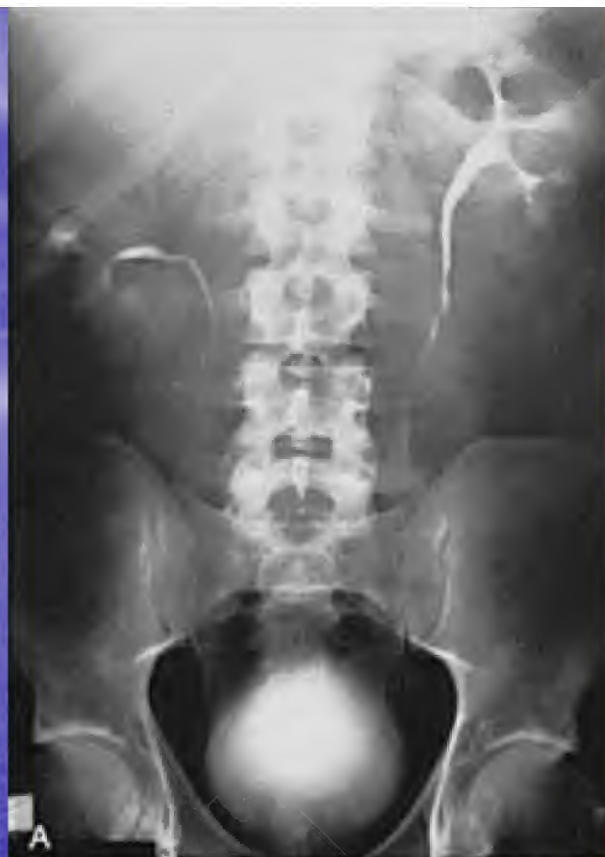

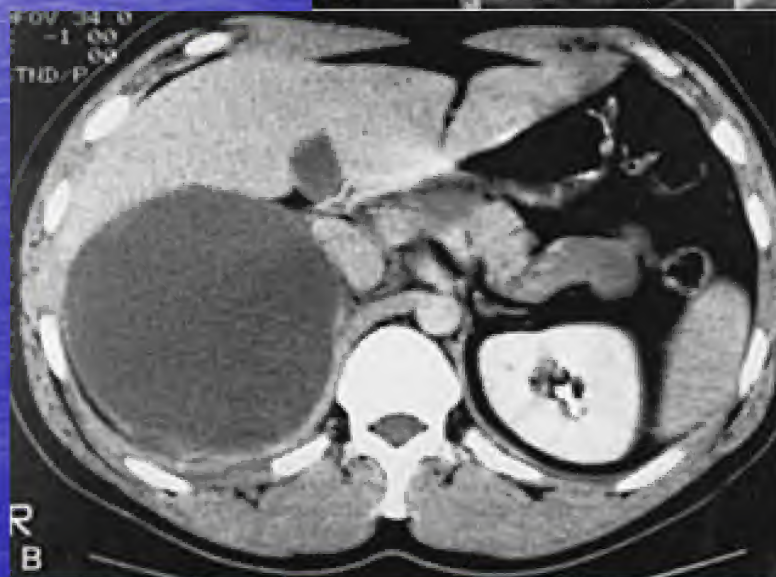

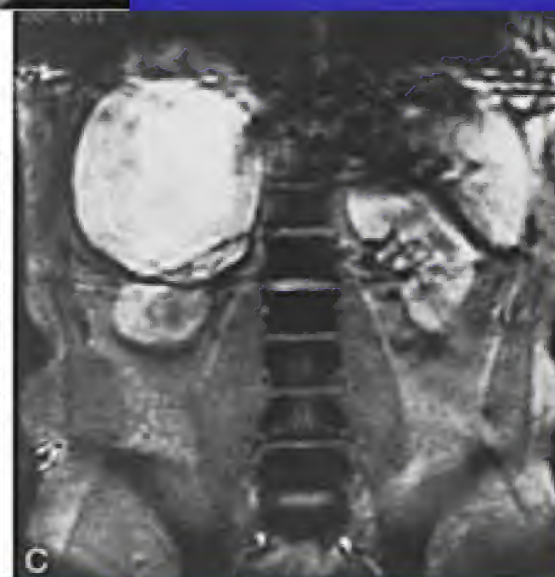

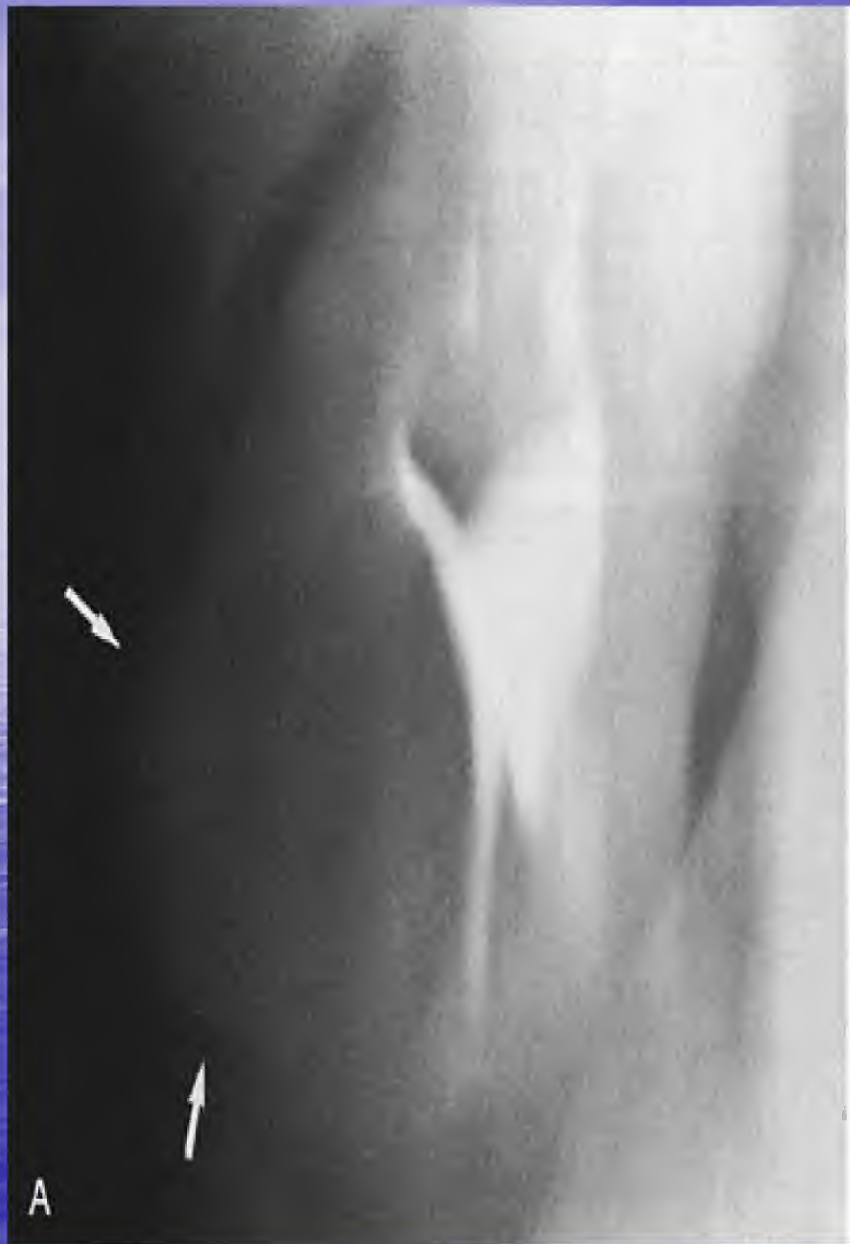

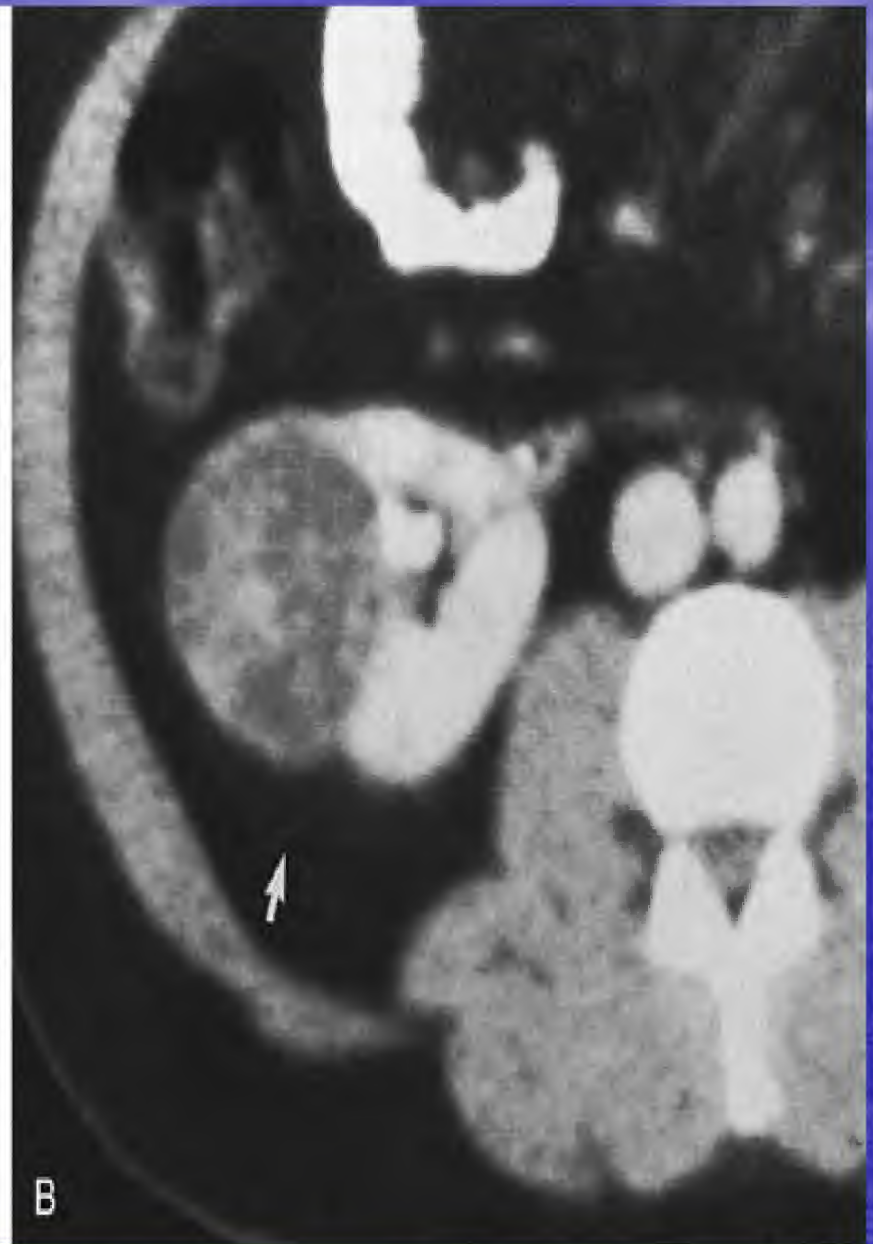

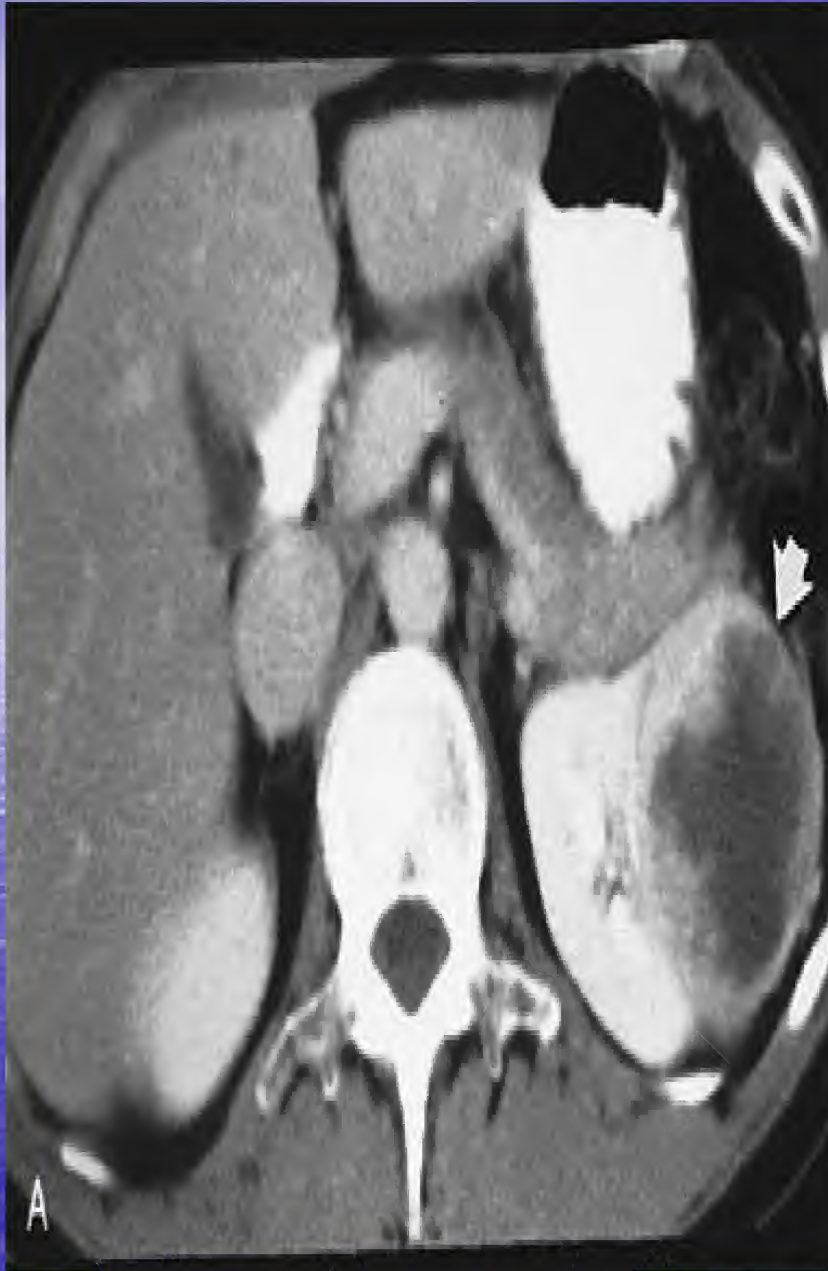

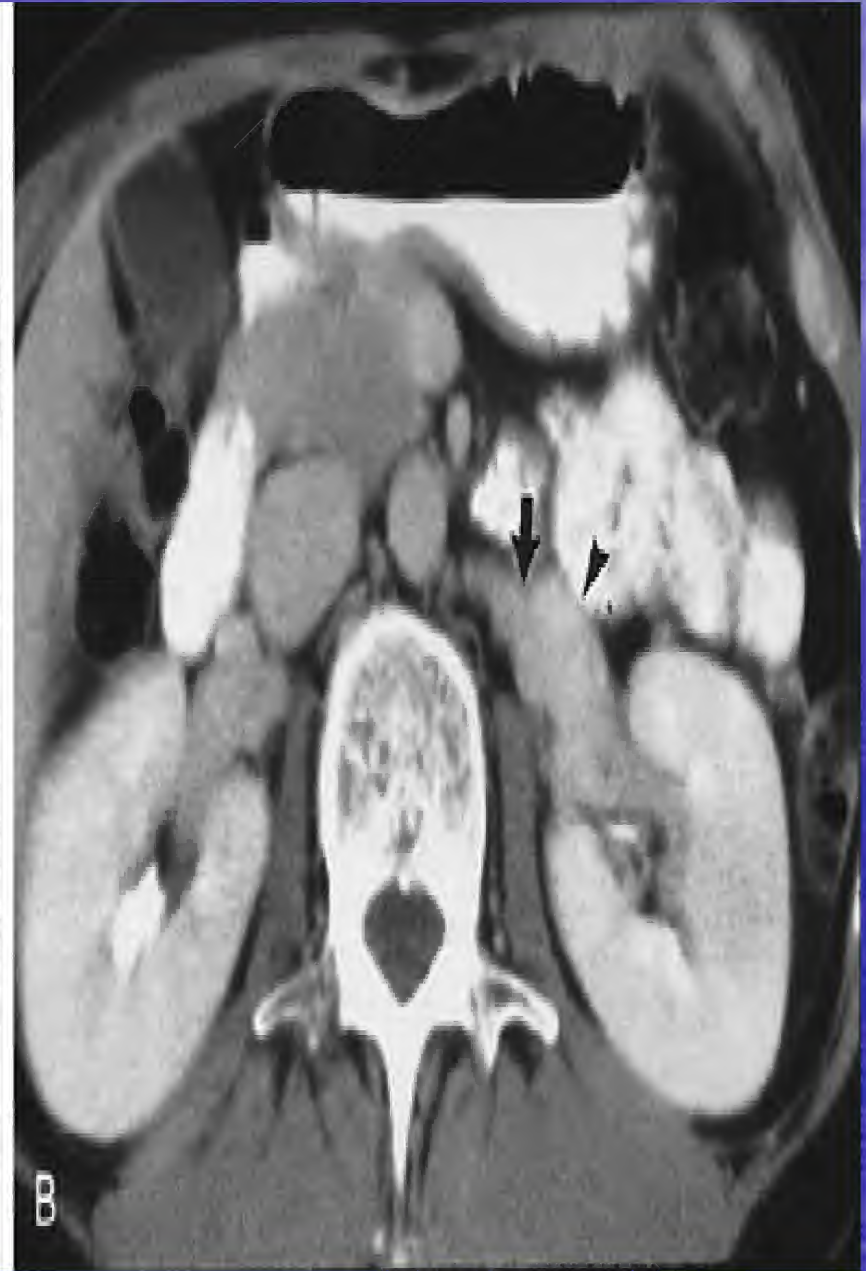

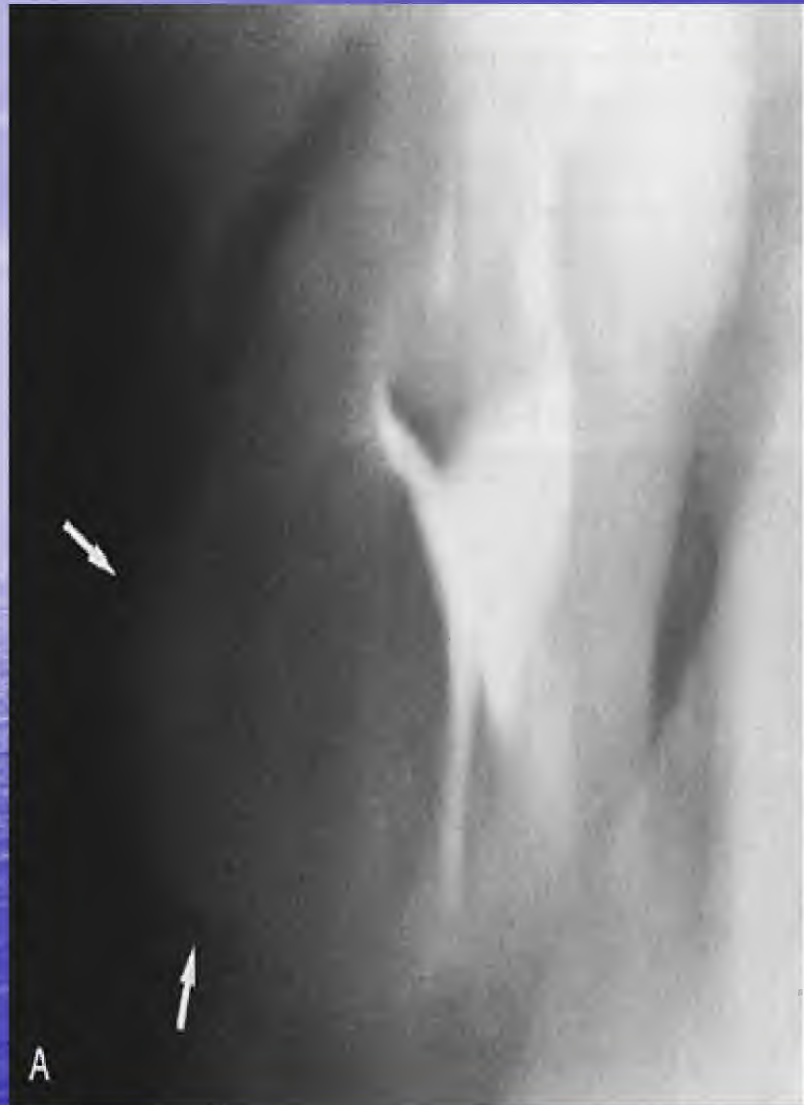

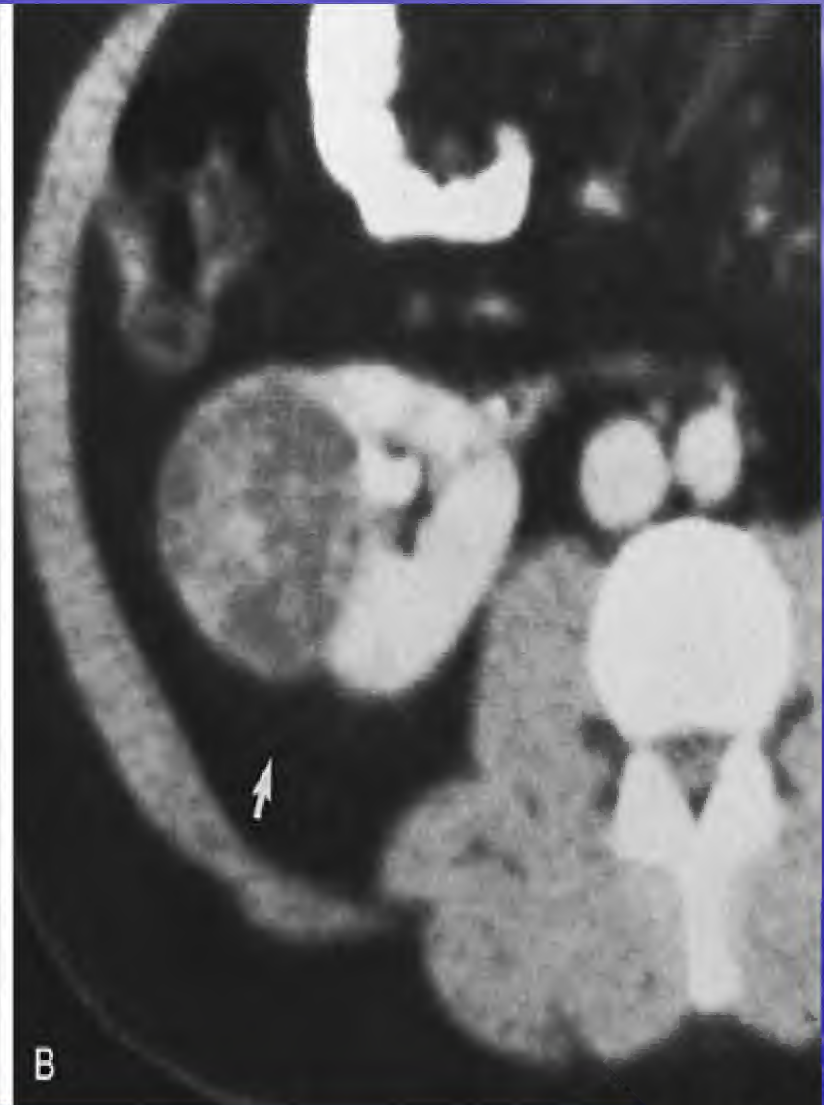

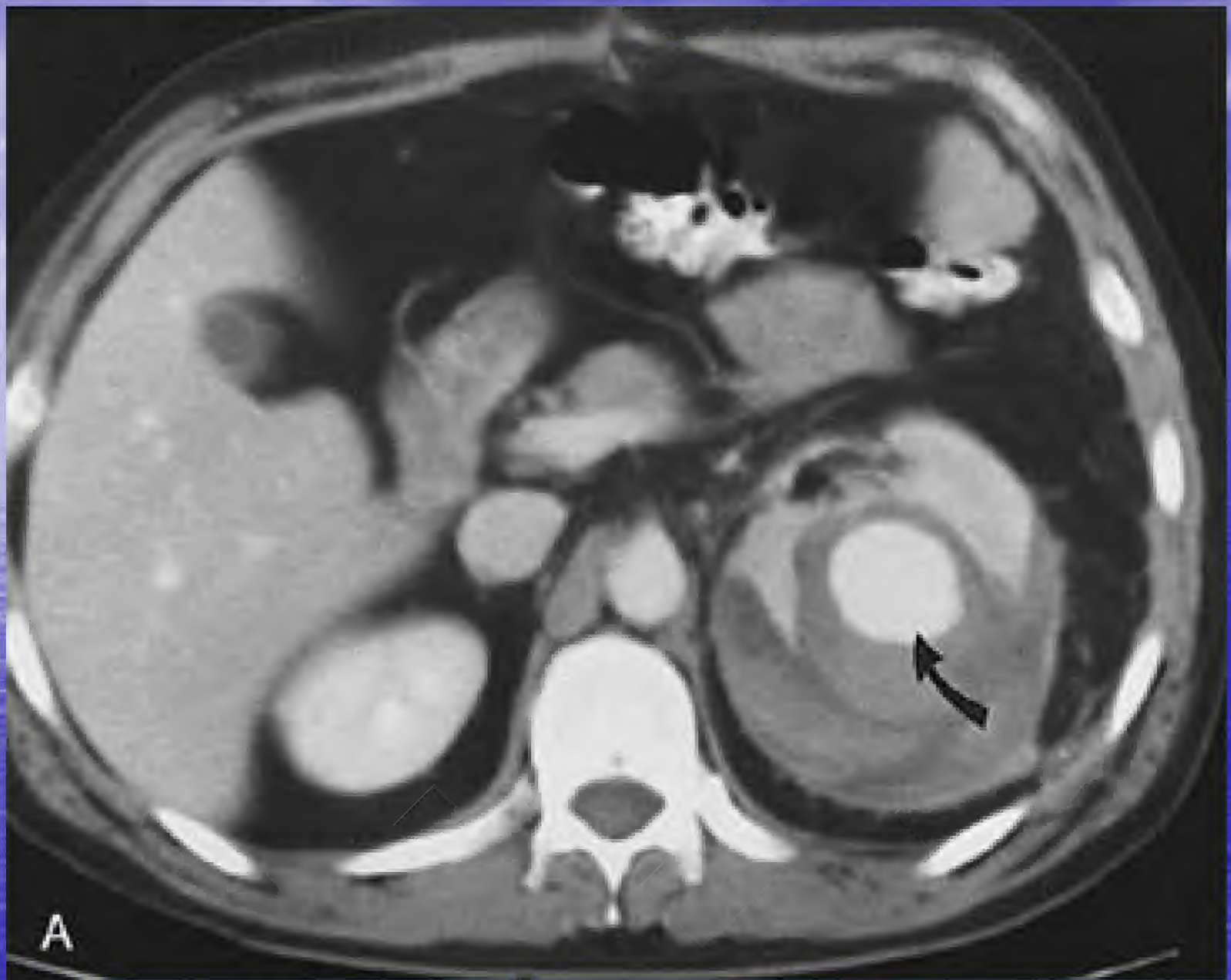

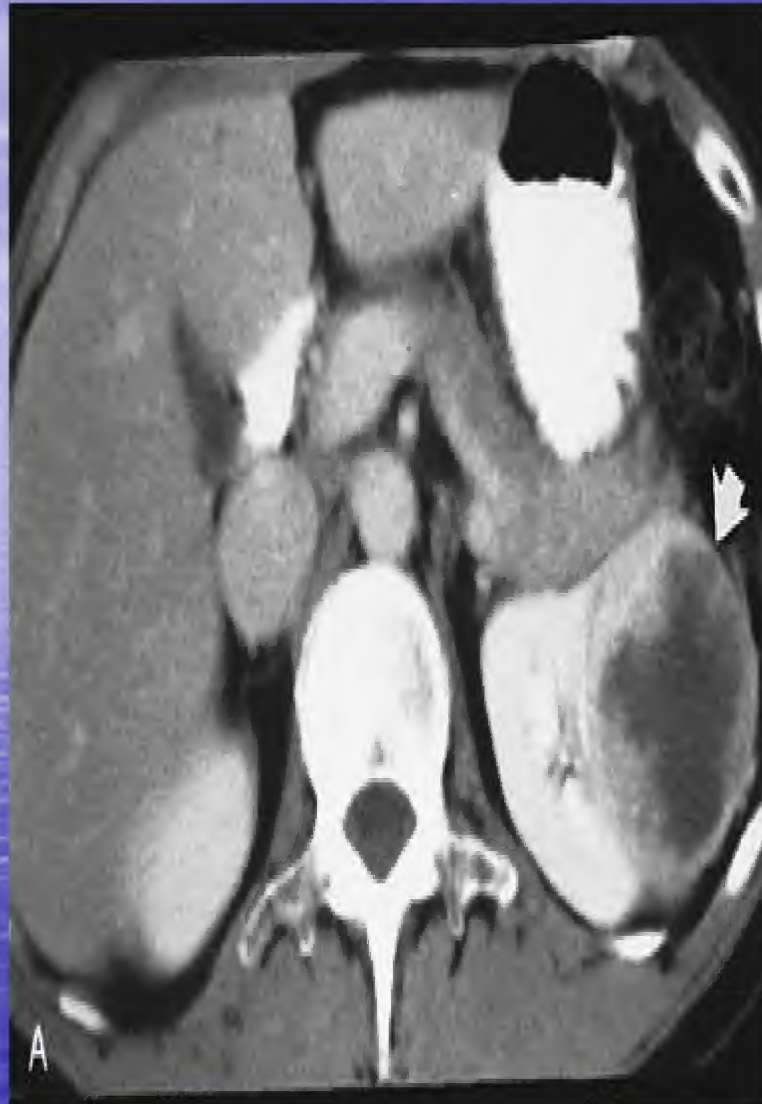

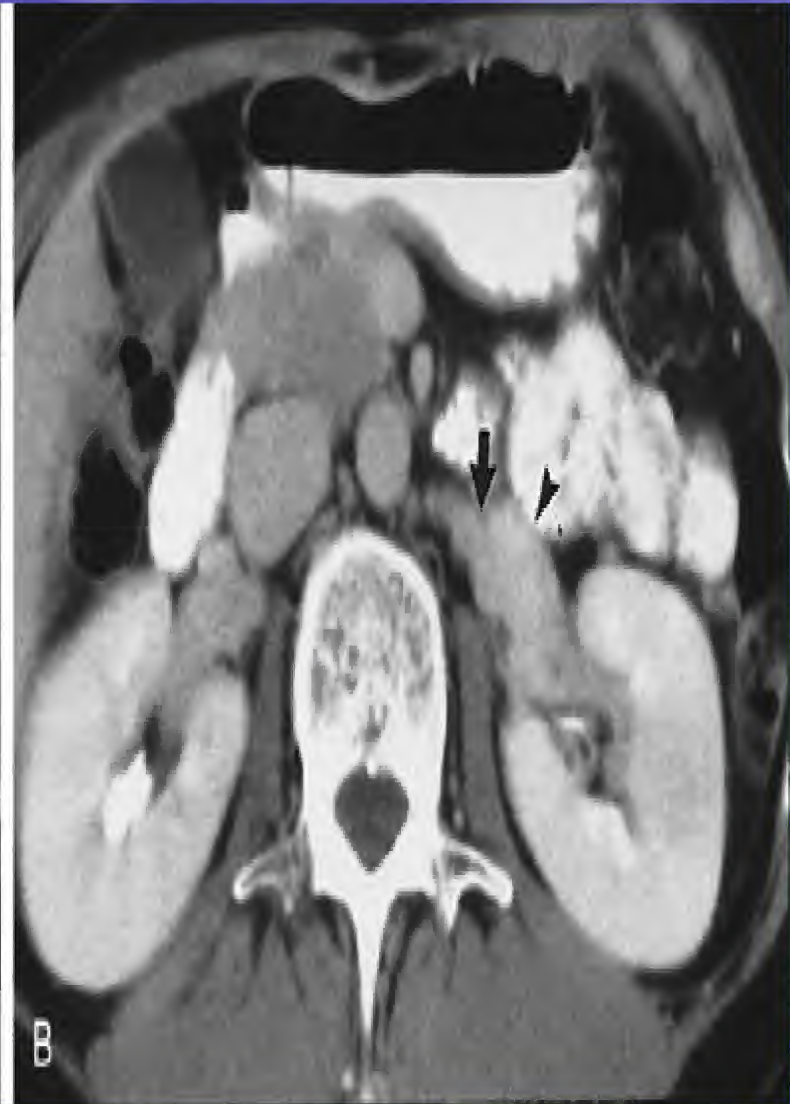

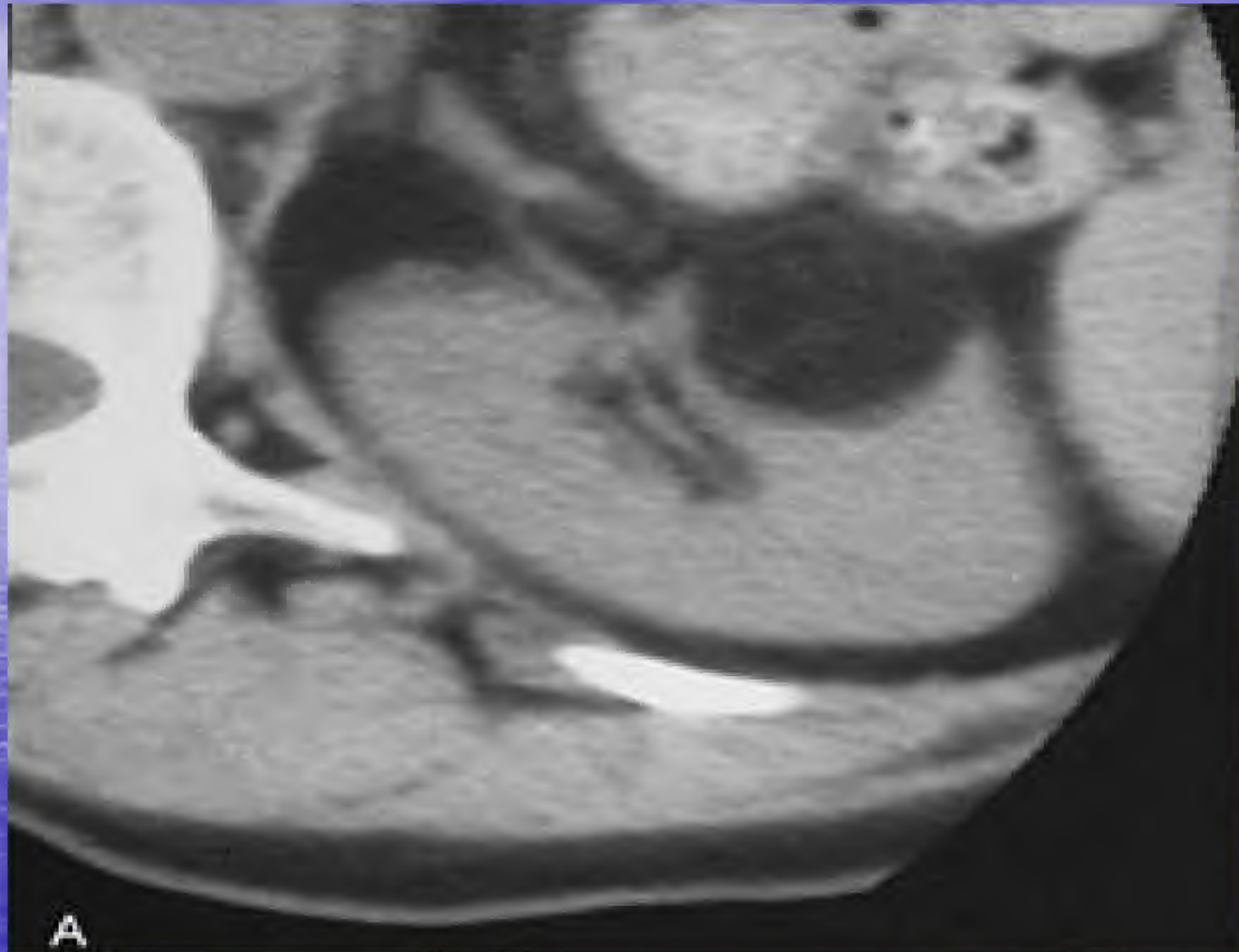

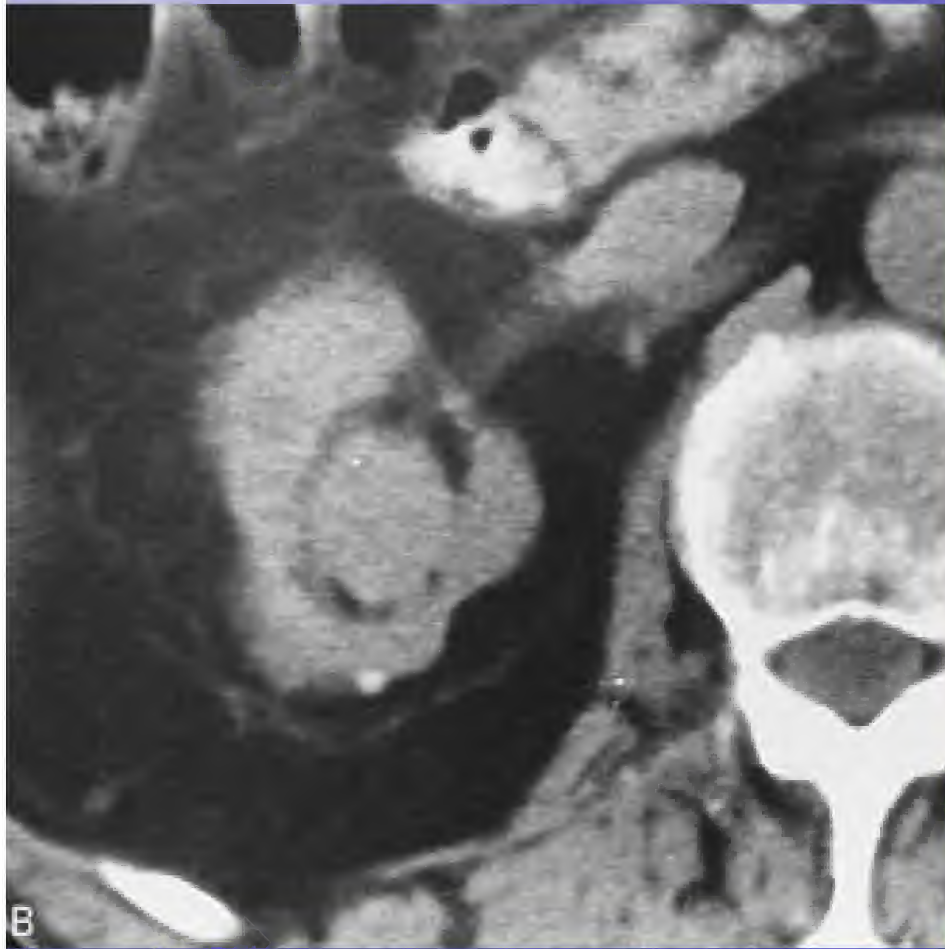

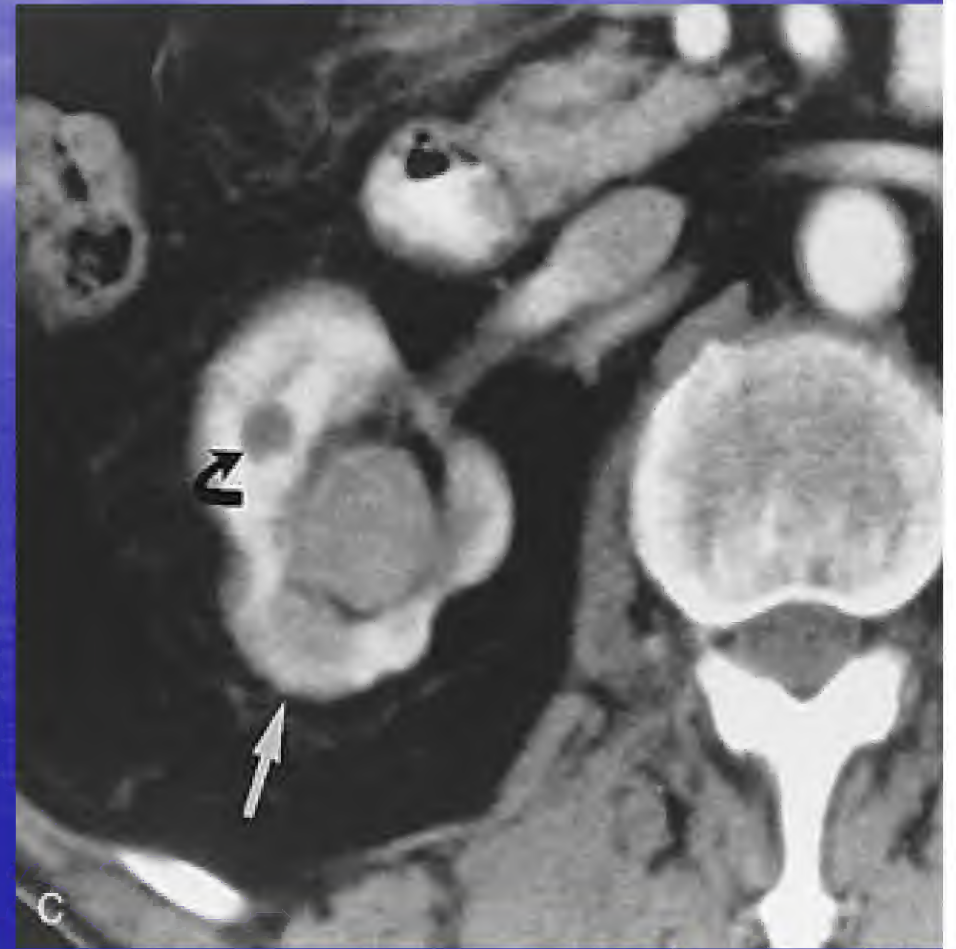

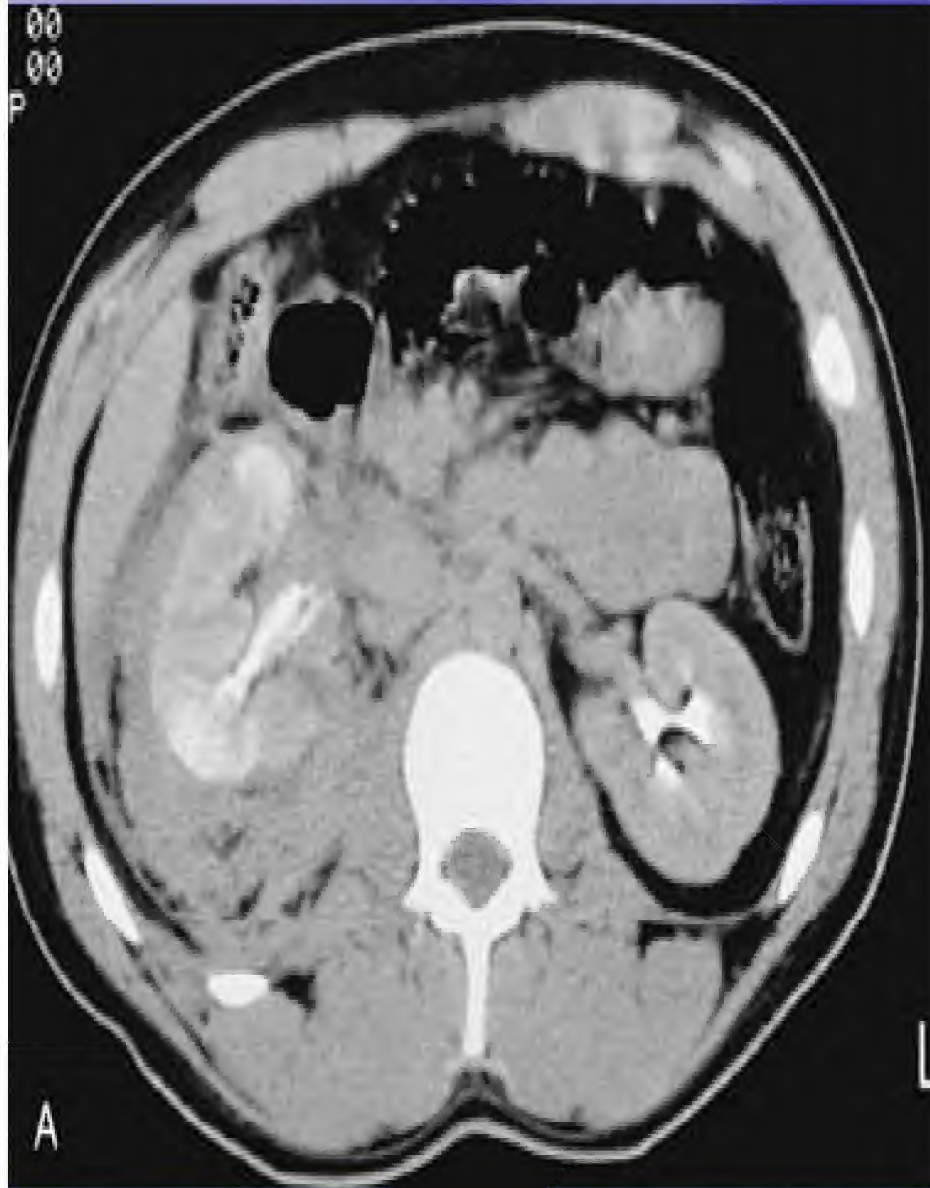

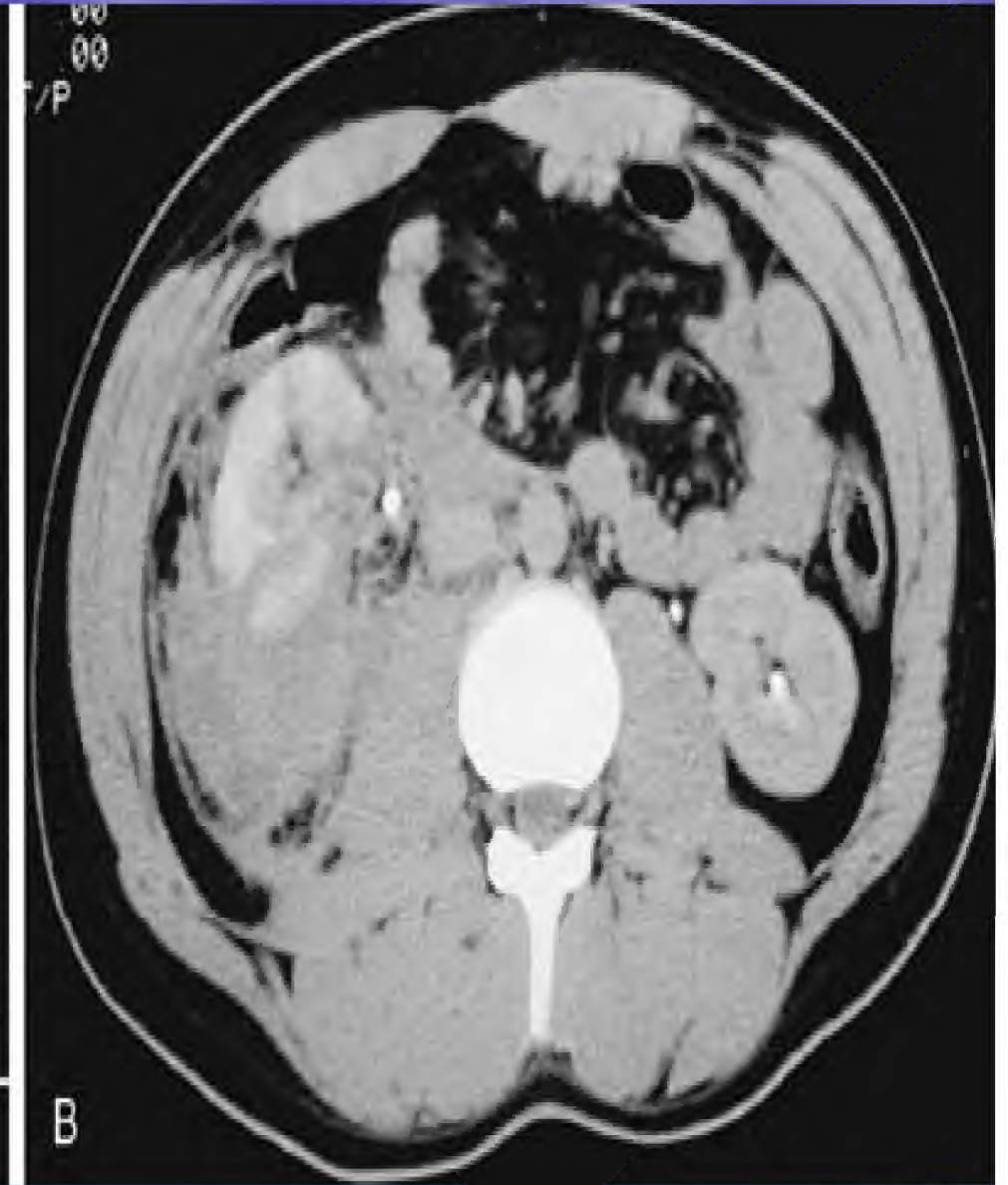

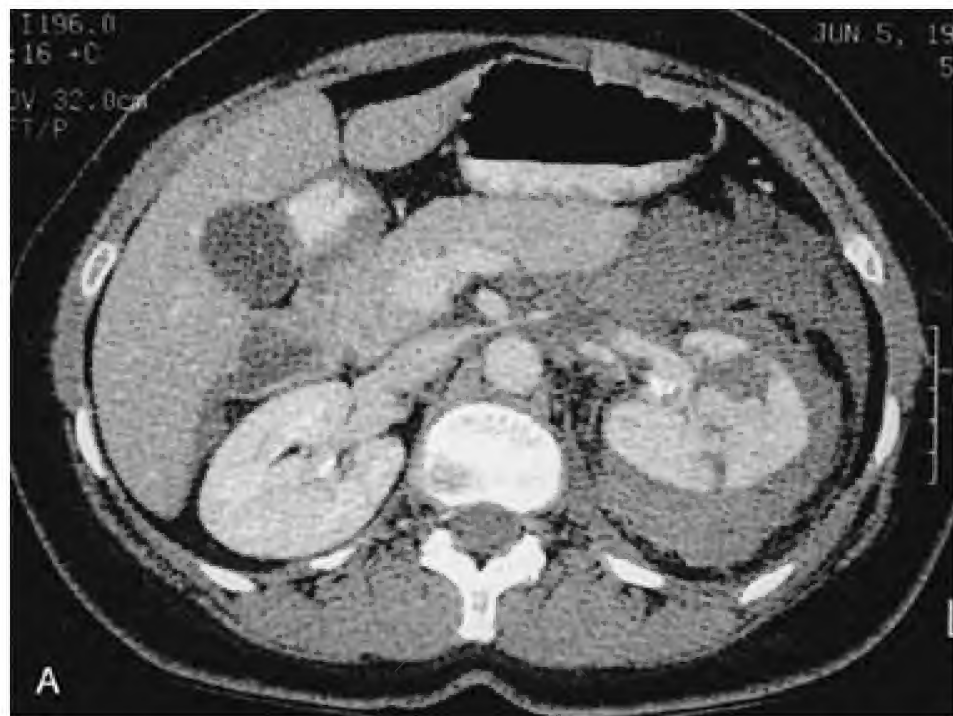

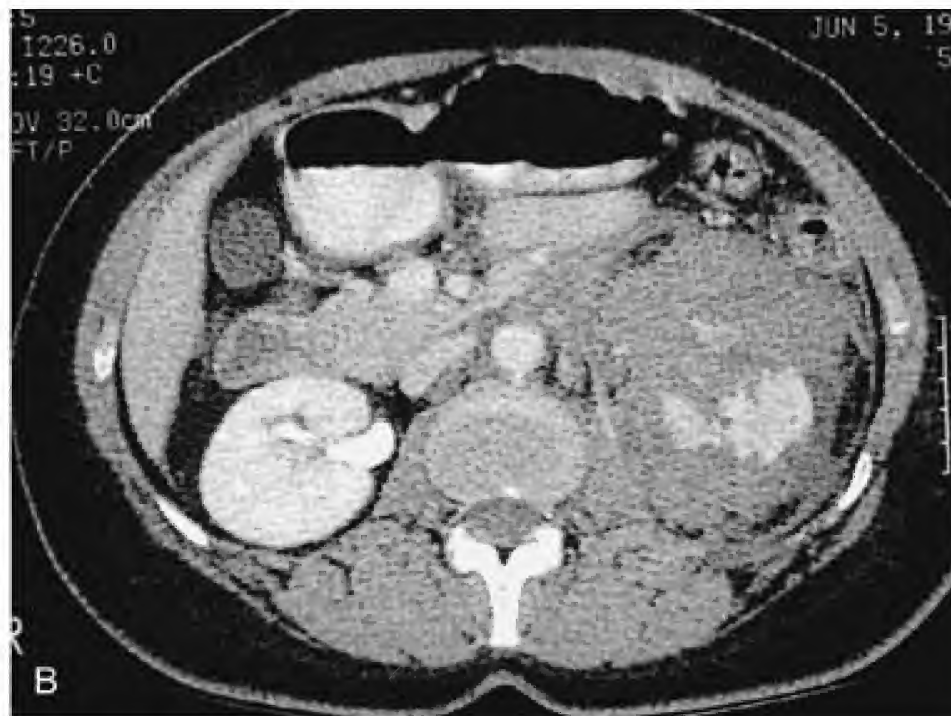

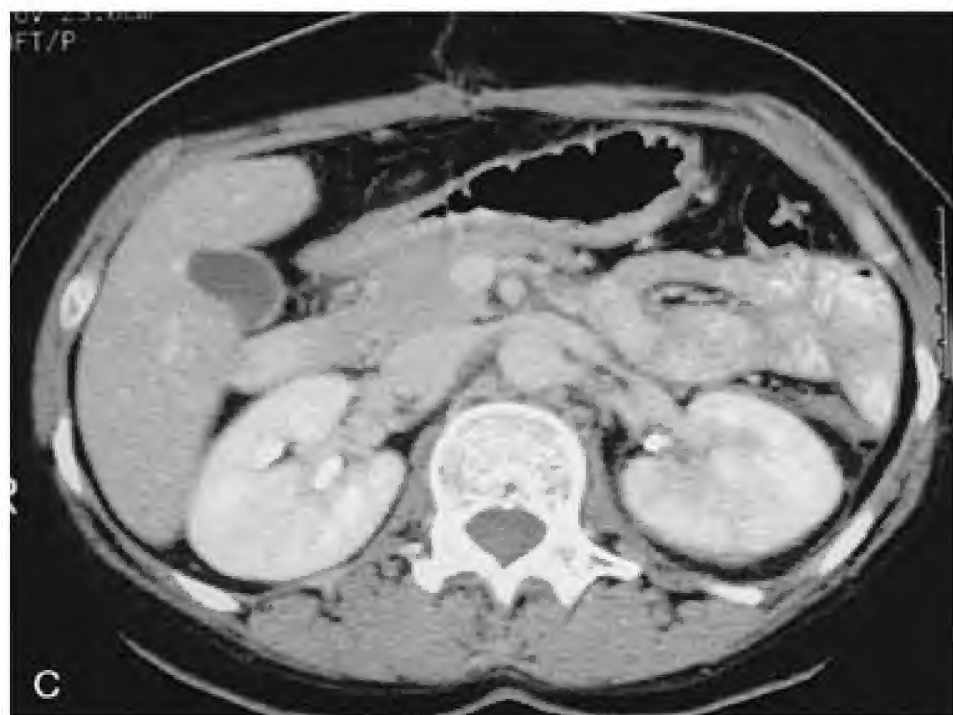

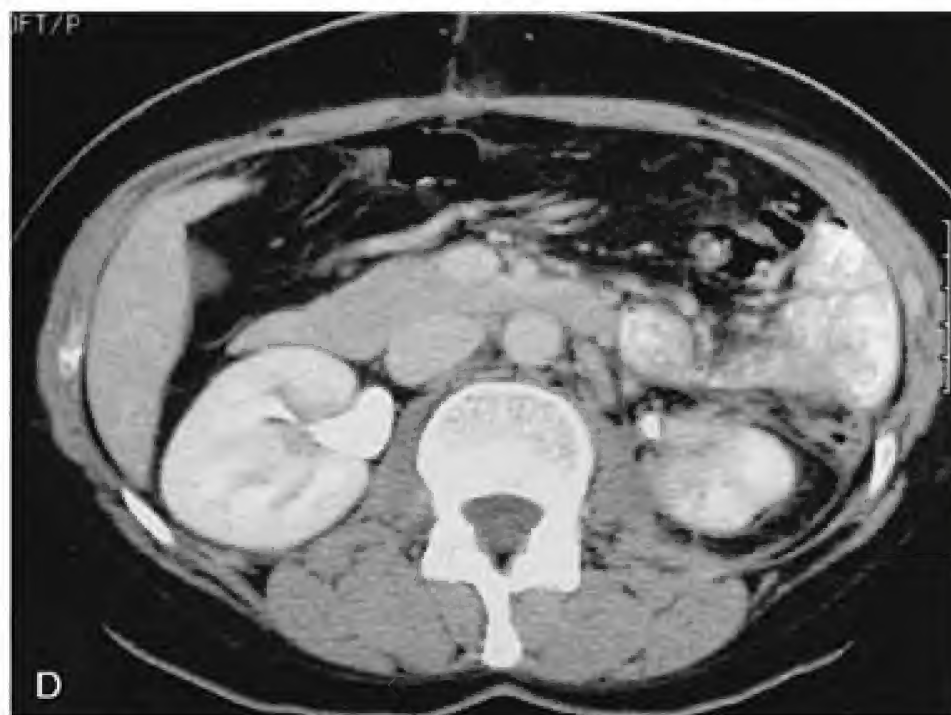

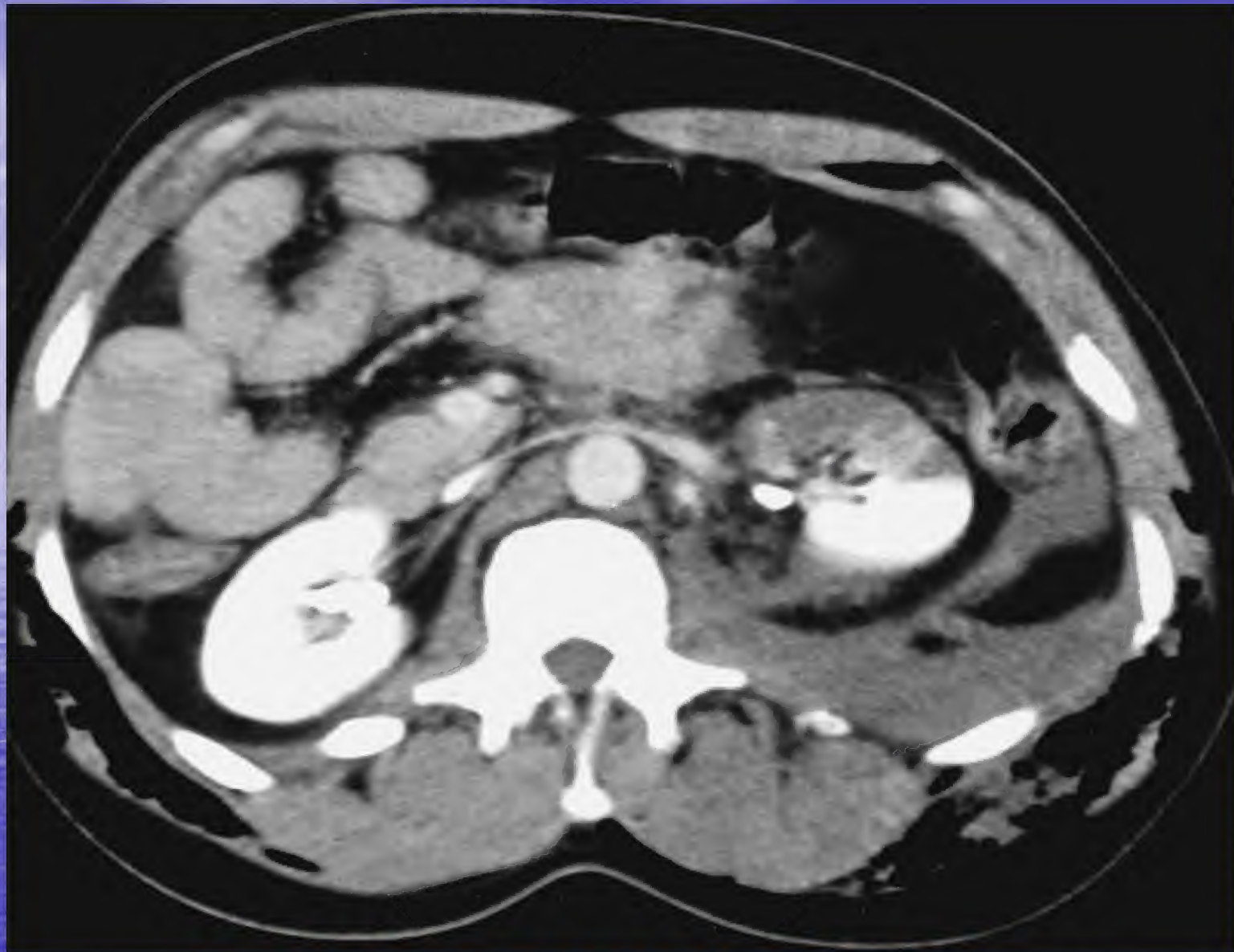

**SEGMENTAL RENAL INFARCTION**

FOV 34.0cm  
SOFT









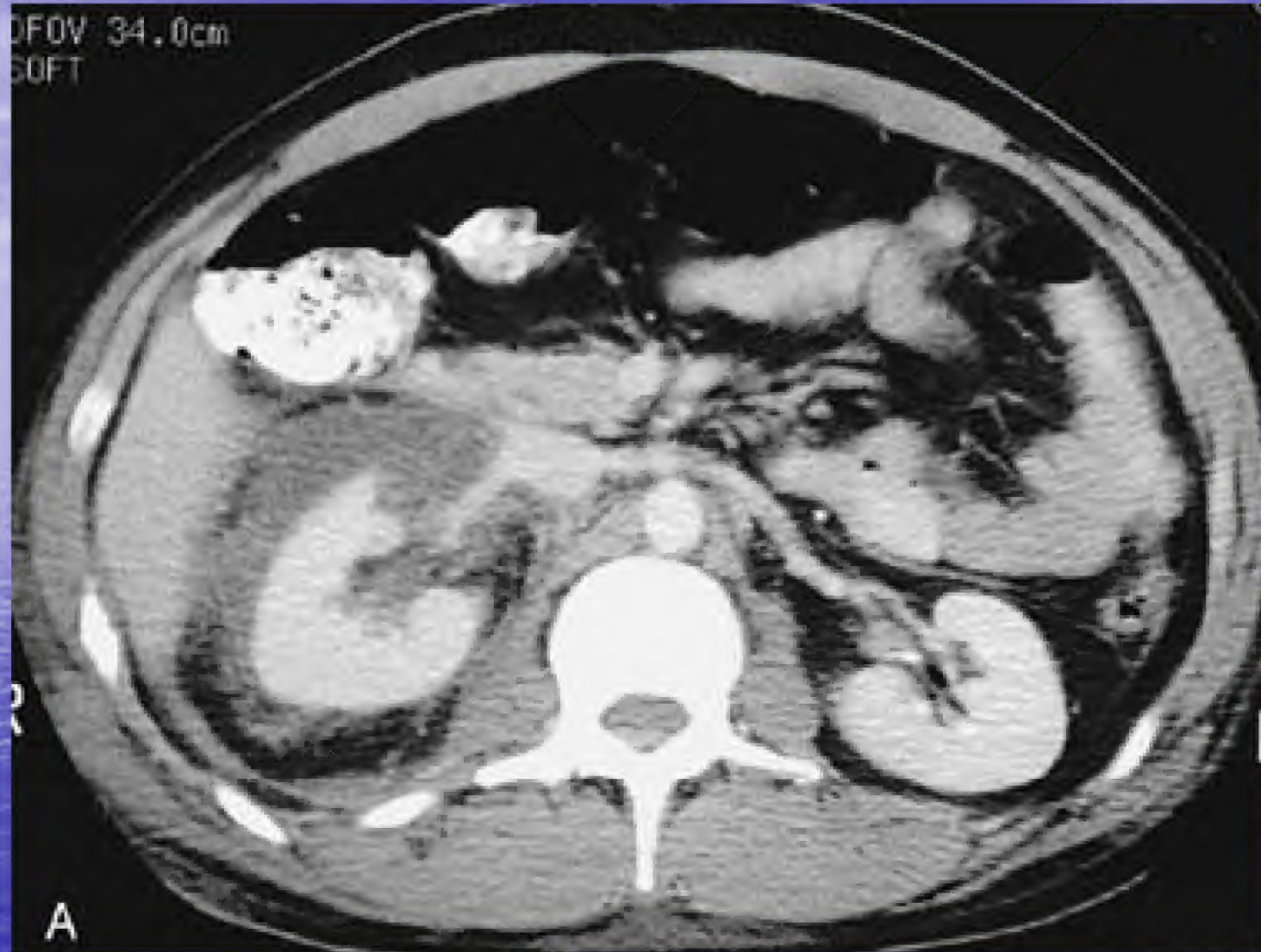

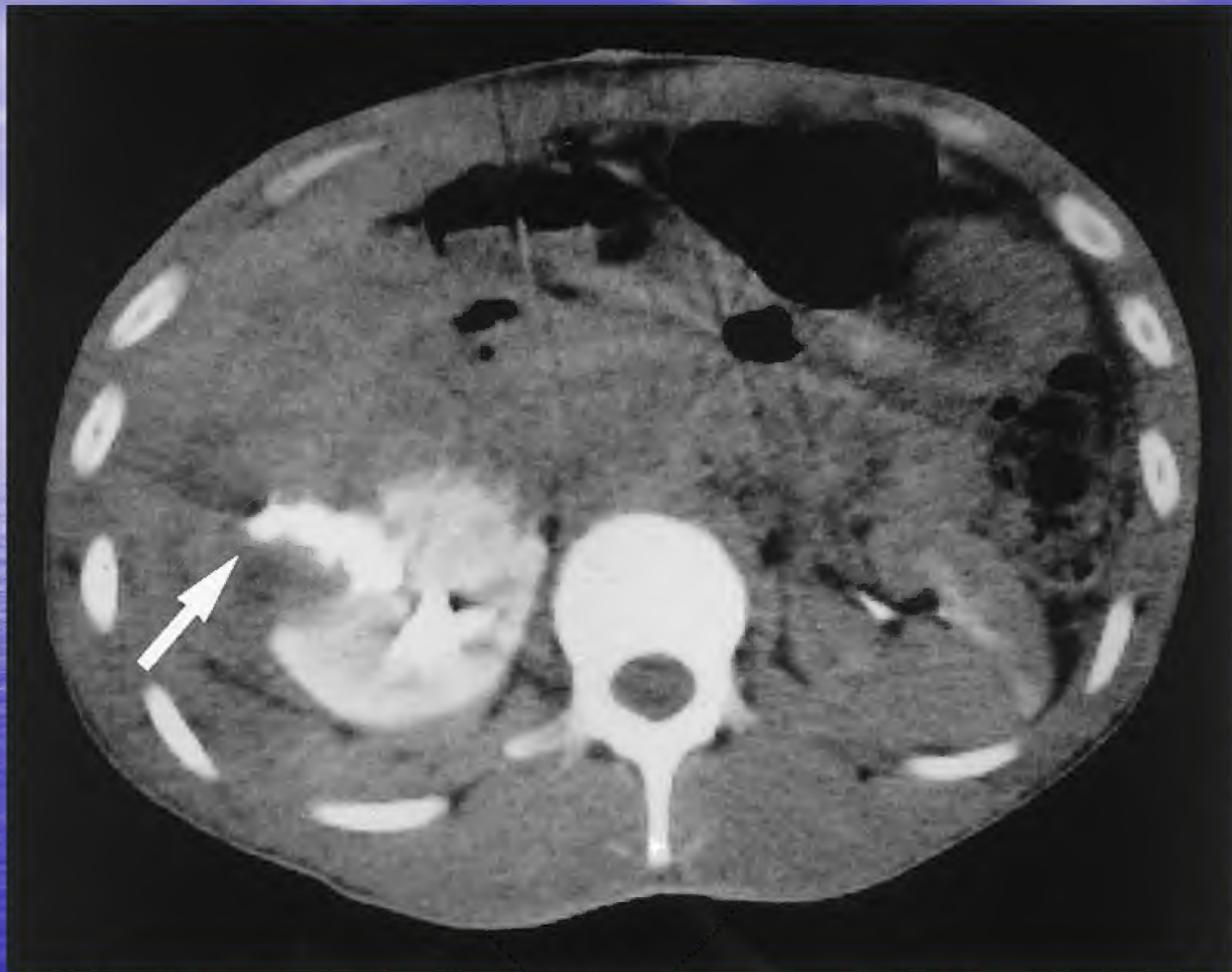

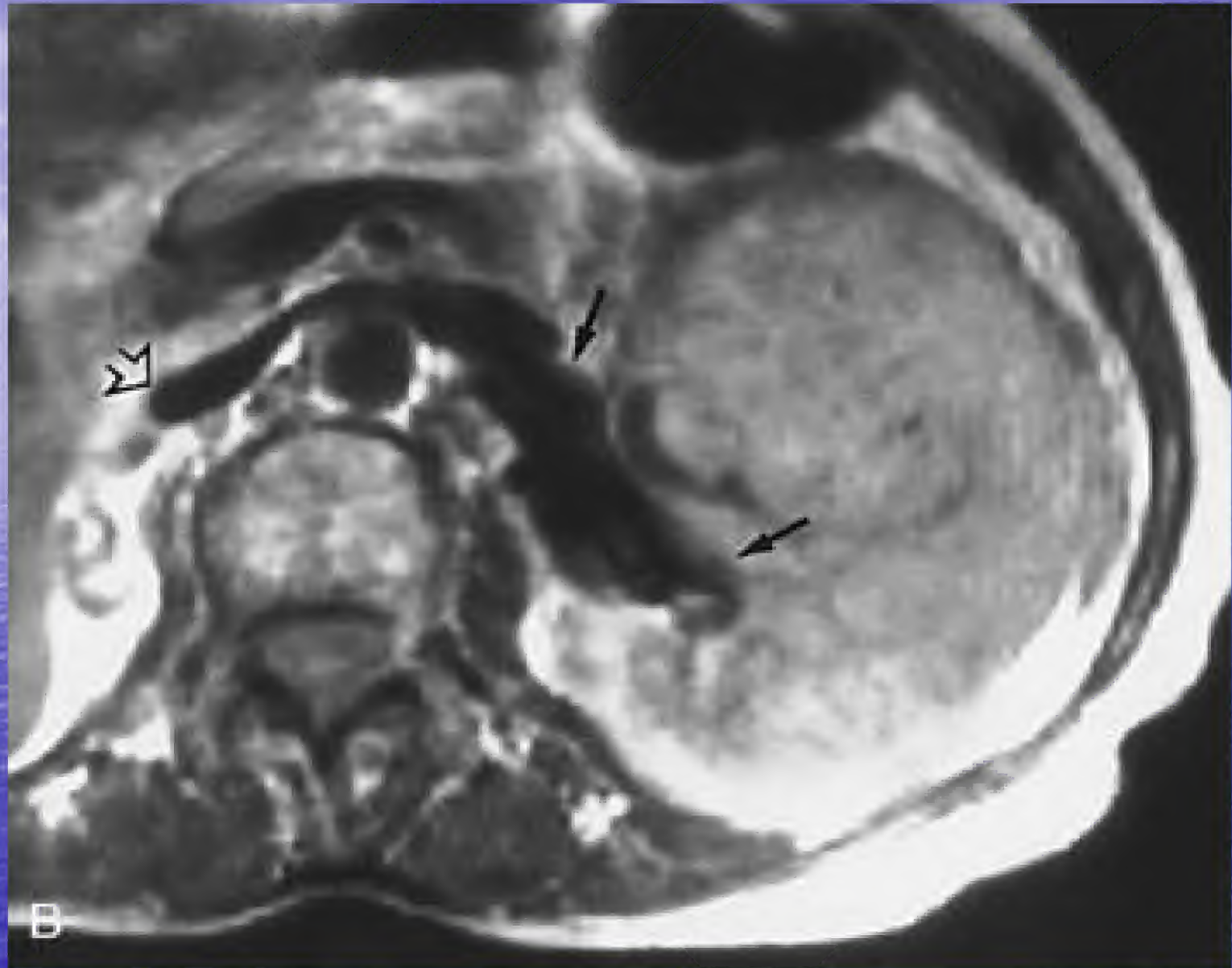

/99  
40.9+C



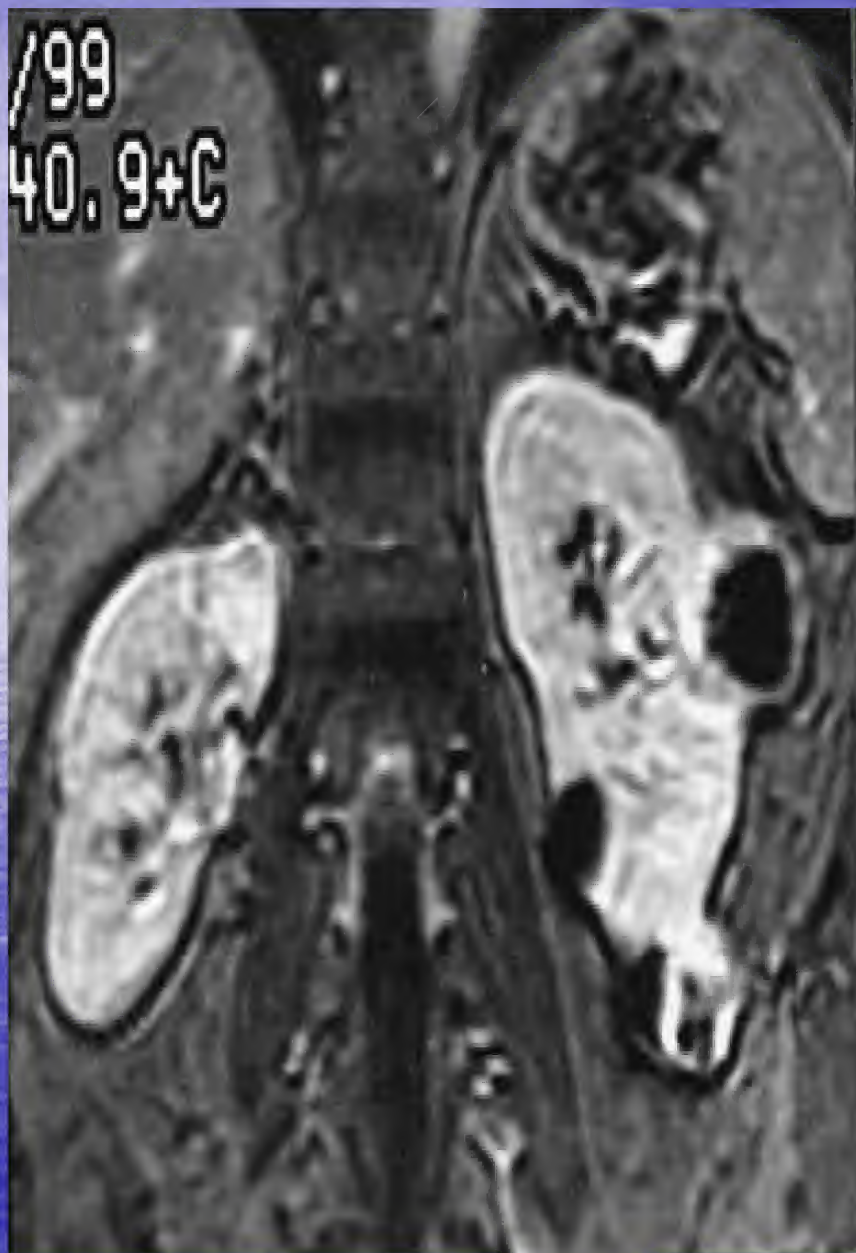

6/100  
P37.9+C

